

श्री राधा कृष्ण

डायग्नोस्टिक सेन्टर



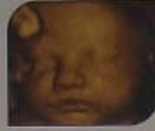

डॉ. विनय अग्रवाल

डॉ. एन.बी. (रेडियोलॉजिस्ट) चेन्नई
पूर्व सीनियर रेडियोलॉजिस्ट, AIIMS, रायपुर
पूर्व सीनियर रेडियोलॉजिस्ट, RIMS, रायपुर
रजि.नं. : CGMC 4728/2013

कुण्डला नर्सिंग होम के पास, दर्रीपारा, अम्बिकापुर, सरगुजा (छ.ग.)

PATIENT'S NAME: MRS. SWEETY
SHRIVASTAVA
AGE / SEX: 32YR / F
REFERRED BY: DR. A.S. GAHARWAR

STUDY DATE: 1-Apr-25

REPORT DATE: 01-Apr-25 5:25 PM
PAGE 1 of 3

OBSTETRIC SONOGRAPHY

(The real time, B mode, sonography of gravid uterus was performed.)

- * L.M.P. 19. 11.2024
- * G.A. by L.M.P. 19wks 0 day
- * E.D.D. by L.M.P. 26. 08.2025

OBSERVATIONS:

- * There is a single, live, normal intrauterine gestation.
- * Foetal Movements : (++) Visualised normal.
- * Foetal Cardiac Pulsation's : (++) Visualised normal.
- * Presentation : Variable
- * HR : 143b/min.

FOETAL PARAMETERS:

- * B.P.D. : 44 mm. compatible with 19wks. 4 dys.
- * H. C. : 158 mm. compatible with 18wks. 5dys.
- * A.C. : 125 mm. compatible with 18 wks. 1dys.
- * F.L. : 29 mm. compatible with 19wks. 0 dys.

- * G.A.by USG : 18 wks. 6 days (± 1 wks 3 days)

- * E.D.D. by USG : 27. 08.2025 (± 1 wks)

- * Estimated Foetal Weight : 248+ 36gms. (By two formulas)

- * Placenta : anterior
& Shows grade I Maturity

- * Amniotic fluid : Adequate.

- * cervical length : 3.7 cm

- * Right uterine artery PI = 0.7

Left uterine artery PI = 0.9

Mean PI = 0.8

This Report is Not Valid For MLC Purpose

प्रतिदिन समय : प्रातः 8 बजे से शाम 8 बजे तक

• 4 डी सोनोग्राफी • कलर सोनोग्राफी • डिजिटल एक्स-रे • ईसीजी • 2 डी इको • खून जाँच एवं पेशाब जाँच

कुण्डला नर्सिंग होम के पास, दर्रीपारा, अम्बिकापुर, सरगुजा (छ.ग.)

PATIENT'S NAME: MRS. SWEETY
SHRIVASTAVA
AGE / SEX: 32YR / F
REFERRED BY: DR. A.S. GAHARWAR

STUDY DATE: 1-Apr-25

REPORT DATE: 01-Apr-25 5:25 PM

PAGE 2 of 3

TARGETED SCAN REVEALS -

- HEAD -
 - Normal skull shape. flux in mid line
 - Both lateral ventricles normal in size & measures 6.8 mm at the level of atria
 - Post fossa appears normal
 - Trans Cerebellar Diameter 18.9mm
 - Cistern magna 5.0 mm
 - No identifiable intracranial lesion seen.
- NECK - No skin edema seen or cystic hygroma.
- SPINE - Appears normal.
- FACE - Both orbits, nose and mouth appears normal.
- Inter Orbital Distance - 13.5 mm
- Nasal bone - 6.1mm
- THORAX - Thorax & lungs appears normal.
- HEART -
 - Situs solitus
 - Cardiac axis & position appears normal
 - Four chambers, three vessel and tracheal V view appears normal
- ABDOMEN -
 - Stomach & GIT appears normal.
 - Kidneys & bladder are seen.
 - No evidence of fetal ascites.
 - No abdominal wall defect seen.
 - 2 vessel cord seen
 - Central cord insertion.
- EXTREMITIES - All fetal long bones visualised and appears normal.

This Report is Not Valid For MLC Purpose

प्रतिदिन समय : प्रातः 8 बजे से शाम 8 बजे तक

• 4 डी सोनोग्राफी • कलर सोनोग्राफी • डिजिटल एक्स-रे • ईसीजी • 2 डी इको • खून जाँच एवं पेशाब जाँच

Dob 12/02/1992

Hight 5"

Weight 54.7 kg

10:31 AM ✓✓