

3) Mrs. Bhauti Sahy

Age - 26 YLP

Double Marker

DOB - 17/10/1999

LMP - 2/1/2025

Height - 5'2"

Weight - 52 Kg

Fating's



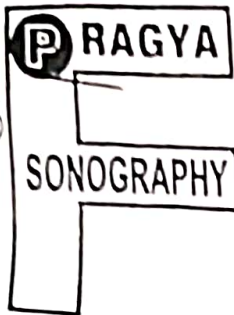

PRAGYA SONOGRAPHY

HALL NO. 210, HOUSING BOARD COMPLEX, OPP. NEW BUS STAND, DURG (C.G.)
PH. : 0788-4212152, Mob. : 94242 17266

Dr. Shiobha Fating

MBBS, DMR

Reg. No. : CGMC 1148/2007

Radiologist, Sonologist, CT Consultant
Ex. Resi. Medical Officer, Main Hospital, BHILAI

Pt NAME : SMT. BHARTI SAHU 26Y/F
Ref. by DR. : SMT. MANSI GULATI D.N.B.

These reports are not valid for Medico-legal Cases

31-Mar-25

OBSTETRIC SONOGRAPHY

Single live fetus with Unstable lie & presentation at the time of examination.
Liquor amni is adequate in amount.

Fetal movement & cardiac activity normal.

Fetal heart rate is 166 beats/min regular.

Placenta Anterior fundal extending up to midsegment.

Placental maturity is grade 0 changes.

Cervix normal. Internal os close. (Cervical Length measures 3.2 cm)

C.R.L. measures 5.7 cm. corresponds 12.2 wk.

B.P.D. Measures 1.8 cm corresponds 12.6 wk.

H.C. Measures 6.9 cm. corresponds 12.5 wk.

A.C. Measures 6.1 cm. corresponds 12.6 wk.

F.L. Measures 0.7 cm. correspond 12.2 wk.

Approximate fetal weight is 60 gms.

Nasal Bone measures 3 mm. corresponds 12.6 wk.

N.T. measures 2 mm.

L.M.P. : 02.01.2025 12.4 WK., E.D.D.: 09.10.2025

U.S.G.: 12.5 WK., E.D.D.: 08.10.2025 +/- 7 DAYS.

UTERINE ARTERY DOPPLER

Right Uterine Artery - P I - 1.67 cm.

Left Uterine Artery - P I - 1.74 cm. (Increased) Peristent Early Diastolic Notching Seen With Increased P I

Mean Uterine Artery - P I - 1.70 cm. (Increased)

CONT..PAGE.-II

Fetal
SONOGRAPHY

HALL NO. 210, HOUSING BOARD COMPLEX, OPP. NEW HUB STAND, DURG (C.G.)
PH. : 0788-4212152, Mob. : 94242 17266

Dr. Shobha Fating

MBBS, DMR

Reg. No. : CGMC 1148/2007

Radiologist, Sonologist, CT Consultant

Ex. Resl. Medical Officer, Main Hospital, BHILAI

PAGE - II

These reports are not valid for Medico-legal Cases
SMT. BHARTI SAHU.

IMPRESSION :- FINDINGS ARE SUGGESTIVE OF SINGLE LIVE FETUS OF AVERAGE 12.5 WK GESTATIONAL AGE, WITH UNSTABLE LIE.

- Nasal Bone Seen.
- Nuchal Translucency Thickness Measures 2 mm.
- Ductus Venosus Reveals Normal Flow & Spectral Waveform.
- Uterine Artery Screen Positive For PIH.
- No E/O Tricuspid Regurgitation.

- I Dr. Shobha Fating declare that while Conducting Ultrasonography Image Scanning on this patient I have neither detected nor disclosed the sex of her fetus to any body in any manner.
- Please Note That USG Has Certain Limitations, Some Fetal Anomalies Can Go Unnoticed Depending Upon The Nature Of Anomaly, Gestational Age, Fetal Position And Limitations Of USG Study.

ADV :- ANOMALY SCAN AT 18 - 20 WK.

REPORT WITH THANKS TO DR SMT GULATI.

Shobha
DR. SHOBHA FATING
M.B.B.S., DMR.