

BAPAT ULTRASONOGRAPHY CENTRE
STATION ROAD, BINA(M.P.)Ph.No.223159
LABORATORY, E.C.G., & SONOGRAPHY

Patient's Name—Ruchi Rajkumar

Date—20-Mar-25

REF BY----- DR.-MRS. MEDHA BAPAT MBBS

ULTRASONOGRAPHIC OBSERVATIONS

LMP—15-12-24

EDD—21-9-25

- ✧ Single live Fetus is seen in gestational sac.
- ✧ Fetal cardiac activity is seen and recorded on M-Mode regular. Ht.Rate-149/min.
- ✧ Fetal movements are normal
- ✧ Fetal BPD measures 25 mm corresponding with 14 weeks 2-days of gestation.
- ✧ Fetal Femer measures 10 mm, corresponding with 13 weeks 1- days of gestation.
- ✧ Chorionic tissue is normal .
- ✧ Liquer is adequate.

IMPRESSION

Single live fetus of 14 weeks 0-days \pm 1 W of mean gestation is seen in uterine cavity. U/S EDD—18-9-25


ADV -- A rescan after 6 weeks to exclude congenital anomaly.

Please correlate clinically.

Thanks for referral

DECLARATION

I Dr S.P.Bapat declare that while conducting Ultrasonography on above Patient I have neither detected nor disclosed the sex of her foetus to any body in any manner.


SONOLOGIST
DR.S.P. BAPAT

Please Send the Pt for USG(ANC) alongwith referral slip with *your signature and seal showing your name with Reg.No.and the photo ID of patient*

Thank You

This report is not for medicolegal purpose.

BAPAT ULTRASONOGRAPHY CENTRE
STATION ROAD, BINA(M.P.) Ph.No.223159
LABORATORY, E.C.G., & SONOGRAPHY

Patient's Name—Ruchi Rajkumar

Date—20-Mar-25

REF BY----- DR.-MRS. MEDHA BAPAT MBBS

ULTRASONOGRAPHIC OBSERVATIONS

LMP—15-12-24

EDD—21-9-25

- ✧ Single live Fetus is seen in gestational sac.
- ✧ Fetal cardiac activity is seen and recorded on M-Mode regular. Ht. Rate-149/min.
- ✧ Fetal movements are normal
- ✧ Fetal BPD measures 25 mm corresponding with 14 weeks 2-days of gestation.
- ✧ Fetal Femer measures 10 mm, corresponding with 13 weeks 1- days of gestation.
- ✧ Chorionic tissue is normal .
- ✧ Liquer is adequate.

IMPRESSION

Single live fetus of 14 weeks 0-days ± 1 W of mean gestation is seen in uterine cavity. U/S EDD—18-9-25


ADV -- A rescan after 6 weeks to exclude congenital anomaly.

Please correlate clinically.

Thanks for referral

DECLARATION

I Dr S.P.Bapat declare that while conducting Ultrasonography on above Patient I have neither detected nor disclosed the sex of her foetus to any body in any manner.


SONOLOGIST
DR.S.P. BAPAT

Please Send the Pt for USG(ANC) alongwith referral slip with *your signature and seal showing your name with Reg.No. and the photo ID of patient*

Thank You

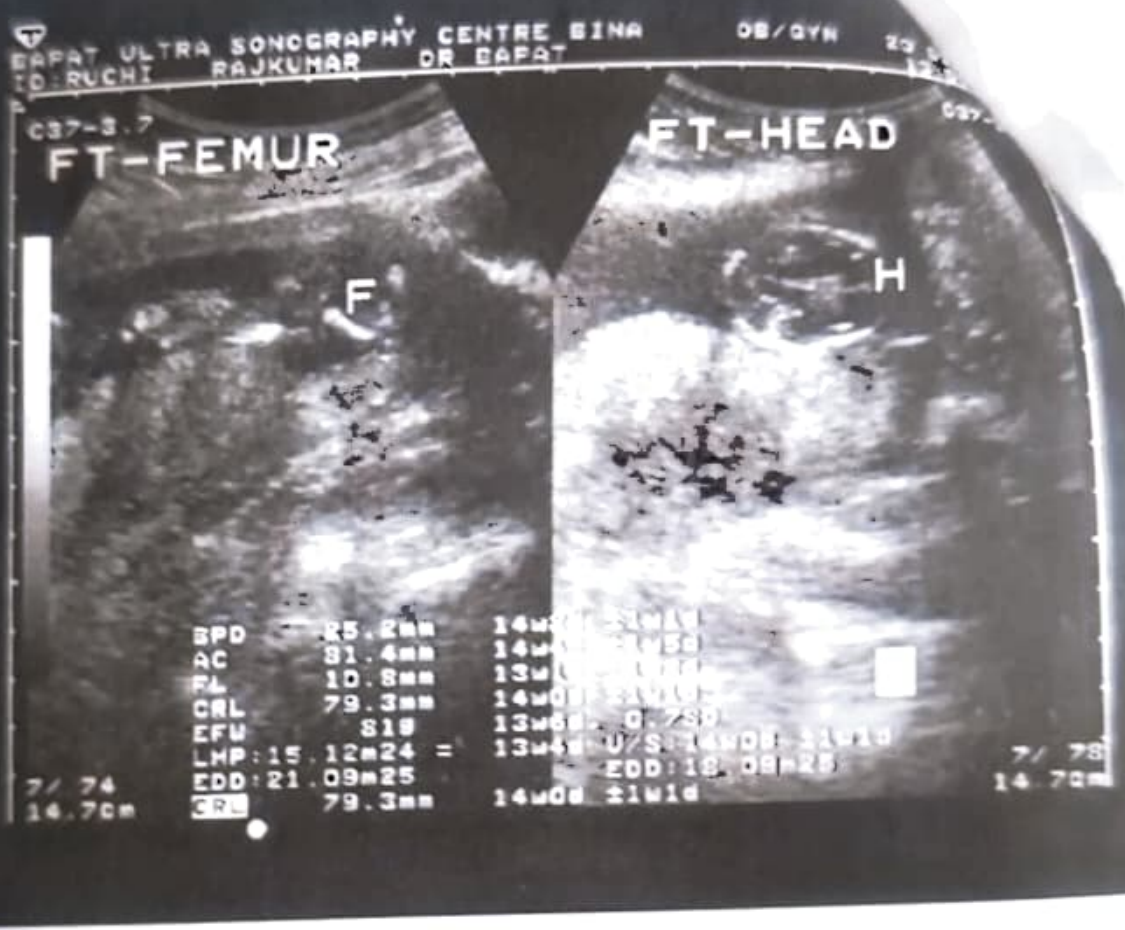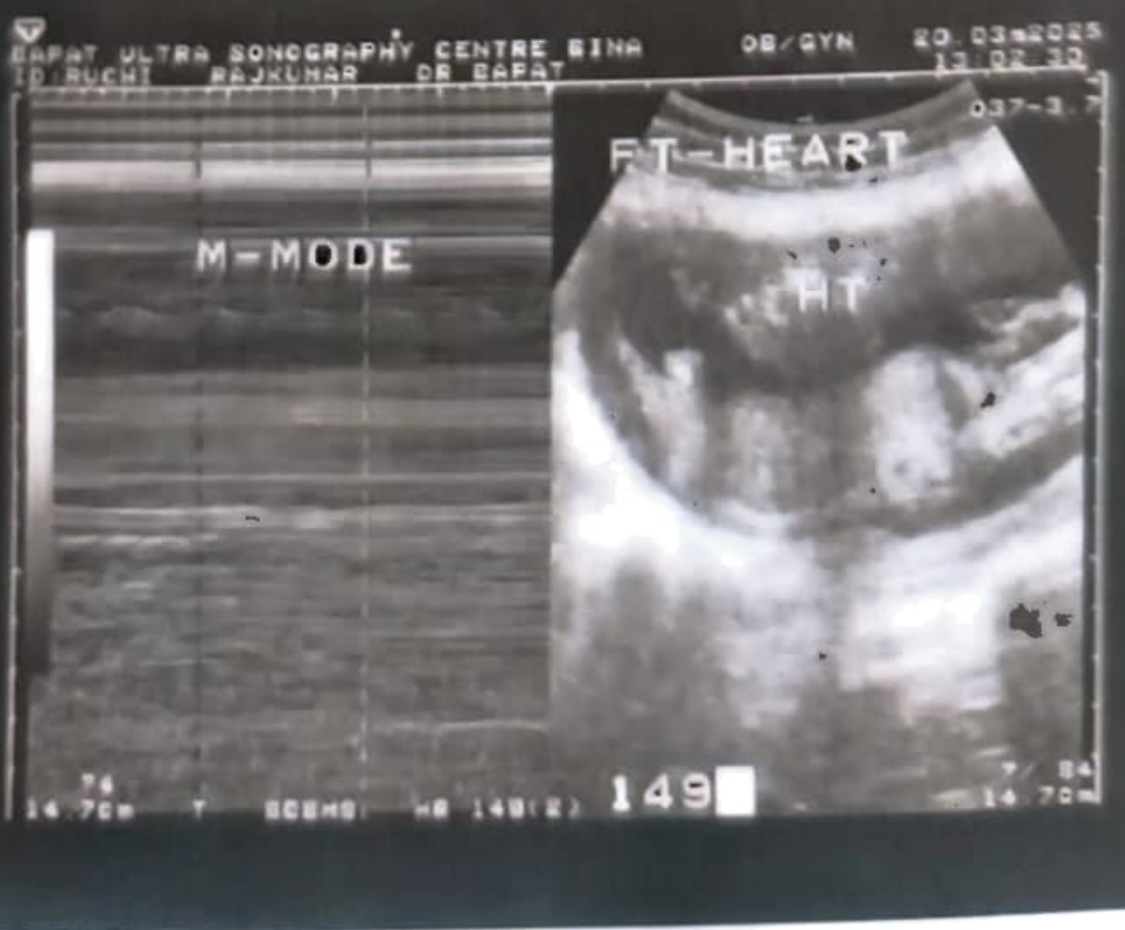



भारतीय विशिष्ट पहचान प्राधिकरण

Unique Identification Authority of India



पता:

द्वारा: राजकुमार कुर्मी, ग्राम पठारी, पोस्ट पठारी, पठारी,
विदिशा,
मध्य प्रदेश - 464337

Address:

C/O: Rajkumar Kurmi, Gram Pathari, Post
Pathari, Pathari, Vidisha,
Madhya Pradesh - 464337



9908 8619 5215

VID : 9172 1110 7689 6411



1947



help@uidai.gov.in



www.uidai.gov.in



भारत सरकार

Government of India



आधार



रुचि कुर्मी

Ruchi Kurmi

जन्म तिथि/DOB: 04/02/2001

महिला/ FEMALE

Issue Date: 13/08/2013

9908 8619 5215

VID : 9172 1110 7689 6411

मेरा आधार, मेरी पहचान