

MR. SAVITA LODHAYAN

R/26

RASHMI SHARMA

10/04/25

Date of Birth

04/06/1978

Wgt.

47 kg.

Hght.

5'4"

Roll No.

5416 8153 0641

Mo. No. PLS -

① 706739 685 ② 9131344118

Dr. No. No.

99 811 44 332

**COMPUTERISED****Lt. Dr. Manoj Jaiswal**
M.B.B.S., DCP, FCGP

Aakash Patho Lab

JUNI LINE, BILASPUR (C.G.) Mobile : 8871065506**Dr. Aakash Jaiswal**M.B.B.S.
(REG. NO. MMC 2022/08/6713)**Dr. Aditya Jaiswal**M.B.B.S., M.P.M.C.
(Reg. No. MP 30706/2020)Lab No. : 2412026
NAME : MRS. APURVA TIWARI Age : 30 Years, Female
Consultant : Dr. V.K.SONI, M.D.

Reporting Date : 24-12-2024

Sampling Date : 24-12-2024

Investigation	Result	Unit	Reference range
---------------	--------	------	-----------------

BIOCHEMISTRY

FASTING BLOOD SUGAR	69	mg/dl	60-100
POST PRAND. BLOOD SUGAR (2 HR)	90	mg/dl	70 - 140
PARALLEL URINE SUGAR	NIL		Nil

LIPID PROFILE

CHOLESTEROL	221.63	mg/dl.	
TRIGLYCERIDES	124.09	mg/dl.	
HDL	46.10	mg/dl.	30 - 80
LDL	109.36	mg/dl.	80 to 150
VLDL	24.82	mg/dl	20 to 50
Total Chol. : HDL Ratio	4.81		

Reference Range :-

	<u>Cholesterol</u>	<u>Triglyceride</u>	<u>Total : HDL Ratio</u>
Desirable	Below 200	Below 200	Below 3.5
Borderline	200 to 250	200 to 400 with normal Cholesterol	3.5 to 5.5
High	250 to 300	200 to 400 with high Cholesterol	Above 5.5
Very High	Above 300	Above 400	

These reports are for assisting medical professionals in their diagnosis and treatments.
and findings should be co-related clinically. This is not valid for medico-legal purposes.

Technician
Aakash Patho Lab
PATHOLOGIST

Savitā Kashyap.

17/03/25

- ① 20 Ecoplin 75 tabs at Wed tnl
- 2) Bonydik / Calzer | one daily.
- 3) ferrozorb / ferona x 11
- 4) Vitonova sachet - one weekly / UTD.
- 5) Macpaw - powder with milk.

| Anomaly scan | 30/4/25. 

Quadruple
 marker test - | - 10/4/25.

NAME	MRS. SAVITA KASHYAP	AGE / SEX	26YRS / F
REFERRED BY	DR. R. SHARMA MBBS MD DMRD	DATE	17.03.2025

USG ANC WITH NT/NB SCAN

There is single live intra-uterine fetus seen.

Cardiac activity is normal at the time of examination. FHR:153bpm

Internal OS is closed. Cervical length is 4.1cms.

LMP:19.12.2024	LMPGA: 12wks 04days	EDD:25.09.2025
----------------	---------------------	----------------

Fetal parameters:

CRL	7.19cms
USGA	13wks 03Days
EDD	19.09.2025

Nuchal translucency (NT) is normal approximately measuring 1.7mm

Nasal bone (NB) is visualized approximately measuring 2.4mm

IMPRESSION:

- **SINGLE LIVE INTRA UTERINE FETUS OF GESTATIONAL AGE 13WKS 03 DAYS WITH NORMAL CARDIAC ACTIVITY.**

ADVICE: USG ANOMALY SCAN AT 18-24 WKS.

I DR APURV GAREWAL DECLARE THAT WHILE CONDUCTING THE SONOGRAPHY OF PATIENT NAME-SAVITA KASHYAP, I HAVE NOT DISCLOSE THE SEX OF FETUS TO ANYBODY IN ANY MANNER.

Thanks for reference, With regards

DR APURV GARREWAL
MBBS, CBT(PCPNDT)
REG. NO.- CGMC-3241/2011

- THESE REPORTS ARE FOR ASSISTING DOCTORS, PHYSICIANS IN THEIR TREATMENT AND NOT FOR MEDICO LEGAL PURPOSE AND SHOULD BE RELATED CLINICOPATHOLOGICALLY. VALUES GIVEN ARE APPROXIMATE.
- FOR ANY ERROR IN REPORT (TYPOS & OTHERS) CONTACT CENTER. CORRELATE FETAL PARAMETER WITH PHOTO PROVIDED INCASE OF TYPING ERROR.
- KINDLY CORRELATE WITH DOUBLE MARKER.

Apurva Garrewal
MBBS, CBT CGMC 3241
(SONOLOGIST)



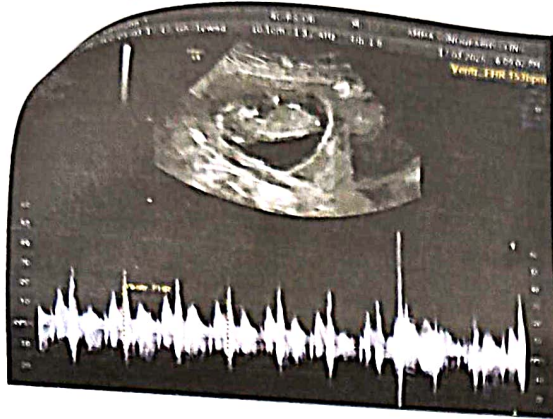

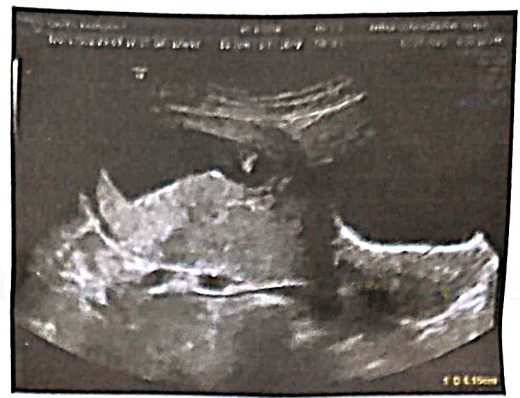

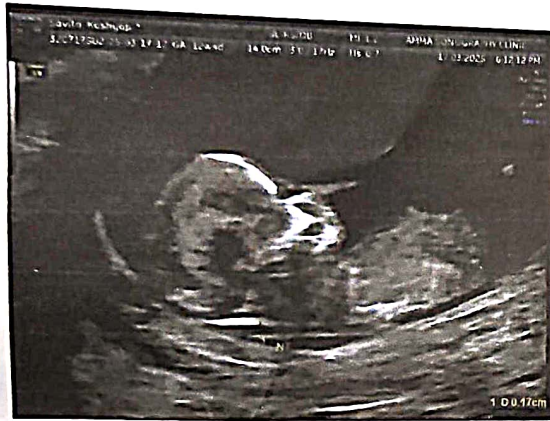

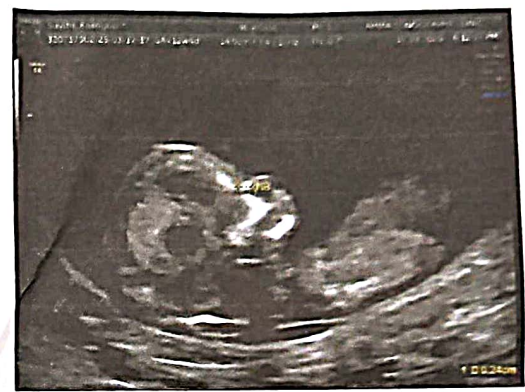

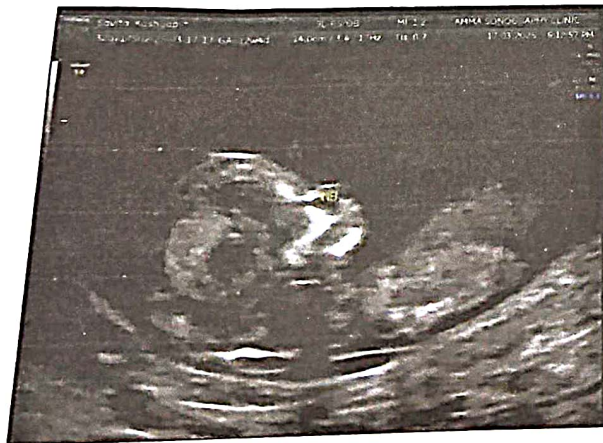

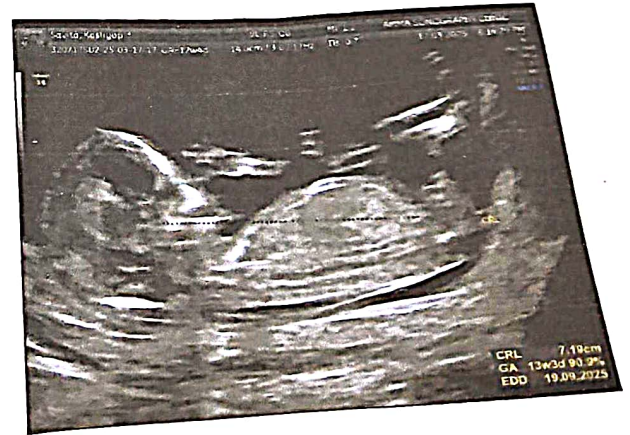

AMMA SONOGRAPHY CLINIC

Name: Savita Kashyap

Age: 35

Sex: Female

Ref: 170325031717

Examination: 17.03.2025 6:07:56 PM

Parameter	Value	Unit	Normal Range
GA (12w3d)	13w3d		12w0d - 14w0d
FL	7.19	cm	6.5 - 7.5
HC	24.4	cm	23.5 - 25.5
AC	20.0	cm	19.0 - 21.0
AD	10.0	cm	9.5 - 10.5
AFI	13.4	cm	8.0 - 18.0
Placenta	Anterior		Anterior / Posterior
Amnion	Intact		Intact / Ruptured
Fetal Movement	Present		Present / Absent
Fetal Heart Rate	133	bpm	120 - 160