

Wt - 51.5

Height - 5.4

DOB - 02/09/1998

LMP Date - 14/02/25

DATE: 08-04-2025

AGE/SEX: 26 Y Female

NAME: Mrs MANISHA RADHA PAIKRA

REF.BY: SELF

OBSTETRIC EARLY DETAILED SCAN

Height : 163 cm	BP		MAP
Weight : 50 Kg	Systolic	110	83.33
BMI : 18.82	Diastolic	70	mmHG



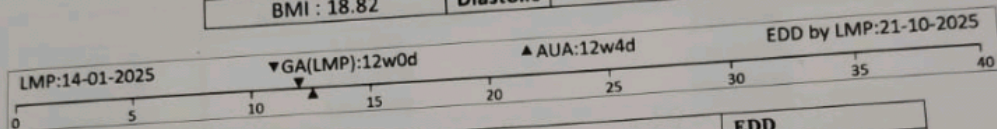

Dating	LMP	GA	Days	EDD
By LMP	LMP: 14/01/2025	12	0	21/10/2025
By USG		12	4	17/10/2025

AGREED DATING IS (BASED ON LMP)

There is a single gestation sac in uterus with a single fetus within it.

The fetal cardiac activities are well seen.

Chorion frondosum/Placenta is **posterior** in nature.

AMNIOTIC FLUID: Normal in range

Internal os is closed and length of cervix is normal 41.4 mm.

The embryonal growth parameters are as follow :

Internal os is closed and length of cervix is 3.5 cm.			
The embryonal growth parameters are as follow :			
	mm	Weeks	Days
	59.9	12	4
Crown Rump Length :			
Heart Rate :	165 Beats Per Minute.		
The Embryo attains 40 weeks of age on :	17/10/2025		
Nuchal Translucency	1.4 mm 33%		

Nasal Bone	2.7 mm 42.9%		

Hands, Limbs, Nasal Triangle Integrity, Bladder, Stomach & Umbilical Arteries			Seen
Ductus Venosus Waveform	Normal waveform Pattern		

P.T.O.

Please Turn Over

☐ एम.आर.आई. ☐ सी. टी. स्कैन ☐ सोनोग्राफी ☐ कलर डॉपलर ☐ मैमोग्राफी ☐ डिजिटल एक्स-रे ☐ ओ.पी.जी. ☐ 2-डी ईको ☐ ई.ई.जी.

If any typing mistake Please Consult For Correction.



Sunita Diagnostic & Child Clinic

C.M.O. OFFICE ROAD, NEAR DIST. HOSPITAL, AMBIKAPUR (C.G.) Mob. 7222959554, 9826200289

Name: SMT MANISHA RADHA PAIKRA
Age/Sex: 26 Years/FEMALE

Date: 20/03/2025
PAT ID: 510722

SONOGRAPHY OF PELVIS

LMP : 14/01/2025	LMP - GA : 9 weeks 2 days	LMP - EDD : 21/10/2025
------------------	---------------------------	------------------------

- A well formed gestation sac is seen in the endometrial cavity.
- The sac is uniform in shape and displays good choriodecidual reaction and Placenta is Forming Posteriorly .
- A single live Embryo is seen with Cardiac Pulsation seen & Heart Rate Measure 168 bpm.
- The CRL measures 25.9 mm. corresponding to 9 weeks 3 days.
- Internal OS is closed.
- There is no free fluid.
- A follow up is suggested.

IMPRESSION:- Single Live Intrauterine Pregnancy of 9.3 Weeks & Assigned EDD is 21 Oct – 2025 (As Per LMP).

Suggested NT scan at 12 weeks: 08/04/2025 $\pm$ 2 days
and anomaly scan at 19 - 21 weeks: 27/05/2025 $\pm$ 7 days


Dr. Saket Jain
M.D. Radiology (Mumbai)
Consultant Radiologist

Dr. M.K. Jain
M.D.
Consultant Sonologist

- समय - सुबह 9.00 बजे से शाम 6.00 बजे तक • रविवार 10 बजे से 1 बजे तक
- एम.आर.आई. 1.5 टेस्ला • 32 स्लाइस सीटी स्कैन • 4 डी कलर डॉपलर सोनोग्राफी • 2 डी इकोकार्डियोग्राफी • डिजिटल एक्स-रे
- This Report is not for MLC. • If any typing mistake Please Consult for Correction

realme 12 Pro 5G

Kiran