

भारत सरकार
Government of India

भारतीय विशिष्ट पहचान प्राधिकरण
Unique Identification Authority of India

नामांकन क्रम/ Enrolment No.: 0515/28402/01549

To
बिमला शर्मा
Bimla Sharma
D/O Kalluram Sharma
Kori Ghat Hoshangabad
Tejkumar Gour Ke Samne
Shastri Ward 1
Hoshangabad
Hoshangabad Madhya Pradesh - 461001
7489639839

Signature valid

Digitally signed by
UNIQUE IDENTIFICATION
AUTHORITY OF INDIA 05
Date: 2022.07.05:19:38
UTC



आपका आधार क्रमांक / Your Aadhaar No. :

3990 8455 1456

VID : 9137 4015 9026 6755

मेरा आधार, मेरी पहचान



भारत सरकार
Government of India



Issue Date: 16/03/2012



बिमला शर्मा
Bimla Sharma
जन्म तिथि/DOB: 01/01/1989
महिला/ FEMALE

3990 8455 1456

VID : 9137 4015 9026 6755

मेरा आधार, मेरी पहचान



DOCTOR'S ORDERS



399084551456

7778 5866 8998

Name..... Mrs. BIMLA SHARMA..... W/O MUKESH DIXIT..... O.P. No 202301200033

Age...34.Y./1 Sex.....F.....

Address WARD 25 RASULIA NARMADAPURAM

Hos. IP. No.....

Date 7489639839

RENEWED ON
03-02-25

ML- 34r.

BP- 110/70

PT CS - 8 1/24r (SJH)

Wt - 68kg

and gravid 9

Seed parents Amenorrhoea.

Imp 25/12/25

SON

d/o meakness

USG

- vertigo.

USK

- fever on 10th. :- 8 day.

RBS

USM

O/E

MC fair

4

- in Serum VP (5000) in stool

repeat after 15 day & release

446+101

PIA = Sck

G.A. 6 wks 5 day

Ans ①

17/10/25

Bldg cap

NDRL

PS for cap

Wid cap

CRP.

Adv

HBM +
Doubt (Malay)

(10-15 March)

PIA

3 day

1. Fol- 2+ 100

+ facinate 130

+ Embro nate SK 100

3 day

Sy. keogel c 200 300

Sy. cofabir D 200 300

1. Taxim 0130

+ parup 400 130

1. pen 130 7/3 day

+ mumbiv 130

He

SANKEE IMAGING CENTER

(A Unit of Advitiya Imaging And Medical Systems Pvt. Ltd.)

<FACILITIES>

1.5 TESLA DIGITAL MRI
HIGH SPEED MDCT

ANGIOGRAPHY
ULTRASONOGRAPHY

COLOR DOPPLER
DIGITAL X-RAY

PT. NAME	MRS. VIMLA SHARMA	AGE	32 /FEMALE
REF. DOCTOR	DR. BINDHU JOSEPH MADEM	DATE	04/04/2025

ULTRA SOUND EARLY PREGNANCY SCAN(NT-NB SCAN)

LMP - 25/12/2024

GA(LMP) -14w02d

GA(USG)-14w04d

EDD(USG)- 29/09/2025

Imaging findings

Gravid uterus with single intrauterine gestation sac is seen. Decidual reaction is adequate.

Fetal pole seen. Fetal placenta appears forming on anterior wall of uterus.

Fetal cardiac activity is visualized. Fetal heart rate measures 179 beats/min.

CRL measures 8.8 cm corresponding to 14 weeks and 05 day. BPD-2.8cm-15w01d.

FL- 1.5 cm- 14w03d.

Nuchal thickness within normal limit measures 1.1 mm. Nasal bone is visualized measuring within normal limit 2 mm.

Chorionic lining is smooth & regular. No evidence of choriodecidual separation seen.

Internal os is closed. Endocervical canal appears normal. Cervical length 3.6 cm.

Myometrium is normal. No obvious myoma noted.

No adnexal mass or ectopic seen.

No free fluid seen in POD.

Doppler study:

Uterine arteries: Both uterine arteries shows low resistant high diastolic flow pattern.

Umbilical artery: shows low resistant flow with end diastolic velocity above the baseline. The SD ratio measures 3.6.

Ductus venosus: Shows continuous forward flow with normal spectral pattern.

SANKET

IMAGING CENTER

(A Unit of Advitiya Imaging And Medical Systems Pvt. Ltd.)

<FACILITIES>

1.5 TESLA DIGITAL MRI	ANGIOGRAPHY	COLOR DOPPLER
HIGH SPEED MDCT	ULTRASONOGRAPHY	DIGITAL X-RAY

PT. NAME	MRS. VIMLA SHARMA	AGE	32 /FEMALE
REF. DOCTOR	DR. BINDHU JOSEPH MADEM	DATE	04/04/2025

ULTRA SOUND EARLY PREGNANCY SCAN(NT-NB SCAN)

LMP - 25/12/2024 GA(LMP) -14w02d GA(USG)-14w04d EDD(USG)- 29/09/2025

Imaging findings

Gravid uterus with single intrauterine gestation sac is seen. Decidual reaction is adequate.

Fetal pole seen. Fetal placenta appears forming on anterior wall of uterus.

Fetal cardiac activity is visualized. Fetal heart rate measures 179 beats/min.

CRL measures 8.8 cm corresponding to 14 weeks and 05 day. BPD-2.8cm-15w01d.

FL- 1.5 cm- 14w03d.

Nuchal thickness within normal limit measures 1.1 mm. Nasal bone is visualized measuring within normal limit 2 mm.

Chorionic lining is smooth & regular. No evidence of choriodecidual separation seen.

Internal os is closed. Endocervical canal appears normal. Cervical length 3.6 cm.

Myometrium is normal. No obvious myoma noted.

No adnexal mass or ectopic seen.

No free fluid seen in POD.

Doppler study:

Uterine arteries: Both uterine arteries shows low resistant high diastolic flow pattern.

Umbilical artery: shows low resistant flow with end diastolic velocity above the baseline. The SD ratio measures 3.6.

Ductus venosus: Shows continuous forward flow with normal spectral pattern.

Exam Date: 04.04.2025 05:09:54PM



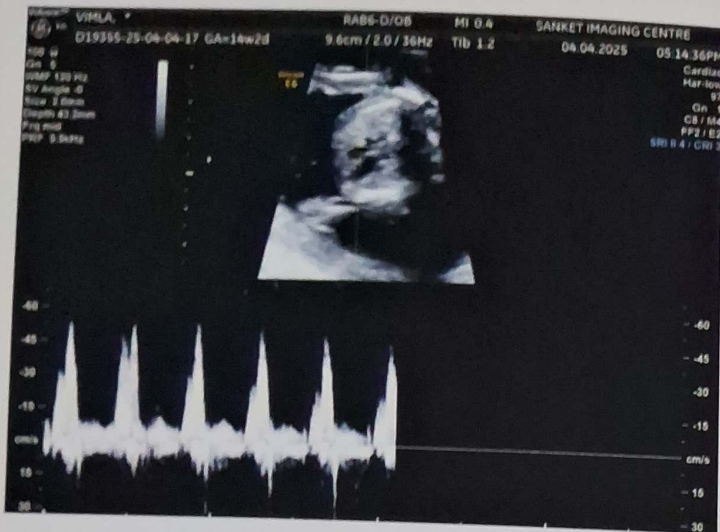

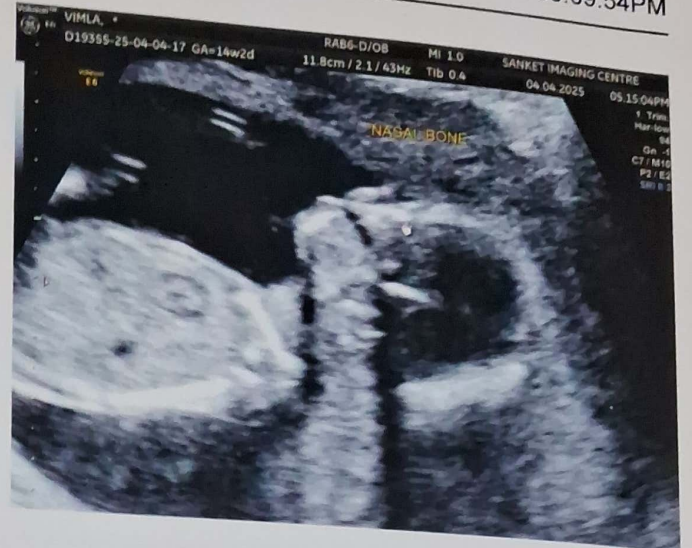

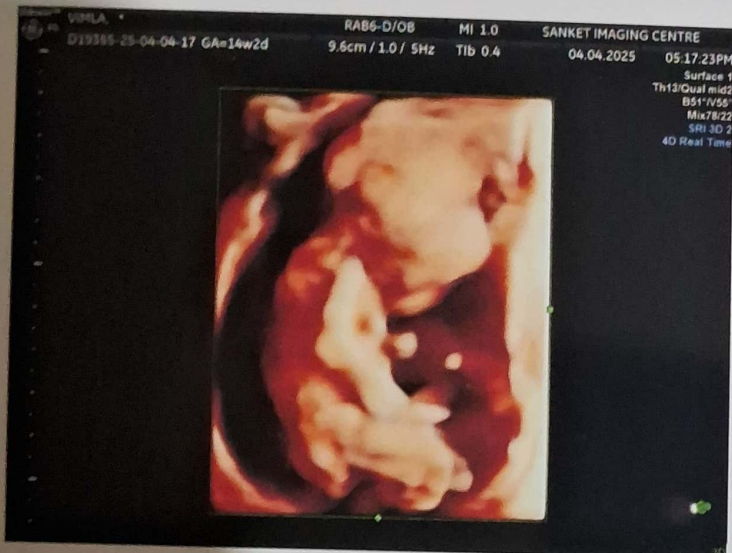

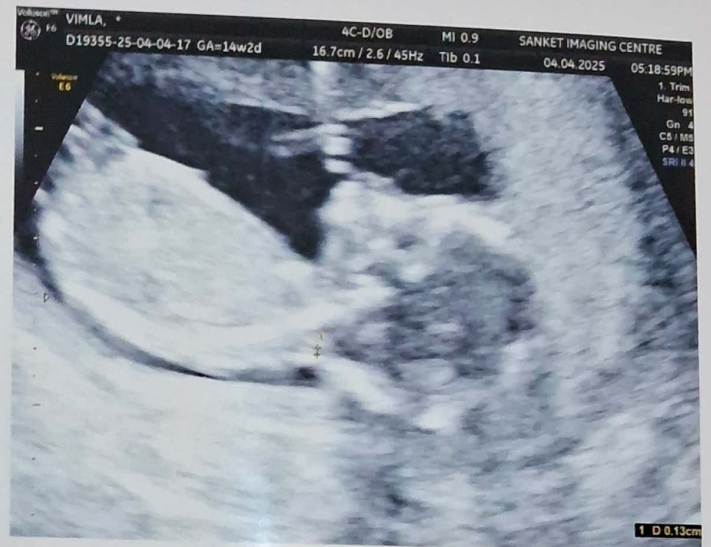

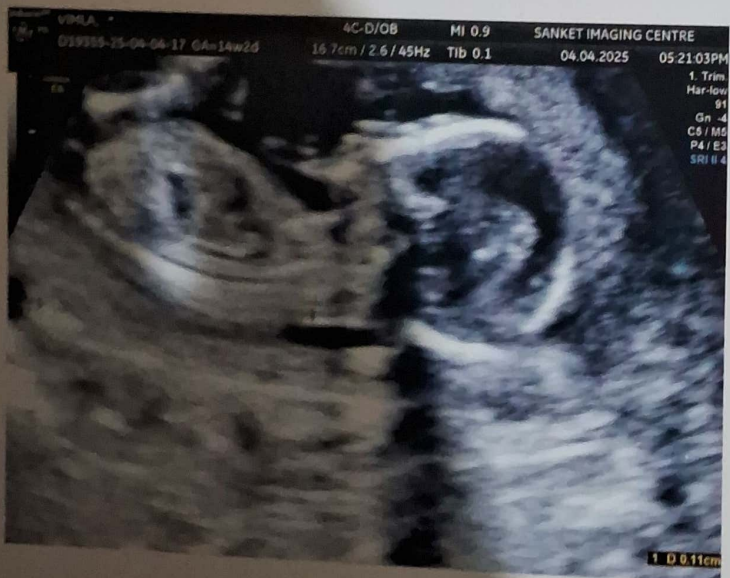

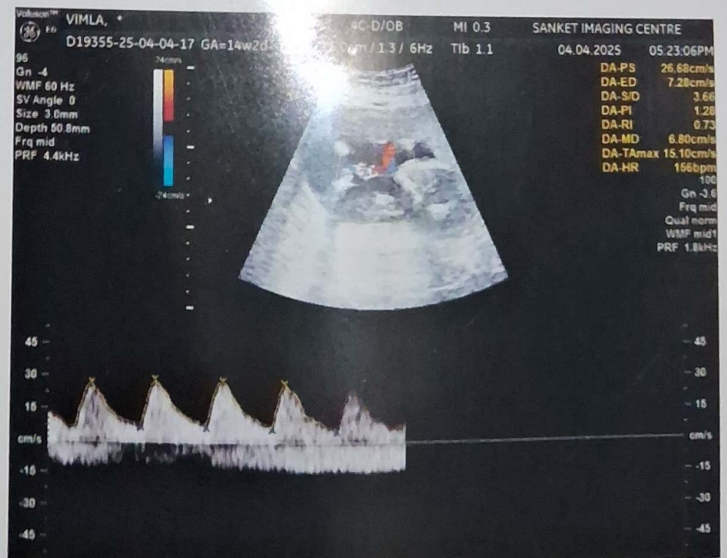

ID: D19355-25-04-04-17

