

Deepa Nandini Sahu 30/12

Weight - 56 kg

Height - 5.2 inch

Pt. Name : Mrs. DEEPANJALI SAHU

Ref. By : Dr. Mrs. ANUSHREE PADEGAONKAR (MBBS, DNB, DGO, FCG)

Age/Sex : 30 Yrs/F

Date : 15/04/2025

OBSTETRIC SONOGRAPHY REPORT (N.T. SCAN)

Indication No:- 10

(Detection of chromosomal abnormalities, fetal structural defects and other abnormalities and their follow up).

LMP : 20/01/2025

GA : 12 WKS 1 DAY

EDD : 27/10/2025

There is a single, live, intrauterine foetus is seen with variable presentation at the time of examination.

Cardiac pulsations are visualized normal. FHR: 142 b/min

Foetal Movements : (++) Visualized normal.

The CRL = 44.8 mm = 11 wks 2 days. (1.4 % ILE)

The BPD = 16.4 mm = 12 wks 3 days. (30 % ILE)

The corrected E.D.D. is 31/10/2025 (+/- 1 wks). (Previous report)

Placenta is located anterior in upper uterine segment & shows grade 1 Maturity.

Amniotic fluid is adequate for gestational age.

Cervix appears normal. Cervical length is 4.1 cm. Internal os is closed.

EVALUATION FOR FETAL ANATOMY

Nuchal translucency measures 0.6 mm.

Nasal bone visualized.

Ductus venosus show normal flow, no pulsatile flow seen.

Intracranial structures appears normal.

Spine appears normal. No e/o significant open neural tube defect.

Fetal face appears normal.

Abdominal situs appears normal.

Bladder appears normal.

All four limbs are visualized.

P.T.C

Page 1/2

DIAGNOSTIC CENTER

Opp. CIMS Main Gate, Bilaspur (C.G.) 495 001 Mo.: 9755230012 (Clinic)

DR. MAMTA SAHU
MBBS, DMRD
Consulting Radiologist
Reg. No. CGM/DR/2003

UTERINE ARTERY

- Rt Uterine artery- S/D ratio is 6.0 & PI is 2.3 (increased)
- Lt Uterine artery- S/D ratio is 3.8 & PI is 1.7 (increased)
(Mean PI is 2.0 (increased))
- No dichotic notch seen in each uterine artery

**IMPRESSION:- SINGLE, LIVE, INTRAUTERINE FETUS SEEN WITH VARIABLE PRESENTATION
AT THE TIME OF EXAMINATION WITH SONIC MATURITY OF 11-12 WKS.**

- MEAN UTERINE PI IS INCREASED. (SCREEN POSITIVE FOR PIH)

Suggested follow up at 18-20 wks for detailed evaluation of fetus.

Thanks for reference.

All measurements including estimated fetal weight are subjected to statical variation.

Not all anomalies can be detected on sonography.

Declaration :- I Dr. Mamta Sahu declare that while conducting usg of Mrs. Deepanjali Sahu, W/o Mr. Vikram Sahu, I have neither detected nor disclosed the sex of her foetus to anybody in any manner. Please intimate us if any typing mistakes and send the report for correction within 5 days.


Dr. Mrs. Mamta Sahu
DMRD

Page 2/2

**PRE-NATAL SEX
DETERMINATION
IS NOT DONE HERE**

ULTRASOUND DIAGNOSIS IS BASIS ON APPEARANCE OF GRAY SCALE SHADES, AND IT IS ALSO AFFECTED BY 1 PITFALLS. HENCE IT SUGGESTED TO CO-RELATE ULTRASOUND OBSERVATION WITH CLINICAL AND OTHER INV FINDING TO REACH THE FINAL DIAGNOSIS. NO LEGAL LIABILITY IS ACCEPTED. NOT FOR MEDICO-LEGA





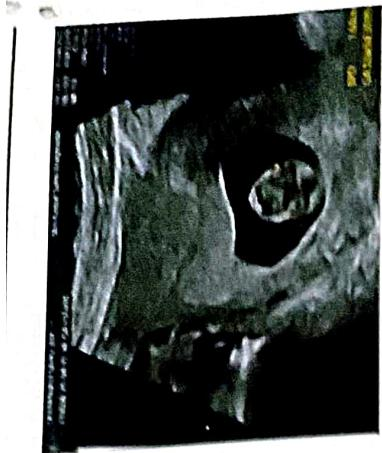

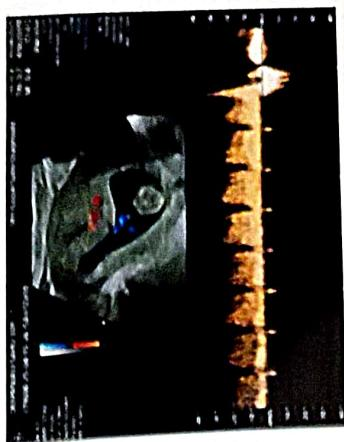

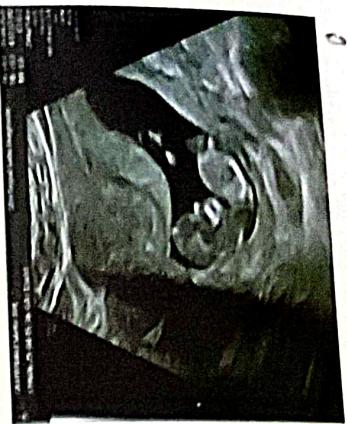

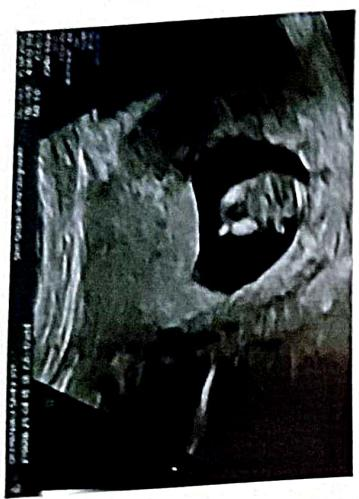

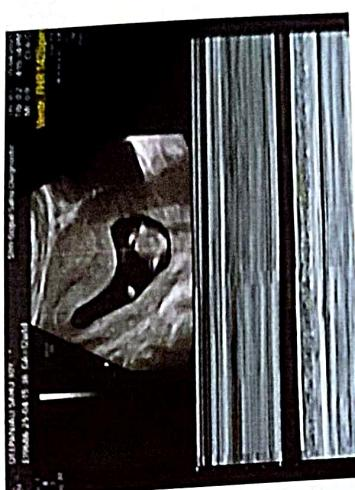

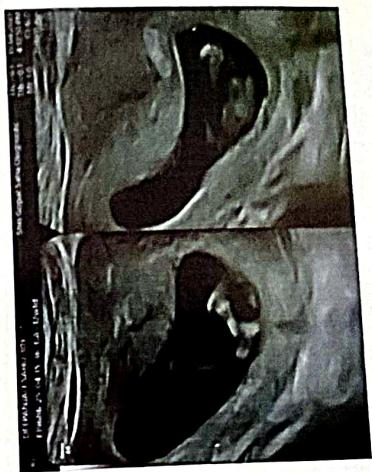

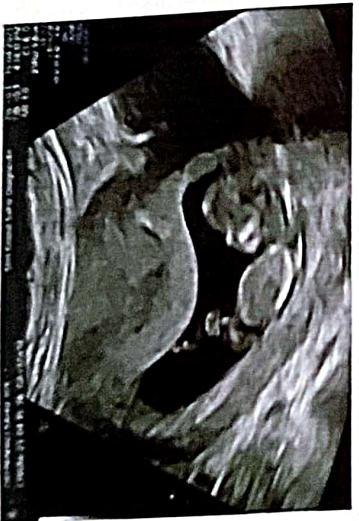

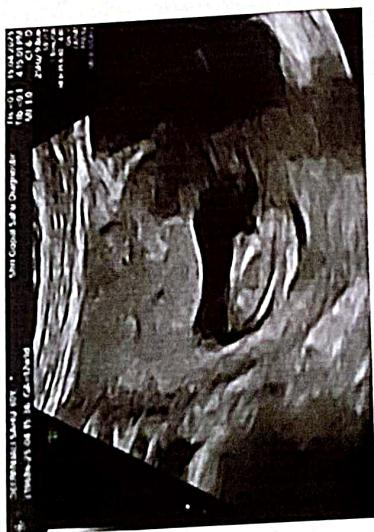

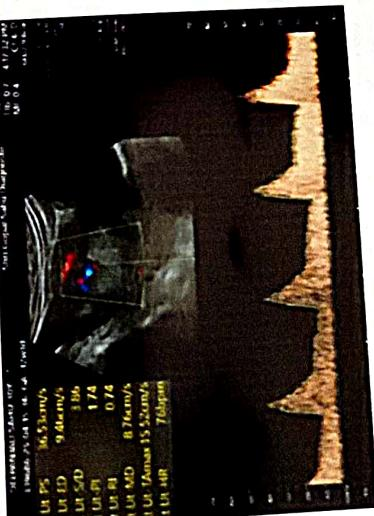

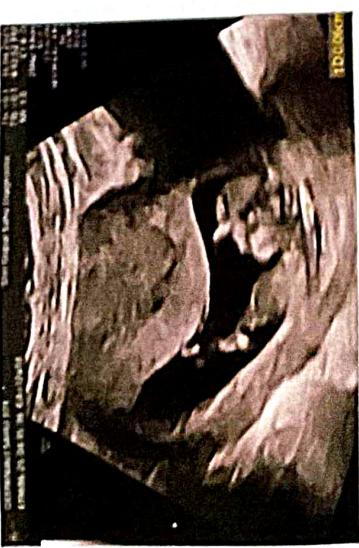

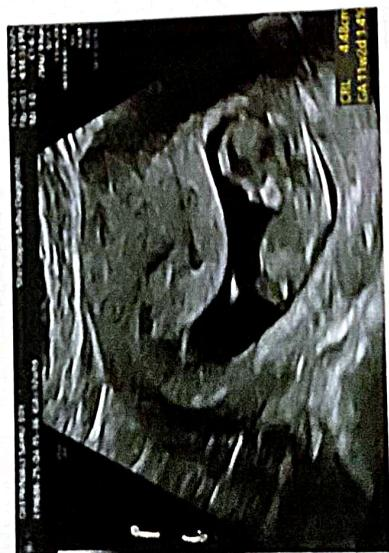

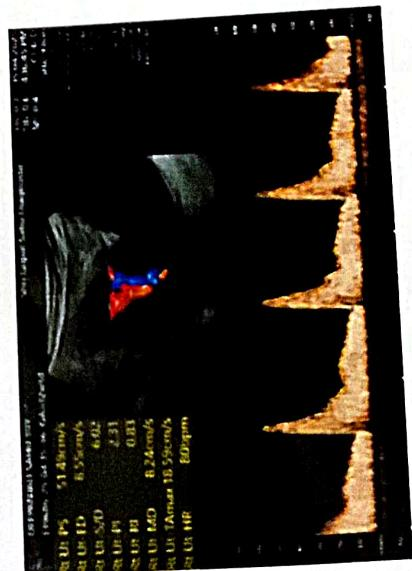

भारत सरकार

Government of India



दीपांजलि

Deepanjali

जन्म तिथि / DOB : 12/12/1994

महिला / Female



6234 7806 5108

आधार पहचान का प्रमाण है, नागरिकता का नहीं।
Aadhaar is a proof of identity, not of citizenship

6234 7806 5108

मेरा आधार, मेरी पहचान



भारतीय विशिष्ट पहचान प्राधिकरण

Unique Identification Authority of India



पता: विक्रम साहू, वार्ड नं. १८, कुदुंड, तिलक नगर, बिलासपुर(म. कप), बिलासपुर, छत्तीसगढ, 495001



Address: VIKRAM SAHU, WARD NO. 18, KUDUDAND, TILAK NAGAR, Bilaspur(m. Corp), Bilaspur, Chhattisgarh, 495001

6234 7806 5108

1947

help@uidai.gov.in

www.uidai.gov.in