

जगदाळे मामा हॉस्पिटल, बारशी

डॉ. शिवाजी चं. साडेकर

• कन्सल्टिंग •

एम.बी.बी.एस.एम.एस. (OBGY)

स्त्रीरोग व प्रसुतिशास्त्र तज्ञ

वन्ध्यत्व निवारण आणि लॅपरोस्कोपिक सर्जन

Reg. No. 2014/05/2071

वेळ:- स.९.०० ते २.००, सायं.६.०० ते ८.००



मातृत्व इन्फर्टिलिटी क्लिनिक
नरेंद्र कॉम्पेक्स, तलाठी कार्यालयासमोर,
अलिपूर रोड, बारशी.
मो. नं. 9403709944

Pt. Name :- Rytomula. Jadhav

Date 5/4/2025

Address :- Weight Age 64/f

Rx

9673011654

Adv

uterus, Cervix, & polip for

HPR

32456427

50-018

[Signature]

Dispensed :

Date :

Pharmacist:

Name of Pharmacy City :

Mr. Mrs. RATNMALA JADHAV

REF. BY: Dr. SADEKAR SHIVAJI, MBBS, MS (OB/GY)



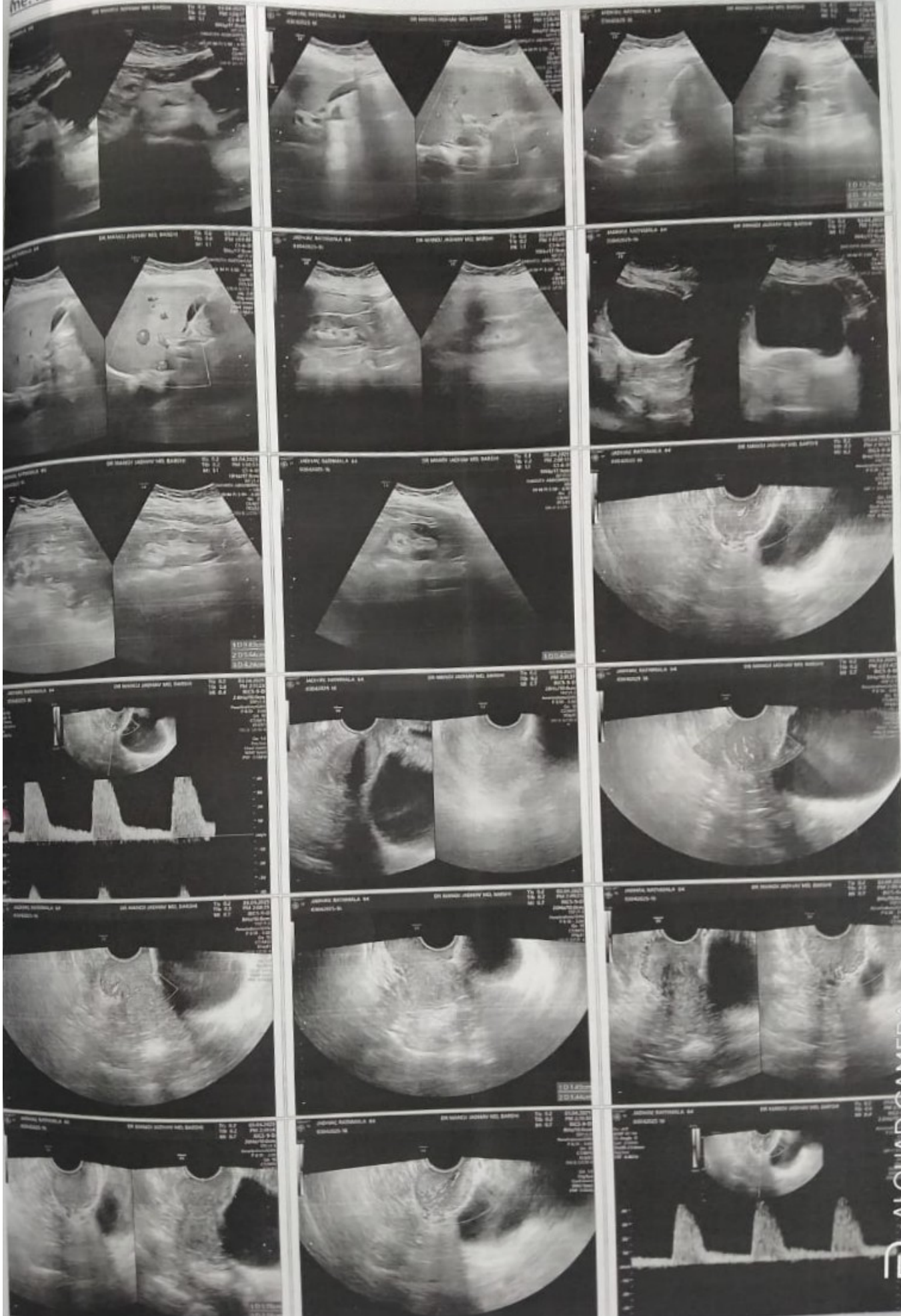

2025/04/0

ALQUAD CAMERA
Shot by Saurabh



Shri Shivaji Shikshan Prasarak Mandal, Barshi
Jagdale Mama Hospital, Barshi.

Karmveer Nagar, Barshi - 413411, Dist. Solapur
Ph : 02184-02184-229963, 229964 Mob: 880-628-6565/6767
Email : jmhbarshi@yahoo.in, jmhbarshi.com



DEPARTMENT OF RADIODIAGNOSIS

PATIENT NAME	: MRS. RATNMALA JADHAV	AGE/SEX	: 64 Years/F
REF. BY	: DR. SADEKAR SHIVAJI, MBBS, MS (OB/GY)	DATE	: 03-Apr-25

Ultrasonography Of Whole Abdomen

Clinical Profile: Pain in abdomen

Liver: Is normal in size 13.2 cm, shape and echotexture. No focal or diffuse lesion seen. IHBR'S and CBD are normal in appearance.

Portal vein: is normal in size, hepatopetal flow.

IVC and Aorta: size is normal, respiratory variations normal.

Gall bladder: lumen is well distended and echofree. No calculus or sludge is seen.

Spleen: Is normal in size 9.8 cm, shape and echotexture. No focal lesion seen. Splenic vein – normal.

Pancreas: Is normal in size and echotexture. No retroperitoneal/para-aortic lymphadenopathy.

No free fluid seen in peritoneal cavity.

Right kidney: appear normal in size 9.2 x 4.0 cm, shape and echotexture. Cortical thickness and corticomedullary differentiation normal. No calculus seen. No hydronephrosis.

Left kidney: appear normal in size 9.6 x 4.2 cm, shape and echotexture. Cortical thickness and corticomedullary differentiation normal. **4.2 mm sized calculus seen at upper calyx. Minimal fullness of left renal PCS seen.**

Urinary bladder: Shows normal uniform wall thickness and echofree lumen.

Uterus: is seen at the lower position with respect to the urinary bladder s/o Uterine prolapse. Cervix is enlarged (3.7 x 2.5 x 3.4 cm), heterogeneous with increased vascularity on color doppler. 1.4 x 1.4 cm sized anterior wall intramural fibroid is seen.

Both ovaries: Atrophic.

No adnexal mass lesion / collection noted. No free fluid is seen in cul-de-sac.

IMPRESSION:

- LEFT RENAL UPPER CALYCEAL NON-OBSTRUCTING CALCULUS. MINIMAL FULLNESS OF LEFT RENAL PCS SEEN.
- UTERUS IS SEEN AT THE LOWER POSITION WITH RESPECT TO THE URINARY BLADDER S/O UTERINE PROLAPSE. CERVIX IS ENLARGED (3.7 x 2.5 x 3.4 CM), HETEROGENEOUS WITH INCREASED VASCULARITY ON COLOR DOPPLER. (FOR HP CORRELATION). ANTERIOR WALL INTRAMURAL FIBROID OF SIZE 1.4 x 1.4 CM.
- LIVER, GB, SPLEEN, PANCREAS, RIGHT KIDNEY AND URINARY BLADDER SHOW NO ABNORMALITY.

Thanks for the reference,
With regards,

Dr. Manoj B. Jadhav
MBBS, MD (RAD), DNB, MNAMS, DICR, EDIR
Consultant Radiologist
Fellow in Fetal Medicine (Bangalore)
FME (UK) Certified (11-13 weeks scan)