

जगदाळे मामा हॉस्पिटल, बारशी

डॉ. शिवाजी चं. साडेकर

एम.बी.बी.एस.एम.एस. (OBGY)

स्त्रीरोग व प्रसूतिशास्त्र तज्ञ

बंधत्व निवारण आणि लॅपरोस्कोपिक सर्जन

Reg. No. 2014/05/2071



• कन्सल्टिंग •

मातृत्व इन्फर्टिलिटी क्लिनिक

नरेंद्र कॉम्प्लेक्स, तलाठी कार्यालयासमोर,

अलिपूर रोड, बारशी.

मो. नं. 9403709944

8767212842

वेळ:- स.९.०० ते २.००, सायं.६.०० ते ८.००

Pt. Name :- Sangita Gaikwad

Date 11/4/2025

Address :- Weight Age

49/F

Rx

Uterus, cervix, ovaries,
ovarian cyst & Appendice

50-018

B2457003

uterus, cervix, ovarian cyst.

B2456972

(Appendix).

Dispensed :

Date :

Pharmacist:

Name of Pharmacy City:



Name: **MS. SANGITA GAIKWAD**
Sex: **FEMALE** ABO
Age: **48 Years**

Ref By: **Dr. VARSHA DEVDATTA MORE, MBBS, DPM, DGO**
Age: **48 Years**
Date: **02-Jan-25**

ULTRASONOGRAPHY OF ABDOMEN & PELVIS

LIVER: - Normal in size, shape & echotexture. No IHBRD. No hepatic mass lesion seen. No common bile duct dilatation. Hepatic veins are normal. No focal hepatic lesions. No Portal vein dilation seen.

GALL BLADDER: - Normally distended. Wall thickness appears normal. No calculi seen. No pericholecystic collection seen.

PANCREAS: - Normal in size, shape and echotexture. No pancreatic duct dilatation seen. No mass lesion seen.

SPLEEN: - Normal in size shape and echotexture

RIGHT KIDNEY: - Normal in size, measures 9.7 x 3.7 cm, shape & location. Cortical echogenicity is normal. Corticomedullary differentiation is maintained. No pelvicalyceal system dilatation seen. No calculi no SOL, perinephric space appears normal,

LEFT KIDNEY: - Normal in size, measures 10.4 x 3.8 cm, shape & location Cortical echogenicity is normal Corticomedullary differentiation is maintained. No pelvicalyceal system dilatation seen. No calculi seen. No SOL, perinephric space appears normal
Aorta, IVC & paraaortic area appears normal.

BLADDER: - Wall thickness normal. Wall is regular & smooth. No trabeculations No diverticuli seen. Both ureterovesical junctions are normal. PVR 25 cc

BOWEL: - No bowel wall thickening seen, no edema

UTERUS: Anteverted, anteflexed. Normal in size shape echotexture measures 7.2 x 3.4 x 4.3 cm, Endometrial 6 mm thickness normal.

OVARIES :- A large cystic lesion measuring 15.0 x 8.9 x 13.9 cm (volume 981 cc) seen in right ovary. Multiple septation seen in the lesion. No solid area seen. No fat containing area seen. Minimal echoes seen in the fluid inside the cyst. No calcification. vascularity seen in the separate and periphery of the cyst.

Left ovary is normal in size shape and echotexture

No free fluid in peritoneal cavity

IMPRESSION: -

A LARGE CYSTIC LESION WITH MULTIPLE SEPTATION SEEN IN RIGHT OVARY.

Adv CECT abdomen & CA 125

Suggest clinico-pathological correlation and further evaluation. With regards

Dr. Raghendra Jayam Anvekar
MBBS, DMRD, DNB (Radiodiagnosis)
Reg.no.- 2003/01/117
Jaysmith Imaging Centre

KONRAD KAMNETA



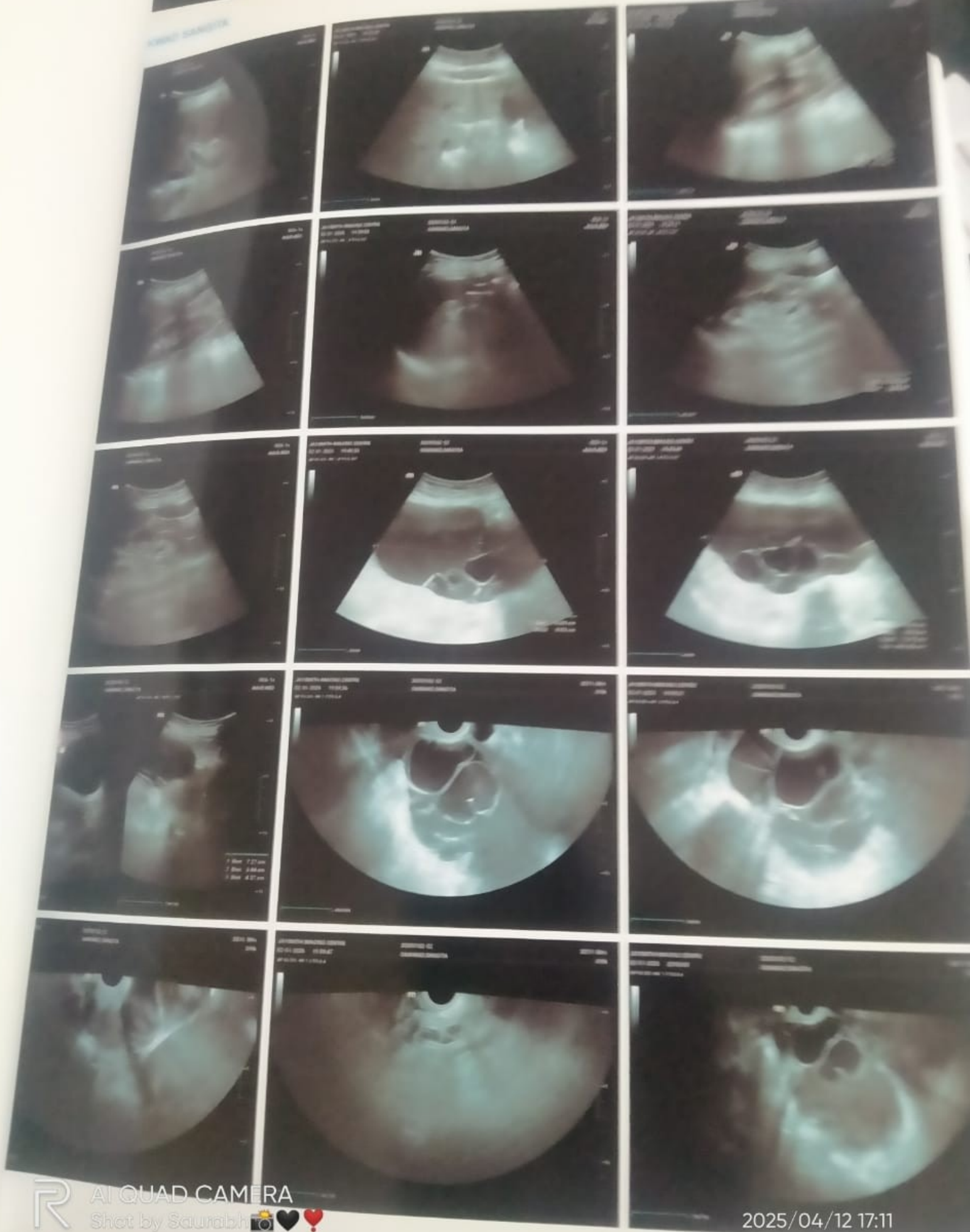

AI QUAD CAMERA
Shot by Saurabh

2025/04/12 17:11



AI QUAD CAMERA
Shot by Saurabh 📷 ❤️ ❤️

2025/04/12 18:30



TEST REQUISITION FORM (TRF)



Patient Details (PLEASE FILL IN CAPITAL LETTERS ONLY):

Name: Sangita Gaikwad.

Age: 49 Yrs: _____ Months: _____ Days: _____

Sex: Male ☐ Female ☒ Date of Birth: ☐☐☐☐☐☐☐☐☐☐

Ph: _____

Client Details:

SPP Code: 50-018.

Customer Name: _____

Customer Contact No: _____

Ref Doctor Name: Shivaji Sadekar.

Ref Doctor Contact No: _____

Specimen Details:

Sample Collection date: _____	Specimen Temperature: _____	Sent	Frozen (<-20°C) ☐	Refrigerator (2-8°C) ☐	Ambient (18-22°C) ☐
Sample Collection Time: _____ AM / PM		Received	Frozen (<-20°C) ☐	Refrigerator (2-8°C) ☐	Ambient (18-22°C) ☐

Test Name / Test Code

Sample Type

SPL Barcode No

Small HPR
[Appendix]

Tissue

B2456972

Clinical History:

No. of Samples Received: _____
Received by: _____

Note: Attach duly filled respective forms viz. Maternal Screening form (for Dual, Triple & Quad markers), HIV consent form, Karyotyping History form, IHC form, HLA Typing form along with TRF.



TEST REQUISITION FORM (TRF)



Patient Details (PLEASE FILL IN CAPITAL LETTERS ONLY):

Name: Sangita Gaikwad

Age: 49 Yrs: _____ Months: _____ Days: _____

Sex: Male ☐ Female ☒ Date of Birth: ☐☐☐☐☐☐☐☐☐☐

Ph: _____

Client Details:

SPP Code: 50-018

Customer Name: _____

Customer Contact No: _____

Ref Doctor Name: Shivaji Sadekar.

Ref Doctor Contact No: _____

Specimen Details:

Sample Collection date: _____	Specimen Temperature: _____	Sent	Frozen (<-20°C) ☐	Refrigerator (2-8°C) ☐	Ambient (18-22°C) ☐
Sample Collection Time: _____ AM / PM		Received	Frozen (<-20°C) ☐	Refrigerator (2-8°C) ☐	Ambient (18-22°C) ☐

Test Name / Test Code

Sample Type

SPL Barcode No

Extra Large HPR

Big Tissue B2457003

① Ovarian Cyst
② Uterus & Cervix.

Small Tissue

Clinical History:

No. of Samples Received: _____
Received by: _____

AI QUAD CAMERA
Shot by Saurabh

2025/04/12 18:50



AnyScanner