

SEVEN HILL DIAGNOSTICS

FREE ADIK 027Y / F

17 Apr 2025 Study : OB



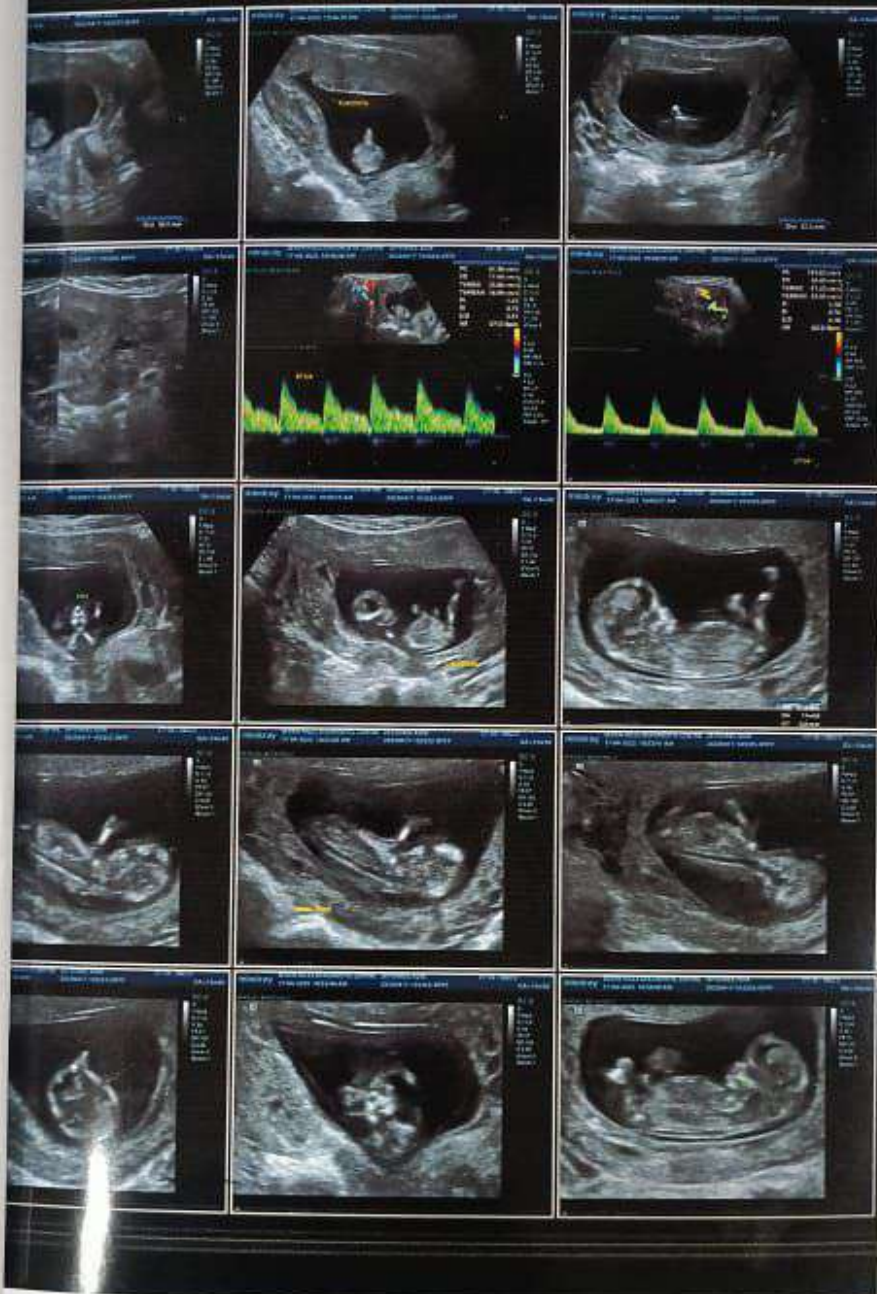

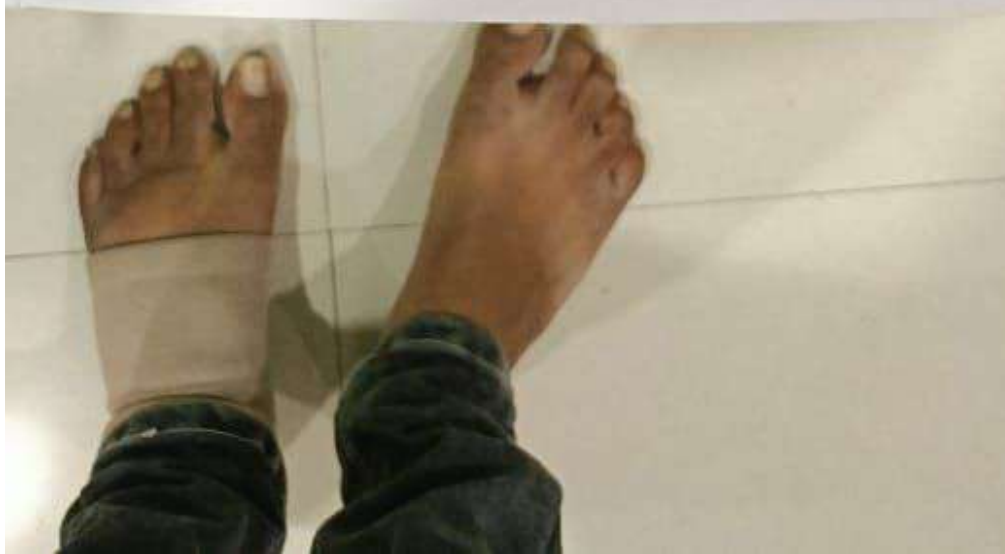

Patient ID:	196494	Patient Name:	JAYSHREE ADIK
Age:	27 Years	Sex:	F
Referring Physician:	DR. PRATIBHA CHAVAN	Study Date:	17-Apr-2025

OBSTETRIC SONOGRAPHY

LMP: 13/01/2025

LMP EDD: 20/10/2025

AGA by LMP: 13 weeks 3 days.

There is a single intrauterine gestation seen.
Fetal pole showing good cardiac activity is noted.
FHR is 168 bpm.
CRL measures 5.32 cm, corresponding to gestational age of 12 weeks and 0 days.
EDD by USG is 30/10/2025
Fetal calvarial mineralization appears adequate.
Nasal bone seen and appears normal.
Nuchal translucency measures 0.8 mm.
Ductus venosus is identified and shows normal flow pattern.
All four limbs are well seen. Stomach bubble and urinary bladder are seen.
Spine appears normal. No evidence of tricuspid regurgitation.
Cervix measures 30 mm. Internal os is closed.
No obvious adnexal pathology seen.
The placenta is anteriorly seen.
The liquor is normal; deepest vertical pocket measures 32 mm.

Blood vessels	RI	PI	S/D
Right uterine artery	0.72	1.31	3.51
Left uterine artery	0.76	1.78	4.18

Mean PI of uterine arteries: 1.54- Normal.

IMPRESSION:-

Early single live intrauterine pregnancy of 12 weeks and 0 days gestation (gestational age assigned as per CRL). No obvious structural anomaly noted at present.

Advice: TIFFA scan at 19-20 weeks.

Dr. Parag Kondekar
(Consultant Radiologist)

Dr. Priyanka Pansambal
(Consultant Radiologist)

Dr. Shruti Deshmukh
(Consultant Radiologist)

Dr. Jaya Shingare
(Consultant Radiologist)

SEVEN HILL DIAGNOSTICS

17 Apr 2025 Study : OB

CHK 02TV1 F

