

Name: MRS. DEEPTI LAMBE  
 Ref by: DR. SHRADDHA GALGALI

 Age/Sex: 29 yrs./ FEMALE  
 Date: 19/04/2025

USG NT SCAN

L.M.P: 21/01/2025

GA by LMP: 12 weeks 4 days

EDD by LMP: 28/10/2025

This examination shows a single viable foetus in variable position. Fetal cardiac activity and movements are present. HR = 168 bpm. Amount of liquor is normal.

The placenta is posterior in position. There is no evidence of placenta praevia. The internal os is closed. Cervical length is – 3.9cms.

NT measures –1.2mm (WNL)

Nasal bone is well seen.

Fetal head and spine appears normal at this gestation.

Single stomach bubble seen. No evidence of echogenic bowel.

Tricuspid waveform appears normal.

Three vessel umbilical cord seen. Ductus venosus shows normal flow.

Bilateral uterine arteries Doppler shows PI value of 0.95 on right side and 0.92 on left side with average PI value of 0.93 (normal).

Foetal parameters are as follows:

CRL: 6.38cms corresponding to 12 weeks 5 days

GA by USG: 12 weeks 5 days

EDD by USG: 27/10/2025

IMPRESSION:

Single live intrauterine gestation of 12 weeks 5 days maturity in variable lie.

Suggest – Follow-up for anomaly scan at 18-20 weeks.

(Note: All congenital anomalies cannot be detected on ultrasonography)

I, Mrs. DEEPTI LAMBE declare that by undergoing ultrasonography / image scanning etc. I do not want to know the sex of my foetus.



Signature/Thumb Impression of pregnant woman

I, Dr. SUHAS KATHURIA declare that during the examination, I have neither detected nor disclosed the sex of the foetus to anybody in any manner. All measurements are subject to statistical variations. Not all anomalies can be detected on sonography.)

 Dr. Suhas S. Kathuria  
 MBBS DMRE  
 Consultant Radiologist  
 MMC 26/10/2018

  
  DR. SUHAS KATHURIA  
 CONSULTANT RADIOLOGIST

Note: The findings should always be considered in correlation with clinical and other investigation findings where applicable. It is only a professional opinion. Not valid for medico-legal purposes.

- 3D & 4D Sonography
- 2D Echo
- Colour Doppler
- Fetal Imaging



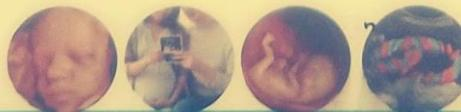

Timing : 10:00 am - 9:00 pm  
 Sunday : 10:00 am - 3:00 pm

Contact No. : 98906 53224 | Email : diagnosticsinfinity@gmail.com

Shop No. 2, Swaraj Landmark Society, Beside HDFC ATM, Near Balaji Temple, Koyatewasti, Punawale, Pune - 411033.



