

Patient ID: 2015040089
Name: Mrs. STEMA ASHOKCHAND SANCHEZI
Age: 65 Y
Sex: F
Date: 21-Apr-2025

Ref By: SELF
Study: Endoscopy
Examined By: Dr. Nitin Borse
DM (Gastroenterology) DNB(Gastroenterology)



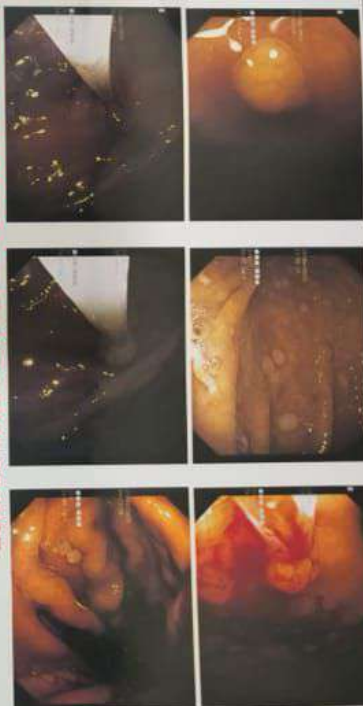

UPPER G I ENDOSCOPY + POLYPECTOMY REPORT

MULTIPLE GASTRIC POLYTPS NOTED IN FUNDUS AND BODY
POLYPECTOMY DONE WITH HOT AND COLD SNARE
THE PROCEDURE WAS UNEVENTFUL

Dr. Nitin Borse
DM (Gastroenterology) DNB(Gastroenterology)



TEST REQUISITION FORM (TRF)



Patient Details (PLEASE FILL IN CAPITAL LETTERS ONLY):

Name: Seema Sancheti

Age: 65 Yrs Months Days

Sex: Male ☐ Female ☒ Date of Birth: ☐ ☐ ☐ ☐ ☐ ☐

Ph:

Client Details:

SPP Code:

Customer Name:

Customer Contact No:

Ref Doctor Name:

Ref Doctor Contact No:

Specimen Details:

Sample Collection date:

Sample Collection Time:

AM / PM

Specimen Temperature:

Sent

Frozen ($< -20^{\circ}\text{C}$) ☐

Refrigerator ($2-8^{\circ}\text{C}$) ☐

Ambient ($18-22^{\circ}\text{C}$) ☐

Received

Frozen ($< -20^{\circ}\text{C}$) ☐

Refrigerator ($2-8^{\circ}\text{C}$) ☐

Ambient ($18-22^{\circ}\text{C}$) ☐

Test Name / Test Code

Sample Type

SPL Barcode No

Test = Small biopsy
Specimen = Gastric polyp.

History = Acidity and gastric
distension .. many years.

Clinical History:

Upper GI endoscopy report attached.

No. of Samples Received:

Received by:

Use Attach only blood request form for: Maternal Screening Sample for Dual (HIV & CD4 markers), HIV consent form, Karyotyping History form, HCG form & A.T. Spig form along with TRF