SK Samreen Sameer

Height - 143 CM

Weight - 51 Kg

Date of Birth -  
05/06/2002



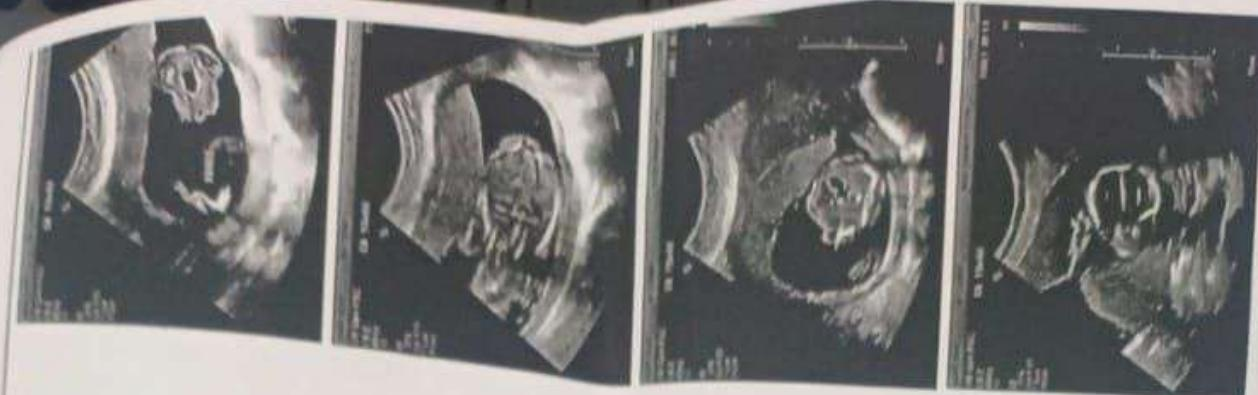

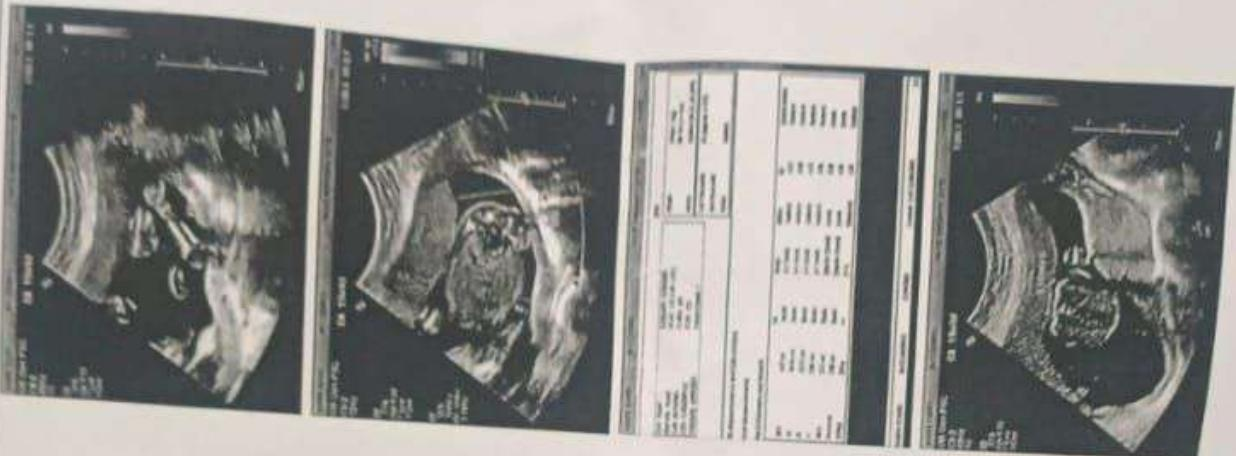

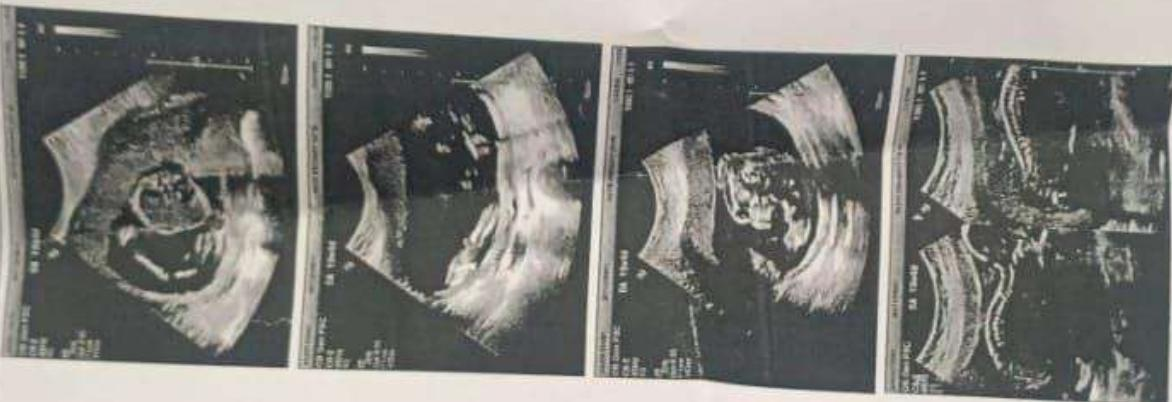

x of



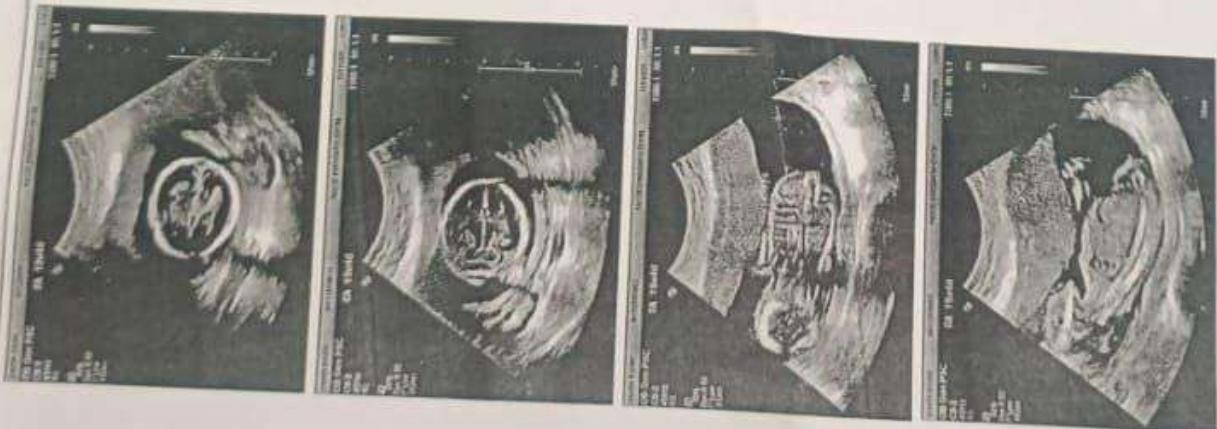

hojane  
E.

# PACHOD SONOGRAPHY & X-RAY CENTER

Sonography-Colour 3D/4D, Digital X-ray

Dr. Sambhaji T. Bhojane

M.B.B.S., D.M.R.E. (Mumbai) Radiologist & Ultrasonologist

Daily Time : 9.30 am to 6.00 pm

Name: Mrs. Samria Saini Shah  
SCV: 4

Date: 21-Apr-2025

Study: OBSTETRIC

Ref By: Dr. Ananta Khaire SIR

## USG OBSTETRICS

LMP : 05/12/2024 GA [LMP] - 19 WKS 4 D EDD [LMP] - 11/09/2025  
GA [USG] - 19 WKS 0 D EDD AS PER PREVIOUS [USG] - 22/09/2025

E/O SINGLE LIVE INTRAUTERINE PREGNANCY WITH CHANGING PRESENTATION AND LIE.

-INTERNAL OS IS CLOSED AND NO FLUID IN CANAL CERVICAL LENGTH -NORMAL

-PLACENTA ANTERIOR , GRADE I MATURITY

-LIQUOR IS ADEQUATE FOR THIS GESTATION

-MOVEMENTS AND CARDIAC ACTIVITY REGULAR

HEART RATE- 144 BPM

### ANAMOLY EVALUATION

1] FACE AND EYE BALLS APPEAR NORMAL ON USG.

2] VENTRICULAR SYSTEM NODILATED .CEREBELUM AND MIDLINE STRUCTURES ARE NORMAL.

3] 4 CHAMBERED HEART SEEN.

4] ANTERIOR ABDOMINAL WALL & THORACIC CAGE IS NORMAL. STOMACH SEEN AND NORMAL.

5] KIDNEYS/ BLADDER ARE NORMAL.

6] SMALL BOWEL LOOPS APPEARS NORMAL IN ECHOTEXTURE.

7] SPINE SEEN & APPEARS NORMAL.

8] ALL 4 EXTRIMITIES ARE SEEN AND SONOGRAPHICALLY NORMAL

ECHOGENIC INTRACARDIAC FOCUS IS NOTED IN LEFT VENTRICLE

### BIOMETRY

BPD	44	mm	19	Wks	3	Days
HC	164	mm	19	Wks	2	Days
AC	124	mm	18	Wks	1	Days
FL	28	mm	18	Wks	6	Days
F.W.		gm				

EFW-244 GM ,APPROX

IMPRESSION - SINGLE LIVE INTRAUTERINE PREGNANCY OF 19 WEEKS WITH CHANGING

PRESNTATION

SUBOPTIMAL SCAN DUE TO MATERNAL ABDOMINAL FAT

ADV- SERUM MARKER, DETAILED FETAL ECHOCARDIOGRAPHY SCAN AT 24 WEEKS, FOLLOW UP USG FOR EVOLVED ANAMOLY

I hereby declare that, I have neither detected nor disclosed sex of fetus to anybody in any manner, All anomalies can not be ruled out due to fetal position, liquor, maternal fat, infection, etc, this is not fetal echocardiography scan, all measurements including estimated fetal weight are subject to

Dr. Sambhaji T Bhojane  
M.B.B.S.,D.M.R.E.

Near Pachod Bus Stand, Behind Bhojane Multi Speciality Hospital

Pachod, Tq. Palthan Dist. Chh. Sambhaji nagar. Ph.: 02431-295549 Mob.: 8767078575

22/4/25

SK SAMREEN  
SAMEER 23 IF

Qardiyal MARKER  
Test

Height - 143 CM

weight - 51 KG

Date of Birth

05/06/2002

B2478854