



DEPARTMENT OF RADIODIAGNOSIS AND IMAGING

NAME : MRS.BHAGYASHREE
AGE : 25 YR / F
REF BY : LMH

DATE : 25/04/2025
L.M.P. 05/02/2025

**ULTRASOUND OF PELVIS 1ST TRIMESTER SCREENING
(N.T. SCAN)**

Uterus is anteverted & contains a **gestation sac** of **6.2 cms. mean diameter**, corresponding to **12 weeks** of gestation.
It contains a live embryo of **5.0 cms. crown to rump length**, which corresponds to **12 weeks 1 Days** of gestation.

Fetal cardiac activity - REGULAR 154 B/M.

Nuchal fold thickness - 0.11 cm
With normal ductus flow
Nasal bone present.

Internal OS is closed. Cervical length - 4.9 cm .
Good decidual reaction is seen.

No evidence of chorionic haemorrhage is seen. Myometrial echoes are uniform. Cervix and vagina are normal. Both ovaries show normal size, shape and echogenicity.

There is no mass lesion in the pelvis.
No evidence of fluid is seen in pouch of Douglass.
Urinary bladder shows normal shape and contour.
Both iliac fossae do not reveal any mass lesion.

IMPRESSION :-
SINGLE LIVE INTRAUTERINE FETUS OF SONIC GES.
AGE- 12 WKS 1 Days .
WITH NO OBVIOUS ABNORMALITY NOTED.

(E.D.D. - 11/11/2025)

✓

DR. NAVED SHEIKH
CONSULTANT RADIOLOGIST



LATA MANGESHKAR HOSPITAL SITABULDI

5, ymca Complex Maharajbagh Road Sitabuldi- NAGPUR

Contact:- 9049333300/ 0712-2530347/2544946

Patient ID: 29101420250425

Name: BHAGYASHREE25

Date: 25-Apr-2025



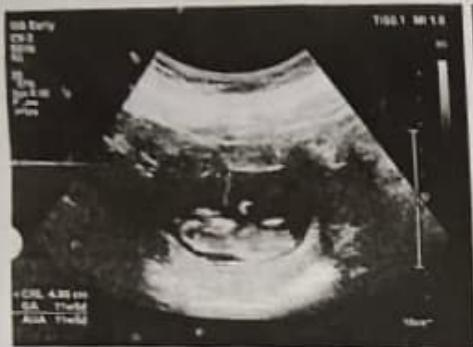

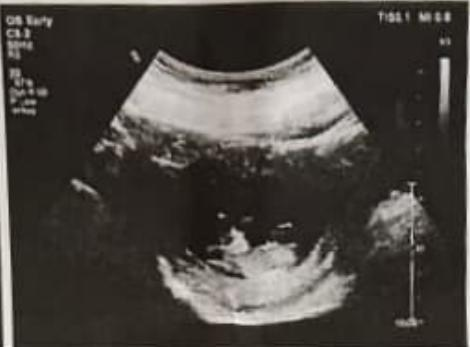

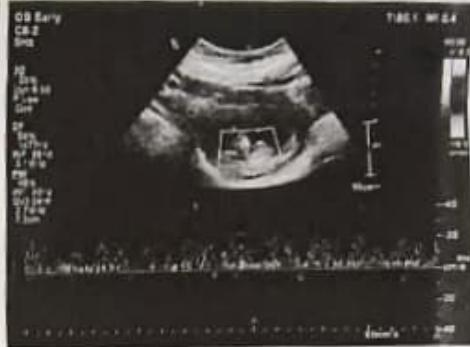

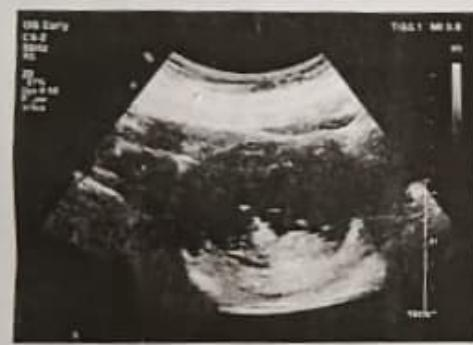

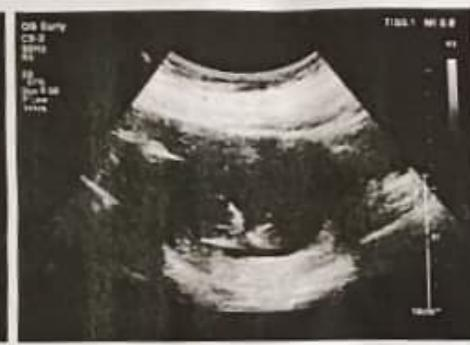

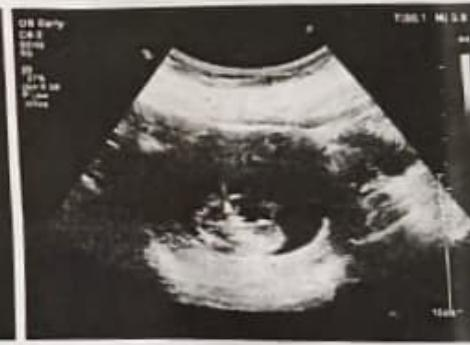

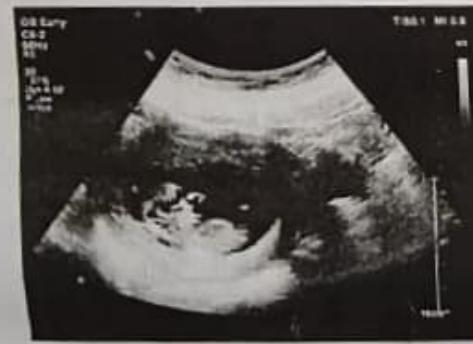

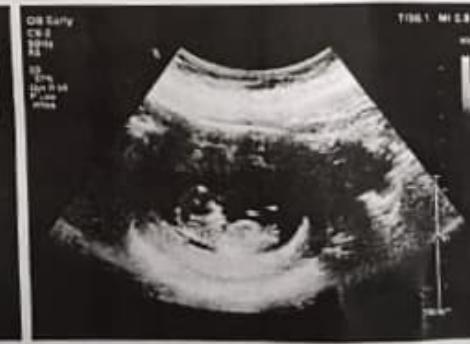

<p style="text-align: center;">LATA MANGESHKAR MULTISPECIALITY HOSPITAL 1, Nana Chowk, Santacruz (West), Mumbai, India</p>									
Patient Demographics									
Name: _____ Date of Birth: _____ Gender: _____ Age: _____									
OB Summary									
Date of Delivery: _____									
OB Measurements and Calculations									
Estimated Due Date: _____									
<table border="1" style="width: 100%;"> <tr> <td style="width: 25%;">Bp</td> <td style="width: 25%;">HR</td> <td style="width: 25%;">Temp</td> <td style="width: 25%;">SPO₂</td> </tr> <tr> <td>_____</td> <td>_____</td> <td>_____</td> <td>_____</td> </tr> </table>		Bp	HR	Temp	SPO ₂	_____	_____	_____	_____
Bp	HR	Temp	SPO ₂						
_____	_____	_____	_____						
<hr/> <hr/>									