

87



TEST REQUISITION FORM (TRF)



Patient Details (PLEASE FILL IN CAPITAL LETTERS ONLY):

Name: MRS. SHEETAL KASHYAP

Age: 30 Yrs: Months Days

Sex: Male ☐ Female ☒ Date of Birth: DD MM YYYY

Ph:

Client Details:

SPP Code SPLC4011

Customer Name MEDS-PATH LAB

Customer Contact No 9826158118

Ref Doctor Name MEDS-PATH LAB

Ref Doctor Contact No 9826158118

Specimen Details:

Sample Collection date: <u>24.04.25</u>	Specimen Temperature:	Sent	Frozen (<-20°C) ☐	Refrigerator (2-8°C) ☐	Ambient (18-22°C) ☐
Sample Collection Time: <u>01:30</u> AM/PM ☒		Received	Frozen (<-20°C) ☐	Refrigerator (2-8°C) ☐	Ambient (18-22°C) ☐

Test Name / Test Code	Sample Type	SPL Barcode No
<u>Dual marker</u>		
	<u>SERUM</u>	<u>24127348</u>

Clinical History: DOB - 13.11.1993, Ht - 5'0", wt - 80 kg.

LMP - 21.01.2025, USA attached.

No. of Samples Received: ①

Received by:

Note: Attach duly filled respective forms viz. Maternal Screening form (for Dual, Triple & Quad markers), HIV consent form, Karyotyping History form, IHC form, HLA Typing form along with TRF.

PRENATAL SCREENING REQUEST FORM

First Trimester (Dual Marker 9.0-13.6 wks)

Triple and Quad Marker (14.0-22.6 wks)

Patient Name : Mrs. Sheetal Kashyap. Sample collection date : 24.04.2025

Vial ID : 24127348

Date of Birth (Day/Month/Year) : 13.11.1993

Weight (Kg) : 60 Kg.

L.M.P. (Day/Month/Year) : 21.01.2025

Gestational age by ultrasound (Weeks/days) : 13/5 Date of Ultrasound : 23/04/2025

Nuchal Translucency(NT) (in mm) : 1.8 CRL (in mm) : 75.63 BPD :

Nasal bone (Present/Absent) Present

Ultrasound report : First trimester ☒ Second trimester ☐

Sonographer Name : DR. Abhijit Chikhlikar

Diabetic status : Yes ☐ No ☒

Smoking : Yes ☐ No ☒

No. of Fetuses : Single ☒ Twins ☐

Race : Asian ☒ African ☐ Caucasian ☐ Others ☐

IVF : Yes ☐ No ☒ If Yes, Own Eggs ☐ Donor Eggs ☐

If Donor Eggs, Egg Donor birth date : / /

Previous pregnancies :

With Down Syndrome : Yes ☐ No ☒

With Neural tube Anomaly : Yes ☐ No ☒

Any other Chromosome anomaly : Yes ☐ No ☒

Signature : Kiran Kumar H103

Haematology CBC Report

Name: B/O Vijayta

Gender:

Lab No.: 163

Age:

Ref. by Dr.:

Test Time: 25/04/2025 10:37 PM

Parameter		Result Unit	Ref.range
WBC	H	16.3 $10^3/uL$	4.0-10.0
Lymph#		3.7 $10^3/uL$	0.8-4.0
Mid#	H	3.9 $10^3/uL$	0.1-1.5
Gran#	H	8.7 $10^3/uL$	2.0-7.0
Lymph%		23.0 %	20.0-40.0
Mid%	H	23.9 %	3.0-15.0
Gran%		53.1 %	50.0-70.0
RBC		4.70 $10^6/uL$	3.50-5.50
HGB	R	15.7 g/dL	11.0-16.0
HCT		37.3 %	37.0-54.0
MCV	L	79.4 fL	80.0-100.0
MCH	R	33.3 pg	27.0-34.0
MCHC	HR	42.0 g/dL	32.0-36.0
RDW-CV	H	15.6 %	11.0-14.0
RDW-SD		43.9 fL	35.0-56.0
PLT	L	69 $10^3/uL$	100-400
MPV		10.1 fL	6.5-12.0
PDW		16.6	9.0-17.0
PCT	L	0.069 %	0.108-0.282
P-LCC		$10^9/L$	
P-LCR		%	

WBC R2
R3
Rm



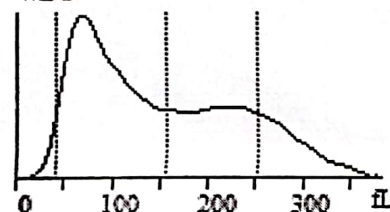

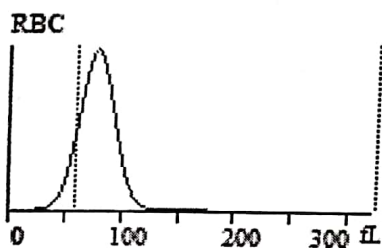

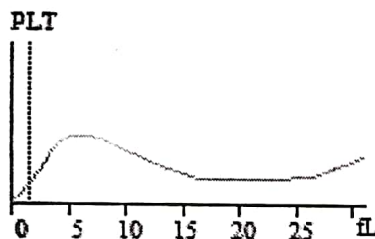

Deliverer:

Tester: admin

Validator:

Delivery Time:

Print Time: 26/04/2025 1:05:21 AM

*The result applies to this sample!

Mrs SHEETAL KASHYAP

COC/234/2025-2026/1953

MANISHA GOYAL DDD

DONE UNDER VOLUNTEERED & 3D & 4D ADVANCE MACHINE

OBSTETRIC USG REPORT EARLY PREGNANCY

Indication: To diagnose intra-uterine and/or ectopic pregnancy and confirm viability

Booked
LMP
GA By USG
EDD

21/03/2025

13 Weeks 1 Days

28/10/2025

13 Weeks 5 Days

24/10/2025

embryo is seen

Heart Present, FHR 160 bpm
No obvious perigestational collection noted at present.
Chorionic ring is globular. There is no evidence of sub-chorionic bleed.
Trophoblastic reaction is good.
No evidence of any herniation or coning of gestational sac.

Biometry

Parameter	Value	GA	Percentile	Chart
	75.69 mm	13 W 5 D	78.4	

HF - SEEN.

Abdominal

Internal Organs: Cervical length is Normal

No obvious abnormality noted

LIVE IN RAUTERINE FETUS OF 13 WEEKS 5 DAYS
NO SUBCHORIONIC / INTRA / RETROPLACENTAL BLEED.

I, Dr. ABHIJIT CHIKHLIKAR declare that while conducting ultrasonography/Image scanning on Mrs SHEETAL KASHYAP, have neither detected nor disclosed the sex of her fetus to anybody in any manner. I also note that imaging conclusions need to be correlated with clinical findings & other investigations for final diagnosis. THIS REPORT IS NOT FOR MEDICOLEGAL PURPOSES

Dr. ABHIJIT CHIKHLIKAR
MBBS OBT (C.O) CONSULTANT
SONOLOGIST (MUMBAI)

Haematology CBC Report

Name: Mr. Deepak Das 24Y/M

Gender:

Age:

Lab No. : 144

Ref. by Dr. :

Test Time: 25/04/2025 9:19 PM

Parameter		Result	Unit	Ref.range	
WBC	R	7.7	$10^3/\mu\text{L}$	4.0-10.0	 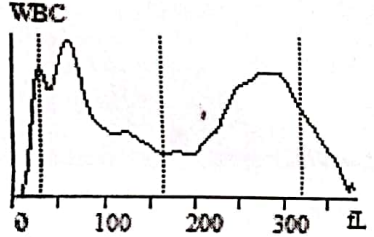 WBC R1 R2 Rm
Lymph#	R	2.1	$10^3/\mu\text{L}$	0.8-4.0	
Mid#	R	1.3	$10^3/\mu\text{L}$	0.1-1.5	
Gran#	R	4.3	$10^3/\mu\text{L}$	2.0-7.0	
Lymph%	R	27.1	%	20.0-40.0	
Mid%	HR	16.7	%	3.0-15.0	 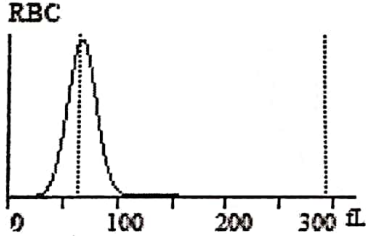 RBC
Gran%	R	56.2	%	50.0-70.0	
RBC		4.52	$10^6/\mu\text{L}$	3.50-5.50	
HGB	R	11.9	g/dL	11.0-16.0	
HCT	L	30.9	%	37.0-54.0	
MCV	L	68.3	fL	80.0-100.0	 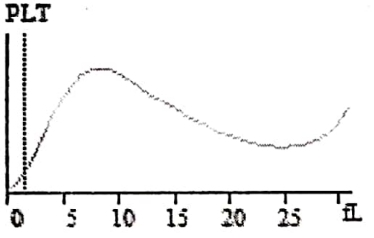 PLT
MCH	LR	26.2	pg	27.0-34.0	
MCHC	HR	38.4	g/dL	32.0-36.0	
RDW-CV		13.9	%	11.0-14.0	
RDW-SD	L	33.7	fL	35.0-56.0	
PLT		116	$10^3/\mu\text{L}$	100-400	
MPV		12.0	fL	6.5-12.0	
PDW		16.1		9.0-17.0	
PCT		0.139	%	0.108-0.282	
P-LCC			$10^9/\text{L}$		
P-LCR			%		

Deliverer:

Tester: admin

Validator:

Delivery Time:

Print Time: 26/04/2025 1:02:16 AM

*The result applies to this sample!