

OBSTETRIC USG REPORT

Oracle Clinic
5th Floor
Ananya Ascent
Deo Nagar Square
Nagpur

					clinical correlation is required for deciding a treatment plan
Patient Name	Aishwarya jangde	Ref By	SELF	Self	Date 26/4/25

Report

SINGLE live intrauterine pregnancy.
amount of amniotic fluid.

Normal fetal cardiac activity. Fetal Heart Rate 144/mt

Fetal body and limb movements normal.

Nasal bone, Stomach bubble, Calvarium & Limb buds well visualized.

Spine appears normal

Cervix appears normal. Internal os is closed. Cervical length 4cms

EDD is 6/11/25 EDD According to USG : 6/11/25

Fetal parameters -

BPD	1.07cm	12.4 WEEKS
CRL	5.8cm	12.3 WEEKS
NT	1.1MM	NORMAL

Congenital anomalies not detected.

All congenital anomalies cannot be detected by this study in a single scan, in present fetal position. Findings are conditional to machine resolution.

Good placental reaction seen. Placenta posterior in location touching the internal os.

Uterine artery doppler

Right - NORMAL Left - NORMAL

Impression- live fetus with mean gestational age - 12.4 WKS

I declare that while undergoing the ultrasound examination I have neither declared nor disclosed the sex of the fetus to anybody in any manner. All anomalies can not be ruled out on ultrasound due to mechanical limitations

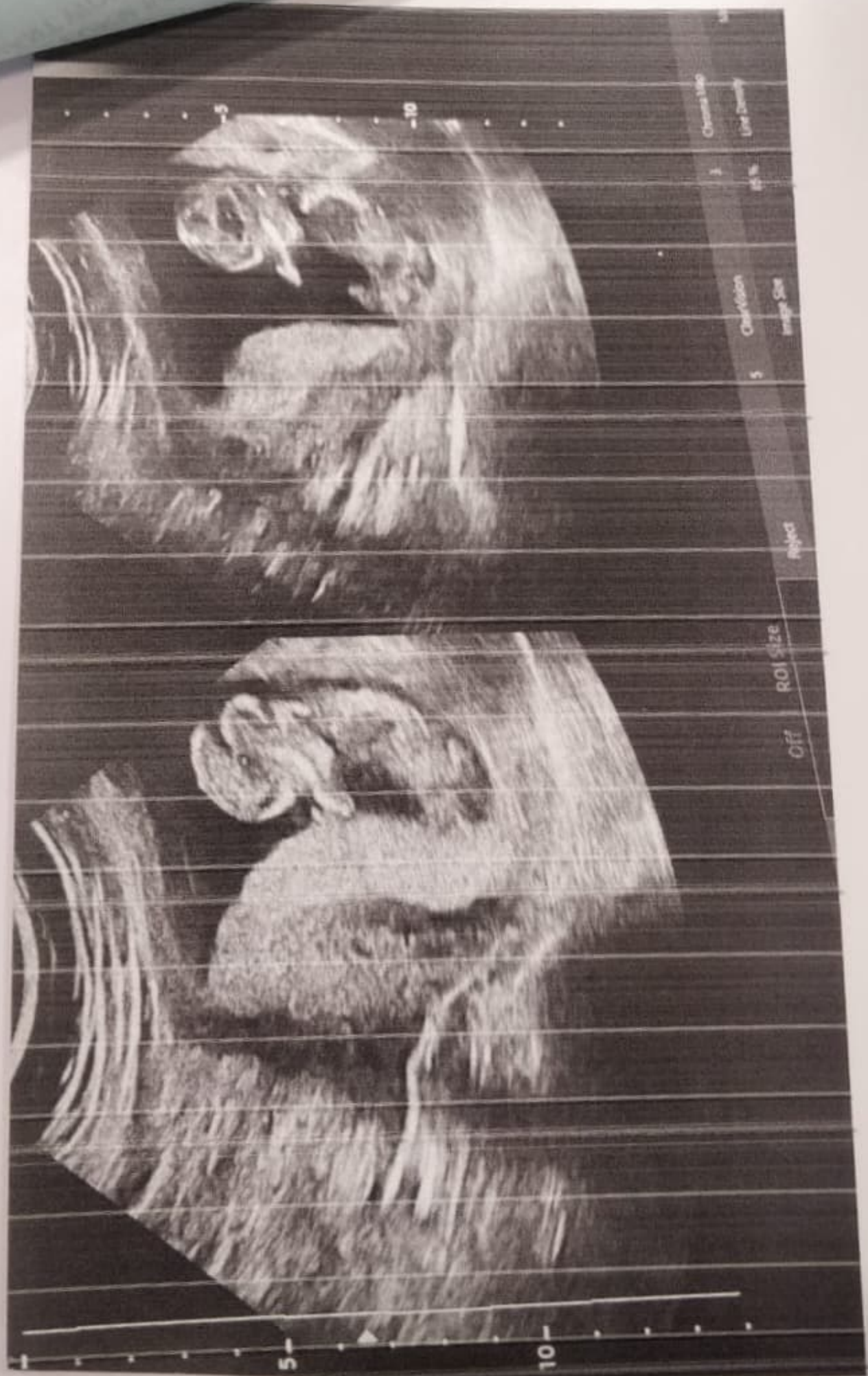

single scan, in present fetal position Find