

DR. CHHAYAN KAVASRA
MBBS, MD (DPM) GOLD MEDALIST, DNB
OBSTETRICIAN & GYNECOLOGIST
FETAL MEDICINE CONSULTANT
REG. NO. MCI 20016/08
EMP ID 10724

Urvi Fetal Medicine Clinic & Fetal Sonography Centre

Block No. 7, Ground Floor, Anand Palace No. 7-B, Bhande Plot Square, Umred Road, Nagpur Mob: 9765113562

Patient name	Mrs. SURESHLAXI SHINDE	Age/Sex	34 years / Female
Patient ID	A6060/23	Visit No	1
Referred by	DR. ADITI GULHANE	Visit Date	21/04/2023 12:00 PM
LMP Date	07/02/2023	LMP EDD	14/11/2023 (10W 3D) C-EDD: 02/11/2023 (12W 1D)

OB - First Trimester Scan Report

Indication(s)

NT SCAN

Real time B-mode ultrasonography of gravid uterus done

Route: Transabdominal

Single intrauterine gestation

Maternal

Cervix measured 3.20 cms in length.

INTERNAL OS CLOSED

MULTIPLE NABOTHIAN CYSTS SEEN

S/O CHRONIC CERVICITIS

ANTERIOR WALL ? FOCAL ADENOMYOSIS 3.3 X 3.2 CM
WITH INCREASED VASCULARITY

Right uterine PI : 1.8

Left uterine PI : 1.63

Mean PI : 1.72

Fetus

Survey

- Piscenta : ANTERIOR LOW LYING
- Liquor : ADEQUATE
- Umbilical cord : Two arteries and one vein
- Fetal activity : Fetal activity present
- Cardiac activity : Cardiac activity present
- Fetal heart rate : 164 bpm

Biometry(Hadlock)



CRL - 57.5 mm(12W 1D)

IT - 1 mm

BSOB ratio - 0.48 mm

Aneuploidy Markers

Nasal Bone : 1.74 mm - Normal

Nuchal translucency : 2.5 mm 96 CENTILE

Ductus venosus : Normal flow.

Tricuspid regurgitation : No tricuspid regurgitation.



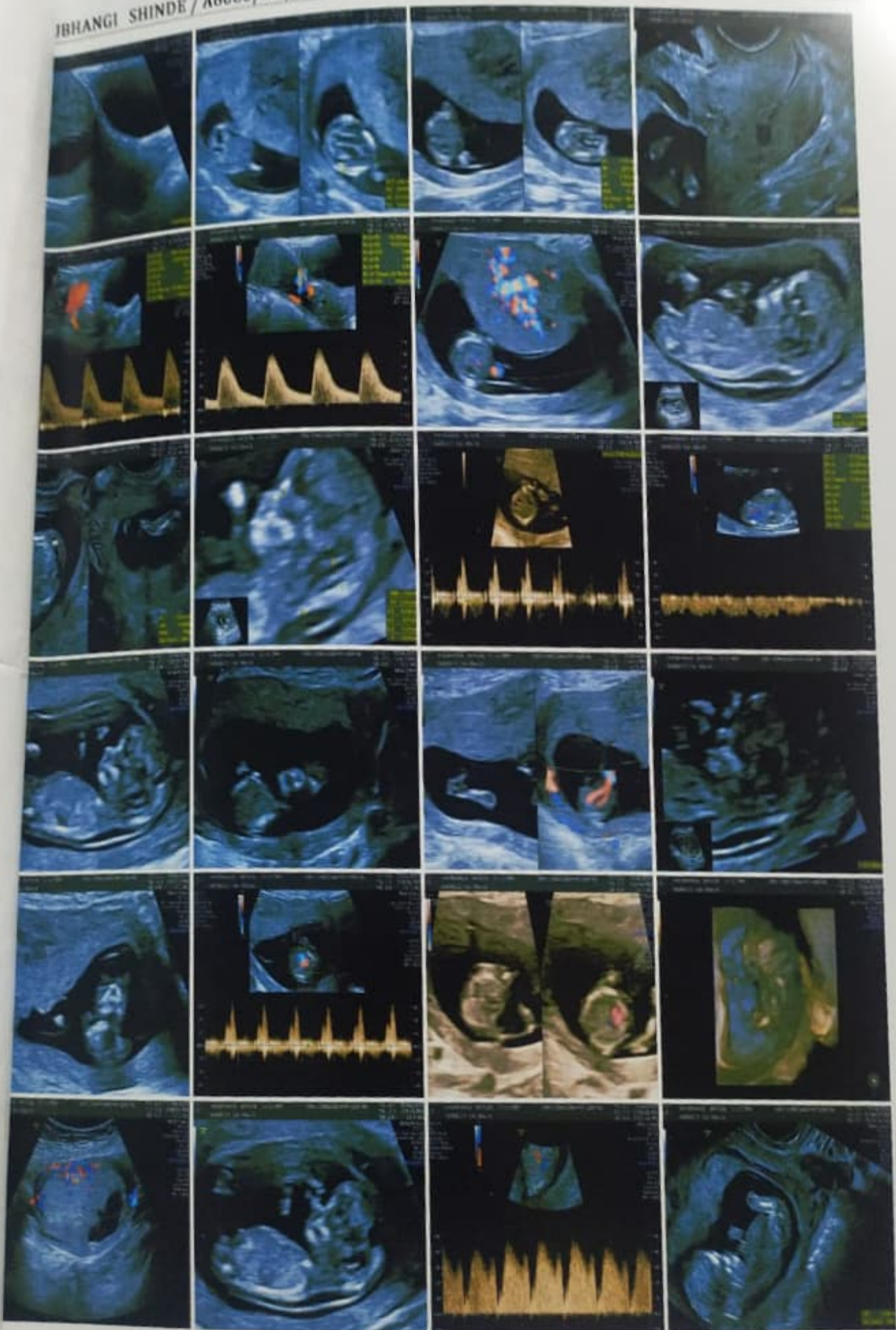

169

Patient name	Mrs. SHUBHANGI SHINDE	Age/Sex	34 Years / Female
Patient ID	A6060/25	Visit No	1
Referred by	Dr. ADITI GULHANE	Visit Date	21/04/2025 12:00:26 PM
LMP Date	07/02/2025	LMP EDD: 14/11/2025[10W 3D] | C-EDD: 02/11/2025[12W 1D]	

Fetal Anatomy

Head: normal, Neck: seen, Spine: seen, Face: seen, Heart: cardiac activity present, Abdomen: stomach seen, KUB: bladder visible, Extremities: visible

Head :Both lateral ventricles seen.

Face :Both orbits and premaxillary triangle seen.

Extremities :Both upper and lower limb seen.

Fetal doppler

Ductus Venosus PI : 0.55

Impression

Intrauterine gestation corresponding to a gestational age of 12 Weeks 1 Day

Gestational age assigned as per biometry (CRL)

Menstrual age 10 Weeks 3 Days

Corrected EDD 02-11-2025

Placenta - ANTERIOR LOW LYING

Liquor - ADEQUATE

FETUS APPEARS APPROPRIATE FOR GESTATION

INCREASED NUCHAL TRANSLUCENCY (NT) more than 95 centile.

NO MAJOR ANOMALIES DETECTABLE BY ULTRASOUND ARE SEEN AT PRESENT.

NORMAL UTERINE ARTERY DOPPLER STUDY

SUGGESTED NIPT / AMNIOCENTESIS

First trimester screening for Downs

Maternal age risk 1 in 409

Fetus	Risk estimate - NT	Risk estimate - NT + NB
A	1 in 181	1 in 603

DR. UNNATI SHENDE

FETAL MEDICINE CONSULTANT



Dr. Unnati Shende

MBBS MD, DNB, MNAMS

Obstetrician & Gynecologist

Regd. No. MCI 08/33136

Disclaimer

I, DR UNNATI SHENDE, declare that while conducting ultrasonography on this patient, I have neither detected nor disclosed the sex of her fetus to anybody in any manner

All congenital anomalies may not be detected due to technical difficulties related to advanced gestational age, fetal position, fetal movements, reduced amniotic fluid, maternal abdominal wall thickness/ scar etc.