

3/05/25
*

Date / / Page No:



13

Mr. Fred Mear 29/11

Number

marker

DOB: 1/01/1992

Height: 5.4 m

WT: 70.3 kg

[Signature]

Dr. Pooja Shrivastava

MBBS

MS (Obstetrics & Gynaecology)

Reg No. MP-4298



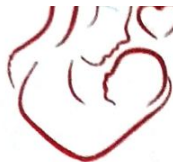

Ex. Consultant Gynaecologist and Sonologist Urban RCH programme J P Hospital, Bhopal.

Obstetrician & Gynaecologist

Trained in : Gynaecological Endoscopy Laparoscopy & Hysteroscopy. Obstetric & Gynaecological Ultrasonography Laparoscopic Sterilization & Family Planning

Consultation fee valid for 3 visits/15 days whichever is earlier in routine hours only (Monday to Saturday)



Name : MRS. PREETI MEENA

Age/Sex : 29 Years / Female

LH-A-008372

Address : Mandideep

Mobile No.: 7697371998

Date : 3-May-2025

Adm
Sample
mailed
over

R

BP-108/72

Pulse-100/min

SpO2-97%

WT-70.3kg

Temp-96.4

1. 1st visit - 3-May-2025
2. 2nd visit - 10-May-2025
3. 3rd visit - 17-May-2025
4. 4th visit - 24-May-2025
5. 5th visit - 31-May-2025
6. 6th visit - 7-Jun-2025
7. 7th visit - 14-Jun-2025
8. 8th visit - 21-Jun-2025
9. 9th visit - 28-Jun-2025
10. 10th visit - 5-Jul-2025

10 }

R

MANUSHREE IMAGING CENTRE

Dr. Mayank Ujjaliya

MD Radiodiagnosis

Reg. No.: MP-16150

Ex. Consultant Radiologist

Bansal Hospital, Bhopal

Ex. SR. PGIMER Chandigarh

Ex. Consultant Star Hospital, Ahmedabad

Pt. Name:	MRS. PREETI MEENA	Age/Sex:	29 Years / Female
Ref. By:	DR. POOJA SHRIVASTAVA MS	Date:	03/05/2025

USG OBSTETRICS NTNB/EARLY ANOMALY SCAN

LMP- 02.02.2025

GA LMP- 12w6d.

Findings:

Single intrauterine gestation seen.

Changing lie and presentation.

Placenta –Anterior.

CRL- 62 mm corresponding to 12w4d.

Fetal heart rate 161 b/min.

Internal os is closed. Cervical length 4.0 cm.

First trimester anomaly scan

Nasal bone – present

Nuchal translucency (NT) measures – 1.2 mm (normal).

Normal ductus venosus waveform with positive 'a' wave. No tricuspid regurgitation.

Right uterine artery PI-0.96. Left uterine artery PI-1.03, Mean PI-1.01 (normal).

IMPRESSION:Ultrasound findings are suggestive of single live intra-uterine pregnancy. The approximate gestational age is around 12w4d.

EDD by USG-11.11.2025

I, Dr. Mayank Ujjaliya, MD declare that while conducting USG, I have neither declared nor disclosed the sex of her fetus to anybody in any manner.


DR. MAYANK UJJALIYA
MD (MP-16150)

Shop No. 4, CI Square, Kolar Road, Bhopal
Ph.: 0755-3597661, 9303614620

Timing : 9:00 am to 9:00 pm
Sunday : 10:00 am to 12:00 pm

This report is not valid for Medico legal purpose