

2/5/25

① Mrs. Bamleshwari  
Patel

Age - 33 y/f

Double Marker

DOB - 27/10/1993

LMP - 31/01/2025

Height - 4'10"

Weight - 46.0 kg

**TEST REPORT**

Reg. No : D020525/22  
NAME : MRS. BAMLESHWARI

AGE: 32 YEARS

Date: 02.05.2025

SEX: F

REF. BY : DR. MANSI GULATI

TYPED BY - ASHISH TIWARI

**Ultrasonography of gravid uterus (Early anomaly/NT scan)**

- ❖ Single intrauterine gestational sac seen.
- ❖ Good decidual reaction.
- ❖ Single live fetus is seen.
- ❖ CRL measures 6.90 cm, corresponds to 13 weeks 1 day.
- ❖ Foetal cardiac activity is noted. Heart rate 152 b/min.
- ❖ Placenta : Posterior wall, grade-0.
- ❖ OS closed.
- ❖ Nuchal translucency- 1.9 mm.
- ❖ Nasal bone seen- 2.9 mm.
- ❖ Ductus venosus flow normal.
- ❖ Both ovaries appear normal in size and echotexture.
- ❖ Cervix appears normal- 3.6 cm.
- ❖ No adenexal mass lesion noted.
- ❖ Urinary bladder shows normal uniform wall thickness with smooth inner margin.
- ❖ Right UTA  
Pulsatility index - 1.3
- ❖ Left UTA  
Pulsatility index - 1.5
- ❖ Mean PI percentile - 1.4
- Result - Normal





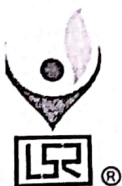

**Life Care**

**IN & RESEARCH CENTRE  
DIAGNOSTIC CENTRE**

3T MRI, 128 Cardiac CT Scan, 4D USG, DR X-ray, BMD, CBCT, Endoscopy, X-ray Mammography

**BHILAI**  
Shivnath Complex, Near SBI Bank, Supela, Bhilai 490023  
Ph: 0788 4910002, 4910003, Mob: 9109176001

**DURG**  
Om Parisar, Arya Nagar, Durg 491001  
Ph: 0788 2355701, 4700074 M: 8349999518

www.lifecarescan.com

lsr@lifecarescan.com

**24X7 SERVICES**

## TEST REPORT

**NAME : MRS. BAMLESHWARI**

**AGE: 32 YEARS**

**SEX: F**

### IMPRESSION:

- ❖ Single intrauterine gestational sac with single live fetus with heart activity seen at the time of examination with gestational age of 13 weeks 01 day.
- ❖ Expected date of delivery by ultrasound: 06.11.2025 +/- 10 days.
- ❖ Measured nuchal translucency (1.9 mm) is 57<sup>th</sup> percentile for present CRL.

**Suggest:- Follow up anomaly scan at 19-21 weeks. Correlation with biochemical markers.**

**NOTE:-** I Declare that while conducting USG, I have neither detected nor disclosed the sex of her fetus to anybody in any manner.

**Dr. Girish Verma**  
M.D., D.M.R.D.  
Consultant Radiologist

**Dr. Suraj Kabra**  
MBBS, D.N.B.  
Consultant Radiologist

**Dr. Abhishek Das**  
MBBS, MD.  
Consultant Radiologist

**Dr. Ram Roshan**  
MBBS, D.M.R.D.DNB  
Consultant Radiologist

These reports are for assisting doctors, physicians in their treatment and not for medico legal purpose and should be related clinically.