

Mrs Jamunabai Gunge
Age - 43 yr / f

Date - 29/03/25

s - Acute & chronic calculus cholecystitis
pancreatitis.

elo - Abdominal pain @.
Burning @.
Nausea.

Postop - Laproscopic cholecystectomy done
on date 29/03/25.

H/o - Not Any

Advice - Histopathological
examination.

Specimen - Gallbladder.





डॉ. अनिरुद्ध म. मानधणे

MBBS, MS जनरल सर्जरी

डिप्लोमा मिनिमल एक्सेस सर्जरी (DMAS)

फेलशिप इन एंडोहान्स लॅपरोस्कोपिक सर्जरी (FALS) FMAS, FIAGES

जनरल, आतडी व पोट विकार तज्ञ, एंडोहान्स लॅपरोस्कोपिक सर्जन, एंडोस्कोपीस्ट

Reg. No. : 2012/07/2084

अपॉइंटमेंट कॉन्टॅक्ट नं.: ९४२३९८३७४९

ई-मेल : mandhaneanirudha@gmail.com

Dr. Anirudha M. Mandhane

Date: 22-02-2025, 09:52AM

Consultant General, GI & Advanced

Laparoscopic Surgeon, Endoscopist

9423983749/9209231121

UNID: IM 829

Mrs Jamunabai Ghuge (43/Female)

Chief Complaints :

UPPER ABDOMINAL PAIN SINCE 2-3 MONTHS

Pulse : 80(Min),

BP: 120/70,

SPO2(%):98 Weight: /kg

History :

TL done

Examination :

/A- soft, epigastric tenderness+

Diagnosis :

APD with ? biliary colik

Investigations :

LFT, PT/INR, HIV I & II, HBsAG, HCV, KFT - Kidney Function Test, ECG, cxr-pa view, cbc, S.Amylase, Lipase

Medicine Name	Dosage	Duration	Total.Qty	Remark
1 UDILIV 300MG TAB	स१-दु०-स१	10 Days	20	
2 SUCROTAS O SYP	स१-दु१-स१ (जेवणा आधी)	10 Days	30	10 ML
3 VOCAB 20 MG TAB	स१-दु०-स० (उपाशी पोटी)	10 Days	10	

Followup Date : 22-Feb-2025

Advice:

Lap cholecystectomy

Dr. Anirudha M. Mandhane

M.B.B.S., MS GEN. SURGERY

Consultant General, GI & Advanced

Laparoscopic Surgeon, Endoscopist

9423983749/9209231121

6/4/25

१ - Cap. Nexpro-2 + (10)

- T. Antoxipan (30)

- T. Zolfresh 5mg (10)

- T. Drotinam (10)

Donate Organ Save Life

MALANI
9422705818



Dr. Anirudha Mandhane

डॉ. अनिरुद्ध म. मानधणे

MBBS, MS जनरल सर्जरी

डिप्लोमा मिनिमल एक्सेस सर्जरी (DMAS)

फेलशिप इन एंडोव्हान्स लॅपरोस्कोपिक सर्जरी (FALS) FMAS, FIAGES

जनरल, आतडी व पोट विकार तज्ञ, एंडोव्हान्स लॅपरोस्कोपिक सर्जन, एंडोस्कोपीस्ट

Reg. No. : 2012/07/2084

अपॉइंटमेंट कॉन्टॅक्ट नं.: ९४२३९८३७४९

ई-मेल : mandhaneanirudha@gmail.com

Dr. Anirudha M. Mandhane

Date: 11.02.2025, 09:52 AM

Consultant General, GI & Advanced
Laparoscopic Surgeon, Endoscopist
9423983749/9209231121

IP: IH 829

Mrs Jamunabai Ghuge (43/Female)

Chief Complaints :

UPPER ABDOMINAL PAIN SINCE 2-3 MONTHS

HR: 80/(Min), BP: 120/70, SPO2(%):98 Weight: /kg

History :

TI: Done

Examination :

- soft, epigastric tenderness+

Diagnosis :

AD with ? biliary colic

Investigations :

LFT, PT/INR, HIV I & II, HBsAG, HCV, KFT - Kidney Function Test, ECG, cxr-pa view, CBC, S. Amylase, Lipase

Sl. No.	Medicine Name	Dosage	Duration	Total Qty	Remark
1	UDILIV 300MG TAB	स १ - दु ० - स १	10 Days	20	
2	SUCROTAS O SYP	स १ - दु १ - स १ (खेवणा आधी)	10 Days	30	10 ML
3	VOCAB 20 MG TAB	स १ - दु ० - स ० (उपाशी पोटी)	10 Days	10	

Follow up Date : 22-Feb-2025

Procedure: cholecystectomy

Dr. Anirudha Mandhane

Dr. Anirudha M. Mandhane

M.B.B.S., MS GEN. SURGERY

Consultant General, GI & Advanced
Laparoscopic Surgeon, Endoscopist
9423983749/9209231121

Donate Organ Save Life

HAVEER HOSPITAL CHH SAM

nt

Date
er

08032025-11
GHUGE, VANDANA
08-03-1993
Female

Exam

Accession #
Exam Date
Description
Operator

08-03-2025



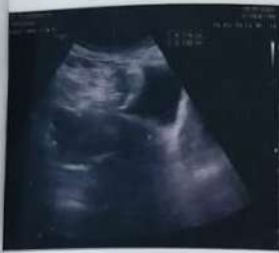

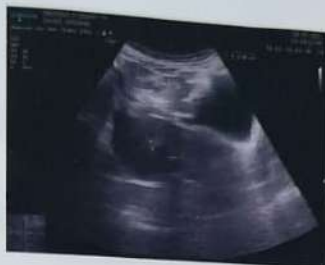

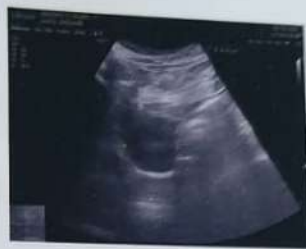

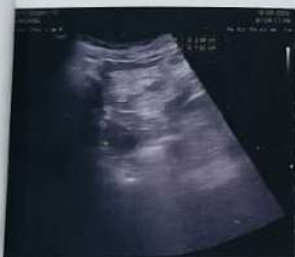

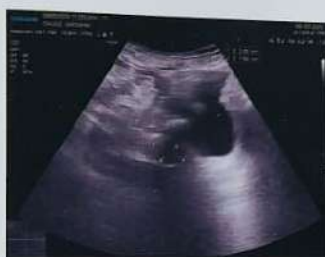

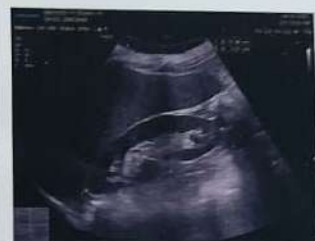

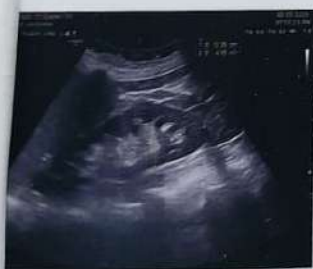

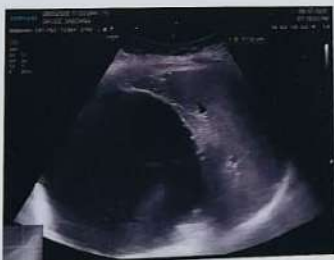

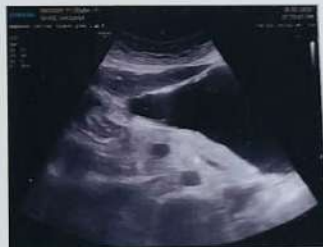

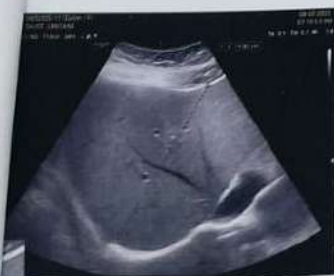

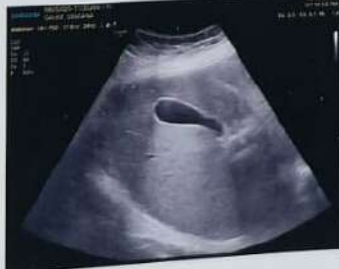

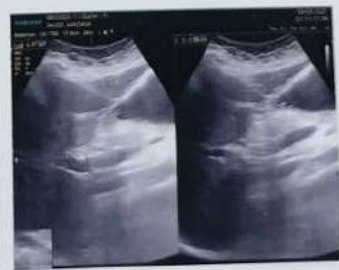

NAME: MRS JAMUNABAI GHUGE

AGE/SEX: 45/F

REF: DR. MAHESH PATHAK

DATE: 07/02/2025

EXAM: USG ABDOMEN PELVIS

USG WHOLE ABDOMEN

LIVER:

Liver is normal in size 12.5 cm showing homogenous echogenicity & echotexture. No e/o focal mass lesion. Intrahepatic & portal radicles are normal. Portal vein is normal.

GALL BLADDER:

Gall bladder is well distended showing subtle wall thickening with organized echogenic sludge within lumen. CBD is normal.

PANCREAS:

Pancreas is normal in size & echogenicity. No e/o focal mass lesion.

SPLEEN:

Spleen is normal in size 8.2 cm & echogenicity. No focal mass lesion. Splenic vein is normal at hilum.

KIDNEYS:

Right kidney is normal in size, shape, echogenicity & contour. No e/o calculus or hydronephrosis.

Left kidney is normal in size, shape, echogenicity & contour. No e/o Calculus or hydronephrosis.

CMD is normal. Both kidneys move well with respiration.

Right kidney measure : 11.0 x 3.7 cm.

Left kidney measure : 10.8 x 5.0 cm.

AORTA & RETROPERITONEUM:

Aorta & great vessels are normal. No e/o lymph node enlargement or ascites.

URINARY BLADDER:

Urinary bladder is well distended its wall thickness is normal. No e/o abnormal intraluminal echoes.

UTERUS: Anteverted /Normal in size measuring 8.1 x 5.2 x 5.4 cm.

Endometrium measures 9.0 mm.

Right ovary size : 3.5 x 2.2 cm.

Left ovary size : 3.2 x 1.7 cm.

Bilateral ovaries appear normal. No adnexal mass lesion seen.

IMPRESSION:

- ORGANIZED SLUDGE WITHIN GALL BLADDER LUMEN WITH SUBTLE WALL THICKENING.

Correlate Clinically & Evaluate further.


DR MUKESH SONMALI
RADIOLOGIST