



NIMISHKA X-RAY, SONOGRAPHY & COLOUR DOPPLER CENTRE

Dr. (Mrs.) Kshama Shende (Bahile)

MBBS, DMRD

MMC Reg. No. 88947

PCPNDT Reg. No. 415

G-3, Kamala Towers,
Beside Tuli Inox,
Indora Square,
NAGPUR - 440 017

Name	: Mrs. Khushboo Yadav	Date	: 06/05/2025
Ref. By	: Dr. Kajal Navani, MD	Age / Sex	: 27 / F
Patient ID	: 0605202511		

OBSTETRIC SONOGRAPHY (ANOMALY SCAN)

LMP : 04-12-2024 = 21 wks 6 days.

DD : 10-09-2025

There is a single, live, intrauterine fetus with vertex presentation, longitudinal lie, Spine facing anteriorly.

Fetal cardiac activity regular, FHR - 147 b/min

Amniotic liquor is adequate for GA.

Placenta is located on fundus-posterior wall, not low lying, Cervix - 4.0 cm. Internal os is closed.

Fetal movements well appreciated.

Right uterine A PI -- 0.56 ; Left uterine A PI -- 0.86; Mean uterine A PI -- 0.71

FETAL PARAMETERS :

B.P.D. : 45.9 mm = 19 weeks 6 days.
Femur : 33.1 mm = 20 weeks 2 days.
Humerus : 35.2 mm = 21 weeks 5 days.
Head Circumference : 178.0 mm = 20 weeks 2 days.
Abdominal Circumference : 157.9 mm = 20 weeks 6 days.
Avg .GA(US) = 20 weeks 6 days.
EDD : 10-09-2025
Estimated Foetal Weight : 364 +/- 55 gms.

EVALUATION OF FETAL ANOMALIES ;

HEAD: No obvious intra cranial lesion noted. Cerebellum is normal. TCD -- 20.9 mm. Cisterna magna -- 5.0 mm.

SPINE: CVJ and spine are normal.

FACE: Both orbits, nose and mouth are normal. No e/o cleft lip. Nasal bones are normal.

THORAX: Heart is central in position. Normal cardiac situs. Four chambered view seen. **Small echogenic focus noted in left ventricle.** No space occupying lesion in thorax. No e/o pleural or pericardial effusion.

ABDOMEN: Abdominal situs normal. Both kidneys, bladder and stomach bubble are normal. No e/o fetal ascitis. Abdominal wall intact. Insertion of cord on abdominal wall is normal.

EXTREMITIES: All fetal long bones visualised. No abnormality seen.
Three vessel cord seen.



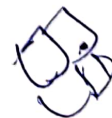

Time - Morning : 10.30 a.m. to 4.00 p.m.

Mob.: + 91 9923220040



Scanned with OKEN Scanner