

AURANGABAD (CSN) DIAGNOSTIC CENTER



Police Well Fare Complex, Beside Police Petrol Pump, MGM-TV Center Road, N-10 CIDCO,
Chh. Sambhajinagar (Aurangabad) . Ph : 0240-2951501 / 2382255 / 9730556587

Name: Mrs. Pooja Sure
Age: 25 Years
Sex: F
Date: 05-May-2025

Ref By: Dr. DHANASHRI CHALWADE
Study: NT OBST SCAN
Examined By: Dr. Anup G Chalwade

EARLY PREGNENCY SCAN / NT SCAN

LMP- 07.02.2025

GA by LMP- 12 wks 3 days

EDD-14.11.2025

MATERNAL- INTERNAL OS IS CLOSED . CX IS NORMAL 30 MM .

UTERINE ARTERY PI - RIGHT- 1.55

UTERINE ARTERY PI -LEFT - 0.58

MEAN UTERINE ARTERY PI - 1.06 (4 %tile)

E/O SINGLE LIVE INTRAUTERINE PREGNANCY WITH CHANGING PRESENTATION .
PLACENTA- FUNDAL ON RIGHT SIDE , LOWER EDGE REACHING UP TO THE OS .
LIQOUR-NORMAL.

FETAL ACTIVITY PRESENT.

FHR- 160 / bpm

FETAL BIOMETRY-

C.R.L.= 61.4 mm 12 WKS 4 DAYS (EDD BY USG-13.11.2025)

EXTENDED BIOMETRY-

NASAL BONE SEEN.(PMT SEEN).

NT(Nuchal Translucency)-1.4 mm.

DV show normal pattern.

Tricuspid regugitation - Not seen.

FETAL ANATOMY-

FETAL HEAD, ORBITAL FOSSA, PMT, ALL FOUR LIMBS, ST SEEN.

IMPRESSION - 12 WKS 4 DAYS SINGLE LIVE INTRAUTERINE PREGNANCY .

PLACENTA - FUNDAL ON RIGHT SIDE , LOWER EDGE REACHING UP TO THE OS.

LIQOUR- NORMAL

DOUBLE MARKER CO-RELATION & FOLLOW UP SCAN.

I declare that while conducting the USG on patient I have neither detected nor disclosed the sex of foetus in any way.
All anomalies could not be ruled out at this stage of gestation.

Dr. Amit K. Ingle
Consultant Radiologist

Dr. Neha R. Madle
Consultant Radiologist


Dr. Anup G. Chalwade
Consultant Radiologist

AURANGABAD DIAGNOSTIC CENTER

Police welfare Complex, Beside Police petrol Pump, Police Colony, Near T V Center, N-11, CIDCO,
Aurangabad - 431003
Phone No: 02402382255

Name: Mrs. Pooja Sure
Age: 25 Years
Sex: F
Date: 05-May-2025

Ref By: Dr. DHANASHRI CHALWADE
Study: NT OBST SCAN
Examined By: Dr. Anup G Chalwade



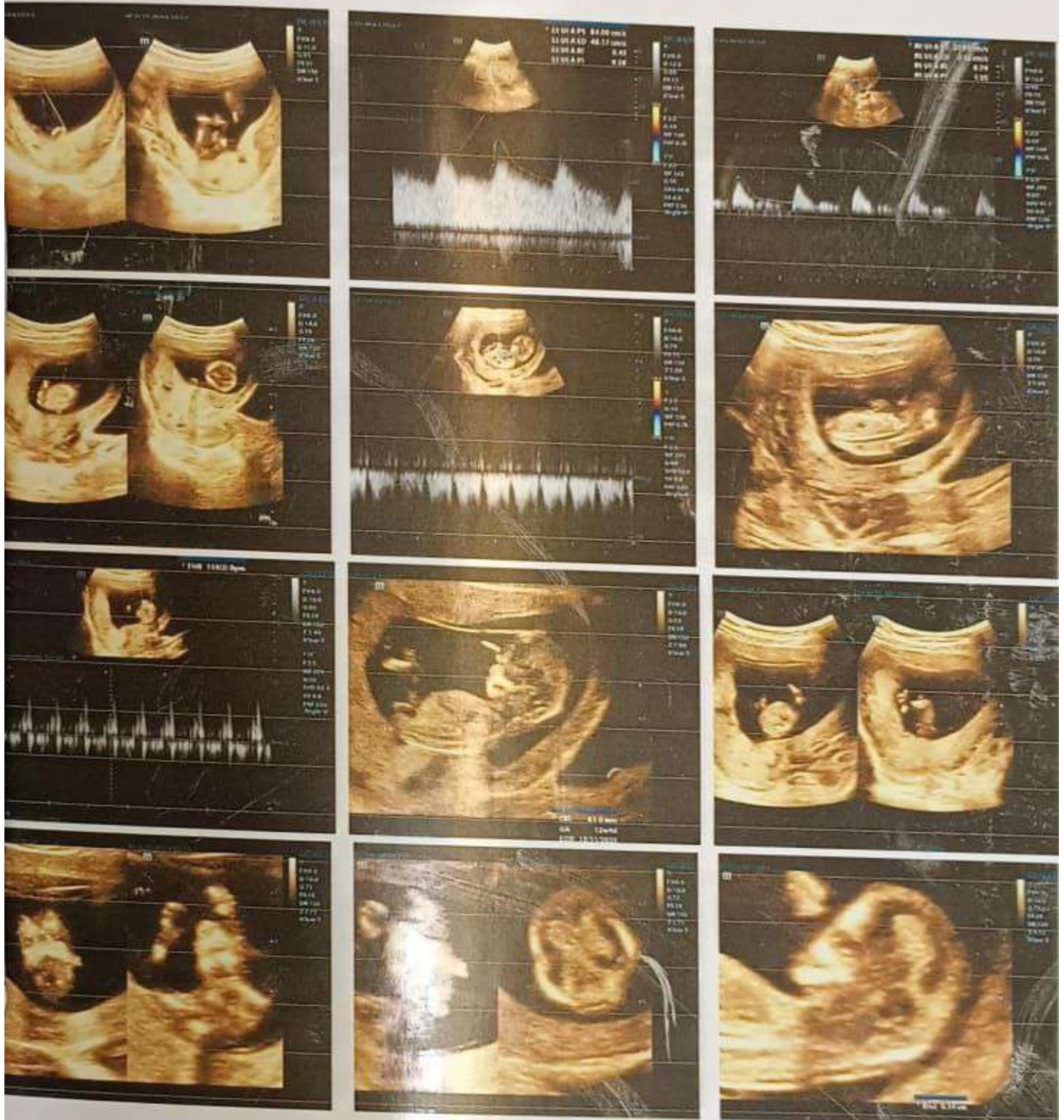

Dr. Anup G Chalwade