

SAI HOSPITAL. SINDEWAHI

SAI HOSPITAL. NEAR POLICE STATION SINDEWAHI
DIST.-CHANDRAPUR

Patient ID:

OB Report

Date - 12 - 05 - 25

Name: MADHURI AMRUTKAR
Weight: 0
LMP: 09/02/2025

Age: 38
Patient ID:
GA: 13W1D

Height: 0
One Fetus
EDD: 18/11/2025

US Picked & Impressions OBSTETRICS II

1. Single viable preg. in VX LIE
2. Placenta UPPER segment, POSTERIOR Gr. 1
3. Amniotic Fluid is ADEQUATE for gestational age
4. Foetal stomach bubble, nasal bone, urinary bladder, heart [ADV FOETAL ECHO]; brain, limbs and spine well seen. I.O-CLOSED. CX-3.4 CM
- FHR- 160 BPM
5. Mean gestational age 13W4D wks. CRL- 7.4 CM. NT-1.4MM
6. Expected foetal weight 73 gms.
7. sonic EDD- 13-11-2025

OPINION:-
Single live intrauterine pregnancy of G.A.- 13W4D .by- VX presentation.

placenta- POSTERIOR .AFI- ADEQUATE . NO Cord around neck in present scan.

This is not a medicolegal document
Not all congenital anomalies get detected by USG. [ADV-ANAMOLY SCAN AT 19-22W]

In this screening Scan all foetal anomalies may not necessarily be detected at every Examination due to technical difficulties or fetal position not valid for medicolegal purpose. I have neither detected nor disclosed the sex of the fetus to anybody.

Referral Doctor: DR. SHWETAL
ADGUDWAR (BANDAWAR)

Reported by Dr.: DR. SHWETAL
ADGUDWAR (BANDAWAR)

12/05/2025

Dr. Mrs. Shwetal Bandawar
M.B.B.S., Dip. O.G.
R. No. 2002/052274
CONSULTING OBST. & GYNAECOLOGIST
PCPNDT No. - 79

SAI HOSPITAL. SINDEWAHI

SAI HOSPITAL. NEAR POLICE STATION SINDEWAHI

DIST.-CHANDRAPUR

Patient ID:

OB Report

Date - 12-05-25

Name: MADHURI AMRUTKAR
Weight: 0
LMP: 09/02/2025

Age: 38
Patient ID:
GA: 13W1D

Height: 0
One Fetus
EDD: 16/11/2025



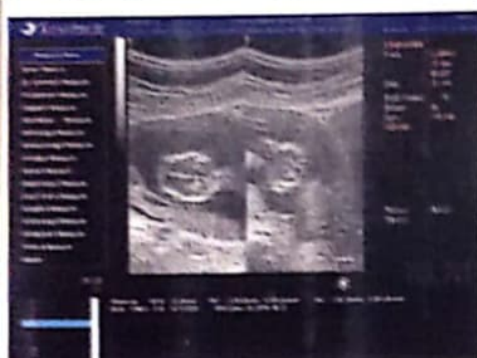

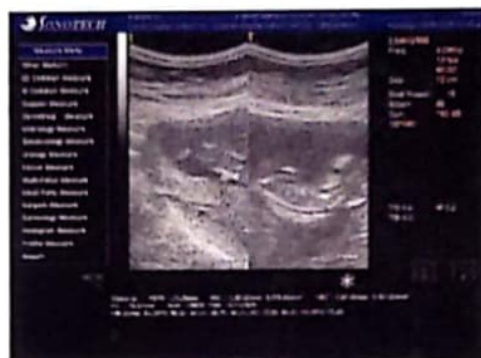

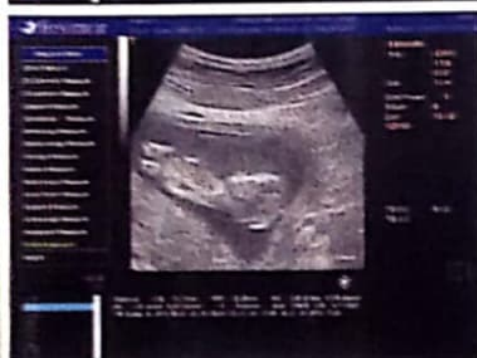

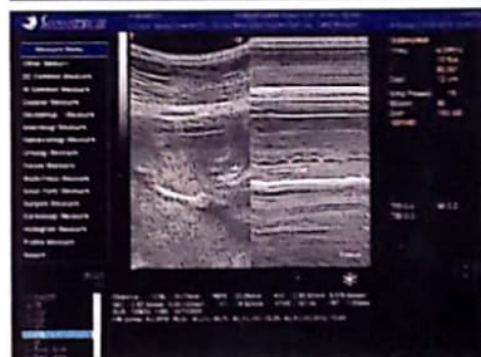

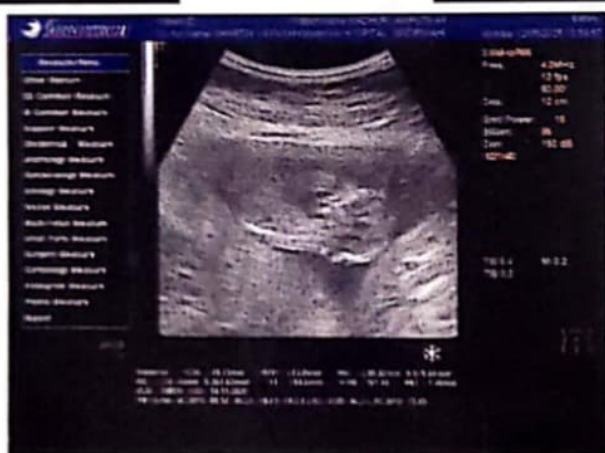

US Picked & Impressions

Referral Doctor: DR. SHWETAL
ADGUDWAR (BANDAWAR)

Reported by Dr.: DR. SHWETAL
ADGUDWAR (BANDAWAR)

Dr. Mrs. Shwetal Bandawar
M.B.B.S., D.M. G.O.
R. No. 2025/052274
CONSULTING GYN & GYNAECOLOGIST
PCPND No. - 79

1450