



TEST REQUISITION FORM (TRF)



Patient Details (PLEASE FILL IN CAPITAL LETTERS ONLY):

Name: Smt Rajkumari Gauri

Age: 25 Yrs: _____ Months _____ Days

Sex: Male ☐ Female ☒ Date of Birth: ☐ ☐ ☐ ☐ ☐ ☐ ☐ ☐ ☐ ☐

Ph: _____

Client Details:

SPP Code SPL-SC 019

Customer Name _____

Customer Contact No _____

Ref Doctor Name _____

Ref Doctor Contact No Dr. Savita Vishwakarma

Specimen Details:

Sample Collection date:

Specimen Temperature:

Sent

Frozen (<-20°C) ☐

Refrigerator (2-8°C) ☐

Ambient (18-22°C) ☐

Sample Collection Time:

AM / PM

Received

Frozen (<-20°C) ☐

Refrigerator (2-8°C) ☐

Ambient (18-22°C) ☐

Test Name / Test Code

Sample Type

SPL Barcode No

Triple Marker

Serum

B2825496

Clinical History:

Weight: 50 kg

DOB 01/09/1987

Note: Attach duly filled respective forms viz. Maternal Screening form (for Dual, Triple & Quad markers), HIV consent form, Karyotyping History form, IHC form, HLA Typing form along with TRF.

No. of Samples Received:

Received by:

प्रेरणा

एक्स-रे सोनोग्राफी सेन्टर

गंगा कॉम्प्लेक्स, म्युनिसिपल हाई स्कूल के सामने, सागर (म.प्र.)
फोन : (क्ली.) 07582-244792, (मो.) 8959942130

डॉ. प्रवीण कोहली

एम.बी.बी.एस., डी.एम.आर.ई.
पूर्व सीनियर रजिस्ट्रार मुम्बई हॉस्पिटल
पूर्व चीफ अल्ट्रासोनोग्राफी एण्ड रेडियोलॉजी
किंग फैजल हॉस्पिटल, सऊदी अरब

NAME- Smt Rajkumari Gour

AGE/SEX- 35 yrs/F

REF.BY.DR.- Savita Vishwakarma

USG- PELVIS

DATE- 17.05.2025

- Single viable foetus , unstable lie, cephalic at present .
- BPD - 26.5 mm - 14 Weeks. 5 D.
- FML - 13.9 mm - 14 Weeks. 1 D.
- Foetal cardiac pulsations are present .
- Placenta is posterior low lying and marginally covers the os.
- Volume of liquor amnii is adequate .
- Visible spine is normal.

IMPRESSION - Single viable foetus unstable lie, cephalic at present .

- App. gestational age -14 weeks.3 D.
- App. weight -102 Gms. +/- 16%.
- FHR.-156 /Mt.
- EDD- 14.11.2025.
- Posterior marginal placenta praevia.



(P. Kohli)

Note : Ultrasound scan being an investigation with technical limitations is not infallible and being the study of images needs clinical correlation.





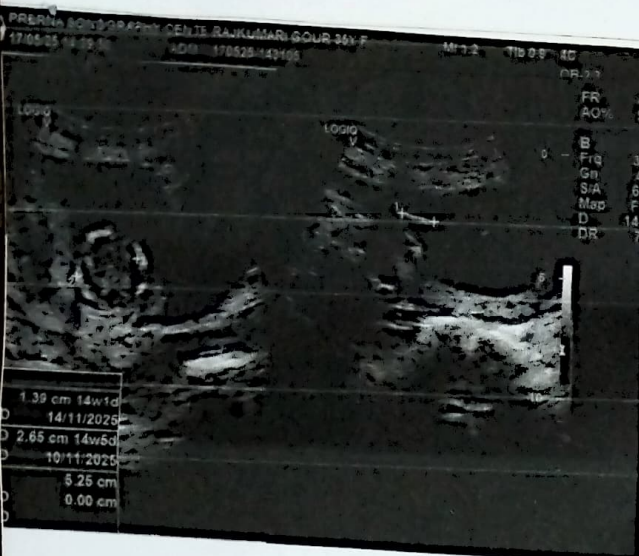

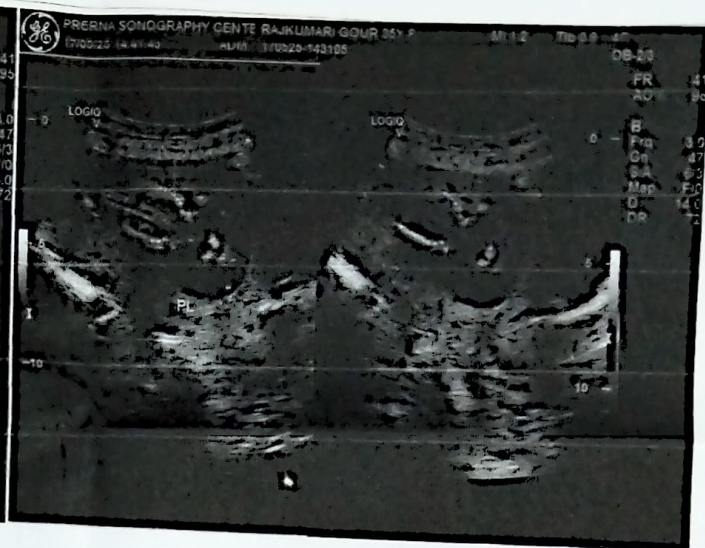

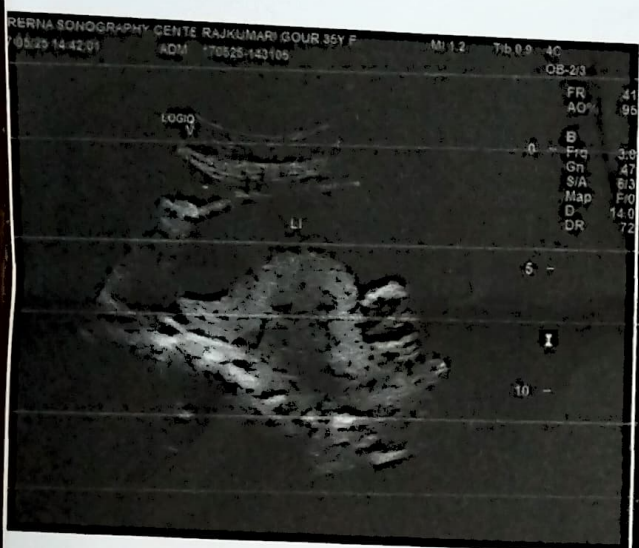

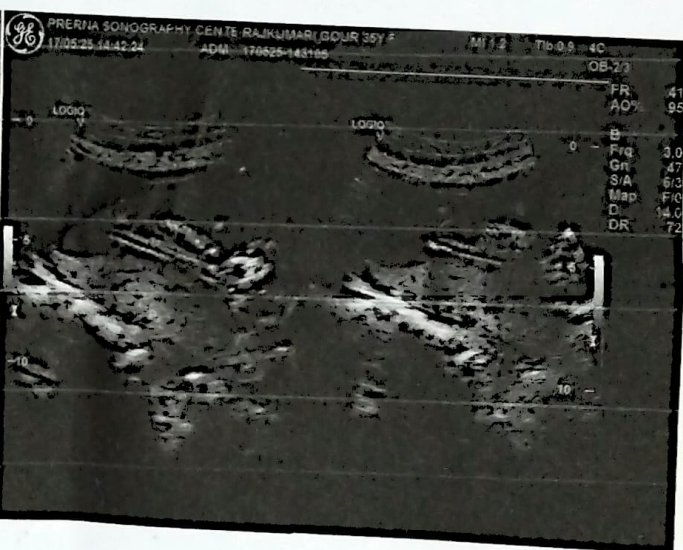

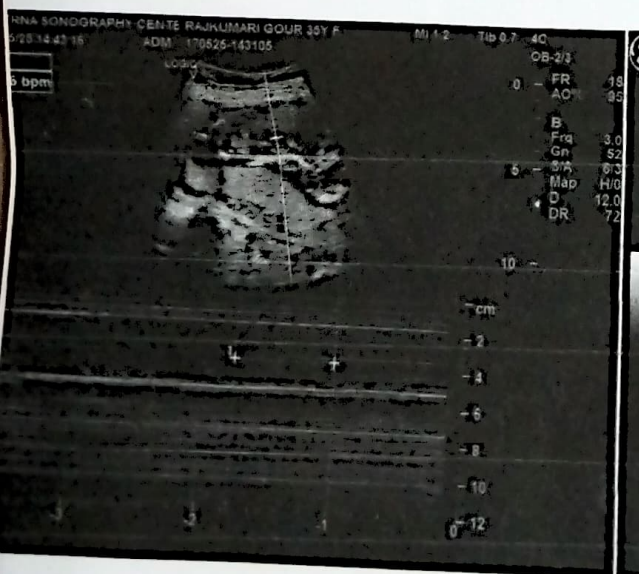

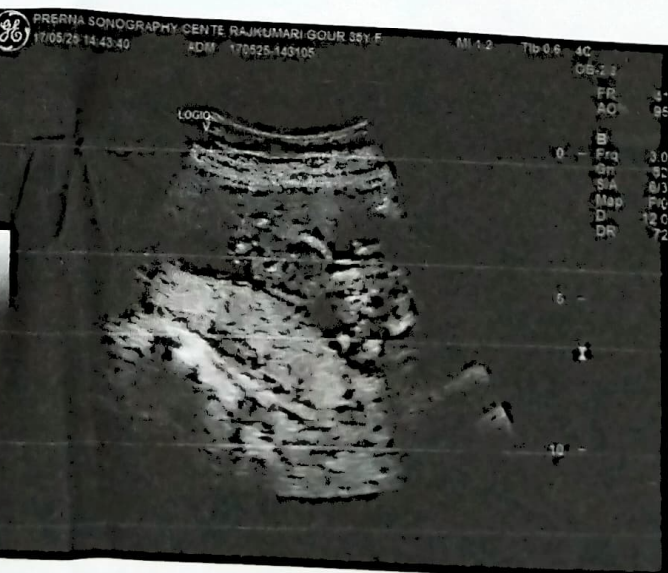

धनु श्री क्लीनिक

डॉ. सविता विश्वकर्मा
मो. 9171852870

Date : 13/5/25

Pt. Name : Mus. Raj Kumar Grewal

R_x

Age / Sex : 25 yrs / F Weight : 50 kg

LMP : 7/2/25

EDD : 18/11/25
(unc)

BP : 110/60 mm
Hg

40

BWDM ANC
wants checkup
white discharge

01M:-

UG P. UAI

Uyi Feb + 1HD

spoon about Dec 24

R

- Bifaprot - x p powder

00p ——— 00p x 1 month

- cap. fol watch
100 x 1 month

- n.b. Megmarole 150
1 stat x 10

01M:-
Soft (just palpable)

deln
485-obs
for N+NB
800

(17/5/25)

- 840F of 1400B 09

- wt 102 gm

- 156/uit

- 14/11/25

- post. marginal
placenta praevia

deln

- triple water

- CBC.

Dr. Savita Vishwakarma
BAMS CGO CCH
Reg. No. 53004

दवाईयाँ डॉक्टर को दिखाकर प्रयोग करें।

पता - हनुमान बाग, क्षमा हार्डवेयर वाली गली, आरती मेडिकल के सामने, वेगमगंज, जिला-रायसेन



भारत सरकार
Government of India

भारतीय विशिष्ट पहचान प्राधिकरण
Unique Identification Authority of India

नामांकन क्रम / Enrollment No. : 0013/05016/06893

02/05/2018
05631469

To
Rajkumari
राजकुमारी
C/O Pratap Bhanu,
H No 8,
Dhwaj,
VTC: Dhwaj,
Sub District: Begamganj, District: Raizen,
State: Madhya Pradesh, PIN Code: 464881,
Mobile: 7974822910



KF056314699FI



आपका आधार क्रमांक / Your Aadhaar No. :

5047 2956 4731

मेरा आधार, मेरी पहचान



भारत सरकार
Government of India



राजकुमारी
Rajkumari
जन्म तिथि / DOB: 01/09/1987
महिला / Female

5047 2956 4731

मेरा आधार, मेरी पहचान

02/05/2018