



जावळकर डायग्नोस्टिक सेंटर

• सोनोग्राफी • 3D/4D • कलर डॉप्लर

• यु.एस.जी.गाईड प्रोसिजर

Dr. Prasad Jawalkar

Consultant Sonologist & Radiologist

MBBS (IGMC Nagpur)

DNB Radio-Diagnosis (Hyderabad)

MNAMS, (NBE New Delhi)

Fellowship in Body Imaging (CT/MRI), Mumbai

Ex-Senior Registrar JJ Hosp & Nair Hosp, Mumbai

Ex-Assistant Professor Radiology Dept. PDMC Amravati

क्लिनिकी वेळ : सकाळी 9.30 पासून (9 PM to 9 AM ईमरजेंसी) (रविवार : सकाळी 10 ते 2)

Patient name	Mrs. NEHA SABLE	Age/Sex	26 Years / Female
Patient ID	19-05-2025-0003	Visit no	1
Referred by	Dr. MONALI KALAMBHE	Visit date	19/05/2025
LMP date	13/12/2024, LMP EDD: 19/09/2025[22W 3D] | C-EDD: 02/10/2025[20W 4D]		

OB - 2/3 Trimester Scan Report

Real time B-mode ultrasonography of gravid uterus done.

Route: Transabdominal

Single intrauterine gestation

Maternal

Cervix measured 3.35 cm in length.

Internal Os is closed.

Right Uterine	0.58	●—+— (2%)
Left Uterine	0.77	●—+— (11%)
Mean PI	0.675	●—+— (4%)

Fetus

Survey

Presentation - Changing

Placenta - Anterior in position. Grade I maturity.

Lower end is ~ 1.2 cm away from internal Os.

Liquor - Normal

Umbilical cord - Two arteries and one vein

Fetal activity present

Cardiac activity present

Fetal heart rate - 148 bpm

Biometry(Hadlock, Unit: mm)

BPD	51.4, 21W 3D	—●—+— (78%)	Long bones	Right (mm)	
HC	185.3, 20W 6D	—●—+— (54%)	Tibia	27.7, 19W 4D	—●—+— (15%)
AC	150.3, 20W 2D	—●—+— (39%)	Humerus	30.5, 20W	—●—+— (21%)
FL	31.9, 19W 6D	—●—+— (25%)	Ulna	27.6, 19W	—●—+— (8%)

EFW (grams)

BPD,HC,AC,FL 341 —●—+— (35%)

Aneuploidy Markers (mm)

Nasal Bone Present

Nuchal Fold Normal

Add : Diware Sadan, Ground Floor, Behind Maharashtra Bank, Near Dr. Sunil Deshmukh House, Rukhmil Nagar, Amravati.
Contact : +91 8668259479 / +91 9028126769 E-mail : jawalkardiagnosics@gmail.com

Mrs. NEHA SABLE / 19-05-2025-0003 / 19/05/2025 / Visit No 1

Fetal Anatomy

Head

Midline falx seen.
Both lateral ventricles appeared normal.
Posterior fossa appeared normal.
No identifiable intracranial lesion seen.

Neck

Fetal neck appeared normal.

Spine

Entire spine visualised in longitudinal and transverse axis.
Vertebrae and spinal canal appeared normal

Face

Fetal face seen in the coronal and profile views.
Both orbits, nose and mouth appeared normal

Thorax

Both lungs seen.
No evidence of pleural or pericardial effusion.
No evidence of SOL in the thorax.

Heart

Heart appears in the mid position.
Normal cardiac situs. Four chamber view normal. Outflow tracts appeared normal. **This study does not include fetal echo, fetal echo is separate study to be done at 22-24 weeks. Therefore, all cardiac fetal anomalies may not necessarily be detected.**

Abdomen

Abdominal situs appeared normal.
Stomach and bowel appeared normal.
Normal bowel pattern appropriate for the gestation seen.
No evidence of ascites.
Abdominal wall intact.

KUB

Right and Left kidneys appeared normal.
Bladder appeared normal

Extremities

All fetal long bones visualized and appear normal for the period of gestation.
Both feet appeared normal

(It must be noted that detailed fetal anatomy may not always be clear due to technical difficulties related to position/movement, amniotic fluid volume, tissue echogenicity & maternal abdominal wall thickness. This study does not include fetal echo, fetal echo is separate study. Therefore all fetal anomalies may not necessarily be detected).



जावळकर डायग्नोस्टिक सेंटर

• सोनोग्राफी • 3D/4D • कलर डॉप्लर
• यु.एस.जी.गाईडेड प्रोसिजर

Dr. Prasad Jawalkar

Consultant Sonologist & Radiologist

MBBS (JGGMC Nagpur)

DNB Radio-Diagnosis (Hyderabad)

MNAMS, (NBE New Delhi)

Fellowship In Body Imaging (CT/MRI), Mumbai

Ex-Senior Registrar JJ Hosp & Nair Hosp, Mumbai

Ex-Assistant Professor Radiology Dept, PDMC Amravati

क्लिनिकची वेळ : सकाळी 9.30 पासून (9 PM to 9 AM ईमरजेंसी) (रविवार : सकाळी 10 ते 2)

Mrs. NEHA SABLE / 19-05-2025-0003 / 19/05/2025 / Visit No 1

Impression

Single intrauterine gestation corresponding to a gestational age of 20 Weeks 4 Days

Gestational age assigned as per biometry (BPD,HC,AC,FL)

Menstrual age 22 Weeks 3 Days

Corrected EDD 02-10-2025

Placenta - Anterior in position. Grade I maturity.

Presentation - Changing

Liquor - Normal

Estimated fetal weight according to BPD,HC,AC,FL :- 341 + / - 34.1 gms.

No significant morphological abnormality seen in visualized fetal part for the gestational age.

Suggested follow up scan for evolving anomalies and fetal echo.

2nd trimester screening for Downs

Maternal age risk 1 in 1264

Fetus	2nd Trimester Downs Risk Estimate
-------	--------------------------------------

A	1 in 4213
---	-----------

Disclaimer

DIAGNOSTIC CENTRE

[I, Dr. PRASAD JAWALKAR, declared that while conducting USG on this patient, I have neither detected nor disclosed the sex of her fetus to anybody in any manner.]

Dr. Prasad Jawalkar
MBBS, DNB (Radio-Diagnosis)
MBBS, DNB (Radio-Diagnosis)
CONSULTANT RADIOLOGIST

Reg No. MMC 2012/12/3345

All ultrasound examination has technical limitations and the results are not always 100% accurate
It is a professional opinion, not valid for medico legal purpose

Add : Diware Sadan, Ground Floor, Behind Maharashtra Bank, Near Dr. Sunil Deshmukh House, Rukhmil Nagar, Amravati.

Contact : +91 8668259479 / +91 9028126769 E-mail : jawalkardiagnostics@gmail.com

JAWALKAR DIAGNOSTIC CENTRE, RUKHMINI NAGAR, AMRAVATI

Mrs. NEHA SABLE / 19-05-2025-0003 / 19/05/2025 / Visit No 1

Visit(s) used : 19/05/2025





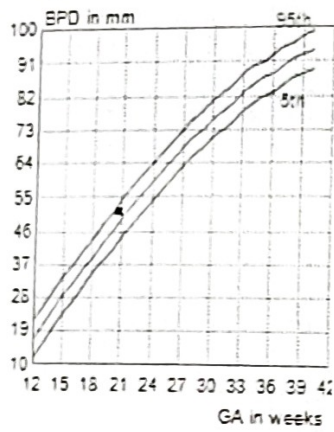

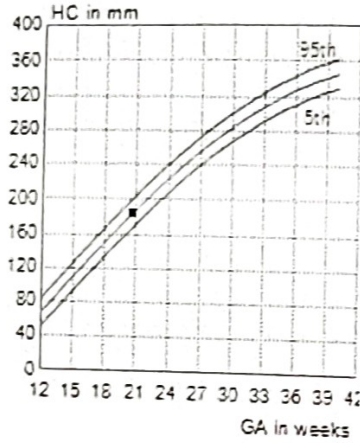

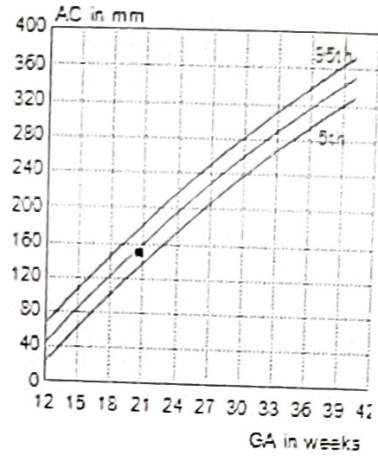

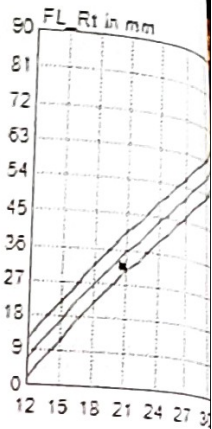

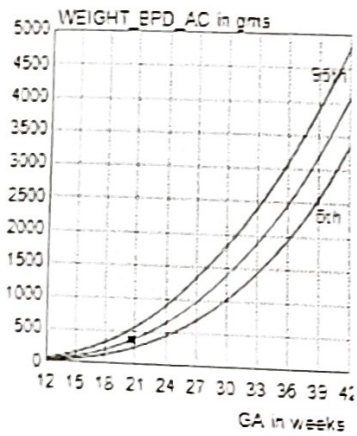

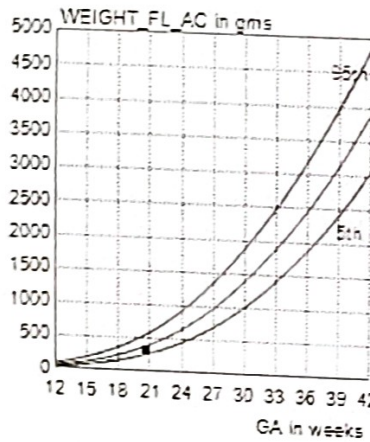

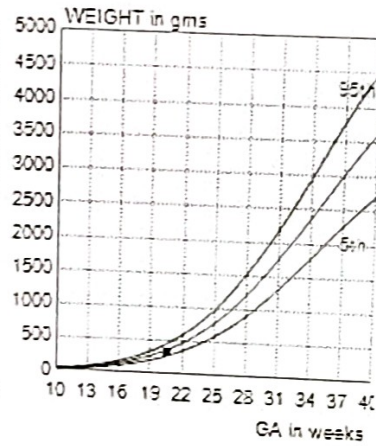

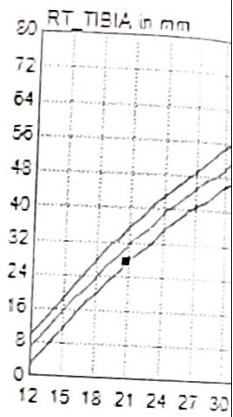

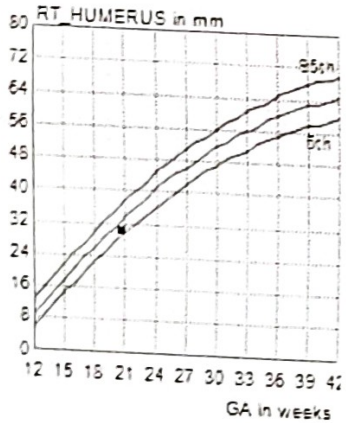

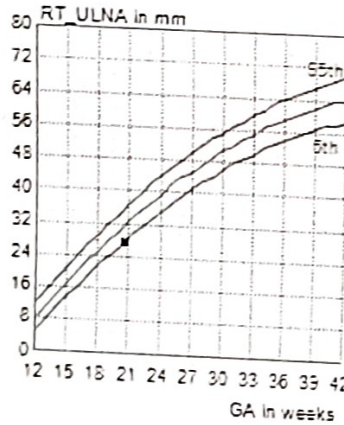

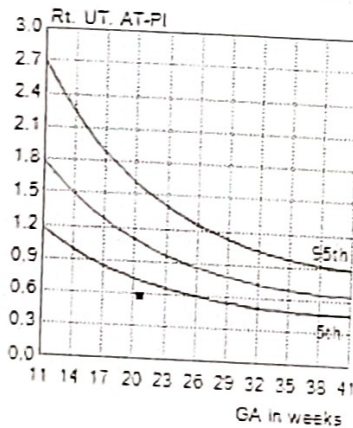

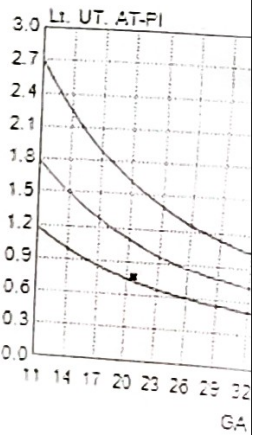

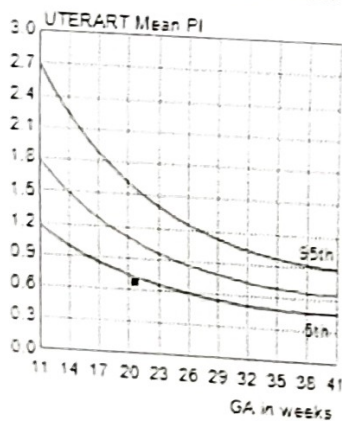

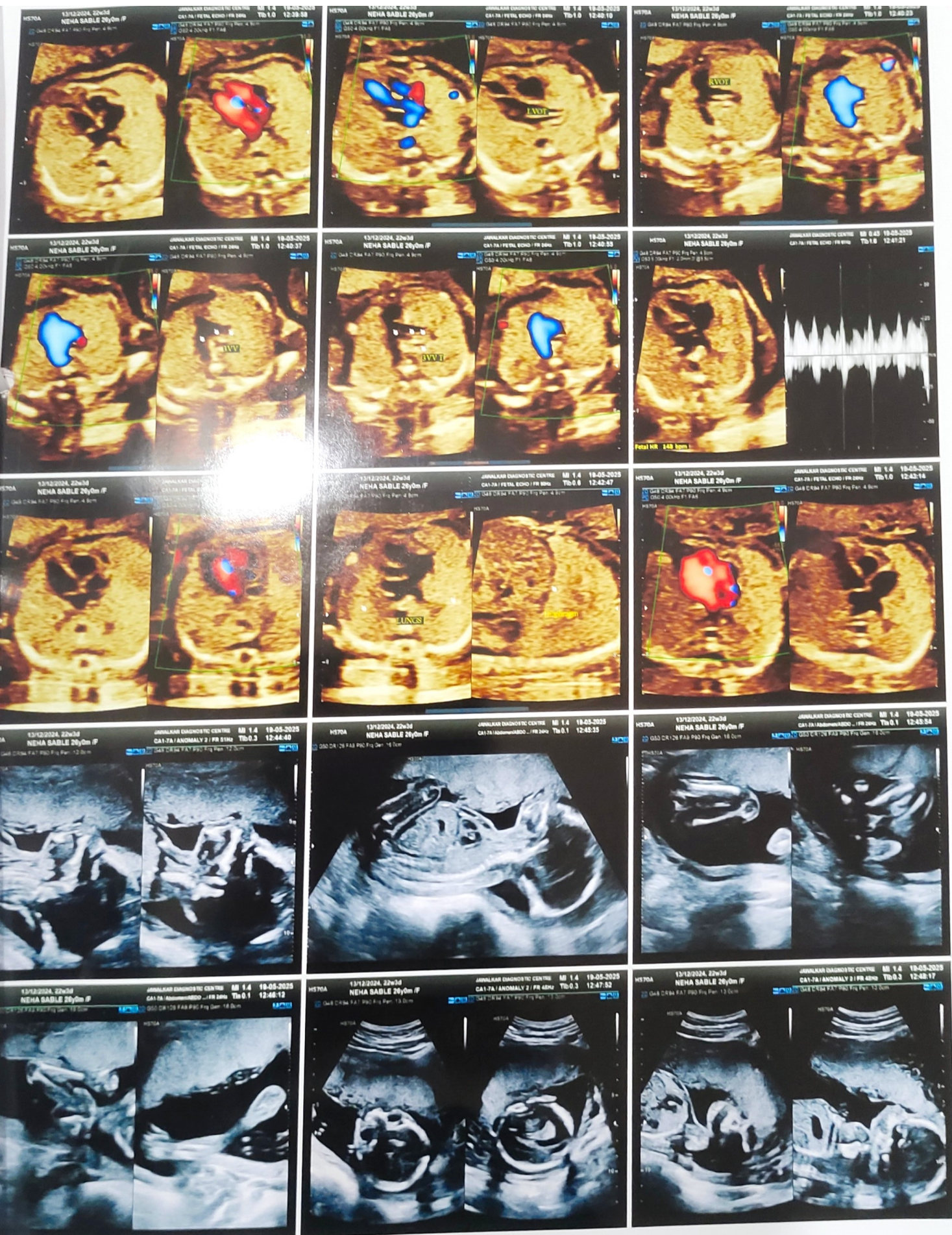

JAWALKAR DIAGNOSTIC CENTRE, RUKHMINI NAGAR, AMRAVATI

Mrs. NEHA SABLE / 19-05-2025-0003 / 19/05/2025 / Visit No 1

