

Shalu

Imp 23.02.2025

|DOB .27.08.1994

hight 166cm

wight 54



राधा कृष्ण डायग्नोस्टिक सेन्टर



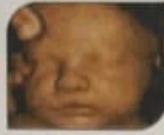

डॉ विनय अग्रवाल

डी.एन.बी. (रेडियोलॉजिस्ट) चेंनई
पूर्व सीनियर रेडियोलॉजिस्ट, AIIMS, रायपुर
पूर्व सीनियर रेडियोलॉजिस्ट, RIMS, रायपुर
रजि.नं. : CGMC 4728/2013

कुण्डला नर्सिंग होम के पास, दर्रीपारा, अम्बिकापुर, सरगुजा (छ.ग.)

PT. NAME : MRS. SHALU YADAV

AGE/SEX: 30Y/F

REF. BY : DR. ANKITA GOYAL

DATE: 27.05.2025

FIRST TRIMESTER ULTRASOUND (NT NB SCAN)

L.M.P- 23/02/2025
GA BY L.M.P- 13week 2 day.
EDD BY L.M.P- 30/11/2025

FINDINGS.

- Single live intrauterine fetus.
- Cardiac Pulsations seen.
- HR - 156b/min
- The CRL = 72.3mm = 13 wks. 3 days
- Nuchal translucency {NT} : 1.2 mm.
- Nasal bone : seen (~2.4mm)
- Ductus venous flow appears normal.
- Ductus venous PI : 0.6
- Presentation = variable
- Placenta - It is located posterior
& Shows grade 0 Maturity
- * Amniotic fluid : Adequate.
- * Cervical length : 3.1 cm.
- The **EDD** by USG is 29.11.2025
- Right uterine artery PI: 0.9
- Left uterine artery PI: 1.5
- Mean PI - 1.2
- All four limbs normal, 3vc seen
- Stomach bubble seen in normal position

IMPRESSION: - SINGLE, LIVE, INTRAUTERINE PREGNANCY 13WKS 3DAY.

(due to various reasons all fetal anomalies may not be diagnosed)

ADV-BLOOD MARKER CORR.

DR. VINAY AGRAWAL
Consultant Radiologist & sonologist
EX. SENIOR RADIOLOGIST (AIIMS RAIPUR)

This Report is Not Valid For MLC Purpose

प्रतिदिन समय : प्रातः 8 बजे से शाम 8 बजे तक

4 डी सोनोग्राफी • कलर सोनोग्राफी • डिजिटल एक्स-रे • ईसीजी • 2 डी इको • खून जाँच एवं पेशाब जाँच