



VARAD GANESH

Xray - Sonography / CT Scan

Opp. Varad Ganesh Mandir, Samarth Nagar, AURANGABAD.

Patient name	Mrs. SHIRGATHI PRAKASH	Age/Sex	23 Years / Female
Patient ID	20250603-123450-03ED	Visit no	1
Referred by	Dr. SNEHA GADAPPA	Visit date	03/06/2025
LMP date	12/01/2025, LMP EDD: 19/10/2025		

OB - 2/3 Trimester Scan Report

Real time B-mode ultrasonography of gravid uterus done.

Route: Transabdominal

Single intrauterine gestation

Maternal

Cervix measured 3.80 cm in length.

Right Uterine	1.02	—●— (42%)
Left Uterine	1.3	—●— (60%)
Mean PI	1.16	—●— (57%)

Fetus

Survey

Presentation - CHANGING

Placenta - Fundoposterior

Liquor - Adequate

Amniotic fluid index = 21 cms

Umbilical cord - Two arteries and one vein

Fetal activity present

Cardiac activity present

Fetal heart rate - 146 bpm

Biometry (Hadlock, Modiscan, Unit: mm)

BPD	44.5, 19W 3D	—●— (26%)	Long bones	Right (mm)	
HC	162, 19W	—●— (5%)	Tibia	27.7, 10W 4D	—●— (21%)
AC	162.5, 21W 2D	—●— (71%)	Humerus	31.1, 20W	—●— (39%)
FL	30.3, 19W 3D	—●— (18%)	Radius	24.0, 10W	—●— (17%)

EFW (grams)

BPD, HC, AC, FL 342 —●— (45%)

TCD : 21 mm —●— (75%)

Other Biometries (mm/ms)

BOD 32.3 —●— (39%)

Fetal Anatomy

Head

Right lateral ventricle measured 5 mm

Cisterna magna measured 2.5 mm

Midline falx seen.

Both lateral ventricles appeared normal.



For Appointment -9028021213

It detected nor disclosed the sex of her fo



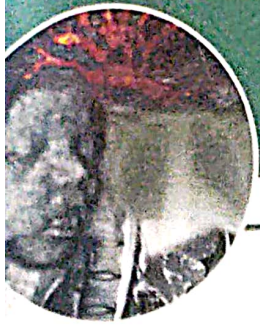

VARAD GANESH

Xray • Sonography / CT Scan

Opp. Varad Ganesh Mandir, Samarth Nagar, AURANGABAD

Mrs. SHIRSATH PRAGATI / 20250603-123450-03EB / 03/06/2025 / Visit No 1

Posterior fossa appeared normal.
No identifiable intracranial lesion seen.

Neck

Fetal neck appeared normal.

Spine

Entire spine visualised in longitudinal and transverse axis.
Vertebrae and spinal canal appeared normal

Face

IOD 10.5 mm
Fetal face seen in the coronal and profile views.
Both orbits, nose and mouth appeared normal

Thorax

Both lungs seen.
No evidence of pleural or pericardial effusion.
No evidence of SOL in the thorax.

Heart

Heart appears in the mid position.
Normal cardiac situs. Four chamber view normal.
Outflow tracts appeared normal.

Abdomen

Abdominal situs appeared normal.
Stomach and bowel appeared normal.
Normal bowel pattern appropriate for the gestation seen.
No evidence of ascites.
Abdominal wall intact.

KUB

Right and Left kidneys appeared normal.
Bladder appeared normal

Extremities

All fetal long bones visualized and appear normal for the period of gestation.
Both feet appeared normal

Impression

Single gestation corresponding to a gestational age of 20 Weeks 2 Days
Gestational age assigned as per LMP
Placenta - Fundoposterior
Presentation - CHANGING
Liquor - Adequate
Estimated fetal weight according to BPD,HC,AC,FL :- 342 + / - 34.2 gms.

DR. ANIRUDDHA KULKARNI
M.D.



For Appointment -9028021213



Name : SHIRSATH PRAGATI



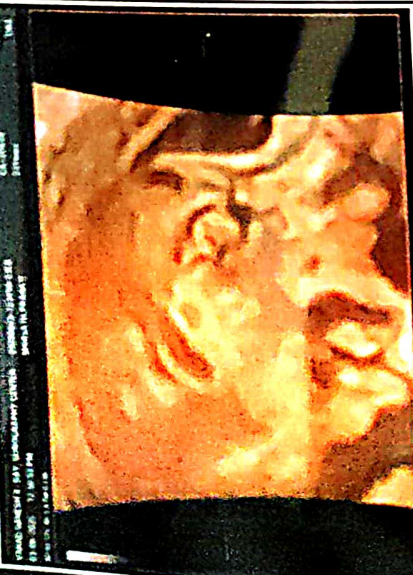

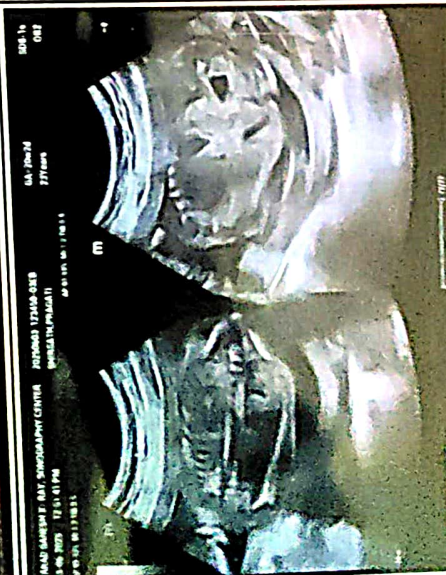

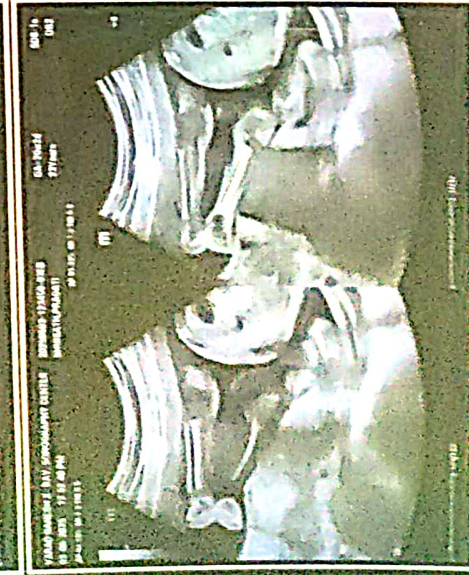

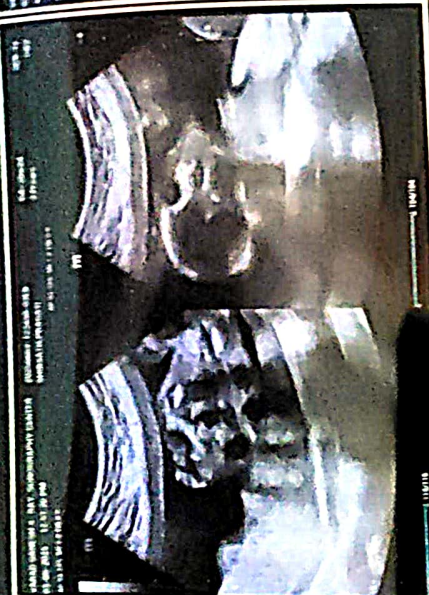

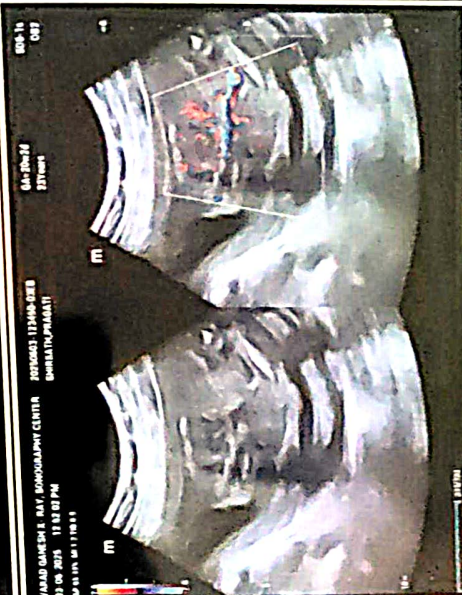

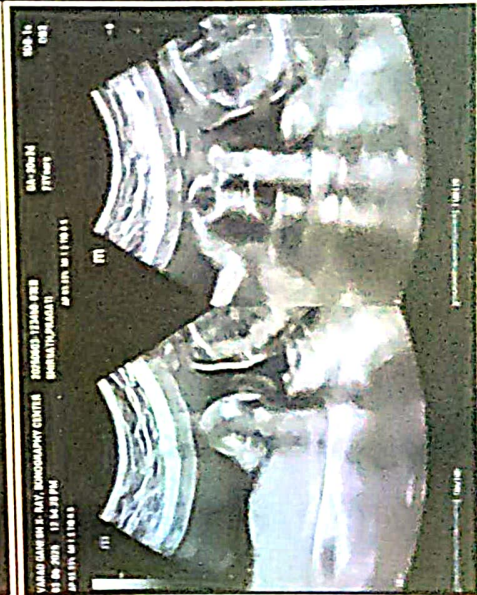

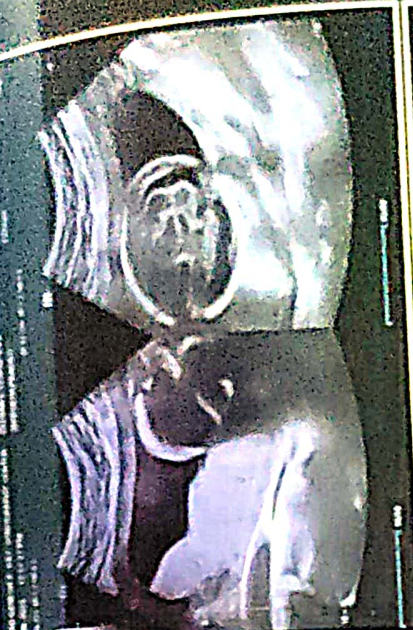

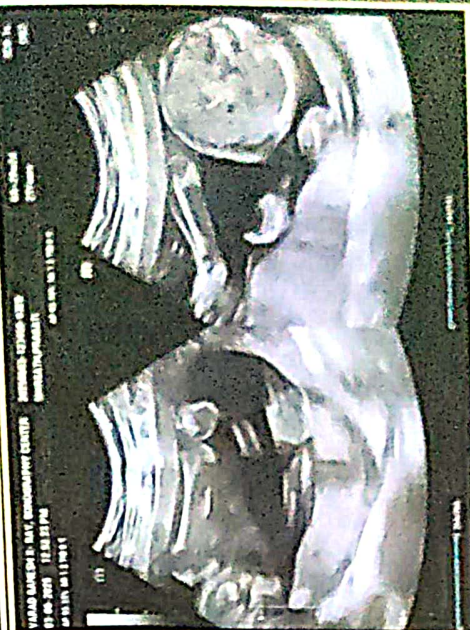

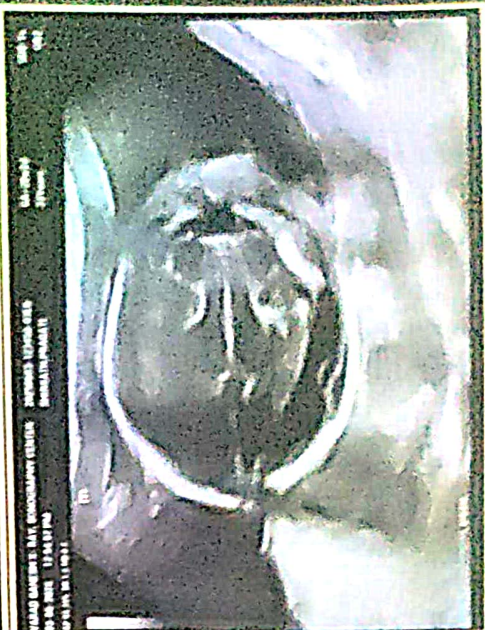

G-1 Hospital

Sonography Centre

Dwarakadas Hagar, Opp Sky City Lane, Beed By Pass Aurangabad-431001

Tel no - 0240-2950009 Mobile- 9011928220

ANC CHECKUP

6-8 WEEKS	• USG OBS(COMPLETE SCAN) ✓ • ANC PROFILE * Blood group * CBC * Urine routine * IFT * HIV/HBSAG/VDRL * Sickle & Thal screen
11-14 weeks	• NT SCAN ✓ • NIPT/DOUBLE MARKER ✓
16-18 WEEKS	• QUADRAPLE MARKER (If markers not done earlier)
18-20 WEEKS	• ANOMALY SCAN
20-24 WEEKS	• FETAL ECHO • OGCT/BSL(F)& (PPV/HBA1C)
28-30 WEEKS	• CBC • TT/UTL2 (4 WEEKS APART) • GROWTH SCAN WITH DOPPLER
31-32 WEEKS	• FOLLOW-UP ✓
WEEKLY	• LIQUOR/PLACENTIA
35-36 WEEKS 37+ WEEKS	• CBC • COMPLETE SCAN

G-1 HOSPITAL Aurangabad

Name: Mr. Prayati Prakash Shivbath

Age: 23 y M/H PMC-REG IMP 12.1.25 EDD

Address: Nandavac O/H: 1st FTND - m - 1/2 active

Ph.: Arbad (+110 kg AntiD)

V.S. NAD R.S.: Clear High Risk Factors:

Date	Hf of uterus	Presentation & of Position	F.H.S.	Odemd	B. P. MM Hg	Weight Kg	HB gm%	Urine
2-25				VPT	118			
3-25				7.00	108			
4-25	13 w				122	56.5 kg		
5-25	17-18 w	LB (+)			80			
6-25	20 w	LB (+)			118	56.3 kg		
					70			
					108/72	56.4 kg		

Blood Grouping & Rh Typing Inj. TT 1st Dose-Dt. Inj. TT 2nd Dose-Dt.

(29.4.25) One negative Mother ID / After ID

Ib: 11.2 g/l

Urine Bram: NAD

DRL: NL

Blood Sugar: 82 w/l

HBSAg: NL

HIV:

Sr. TSH: 1.48 uIU/ml

Other Investigations:

Sonography Report: 12.3.25 - S/O SLUP 7 w 40

16.4.25 - S/O SLUP 13 w 10 preg NAD

3.6.2



स्वस्तिक पॅथॉलॉजी लॅब
SWASTIK PATHOLOGY LAB

Dr. Rita Kataruka

M.B.B.S., M.D. Pathology

**Shop No. 108, Kallash Market ,
Railway station Road, Padampura,
Ahilyabai Holkar Chowk, Aurangabad.**

डॉ. रीता कटारुका

एम.बी.बी.एस., एम.डी. पॅथॉलॉजी

शॉप नं. १०८, कैलास मार्केट,

रेल्वे स्टेशन रोड, पद्मपुरा,

अहिलाबाई होळकर चौक, औरंगाबाद.

Mob.: +91 84598 34370 / 9545139197 +91 240 295 3321

<https://g.co/kgs/hQEVRq> Email : swastiklab2019@gmail.com

आमची कोठेही शाखा नाही.

Dr. Rita Kataruka

Date.:

Please carry out the following investigation for

Name of patient :

Age : 23 Years :: Sex : M / F

Clinical History :

Investigations :

Special Remark / Characteristic (If any)

क्रांती चौक

उस्मानपुरारोड

गोपाल टी कॉर्नर

पदमपुरा

बन्सीलाल नगर चौक

रेल्वे स्टेशन रोड

कैलास मार्केट,
स्वातिक लॅव

फायर
स्टेशन

Referred By Dr.

वेळ: स. ७ ते रात्री १०

रविवार : स. ७ ते ३ पर्यंत

कर्करोग (कैंसर) तपासणी अल्प दरात उपलब्ध

Home services available