

(2) Mrs. Ankita Thakur

Age - 33 y/f

Double Marker

DOB - 31/1/1993

UMP - 04/3/2025

Height - 5'2"

Weight - 56 Kg.



समाधान Diagnostics



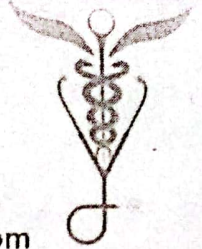

Jagwani's Complex, Plot No. -17, 481/49, Krishna Talkies Road,
Opposite Ayodhya Dairy, Maitri Nagar, Risali, Bhilai (Chhattisgarh)
0788-4903981 +91 7724814375 samadhandiagnostics@gmail.com

NAME: MRS. ANKITA THAKUR 33 Y/F
REF: DR. MANASI GULATI, OBGY

DATE: June 2, 2025

USG OBSTETRICS (NT-NB AND DOPPLER SCAN) :

LMP: 04.03.2025 EGA: 12 wks 6 days EDD by LMP: 09.12.2025

A single smooth intrauterine gestational sac is seen.

A single foetus is seen inside.

Cardiac activity present. FHR: 173 bpm

Placenta forming fundus - anteriorly, grade 0.

There is no evidence of any sac separation or bleed noted.

Internal os is closed.

There is no obvious adnexal pathology seen.

Cervical length: 31.2 mm

N.T: 1.4 mm

N.B: seen,

CRL: 65.4 mm.

This corresponds to 12 wks 6 days.

EDD by USG: 09.12.2025

Ductus venosus waveform is normal (Triphasic spectral waveform).

Uterine artery Doppler :-

Vessel	Peak Syst Vel Cm/sec.	End Diast. Vel cm/sec	PI	RI	S/D Ratio
Right Ut. Art.	30.12	12.54	0.93	0.58	2.4
Left Ut. Art.	32.2	14.15	0.89	0.71	2.2

FETAL ANATOMY (LEVEL I)

Cranium :-

- Foetal cranial structures are grossly normal in the current scan.
- Both the lateral ventricles and choroid plexuses appear normal. No choroid plexus cyst seen.
- Falx is midline.
- Skull bones appear normally ossified and normal in shape

PTO

Antenatal Invasive Procedures - Amniocentesis, Chorionic Villus Sampling, Amnioreduction, Genetic Counselling, Newborn Screening etc..

- FETAL ECHO CARDIOGRAPHY
- एन.टी. स्कैन (NT-SCAN)
- एनॉमली स्कैन (ANOMALY SCAN)

- RENAL DOPPLER
- CAROTID DOPPLER
- THYROID ULTRASOUND

- FNAC
- BIOPSY
- FGC

- COMPLETE PATHOLOGY LAB INCLUDING HORMONES
- ALL TYPES OF CONSULTATIONS



समाधान Diagnostics



Jagwani's Complex, Plot No. -17, 481/49, Krishna Talkies Road,
Opposite Ayodhya Dairy, Maitri Nagar, Risali, Bhilai (Chhattisgarh)
0788-4903981 © +91 7724814375 [E] samadhandiagnostics@gmail.com

NAME: MRS. ANKITA THAKUR 33 Y/F
REF: DR. MANASI GULATI, OBGY

DATE: June 2, 2025

Contd..

Nasal bone :- seen

Chest :-

- Lungs and diaphragm appears normal.

Spine :-

- Grossly appears normal.

Abdomen :-

- Abdominal wall continuity seems maintained.
- Bowel echogenicity is normal.
- Stomach bubble seen, bladder seen.

Extremities :-

- All the four limbs are seen. Three segments seen in all the limbs.

IMPRESSION.

- A single live intrauterine pregnancy of gestational age of 12 wks 6 days.

I, Dr Samir Kathale the undersigned declare that while conducting ultrasonography/image scanning on Mrs Ankita have neither detected nor disclosed the sex of her fetus to anybody in any manner.

DR. MANISH BHANDARI
MBBS, DMRE
(RADIOLOGIST)

DR. SAMIR KATHALE
MBBS, DNB (Radiodiagnosis), MNAMS
Certifications and Training in Fetal Imaging,
Fetal Echocardiography & Fetal Therapy.

This is only a professional opinion and not the final diagnosis and should be correlated with clinical and other parameters.

Non Invasive Procedures - Amniocentesis, Chorionic Villus Sampling, Amnioreduction, Genetic Counselling, Newborn Screening etc...

• L ECHO CARDIOGRAPHY
• टी. स्कैन (NT-SCAN)
• टी. स्कैन (ANOMALY SCAN)

• RENAL DOPPLER
• CAROTID DOPPLER
• THYROID ULTRASOUND

• FNAC
• BIOPSY
• E.C.G.

• COMPLETE PATHOLOGY LAB
INCLUDING HORMONES
• ALL TYPES OF SONOGRAPHY