Ultrasound Image Report

Page 1 of 1



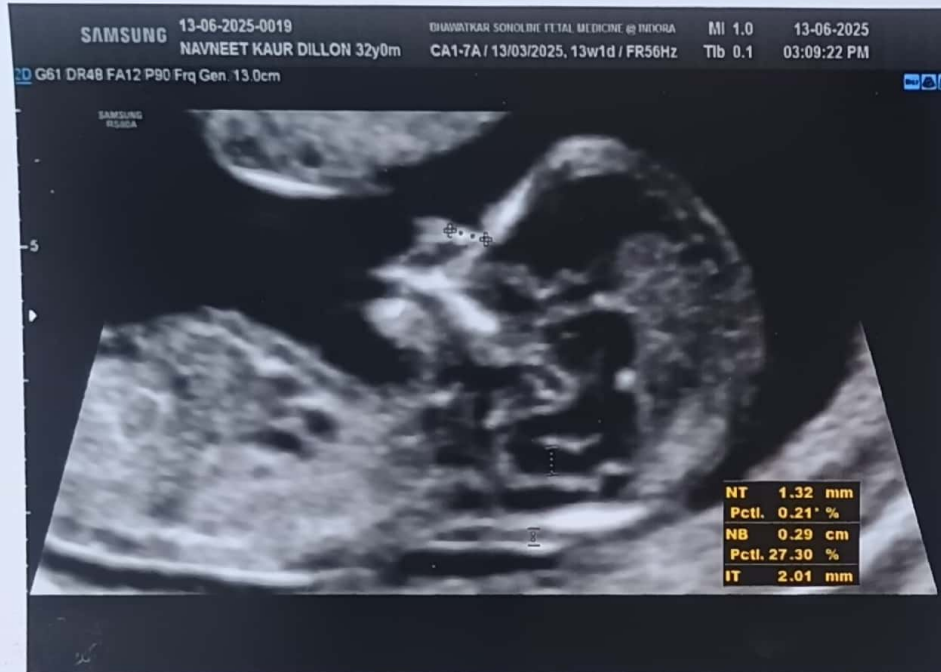

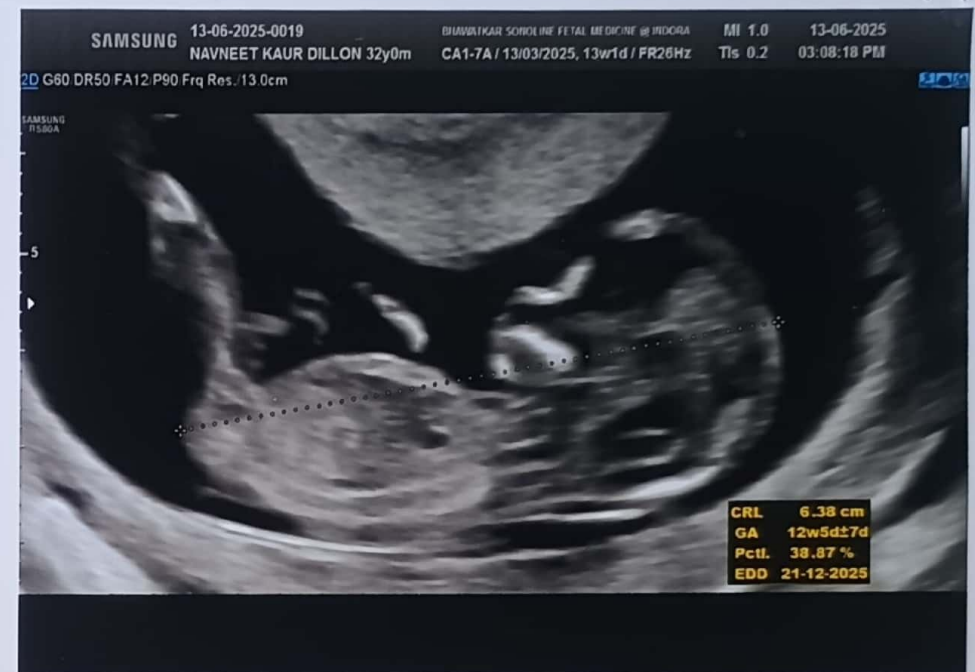

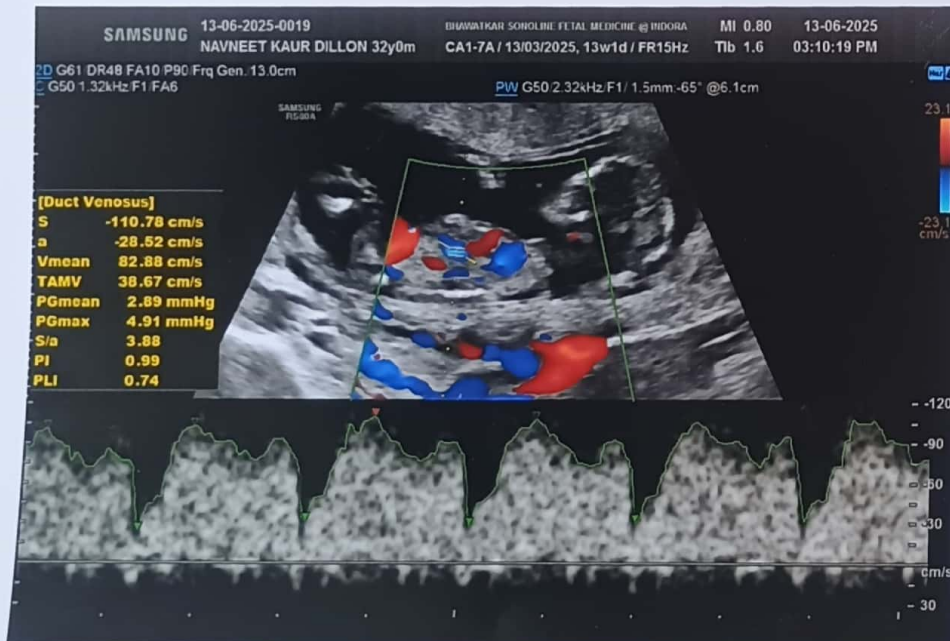

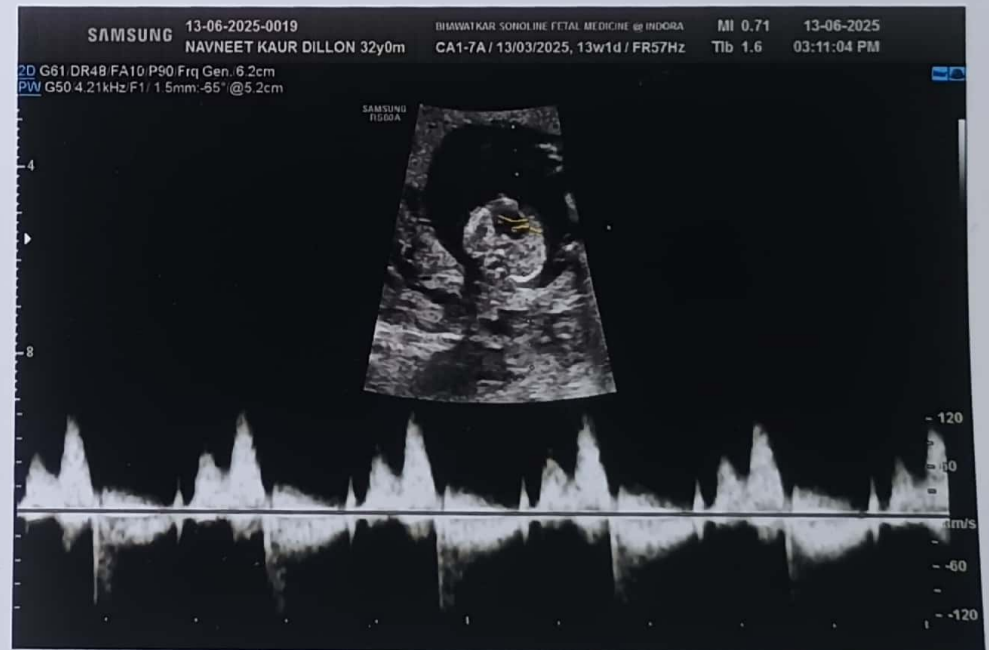

Ultrasound Image Report

Page 1 of 1

Patient

Exam

ID
Name
Birth Date
Gender

13-06-2025-0019
NAVNEET KAUR DILLON
13061993
Female

Accession #
Exam Date
Description
Sonographer

13062025



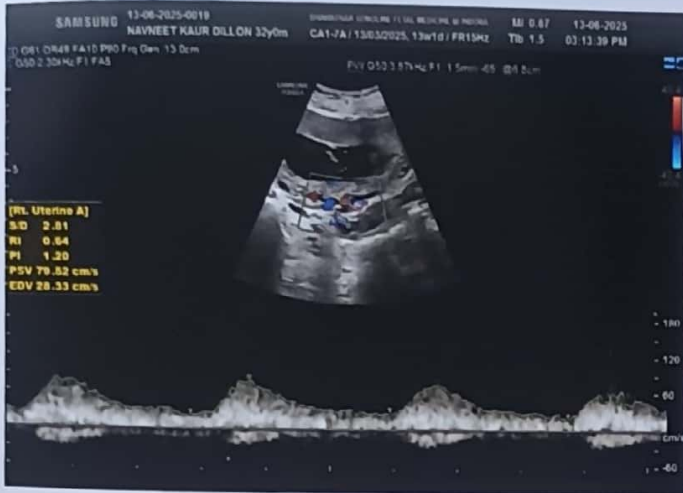

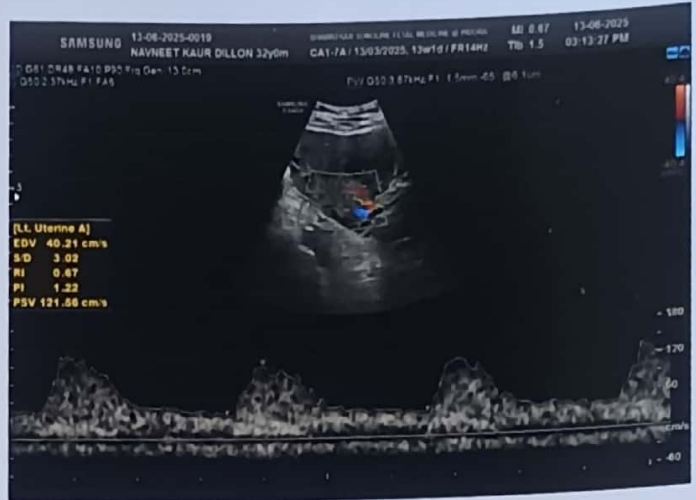

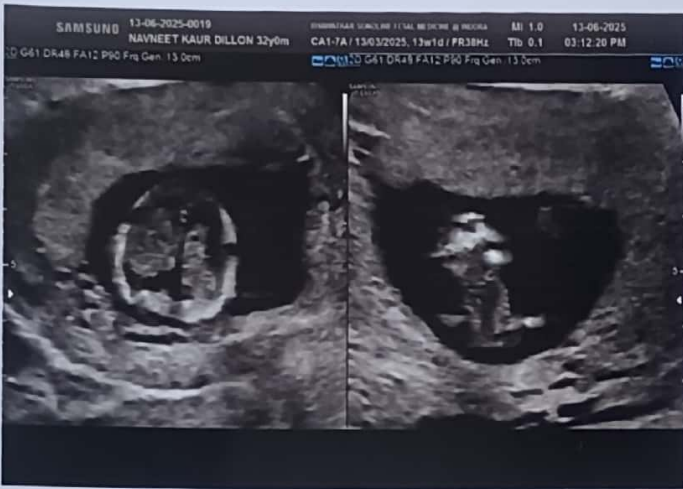

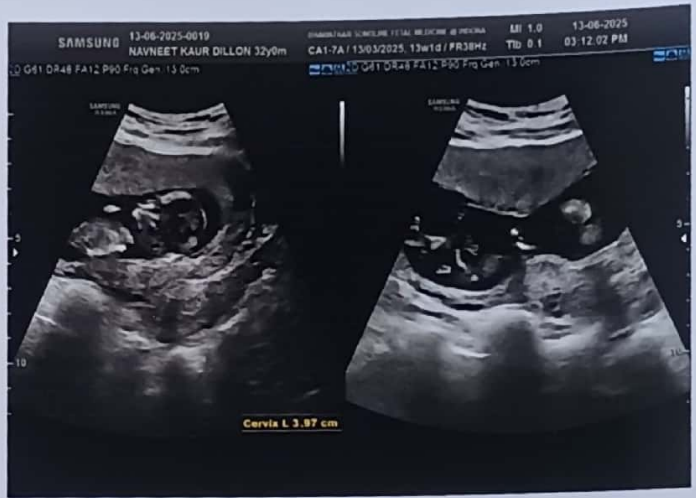

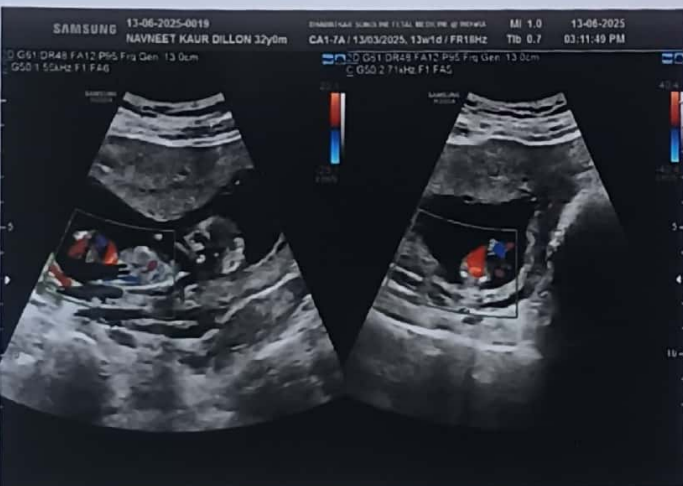

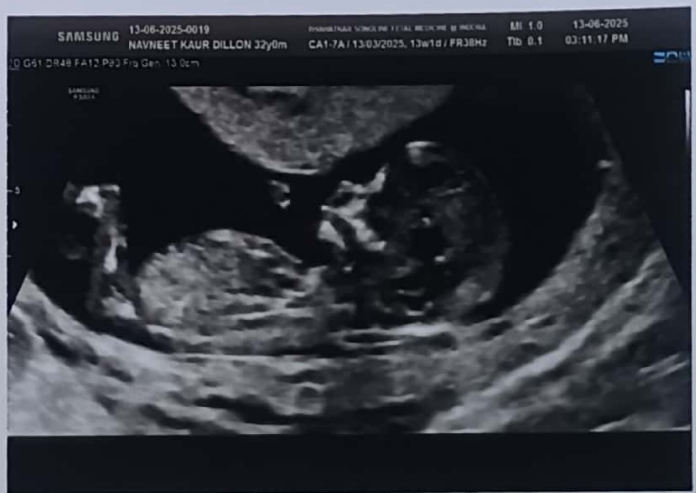

SONOLINE (Ph.2644889)
BHAWATKAR DIAGNOSTIC CENTRE

Dr. Mrs. Manisha Bhawatkar

M.B.B.S., D.M.R.E (FMF203671)
(Mumbai)

Reg.No 1025/03/2003 *Consultant in FETAL MEDICINE*
& *RADIOLOGIST Certified fellow SCHOLAR MD, INDIA.*

101, Karamsheel Heights, Infront Of Maharashtra Emporium, Dr Ambedkar Marg, Indora Square, Nagpur

Dr. Ashish Bhawatkar

M.B.B.S. D.M.R.D. (FMF203670)
(Govt. medical college, Nagpur)

Reg. No. 083558 *Consultant in FETAL MEDICINE*
& *RADIOLOGIST Certified fellow SCHOLAR MD, INDIA.*

Patient name Mrs. NAVNEET KAUR DILLON
Patient ID 13-06-2025-0019
Referred by Dr. SWATI BHAVE MBBS MD
LMP date 13/03/2025, LMP EDD: 18/12/2025[13W 1D]

Age/Sex 32 Years / Female
Visit no 1
Visit date 13/06/2025

OB - Early pregnancy Scan Report

Indication(s)

NT SCAN

Real time B-mode ultrasonography of gravid uterus done.

Route: Transabdominal

Single intrauterine gestation

Maternal

Cervix measured 3.97 cm in length.

INTERNAL OS CLOSED

Fetus

Survey

Placenta : Anterior
Liquor : Adequate
Fetal activity : Fetal activity present
Cardiac activity : Cardiac activity present
Fetal heart rate - 148 bpm

Biometry (mm)

CRL	63.8, 12W 5D	—●— (29%)
BPD	20.6, 13W 1D	—●— (41%)
HC	79.3, 13W 3D	—●— (36%)
AC	57.9, 12W 4D	—●— (44%)
FL	8.9, 12W 5D	—●— (27%)

IT - 2.01 mm



Aneuploidy Markers

Nasal Bone : 2.9 mm - Seen

Nuchal translucency : 1.32 mm Normal.

Ductus venosus : Normal flow.

Tricuspid regurgitation : No TR.

Fetal Anatomy

Intracranial structure appeared normal. Midline falx seen .

Both lateral ventricle appeared normal..

No identifiable lesion seen .

Neck appeared normal.

Foetal spine, appears normal

No evidence of cleft /palate seen

No evidence of significant open neural tube defect seen.

Foetal face seen in coronal and profile views.

Both orbits nose and mouth appeared normal.

Both lungs seen. No evidence of pleuropericardial effusion seen.

No evidence of SOL in thorax .

Normal cardiac situs .Four chambers ,three vessels view normal. .Overall heart appeared normal . Cardiac situs normal.

Abdominal situs appeared normal.

Normal insertion of three vessel cord seen.

Stomach and bowel appeared normal .

All four limbs overall appeared normal.

No obvious congenital anomaly noted as per this scan .

SONOLINE (Ph.2644889)
BHAWATKAR DIAGNOSTIC CENTRE

Dr. Mrs. Manisha Bhawatkar
M.B.B.S., D.M.R.E (FMF203671)
(Mumbai)

Reg.No 1025/03/2003 *Consultant in FETAL MEDICINE*
& *RADIOLOGIST Certified fellow SCHOLAR MD, INDIA.*

101, Karamsheel Heights ,Infront Of Maharashtra Emporium ,Dr Ambedkar Marg, Indora Square , Nagpur

Dr. Ashish Bhawatkar

M.B.B.S. D.M.R.D. (FMF203670)
(Govt. medical college, Nagpur)

Reg. No. 083558 *Consultant in FETAL MEDICINE*
& *RADIOLOGIST Certified fellow SCHOLAR MD, INDIA.*

Risk for preeclampsia

Report date 13-06-2025

Examination date 13-06-2025

Gestational age 12⁺⁵ weeks

EE5499BE269A06

Maternal characteristics

Age in years 32.1

Height in cm 157

Weight in kg 45

Racial origin South Asian

Smoking during pregnancy No

Family history of preeclampsia No

Method of conception Spontaneous

Singleton or twins Singleton

Medical history

Chronic hypertension No

Diabetes type I No

Diabetes type II No

Systemic lupus erytheromatosus No

Anti-phospholipid syndrome No

Obstetric history

Parity Nulliparous

Biophysical measurements

Mean arterial pressure 75 mmHg (0.935 MoM)

Uterine artery PI 1.2 (0.707 MoM)

Measurement date 13-06-2025

Preeclampsia risk from history only

< 37 weeks: 1 in 154

Preeclampsia risk from history plus MAP, UTPI

< 37 weeks: 1 in 1111 (LOW RISK) CUT OFF 1 IN 150



Mrs. NAVNEET KAUR DILLON / 13-06-2025-0019 / 13/06/2025 / Visit No 1

Impression

INTRAUTERINE GESTATION CORRESPONDING TO A GESTATIONAL AGE OF 13 WEEKS 1 DAY

GESTATIONAL AGE ASSIGNED AS PER LMP

EDD 18-12-2025 is assigned as per LMP

Preeclampsia risk from history only

< 37weeks : 1 in 154

Preeclampsia risk from history plus MAP , UTPI

< 37weeks : 1 in 1111 (low risk) Cutoff is 1 in 150

Suggested to incorporate this new PE risk with serum PAPP A to derive the final risk for Preeclampsia/FGR

First trimester screening for Downs

Maternal age risk 1 in 641

Fetus	Risk estimate - NT	Risk estimate - NT + NB	Markers name
A	1 in 3771	1 in 12569	Nasal Bone Present

Disclaimer

I DR. MANISHA BHAWATKAR NEITHER DETECT NOR DISCLOSED THE SEX OF THE FOETUS TO THE PATIENT OR RELATIVE IN ANY MANNER.

Dr. MANISHA BHAWATKAR

DMRE (EMF ID : 203671)

FMF (U.K) CERTIFIED FELLOW SCHOLAR MD

CONSULTANT FETAL MEDICINE EXPERT & RADIOLOGIST..

SONOLINE BHAWATKAR DIAGNOSTIC CENTRE

Patient name Mrs. NAVNEET KAUR DILLON
 Patient ID 13-06-2025-0019
 Referred by Dr. SWATI BHAVE MBBS MD

Age/Sex 32 Years / Female
 Visit no 1
 Visit date 13/06/2025

Visit(s) used : 13/06/2025

