

GURBANI HOSPITAL
(NR. DAYANAND PARK JARIPATKA NAGPUR) (pcpndt-375)

TIFFA SCAN BY ISUOG GUIDELINES

Mid – Trimester fetal Scan Ultrasound Scan Report

PATIENT NAME – MRS GEETANJALI MESHAM AGE – 37 YRS REF : DR. DIVYA GIRBBANI

DATE-12/06/2025

SINGLE INTRA UTERINE LIVE FETUS WITH BREECH PRESENTATION SEEN

LMP : 27/01/2025 LMP EDD: 03/11/2025 G A -19 WKS 3 DAYS

USG-EDD- 09/11/2025

EFW:- 248 GM

PLACENTA – ANTERIOR

FHR ; 145 BEATS / MIN

INTERNAL OS - CLOSED

CERVICAL LENGTH : 3.7 CM

APPEARANCE : NORMAL

AMNIOTIC FLUID : NORMAL

FETAL MOVEMENT NORMAL

MEASUREMENT	MM	WKS
BIPARIETAL DIAMETER	42.64	18 WKS 6 DAYS
ABDOMINAL CIRCUMFERENCE	132.88	18 WKS 5 DAYS
FEMUS DIAPHYSIS LENGTH	24.10	18 WKS 2 DAYS

findings - (please details) NO

Rt. Uterine Artery PI – 0.6 MM (NORMAL)

Lt. Uterine Artery PI = 0.8 MM (NORMAL)

HEAD -intact cranium, shape is normal

Cavum septi Pellucidi -Visualised

Midline falx - Seen

P.T.O.

Sound Image Report

Page 1 of 1

dent

Exam

ID	Name	Birth Date	Gender
1	John	1980-01-01	Male
2	Jane	1985-03-15	Female
3	Mike	1978-07-22	Male
4	Sarah	1990-11-08	Female
5	David	1982-05-30	Male
6	Emily	1988-09-12	Female
7	Chris	1975-02-28	Male
8	Alex	1992-06-05	Male
9	Olivia	1987-10-18	Female
10	Noah	1983-04-03	Male

12-06-2025-0011
GITANJALI

Accession #	Exam Date	Description	Sonographer
-------------	-----------	-------------	-------------

1206202

Other





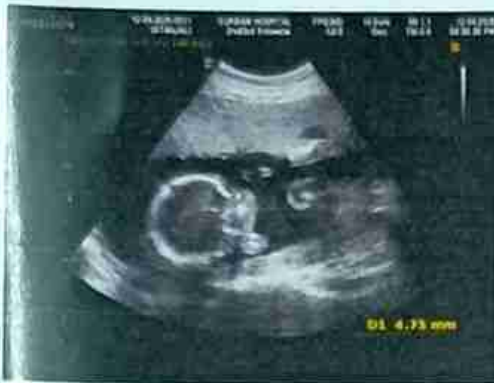

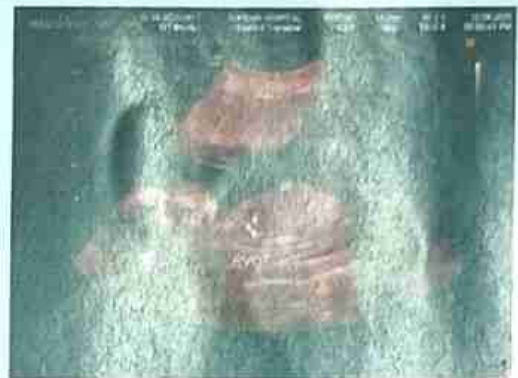

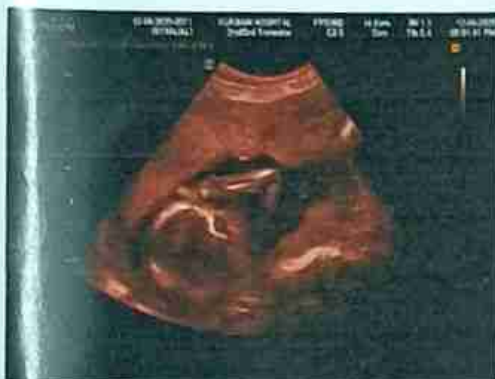

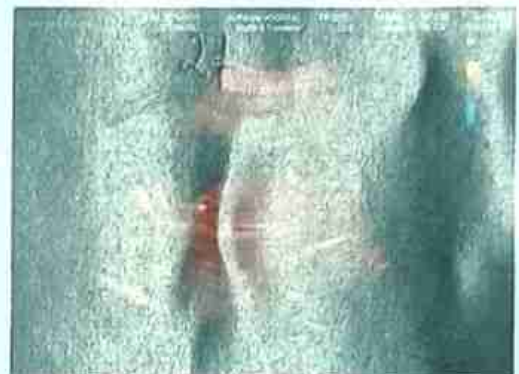

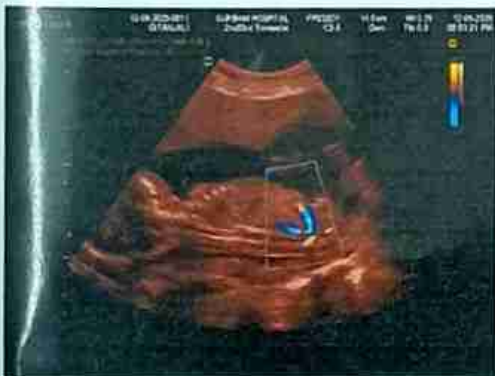

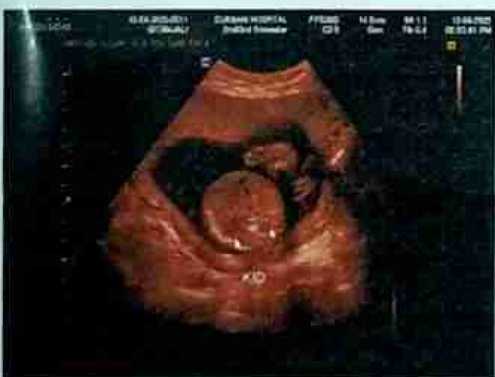

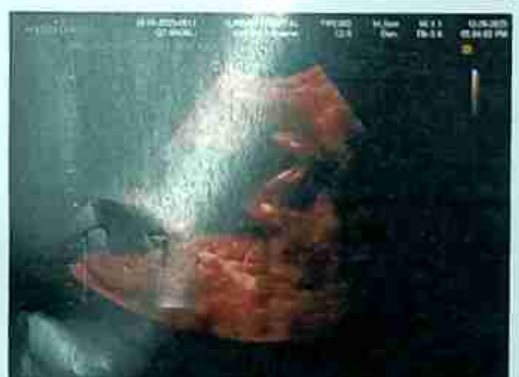

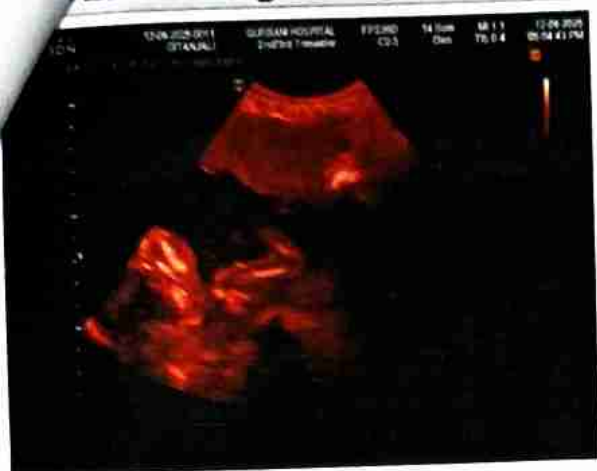

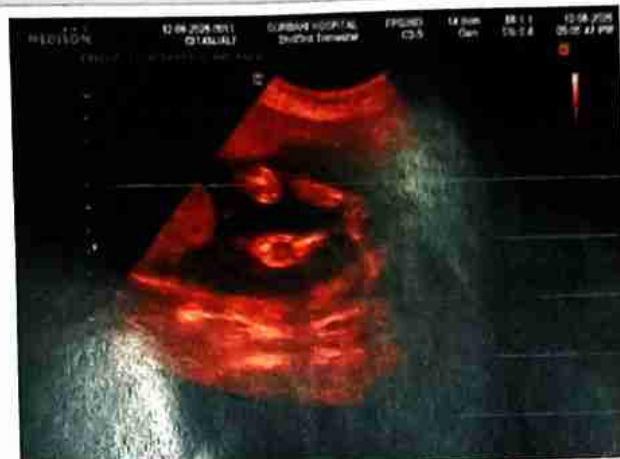

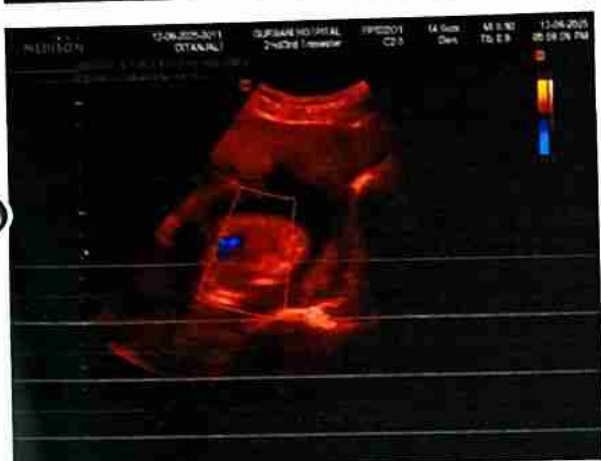

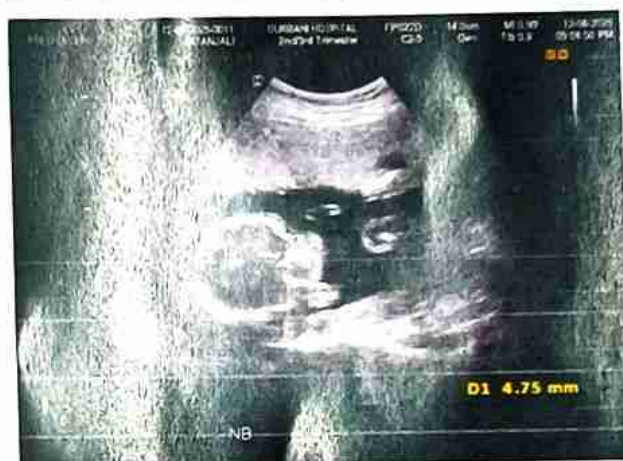

Accession #	Exam Date	Description	Sonographer
-------------	-----------	-------------	-------------

12-06-2025-0007
GITANJALI MESHAM
12061988
Other

1206202



