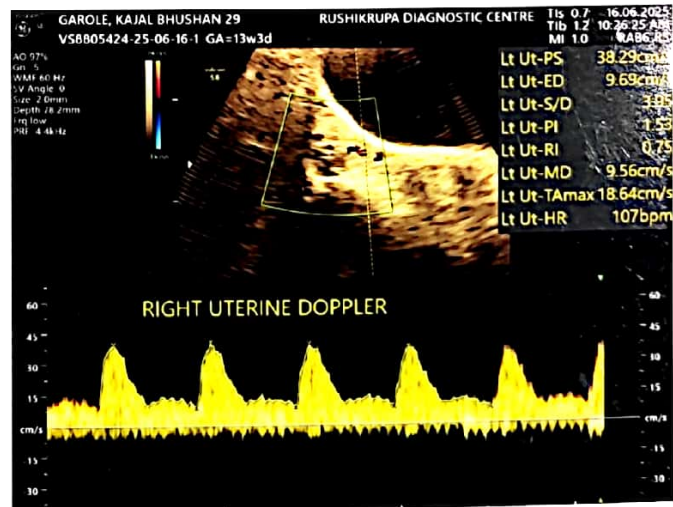
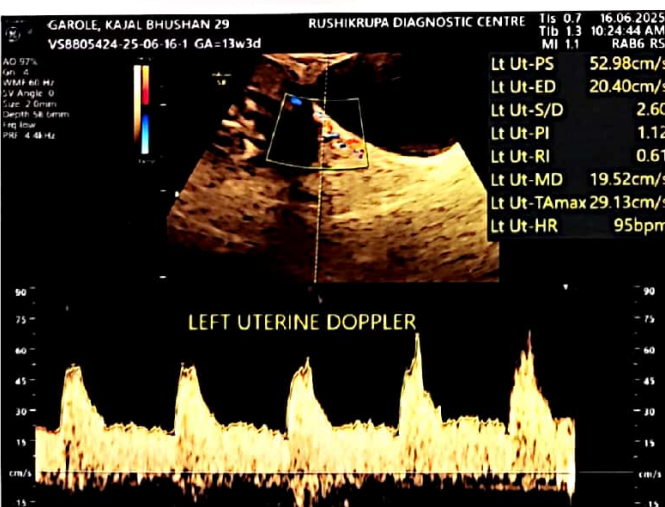
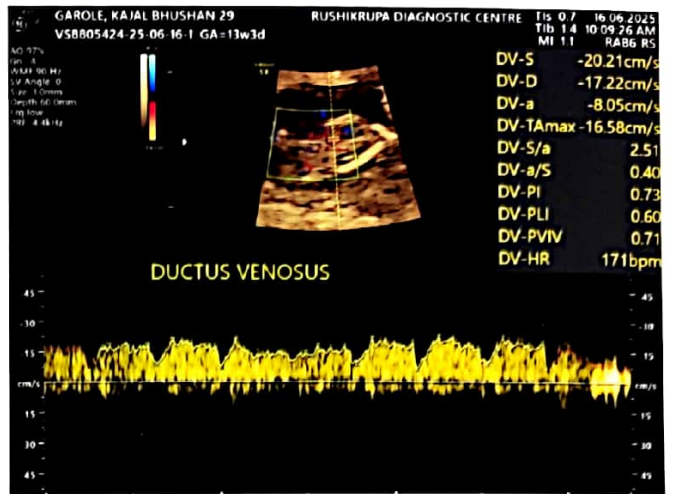
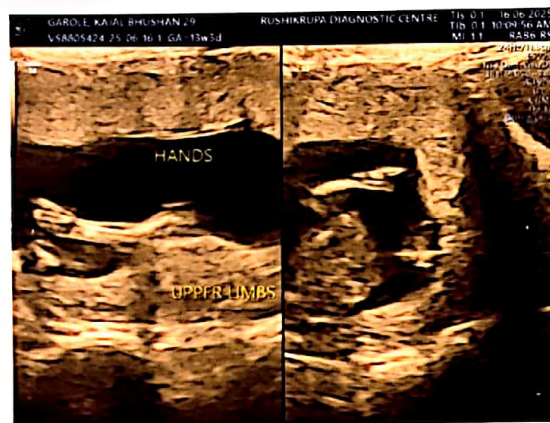
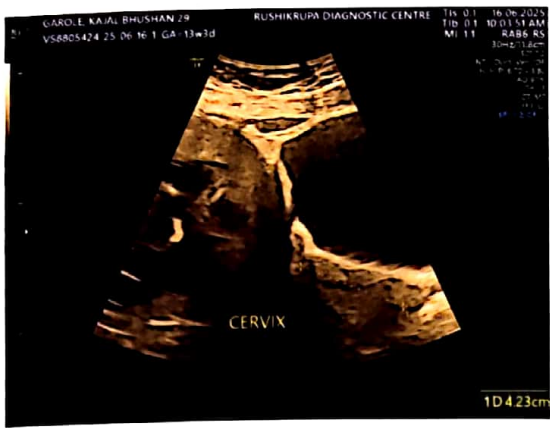
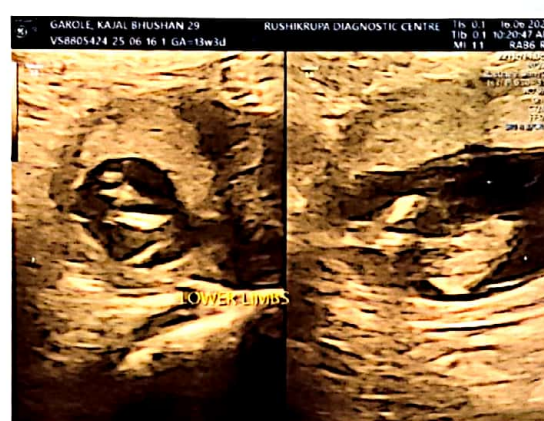
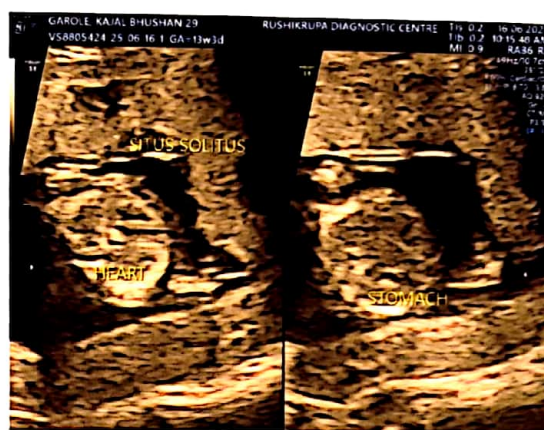
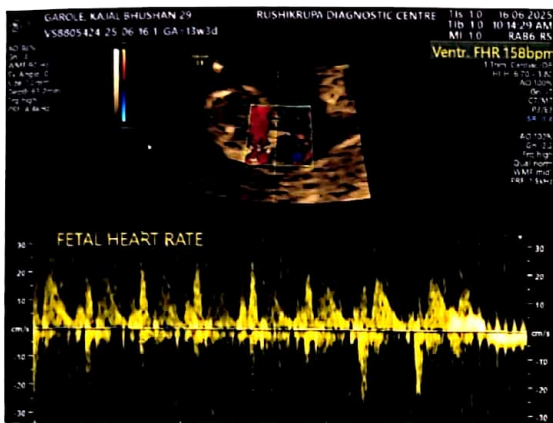
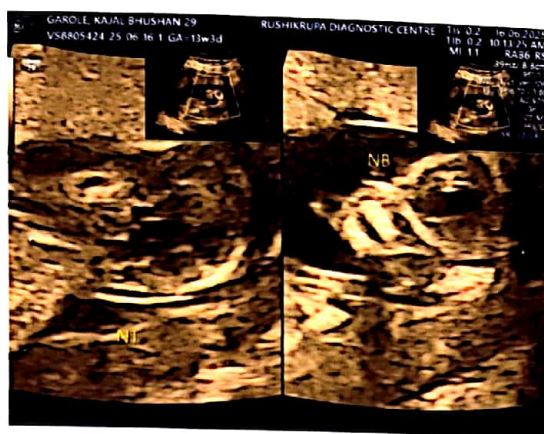
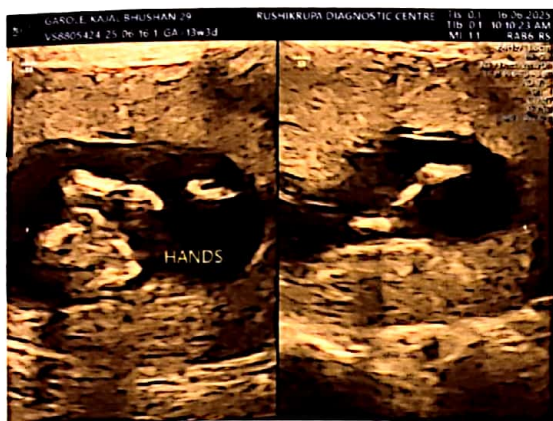








First Trimester Screening Report

**RUSHIKRUPA
SONOGRAPHY
CENTER**

KAJAL BHUSHAN GAROLE

Date of birth : 27 April 1996, Examination date: 16 June 2025

Address: MEHKAR BULDANA
MEHKAR

Mobile phone: 9146757327

Referring doctor: DR PRAMOD JADHAV
Address: MAULI HOSPITAL MEHKAR
MEHKAR

MAULI HOSPITAL

Maternal / Pregnancy Characteristics:

Racial origin: South Asian (Indian, Pakistani, Bangladeshi).

Maternal weight: 52.0 kg; Height: 152.0 cm.

Smoking in this pregnancy: no; Diabetes Mellitus: no; Chronic hypertension: no; Systemic lupus erythematosus: no; Antiphospholipid syndrome: no; Patient's mother had preeclampsia: no.

Method of conception: Spontaneous;

Last period: 14 March 2025

EDD by dates: 19 December 2025

First Trimester Ultrasound:

US machine: GE VOLUSION S8 BT 18. Visualisation: good.

Gestational age: 13 weeks + 2 days from CRL

EDD by scan: 20
December 2025

Findings	Alive fetus	
Fetal heart activity	visualised	
Fetal heart rate	158 bpm	

Crown-rump length (CRL)	72.0 mm	

Nuchal translucency (NT)	1.7 mm	
Ductus Venosus PI	0.700	

Placenta	anterior low	
Amniotic fluid	reduced	
Cord	3 vessels	

Chromosomal markers:

Nasal bone: present; Tricuspid Doppler: normal.

Fetal anatomy:

Skull/brain: appears normal; Spine: appears normal; Abdominal wall: appears normal; Stomach: visible; Bladder / Kidneys: visible; Hands: both visible; Feet: both visible; **PLACENTA ANTERIOR LOW LYING TOUCHING OS, LIQUOR IS DECREASED DEEPEST POCKET 4.1 CM..**

First Trimester Screening Report

**RUSHIKRUPA
SONOGRAPHY
CENTER**

Comments: Risks from history only

Trisomy 21:1 in 667

Trisomy 18:1 in 1667

Trisomy 13:1 in 5000

Risks from history plus NT, FHR

Trisomy 21:1 in 3333

Trisomy 18:1 in 10000

Trisomy 13:1 in 10000

DUCTUS VENOSUS, TRICUSPID, MEAN UTERINE, FHR DOPPLERS NORMAL.

NASAL BONE-1.8 mm normal.

LIQUOR IS DECREASED S/O MILD OLIGOHYDRAMNIOS..

Uterine artery PI: 1.30

Endocervical length: 42.0 mm

Risks / Counselling:

