

**Dr. Sofia Sultana**

MBBS, MS (O&amp;G), MRCOG (UK)

Sr. Consultant Obstetrician &amp; Gynaecologist

Reg. No. CGMC/5635/2014

Mob. : 7773040006

Email : sufiadoc@gmail.com

**Dr. Vijayalakshmi Shanbhag**

MBBS, MS (OBGY), DNB (OBGY), FMAS

Associate Consultant Obstetrician &amp; Gynaecologist

Reg. No. CGMC/10427/2020

Mob. : 9448216856

Email : vijayalakshmi.shanbhag.vs@gmail.com

**Apollo**  
HOSPITALS

Patient Name :

ANJANA KUMARI

Age: \_\_\_\_\_ M/F, Date: \_\_\_\_\_

ANC. / with us finding of pregnancy 11 weeks  
 in gestation her due d 5.4.2025 PI-7.  
 (At on AR for now).  
 Pls. do regular

Wk-28/3/2025

Adm. C Moderate bed  
Resi.

Em 2/1/2025

- 14th PROMPT DEPO  
today in weekly.  
x 6 days.- 1st TRANEXA 500 mg  
x 10 days.- 1st Dydrogesterone 10mg x 3 days.  
followed by 1000 x 30 day.- 14th VIK 10 mg x 3 days in daily  
x 3 days.

- Paracetamol 1000 x 30 days.

- Day DOXAN-AR 1000 x 30 days.  
(contd.)

**Dr. SOFIA SULTANA**  
 Consultant-Obstetrics & Gynaecologist  
 Apollo Hospitals, Bilaspur (C.G.)  
 Reg. No. : CGMC / 5635 / 2014

Please bring this prescription in next visit

**Apollo Hospitals Bilaspur**

Seepat Road Bilaspur - 495006 (Chhattisgarh) : 07752-433433, 433233, 248300-06 97555-93801/50834/56536

For Ambulance Call : 1066 (BSNL &amp; Reliance) For Emergency Call at : 07752-248306 9755198280, Apollo City Center : 07752-416300 9630073300

ceo@apollohospitalsbilaspur.com www.apollohospitals.com/bilaspur

Regd. Off. No. 19 Bishop Gardens, Raja Annamalai Puram, Chennai - 600028 CIN : L85110TN1979PLC008035



Scanned with OKEN Scanner

"*Shri Gopal*"

DR. MAMTA SAHU

MBBS, DMRD

Consulting Radiologist

Reg. No. CGMC379/2005

# SAHU DIAGNOSTIC CENTER

CIMS Chowk, Balaran Agrawal Marg, Juni Line, Santosh Lodge Wali Gali, Bilaspur (C.G.) Mo.: 9755230012 (Clinic)

Pt. Name : Mrs. ANJANA KUMARI

Ref. By : Dr. Mrs. S.R. JOGI (MD, FCGP, FICOG)

Age/Sex : 32 Yrs/F

Date : 16/06/2025

## OBSTETRIC SONOGRAPHY REPORT (N.T. SCAN)

Indication No:- 10

(Detection of chromosomal abnormalities, fetal structural defects and other abnormalities and their follow up).

LMP : 28/03/2025

GA : 11 WKS 3 DAYS

EDD : 02/01/2026

There is a single, live, intrauterine foetus is seen with **variable presentation** at the time of examination.

Cardiac pulsations are visualized normal. **FHR : 153 b/min**

Foetal Movements : (++) Visualized normal.

The **CRL = 45.3 mm = 11 wks 2 days. (21 % ILE)**

The **BPD = 17.7 mm = 12 wks 0 day.**

The usg guided E.D.D. is 29/12/2025 (+/- 1 wks).

Placenta is located anterior in upper uterine segment & shows **grade 1 Maturity**.

E/o moderate subchorionic hematoma seen, measuring approx vol- 5.4 x 3.7 x 1.7 cm, vol- 18 cc.

Amniotic fluid is **adequate** for gestational age.

Cervix appears normal. **Cervical length is 3.8 cm.** Internal os is closed.

## EVALUATION FOR FETAL ANATOMY

Nuchal translucency measures 0.6 mm.

Nasal bone visualized.

Ductus venous show normal flow, no pulsatile flow seen.

Intracranial structures appears normal.

Spine appears normal. No e/o significant open neural tube defect.

Fetal face appears normal.

Abdominal situs appears normal.

Bladder appears normal.

All four limbs are visualized.

P.T.O.

Page 1/2

PRE-NATAL SEX  
DETERMINATION  
IS NOT DONE HERE

ULTRASOUND DIAGNOSIS IS BASED ON APPEARANCE OF GRAY SCALE SHADES, AND IT IS ALSO AFFECTED BY TECHNICAL PITFALLS. HENCE IT SUGGESTED TO CO-RELATE ULTRASOUND OBSERVATION WITH CLINICAL AND OTHER INVESTIGATIVE FINDING TO REACH THE FINAL DIAGNOSIS. NO LEGAL LIABILITY IS ACCEPTED. NOT FOR MEDICO-LEGAL PURPOSE

- Sinogram
- Fistulogram

E-mail : sahudiagnosticcenter@gmail.com



Scanned with OKEN Scanner

## UTERINE ARTERY

- Rt Uterine artery- S/D ratio is 1.8 & PI is 0.6 (normal)
- Lt Uterine artery- S/D ratio is 5.2 & PI is 1.9 (increased)  
(Mean PI is 1.2 (normal))
- No dichotic notch seen in each uterine artery

**IMPRESSION:- SINGLE, LIVE, INTRAUTERINE FETUS SEEN WITH VARIABLE PRESENTATION  
AT THE TIME OF EXAMINATION WITH SONIC MATURITY OF 11-12 WKS.**

- MODERATE SUBCHORIONIC HEMATOMA SEEN.

**Suggested follow up at 18-20 wks for detailed evaluation of fetus.**

Thanks for reference.

All measurements including estimated fetal weight are subjected to statical variation.

Not all anomalies can be detected on sonography.

Declaration :- I Dr. Mamta Sahu declare that while conducting usg of Mrs. Anjana Kumari, W/o Mr. Arvind Kumar, I have neither detected nor disclosed the sex of her foetus to anybody in any manner.

Please intimate us if any typing mistakes and send the report for correction within 5 days.



Dr. Mrs. Mamta Sahu  
DMRD

Page 2/2

**PRE-NATAL SEX  
DETERMINATION  
IS NOT DONE HERE**

ULTRASOUND DIAGNOSIS IS BASED ON APPEARANCE OF GRAY SCALE SHADES, AND IT IS ALSO AFFECTED BY TECHNICAL PITFALLS. HENCE IT SUGGESTED TO CORRELATE ULTRASOUND OBSERVATION WITH CLINICAL AND OTHER INVESTIGATIVE FINDING TO REACH THE FINAL DIAGNOSIS. NO LEGAL LIABILITY IS ACCEPTED. NOT FOR MEDICO-LEGAL PURPOSE

ID: E19686-25-06-16-2

ANJANA KUMARI 32Y

Exam Date: 16.06.2025 11:33:44 AM



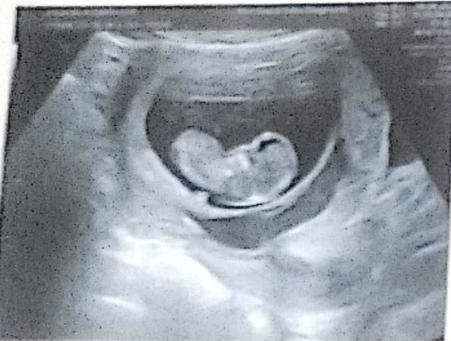

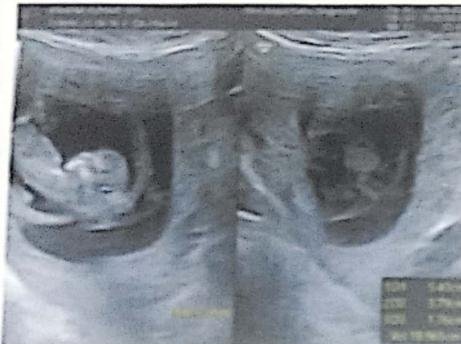

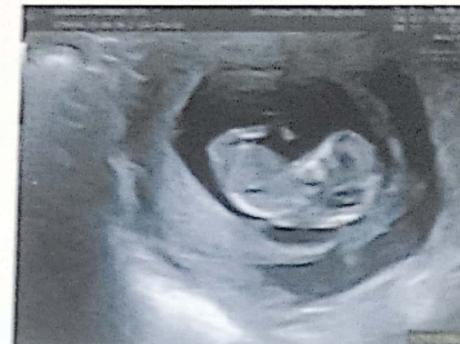

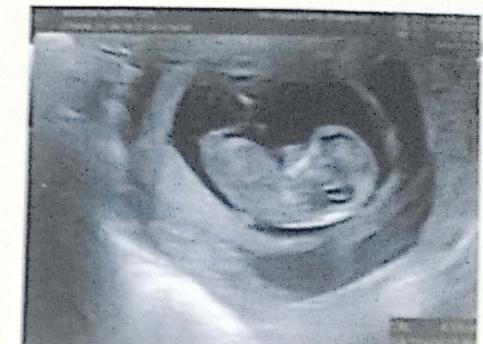

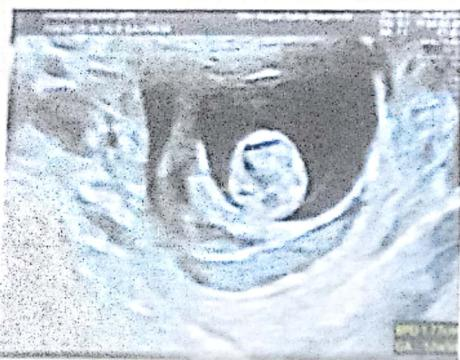

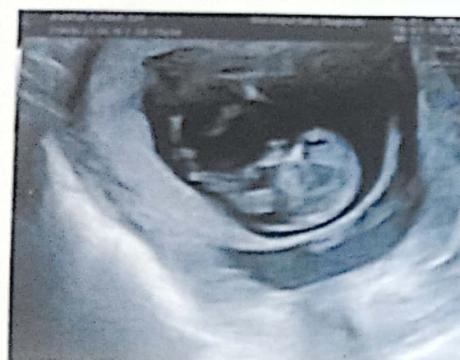

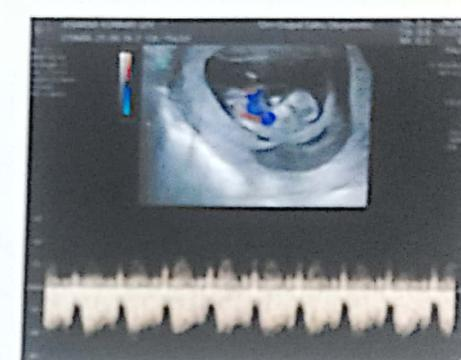

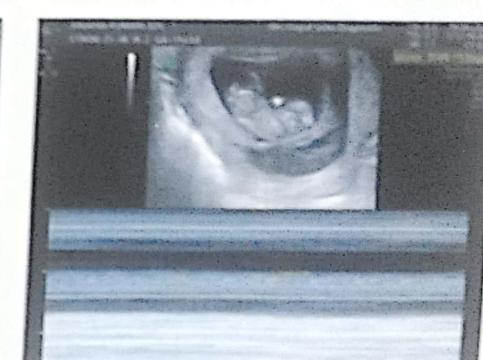

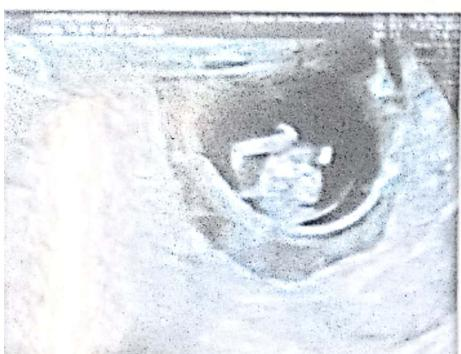

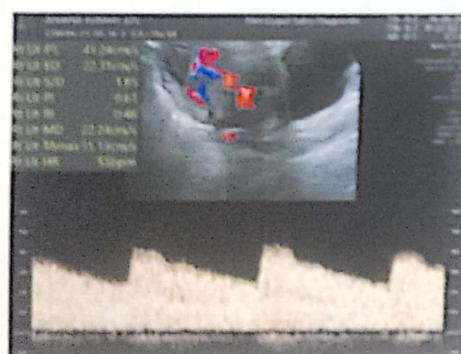

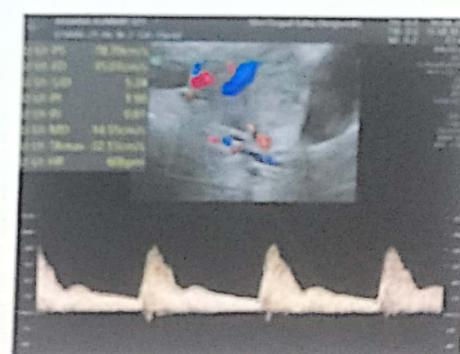

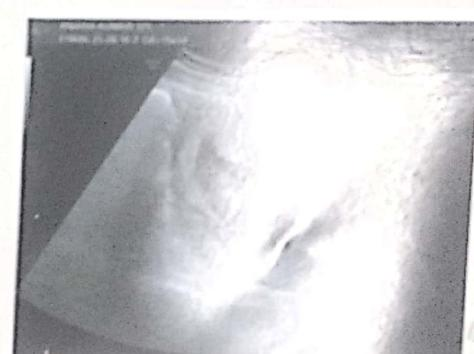

38 weeks



Scanned with OKEN Scanner