

Name: Mrs. Nutan Bhojane
Referred by: Dr. Sandip Deshmukh

Date: 24/05/2025

OBSTETRIC USG

LMP: 07/02/2025

GA(LMP) : 15 wk 1 d
EDD(LMP) : 14/11/2025

Single live intrauterine gestation in changing lie.
Fetal movements/cardiac activity present. FHR- 154 bpm.
Placenta is seen anterior, Grade I maturity. Not low lying.
No e/o placental separation or retroplacental haematoma .
Amniotic fluid is adequate for gestational age.
The internal os is closed. The cervix measures approximately 4.0 cm.

BPD - 3.0 cm - 15 weeks 5 days
HC - 10.5 cm - 15 weeks 0 days
AC - 8.3 cm - 14 weeks 5 days
FL - 1.5 cm - 14 weeks 4 days

Average Ultrasound Age - 15 weeks 0 days .
EDD (USG) - 15/11/2025.
Estimated Fetal Weight - 103 gms.

Nuchal thickness measures approximately 2.0 mm (normal) .
The nasal bone is visualized. The ventricles appear normal. The posterior fossa appears normal.
Heart is 4 chambered and is undilated. The spine, stomach bubble, extremities are visualized.

Right uterine PI - 1.54
Left uterine PI - 1.13

Mean uterine artery PI is 1.33(normal) .

Both uterine arteries show normal flow. No e/o diastolic notching.
The ductus venosus shows normal flow.

IMPRESSION: Single live intrauterine gestation of average ultrasound age 15 weeks .

Thanking you . With regards ,



Dr. Vikram Tambe
Consultant Radiologist



ADITYA DIAGNOSTIC WAI
24/05/25 07:27:44PM ADM

NUTAN, BHOJANE
240525-072601PM

MI 1.1 TIs 0.9
15w1d:LMP

Origin LMP

LMP 07/02/2025

BBT

GA 15w1d

EDD(LMP) 14/11/2025

EDD(AUA) 15/11/2025

Fetus A/I

AUA 15w0d+/- 1w0d

Ref.Physician

Page 1/1

FetusPos

PLAC

B Mode

BPD(Hadlock)	■	3.06 cm	3.06
HC(Hadlock)	■	10.53 cm	10.53
OFD(HC)		3.73 cm	3.73
AC(Hadlock)	■	8.36 cm	8.36
FL(Hadlock)	■	1.53 cm	1.53

Avg.	15w5d	14w3d-16w6d
Avg.	15w0d	13w6d-16w1d
Avg.		
Avg.	14w5d	13w0d-16w2d
Avg.	14w4d	13w1d-15w6d

2D Calculations

EFW(AC,BPD,FL,HC) -Hadlock 103.15g+/-15.47g

(4oz+/-1oz)

EFW(Hadlock)-GP 12.6%

CI(Hadlock) 82.06 (70.00-86.00)

FL/AC(Hadlock) 18.28 (-)

FL/BPD(Mohler) 49.89 (-)

FL/HC(Hadlock) -> 14.51 (15.30-17.10)

HC/AC(Campbell) 1.26 (1.05-1.39)



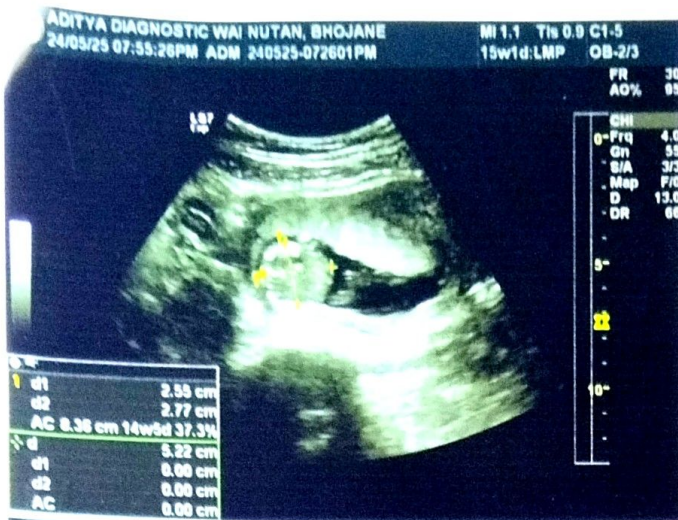

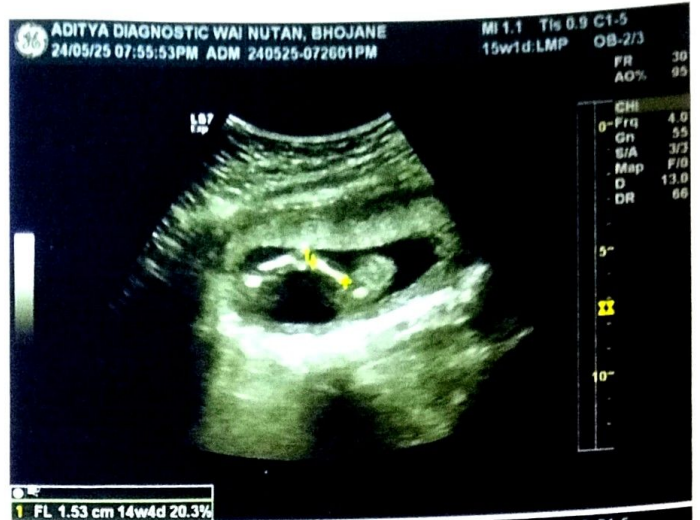

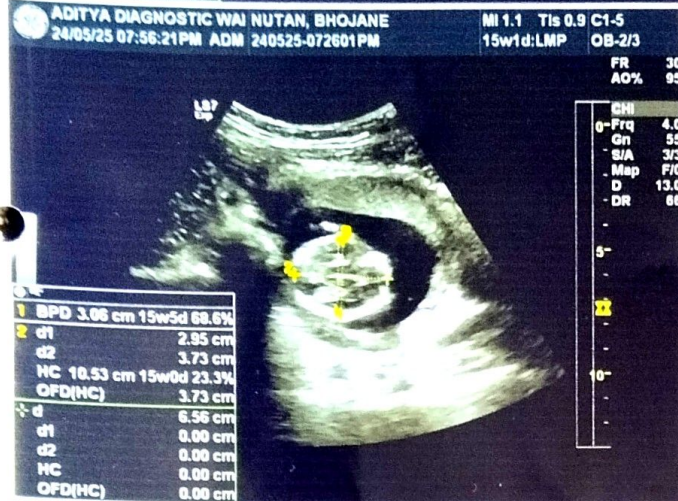

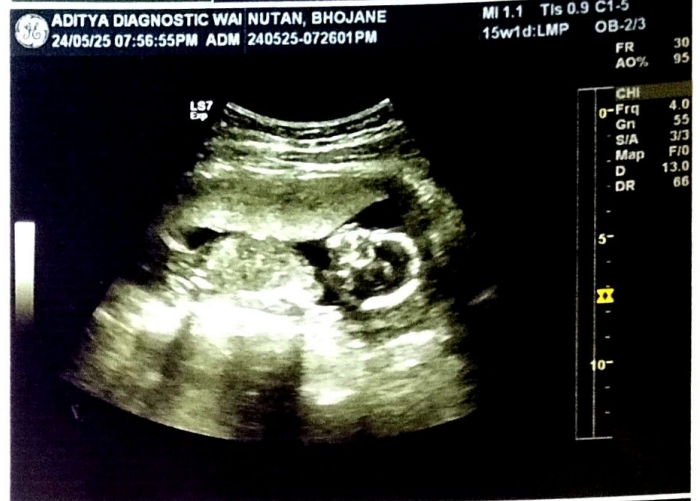

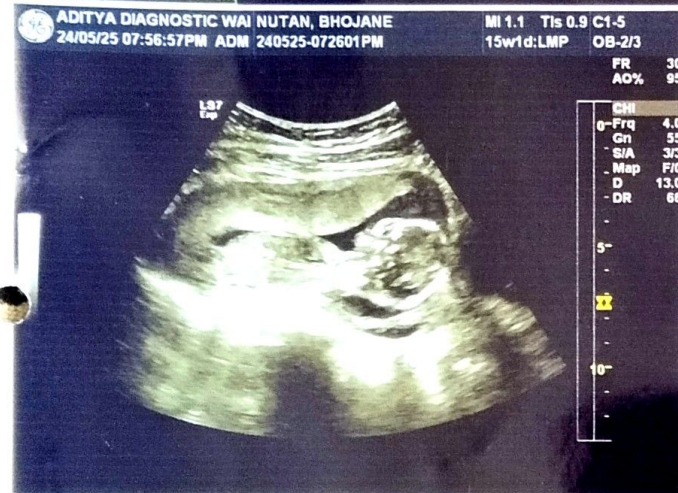

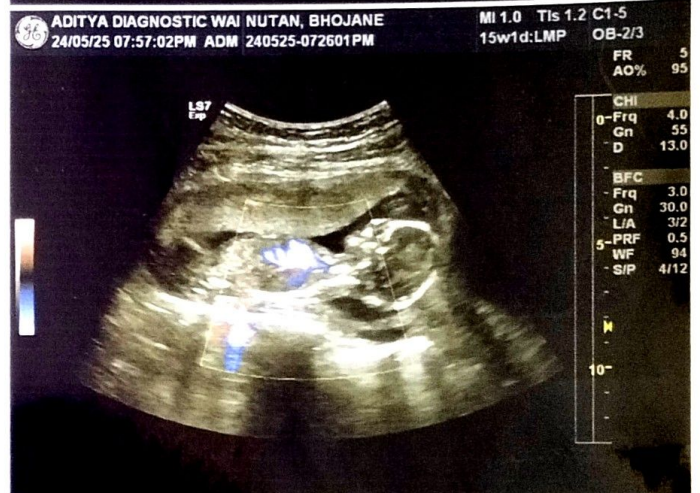

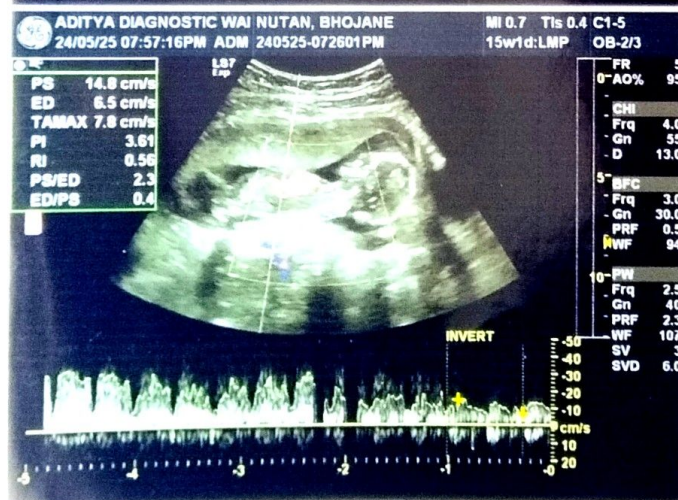

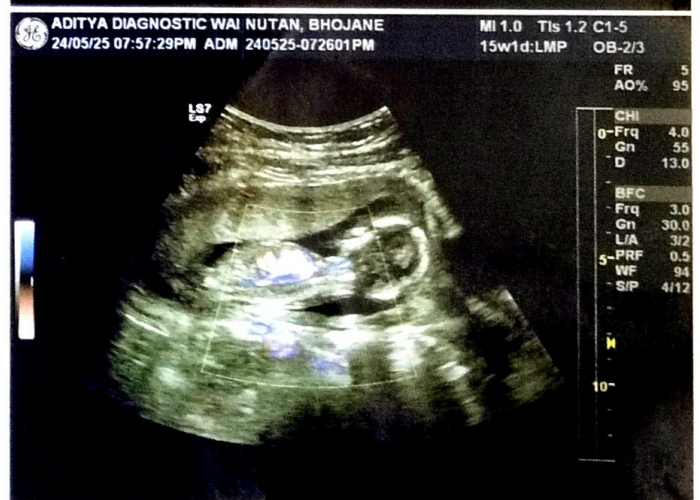

DECLARATION OF THE PERSON UNDERGOING PRENATAL
DIAGNOSTIC TEST/ PROCEDURE

I जुतन प्रफुल्ल करपटे असे
घोषित करते की अल्ट्रा-सोनोग्राफी / प्रतिमा स्कॅनिंग करून मी माझ्या गर्भाचे
लिंग जाणून घेऊ इच्छित नाही. / declare that by undergoing Prenatal
Diagnostic Test / Procedure. I do not want to know the sex of my
foetus,

Date : 24/05/2025

गरोदर स्त्रीची सही / अंगठ्याचा ठसा / NP. Kas pate Signature/Thumb
impression of the person undergoing the
Prenatal Diagnostic Test/Procedure.

In Case of Thumb Impression

Identified by (Name) : _____

Age : _____ Sex : _____

Relation(if any) : _____

Address & Contact No. : _____

Signature of a person
attesting thumb impression :
Date: _____

DECLARATION OF DOCTOR

I, Vikram R. Tambe declare that while conducting ultrasonography /
image scanning on जुतन प्रफुल्ल करपटे

I have neither detected nor disclosed the sex of her foetus to
anybody in any manner.

Date : 24/05/2025 Signature : _____

DR. VIKRAM TAMBE
Radiologist
Reg. No. 2002/02/880