

PAGE NO. :

DATE : . / /

102. Mrs. Ambika Sagaraj 32/F Triple
marker

DOB - 15/06/1993

wt - 72 kg

HT - 5'3 inch



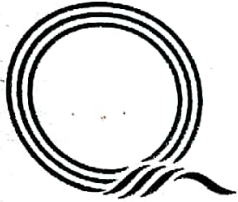

QURA DIAGNOSTICS
AND RESEARCH CENTRE

✉ info@quradiagnostics.com
🌐 quradiagnostics.com
☎ 0755-4927222, +91 7477228888

📍 Plot No-4,
Chuna Bhatti Kolar Road,
Bhopal - 462016

Patient name	Mrs. AMBIKA SWARAJ	Age/Sex	32 Years / Female
Patient ID	25003647	Visit no	1
Referred by	Dr. PUJA SINGH	Visit date	19/06/2025
LMP date	25/01/2025	LMP EDD	01/11/2025

OB - 2/3 Trimester Scan Report

Indication(s)

FOR TARGET SCAN

Real time B-mode ultrasonography of gravid uterus done.

Route: Transabdominal

Single intrauterine gestation

Maternal

Cervix measured 3.90 cm in length.

Right Uterine 0.58 ●—| (2%)

Left Uterine 0.53 ●—| (<1%)

Mean PI 0.555 ●—| (1%)

Fetus

Survey

Presentation - Breech at current scan

Placenta - Posterior

Liquor - Normal

Single deepest pocket = 5.4

Umbilical cord - Single umbilical artery

Fetal activity present

Cardiac activity present

Fetal heart rate - 145 bpm ✓

Biometry (Hadlock, Mediscan)

BPD 45 mm 19W 5D (15%ile)	HC 171 mm 19W 4D (10%ile)	AC 148 mm 19W 6D (30%ile)	FL 33 mm 20W (31%ile)	EFW 333 grams (27%ile)
5% 50% 95%	5% 50% 95%	5% 50% 95%	5% 50% 95%	5% 50% 95%

Long bones	Right (mm)	
Tibia	28, 19W 4D	●—| (18%)
Fibula	28, 19W 2D	●—| (10%)
Humerus	32, 20W 1D	●—| (38%)
Radius	28, 20W 4D	●—| (50%)

SAVE GIRL CHILD

EMERGING DIAGNOSTIC CENTRE OF MADHYA PRADESH
AT FMPCCI - 5th OUTSTANDING ACHIEVEMENT AWARD 2017-18

BEST DIAGNOSTIC & IMAGING CENTRE IN MADHYA PRADESH
by WORLDWIDE ACHIEVERS INTERNATIONAL HEALTHCARE SUMMIT & AWARDS, 2017

Page #1 - 19/06/25 07:39 PM



Scanned with OKEN Scanner



QURA DIAGNOSTICS
AND RESEARCH CENTRE

✉ info@quradiagnostics.com
🌐 quradiagnostics.com
☎ 0755-4927222, +91 7477228888

📍 Plot No-4,
Chuna Bhatti Kolar Road,
Bhopal - 462016

Patient name	Mrs. AMBIKA SWARAJ	Age/Sex	32 Years / Female
Patient ID	25003647	Visit no	1
Referred by	Dr. PUJA SINGH	Visit date	19/06/2025
LMP date	25/01/2025	LMP EDD	01/11/2025

Ulna 30, 20W ± 1 (25%)
Cephalic index - 70 Dolicocephaly
Foot Length : 34 mm
TCD : 20 mm
Aneuploidy Markers
Nasal Bone : 6.6 mm - Ossified ✓
Nuchal Fold : 2.9 mm - Normal
Fetal Anatomy
Head
Right lateral ventricle measured 6.8 mm
Cisterna magna measured 4.7 mm
Midline falx seen. ✓
Both lateral ventricles appeared normal.
Posterior fossa appeared normal.
No identifiable intracranial lesion seen.
Neck
Fetal neck appeared normal.
Spine
Entire spine visualised in longitudinal and transverse axis.
Vertebrae and spinal canal appeared normal
Face
Fetal face seen in the coronal and profile views.
Both orbits, nose and mouth appeared normal
Prefrontal space ratio is more than 1 and is within normal limits.(VALUE=2.1)
Thorax
Both lungs seen. ✓
No evidence of pleural or pericardial effusion.
No evidence of SOL in the thorax.
Heart ✓
Heart appears in the mid position.
Normal cardiac situs. Four chamber view normal.
Outflow tracts appeared normal. ✓
Abdomen ✓
Abdominal situs appeared normal.
Stomach and bowel appeared normal.
Normal bowel pattern appropriate for the gestation seen.
No evidence of ascites.
Abdominal wall intact. ✓

SAVE GIRL CHILD

Page #2 - 19/06/25 07:39

EMERGING DIAGNOSTIC CENTRE OF MADHYA PRADESH
AT FMPCCI - 5th OUTSTANDING ACHIEVEMENT AWARD 2017-18

BEST DIAGNOSTIC & IMAGING CENTRE IN MADHYA PRADESH
BY WORLDWIDE ACHIEVERS INTERNATIONAL HEALTHCARE SUMMIT & AWARDS, 2017





QURA DIAGNOSTICS
AND RESEARCH CENTRE

✉ info@quradiagnostics.com
🌐 quradiagnostics.com
☎ 0755-4927222, +91 7477228888

📍 Plot No-4,
Chuna Bhatti Kolar Road,
Bhopal - 462016

Patient name	Mrs. AMBIKA SWARAJ	Age/Sex	32 Years / Female
Patient ID	25003647	Visit no	1
Referred by	Dr. PUJA SINGH	Visit date	19/06/2025
LMP date	25/01/2025	LMP EDD	01/11/2025

KUB

Right and Left kidneys appeared normal.

Bladder appeared normal

Extremities

All fetal long bones visualized and appear normal for the period of gestation.

Both feet appeared normal

Fetal doppler

Umbilical Artery PI 1   (18%)

Impression

Single viable intrauterine gestation corresponding to a gestational age of 20 Weeks 5 Days

Gestational age assigned as per LMP

Placenta - Posterior

Presentation - Breech at current scan

Liquor - Normal

F/S/O SINGLE UMBILICAL ARTERY(SUA).

Fetal echo is recommended for Fetus as there is 80% association of cardiac anomalies with SUA


DR. MONIKA SHUKLA
MBBS, M.D. RADIOLOGIST
Fellow in Fetal Imaging
Reg. No.: MP-18856

2nd trimester screening for Downs.

Maternal age risk 1 in 659

Fetus 2nd Trimester Downs
Risk Estimate

A 1 in 2197

Disclaimer

I DR MONIKA SHUKLA, DECLARE THAT WHILE CONDUCTING USG ON MRS. AMBIKA SWARAJ, I HAVE NEITHER DETECTED NOR DISCLOSED THE SEX OF HER FETUS TO ANYONE IN ANY MANNER. This is not anomaly / Fetal Echo and is only a professional opinion and not final diagnosis. It should be clinically interpreted by clinician. The report is not valid for medicolegal purposes. In case of typing error Inform signing authority.

SAVE GIRL CHILD.

SAVE GIRL CHILD

MERGING DIAGNOSTIC CENTRE OF MADHYA PRADESH
FMPCCI - 5th OUTSTANDING ACHIEVEMENT AWARD 2017-18

BEST DIAGNOSTIC & IMAGING CENTRE IN MADHYA PRADESH
WORLDWIDE ACHIEVERS INTERNATIONAL HEALTHCARE SUMMIT & AWARDS, 2017

Page #3 - 19/06/25 07:39 PM