

NEO CREST HOSPITAL

Dr Swetalina Jena
MS (Obs & Gynae)
Apollo Hospital
Reg No- 19985

Date 21/6/25

Name Mitali Suman

Age 23 YRS. Wt

WEIGHT:- 53.9 KG

HEIGHT:- 5'2"

DOB - 01/01/2003

G2P1 F. A12

P- conscious, oriented
vital signs stable.

PAS soft.

abdomen 20-24mm
decreased

Adv

7 CBC
7 urea & Cr
7 Quadruple ABK kit

③ T. Doxycycline
- - - - -

①

① T. Paracetamol (500)

QID

② T. Montec LC - 1 tab QD
5 days

empty
stomach

②

③ Tab Nitrofurantoin (100)
- - - - - 7 days

③

④ Tab Augmentin Duo 1gm
- - - - - 5 days

④

⑤ UTI Flush 7 days

⑤

⑤ Avoid candida
high sugar diet
push vaginally
3 months
200 ml water
4 times

For Appointment, Contact: 9040251159, 7735589237

Address- Gudianokhari in front of Ardhya Hospital Near KEC

OBSTETRIC DIVISION



ULTRASOUND SCAN REPORT (OBSTETRIC & GYNAEC) ANOMALY SCAN-LEVEL-II

GLOBAL HEALTH CARE

Regd. No. - 1223/09

(ISO - 9001:2008 Certified Multispecialty Hospital)

Plot No. - A-1/2/3 C, Ashok Nagar (Rajmahal Square)

Bhubaneswar - 09. Ph. : 0674-2391016 / 6370186495 / 7205900243

E-mail : ghcbbs@gmail.com

Name : Mitali Swain

Age : 23 years

Sex : Female

Advised by : Dr. A.N. Das MD (O&G)

Date : 07-06-2025

L.M.P : 21-01-2025

CLINICAL HISTORY: G1

Intra uterine single live active foetus in **Breech presentation** at present.

PLACENTA: Posterior, over body, Gr 0, lower margin of placenta is 3 cms away from internal Os.

LIQUOR: Adequate at present.

HEAD: Normal intra-cranial structures. Normal lateral ventricles and posterior fossa. Lateral ventricles measures 5.08 mm in thickness at the level of atria. (Normal is <10 mm). TCD is within normal limit (Normal is <10 mm).

FACE & NECK: Normal facial contour. Orbit appears normal. Two eye balls and lips are seen. Nasal bone is seen and measures 4.8 mm. Nuchal fold thickness is 2.20 mm (Normal is <6 mm) Neck is well visualized

CHEST & THORAX: Normal heart. Normal situs and axis. Normal 4-chamber and outflow tract.

FHR is **160 bpm** and it is regular. Normal lungs. Diaphragm appears normal.

ABDOMEN: Normal abdominal wall. No ascitis. Normal stomach echo. Umbilical cord shows three vessels and is traced from the sides of the U.B. Normal cord insertion is appreciated.

KUB: Kidneys and U.B. appear to be normal.

SPINE: Normal spine with rail-road appearance.

LIMBS: 2 upper and 2 lower limbs with 3 long bones each and digits are seen.

No detectable gross morphological anomaly could be seen.

IC DIVISION

ULTRASOUND SCAN REPORT (OBSTETRIC & GYNAEC)
ANOMALY SCAN-LEVEL-II



GLOBAL HEALTH CARE

Regd. No. - 1223/09
(ISO - 9001:2008 Certified Multispeciality Hospital)
Plot No. - A-1/2/3 C, Ashok Nagar (Rajmahal Square)
Bhubaneswar - 09, Ph. : 0674-2394016 / 6370186935 / 7205900243
E-mail : ghcbbsr@gmail.com

FOETAL BIOMETRY

BPD : 44.17 MM corresponds to 19 weeks 2 day (s) +/- 7 day (s)

HC : 164.21 MM corresponds to 19 weeks 1 day (s) +/- 7 day (s)

AC : 135.03 MM corresponds to 19 weeks 0 day (s) +/- 7 day (s)

FL : 30.17 MM corresponds to 19 weeks 2 day (s) +/- 7 day (s)

On an average the parameters correspond to **19 weeks 4 day (s) +/- 7 day (s)** of FA.

Foetal Limbs, Heart, Cardiac Pulsation and Body movements are well seen.

Foetal heart rate: **160 bpm.**

Expected foetal weight: **275 Gms.**

Length of cervix – **4.6 cms.** Internal Os is closed.

Expected date of delivery: **28-10-2025 +/- 7 day (s)** as per ultra sound estimation.

EDD as per LMP is: **28-10-2025**

IMPRESSION

- Intra uterine single live active foetus in Breech presentation at present.
- Placenta: Posterior, over body, Gr 0, lower margin of placenta is 3 cms away from internal Os.
- Liquor: Adequate at present.

Declaration of the pregnant mother:

I do here by declare that by undergoing ultrasonography scanning, I do not want to know the sex of my feotus


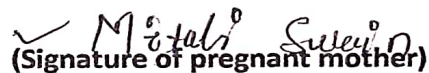

(Signature of pregnant mother)

Declaration of specialist conducting ultrasound scanning:

I, Dr. Amarendranath Das, M.D., do here by declare that while conducting ultrasonography scanning, I have neither detected nor disclosed the sex of foetus to anybody in any manner


(Signature of sonologist)