

Santosh 30/11

AME Left side Ailer

AM



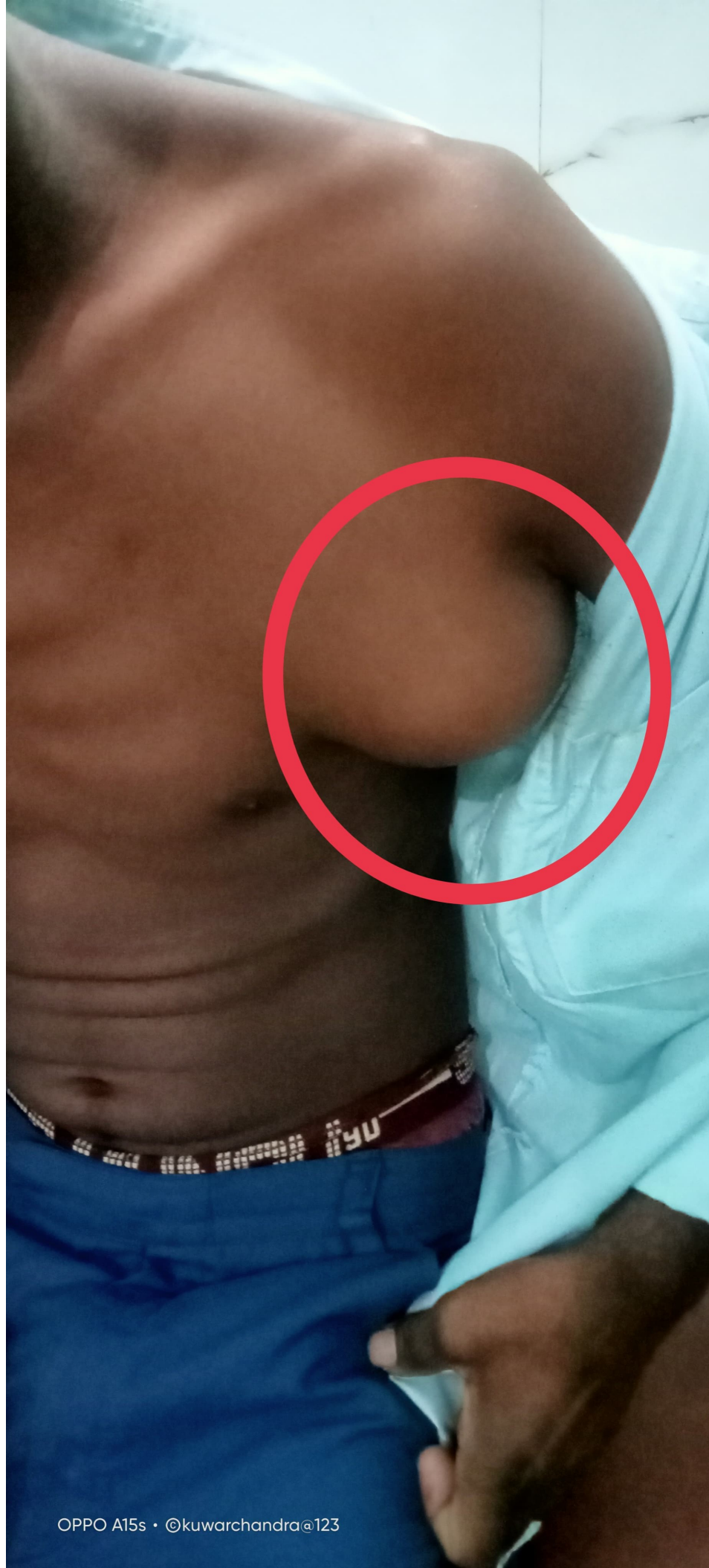

OPPO A15s • ©kuwarchandra@123

ANURAG

Diagnostic Center

Add.- G.T. Road (Dr. A.N. Singh Ke Bagal)
Gopiganj, Bhadohi (UP)



C.M.O.U. - 46/2020
Mob.-9935798007
9935880033

NAME	SANTOSH	AGE	30Yrs / M
REFD BY	DR. PANKAJ GAUTAM	DATE	18/06/2025

HIGH-RESOLUTION SONOGRAPHY (HRSG) – BOTH AXILLA

Technique:

(High resolution of axilla was performed using 10 MHz (Multifrequency) transducer scanning was performed in both radial and orthogonal antiradial directions. Patient was examined in supine position).

REPORT

❖ Skin and dermis - Skin complex show normal in echogenicity and echotexture.

❖ RIGHT AXILLA - Normal in size and echotexture. Axillary vessels show normal blood flow velocity. No axillary lymphadenopathy noted.

❖ LEFT AXILLA - Multiple hypoechoic lesion seen in below the left mid clavicle extending up to axilla each communicate largest one size (26.1X30.7mm) . S/O ?? lymph node. Multiple isoechoic lesion seen in left axilla each communicate largest one app-size (62.9X82.0mm)S/O??Mass lesion

IMPRESSION:

1. ??MULTIPLE LYMPH NODE BELOW THE LEFT CLAVICLE BONE
2. ??MASS LESION(LEFT AXILLA)

ADV: FNAC

DR.R.V.SINGH
M.B.B.S. M.D. RADIOLOGIST

Noted: This Report to the terms and conditions mentioned overleaf
PARTIAL REPRODUCTION OF THE REPORT NOT PERMITTED



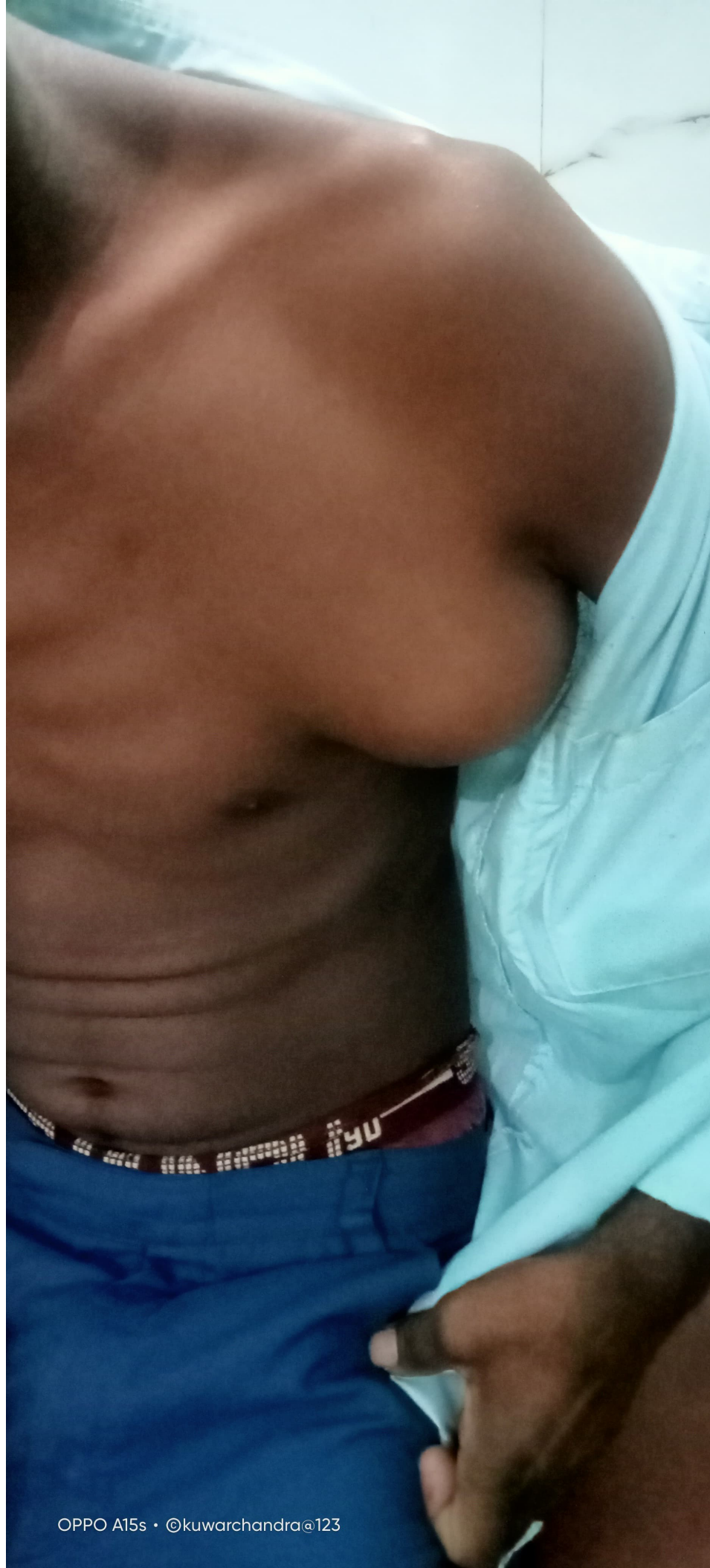

OPPO A15s • ©kuwarchandra@123