



PHULPUR ULTRASOUND CENTER

CMO Regd. No.: RMEE2107963
PN.D.T. Regd. No.: UCMO/2022/536



NAME : SAVITA LALMANI
REF BY DR.NARAYAN CLINIC

AGE YRS SEX F
DT 07/05/2025

ABDOMINAL ULTRASOUND.

LIVER : Normal in size & shape Echo pattern.
Intra hepatic biliary radicles not dilated.
Portal and hepatic veins show normal appearance.

GALL BLADDER : Normal in shape and echo pattern.
No calculus or mass lesions are seen.
Wall thickness normal.

CBD : Normal in calibre.

PANCREAS : Normal in size & echopattern.

SPLEEN : Normal in size & echopattern

RT KIDNEY : Normal in size shape & echopattern.
No significant dilatation of pelvicalyceal system seen.
No stone or mass lesion is seen.

LT KIDNEY : Normal in size shape & echopattern.
No significant dilatation of pelvicalyceal system seen.
No stone or mass lesion is seen.

URINARY BLADDER : Normal in shape & distension.
No stone or mass lesion seen.
Wall thickness normal.

UTERUS : **Bulky in appearance 90x42 mm.**
Normal in shape & echo pattern.
Cavity central and clear.
Endometrium is thickened (11 mm).
Cervix is bulky in apperance.
No obvious focal myomatrial mass lesion seen.

RT ADNEXAE : Normal in size meas 15x26x20 04.22 cc and echo pattern.
No obvious adnexal mass lesion is seen.

LT ADNEXAE : Normal in size meas 15x19x23 03.62 cc and echo pattern.
No obvious adnexal mass lesion is seen.

IMPRESSION

**BULKY UTERUS WITH
THICKENED ENDOMETRIUM &
MILD CERVICITIS.**

DR.M.C.PANT
MBBS MD (RADIO)

  DR NITIN MADNANI
MBBS MD (RADIO)

DR. AMIT MISHRA
MBBS MD

CONSULTANT RADIOLOGIST & ULTRASONOLOGIST
NOT FOR MEDICO LEGAL PURPOSES.

• Not for Medico Legal Purpose

Discrepancies due to technical or typing errors should be reported for correction within seven days • No Compensation liability stands
Add.: Kotwali Road, Sheikhpur (Near SBI) Phulpur, Prayagraj-212402 • Ph.: 05332-251674 • Mob.: 9335873168, 9696460471



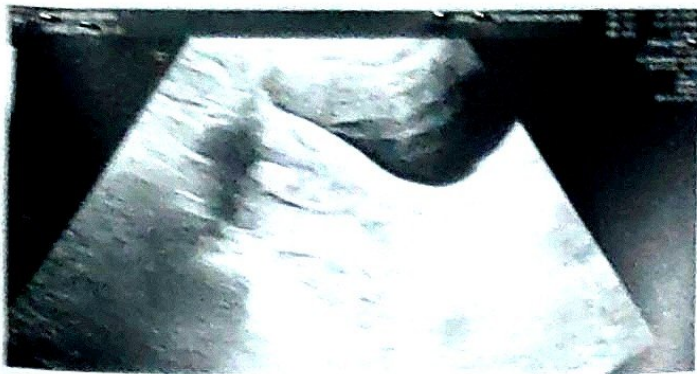

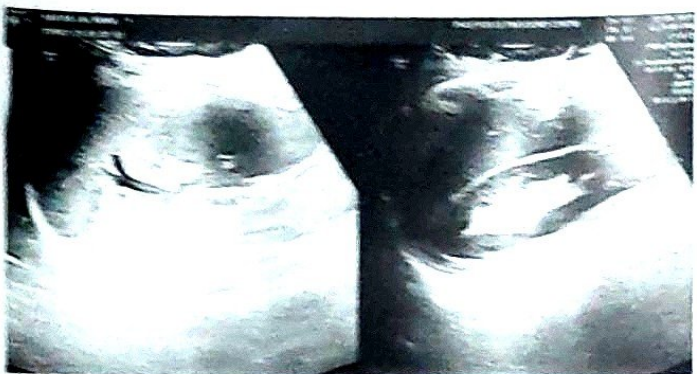

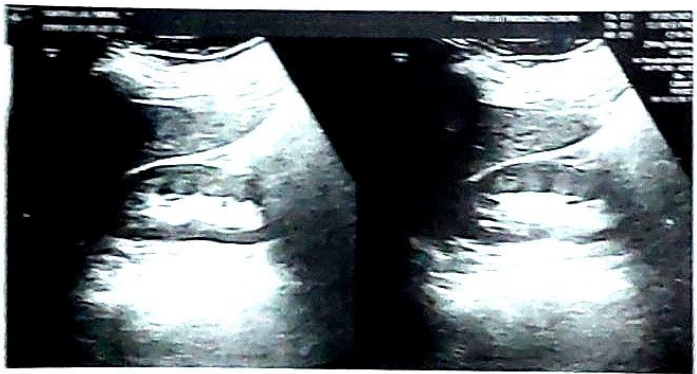

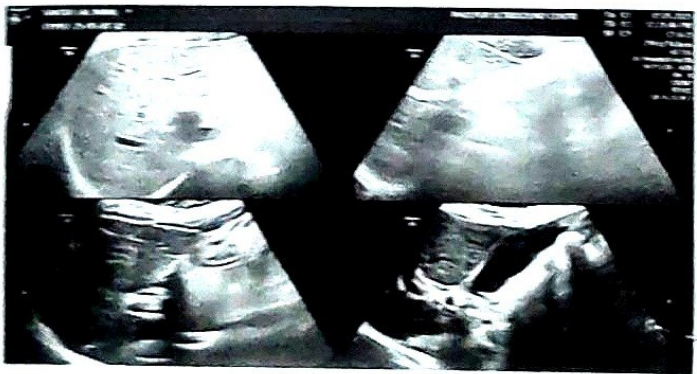

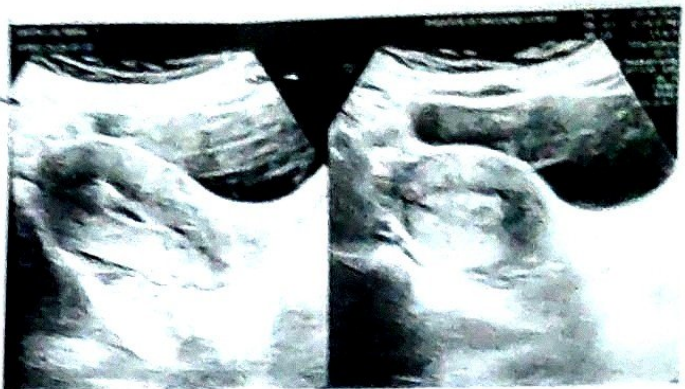

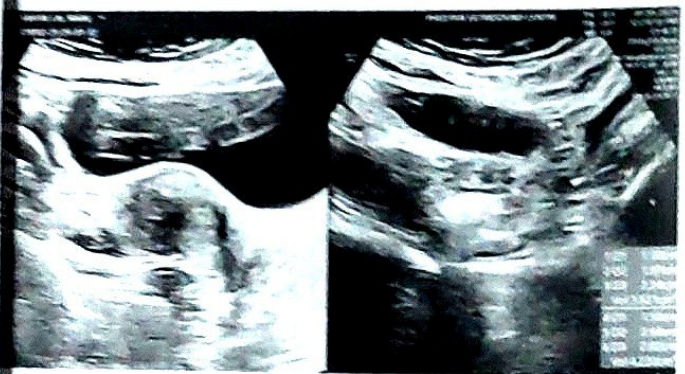

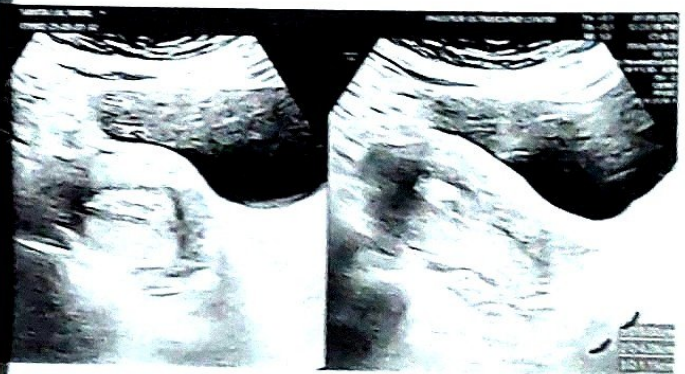

Adarsh

Pathology Center



REPORT

8418844637, 9170973581

Gauharpur, Saraimamrej, Prayagraj

drvijayy64@gmail.com

PATIENT NAME: SAVITA
AGE:
REF BY Dr.: NARAYAN CLINIC

Gender: Female
Patient ID: 60688
Reported Date: 01-0

ADARSH PATHOLOGY CENTER
First Name: savita
Last Name:
Patient ID:
Sample ID: 4
Mode: WB
Time of Analysis: 01-06-2025

HAEMATOLOGY(Performed on Fully Automated Haemato Analy)

INVESTIGATION	RESULT	UNIT	REF. RAN
Bleeding Time (BT)	3.30	minutes	2-5
Clotting Time (CT)	6.40	minutes	2-7

Modules	Result	Unit
WBC	5.9	10 ⁹ /L
Lymph#	2.1	10 ⁹ /L
Mid#	0.5	10 ⁹ /L
Gran#	3.3	10 ⁹ /L
Lymph%	35.7	%
Mid%	7.9	%
Gran%	56.4	%
RBC	3.90	10 ¹² /L
HGB	10.9	g/dL
HCT	35.6	%
MCV	91.2	fL
MCH	28.0	pg
MCHC	30.7	g/dL
RDW-CV	21.9	%
RDW-SD	70.6	fL
PLT	115	10 ⁹ /L
MPV	13.0	fL
PDW	16.1	%
PCT	0.150	%
P-LCC	61	%
P-LCR	53.5	%

COMPLETE BLOOD COUNT(Performed on Fully Automated Analyser XP-100)

INVESTIGATION	RESULT	UNIT	REF. RAN
HAEMOGLOBIN	10.0	gm/dl	12-15
TOTAL LEUCOCYTE COUNT	5900	/cumm	4000-11000

DIFFERENTIAL LEUCOCYTE COUNT

NEUTROPHILS	57	%	40-80
LYMPHOCYTES	35	%	20-40
EOSINOPHILS	06	%	1-6
MONOCYTES	02	%	2-10
BASOPHILS	00	%	<1-2
RBC Count	3.90	mill/cumm	3-5.4
PLATELET Count	1.15	lakhs/cumm	1.5-4

[This report only applies to the corresponding sample analyzed]

BIO CHEMISTRY (Performed on Semi Automated Analyzer ERBA Chem-7)

INVESTIGATION	RESULT	UNIT	REF. RANGE
Blood Sugar Random	50.0	mg/dl	60-160

LIVER FUNCTION TEST

Bilirubin (Total)	0.93	mg/dl	0.1-1.2
-------------------	------	-------	---------

The above result are for information of the referring doctor only and its presumed that, the test performed on the specimen belong to the Patient named or identified, Should The Result indicate an unxpeted abnormally, the same should Be Re-Confirmed Immediately.

This Report is Not valid For Medico Legal Purpose

C.M.O. Reg. No.: RMEE2342129

Adarsh

Pathology Center



REPORT

8418844637, 9170973581

Gauharpur, Saraimamrej, Prayagraj

drvijayy64@gmail.com

SEROLOGY

INVESTIGATION	RESULT	REF. RANGE
VDRL	NEGATIVE	Non Reactive
HIV (I & II)	NEGATIVE	Non Reactive
Hbs Ag (Australia Antigen)	NEGATIVE	Non Reactive



The above result are for information of the referring doctor only and its presumed that, the test performed on the specimen belong to the Patient named or identified, Should The Result indicate an unexpected abnormality, the same should Be Re-Confirmed immediately
This Report is Not valid For Medico Legal Purpose