

2/7/25

① Mrs. Tanu Kumari

Age - 24 y/f

Double Marker

DOB - 01/01/2002

UMP - 7/4/2025

Height - 5'7"

Weight - 57 kg



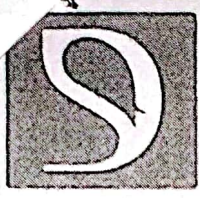

श्री डायनोस्टिक सेन्टर

MIRACLE COMPLEX, BUS STAND, DURG (C.G.) PH. : 0788-4040925, Mob. : 6260752008

NAME : MRS. TANU KUMARI
AGE/ SEX : 24 Y/FEMALE
REF. BY : DR. MANASI GULATI
DATE : 02.07.2025
REG NO : 227395
REPORT PREPARED BY: P.K. REENA

ANC SONOGRAM (NT SCAN)

LMP: 07.04.2025.

- Single live intrauterine foetus with changing presentation is seen at the time of examination.
- Liquor is adequate in amount.
- Cervical length- 3.2 cm.
- Foetal movements are identified and foetal heart is positive.

Foetal Biometry :

Foetal Heart Rates :	165	B/Min. Regular.
BPD Measures :	1.98	cm. Corresponds To : 13 Weeks 1 Days.
HC Measures :	7.40	cm. Corresponds To : 13 Weeks 1 Days.
AC Measures :	5.65	cm. Corresponds To : 12 Weeks 4 Days.
FL Measures :	0.72	cm. Corresponds To : 12 Weeks 1 Days.
CRL Measures :	6.40	cm. Corresponds To : 12 Weeks 6 Days.
Average Ultrasound Age Is	12 Weeks 5 Days.	
Expected Date Of Delivery By Ultrasound :	09.01.2026	
Expected Date Of Delivery By LMP :	12.01.2026	
Estimated Foetal Weight Is	58 Gms. ± 8 Gms.	

- Placenta: Anterior, Grade- 0.
- Nuchal Translucency (NT) measures: 1.0 mm, within normal limits.
- Nasal bone seen with nasal bone length of 2.3 mm.
- Ductus venosus reveals normal flow & spectral waveform.
- Bilateral uterine arteries show normal wave form and PI.
- No evidence of tricuspid regurgitation.

This scan is not level II scan; this is done only to assess fetal growth parameters fetal weight and fetal well being.

IMPRESSION

- Single live intrauterine foetus with changing presentation is seen at the time of examination, which corresponds, to Gestational age 12 Weeks 5 days. EDD- 09.01.2026 +/- 10 Days.

Advice- Anomaly scan at 18-22 weeks.

Disclaimer:-

Please note that USG study has certain limitations (sometimes fetal anomalies may Not get diagnosed due to nature of anomaly, Gestational age, foetal positioning and limitations of machine thence absence of mention of foetal anomaly in study does not always rule out its possibility (Fetal echo is not included in this scan).

Declaration:- I declare that while conducting Ultrasonography/ Image, Scanning on patient, I have neither detected nor disclosed the sex of her fetus to anybody in any manner.

DR. DIPTI KOTHARI
MBBS, DIABD, DNB
Consultant Radiologist

DR. YANKIT JAIN
MBBS, DMRD, DNB
Consultant Radiologist

DR. ANJALI GOYAL
MBBS, MD
Consultant Radiologist

Thanks for Giving ... Opportunity to serve.