



TEST REQUISITION FORM (TRF)



Patient Details (PLEASE FILL IN CAPITAL LETTERS ONLY):

Name Smt. Kirti
Age: 25 Yrs : ____ Months ____ Days
Sex : Male ☐ Female ☒ Date of Birth : ☐☐☐ ☐☐☐☐☒☒☒☒
Ph : _____

Client Details : SPL SH.019
SPP Code _____
Customer Name Ambika Lab Begumganj
Customer Contact No _____
Ref Doctor Name Dr. S. Visukarma (BAMS)
Ref Doctor Contact No _____

Specimen Details:

Sample Collection date :	Specimen Temperature :	Sent	Frozen (<-20°C) ☐	Refrigerator (2-8°C) ☐	Ambient (18-22°C) ☐
Sample Collection Time : AM / PM		Received	Frozen (<-20°C) ☐	Refrigerator (2-8°C) ☐	Ambient (18-22°C) ☐
Test Name / Test Code			Sample Type		SPL Barcode No
Dual marker			Serum		B3149018

Clinical History:

Note: Attach duly filled respective forms viz. Maternal Screening form (for Dual, Triple & Quad markers), HIV consent form, Genotyping History form, IHC form, HLA Typing form along with TRF.



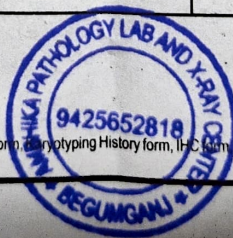

No. of Samples Received:

Received by:



धनु श्री क्लीनिक

डॉ. सविता विश्वकर्मा
मो. 9171852870

Date: 21/7/05

Pt. Name: Mrs. N. N. N.

R_x

Age / Sex: 35 y / F Weight: 51 kg

UMP: - 26/4/05

40

Gynaecologic (primis)

counts checkup

of threatened abortion

OP: 100/60

R
- nb. Dydrogesterone
1 x 10 mg

- nb. Shofase 40
100 x 50

- nb. Dehaan 100
100 x 100

Adv
Dual marker

UMP (21/7/05)
Ultrasound
13 weeks 2
Subchorionic
hematoma
200: 7/1/26

दवाईयाँ डॉक्टर को दिखाकर प्रयोग करें।

पता - हनुमान बाग, क्षमा हार्डवेयर वाली गली, आरती मेडिकल के सामने, बेगमगंज, जिला-रायसेन



RAJ DIAGNOSTIC CENTRE (Since 1994)

SAGAR

*DIGITAL X-RAY * SONOGRAPHY * COLOUR DOPPLERS*
*SMALL PARTS USG * TARGET/ANOMALY SCAN*NT SCAN*

"We have a vision"

* RAJ DIAGNOSTIC CENTRE,
MAHAVEER MARKET, GOUR MURTI,
SAGAR, M.P.470 002
TEL-07582 244966

* RAJ DIAGNOSTIC CENTRE,
BALAK COMPLEX MARKET,
MEDICAL COLLEGE ROAD, SAGAR, M.P.470 001
TEL-07582 356492, Mail us at rajsonography@gmail.com

Name	Smt. KIRTI
Dr	SAVITA VISHWAKARMA
Date	02/07/25

OBSTETRIC USG EXAMINATION

- ❖ A single intrauterine gestational sac of diameter 7.3 cm. corresponding the gestational age of approx 13 Wks $\pm$ 4 days.
- ❖ C.R. L : Embryo measures 6.6 cm = 13 Wks $\pm$ 4 days
- ❖ Gestational age corresponds to 13 Wks.
- ❖ Bilateral ovaries & adnexa are normal.
- ❖ Embryonic cardiac activity is normal with F.H.R - 160 B/M.
- ❖ Subchorionic collection of size 4x3.7 cm noted
- ❖ Posterior placenta away from the OS.

IMPRESSION – Single intrauterine gestation of average maturity 13 wks $\pm$ 4 days.
Subchorionic hematoma.

EDD BY USG – 07/01/26

ADV- 1) NT Scan is advised at 11.2-13.6 weeks.
2) Anomaly /Target scan at 18-20 weeks .

Dr. Raj Singhal (Reg No-MP 19998/ FMP (UK) ID-273503)
MBBS (Nagpur), DMKE (Mumbai), NT Certification (FMP-UK),
Fetal Medicine Imaging Fellow (Barcelona)
Consultant Radiologist

Dr. Rajendra Jain (Reg No-MP 8093)
MBBS, DMRE

Consultant Radiologist

This is only a professional opinion and not the diagnosis. Findings should be co-related clinically # Not for medico legal purposes.

USG machine & with latest CP Machine CP Trans & CP Leads DT 1D/1D ultrasound system





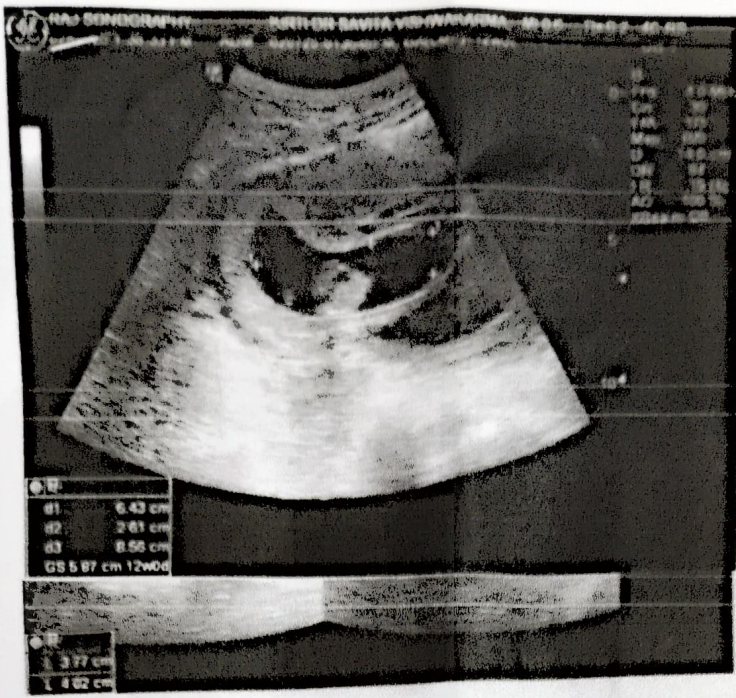

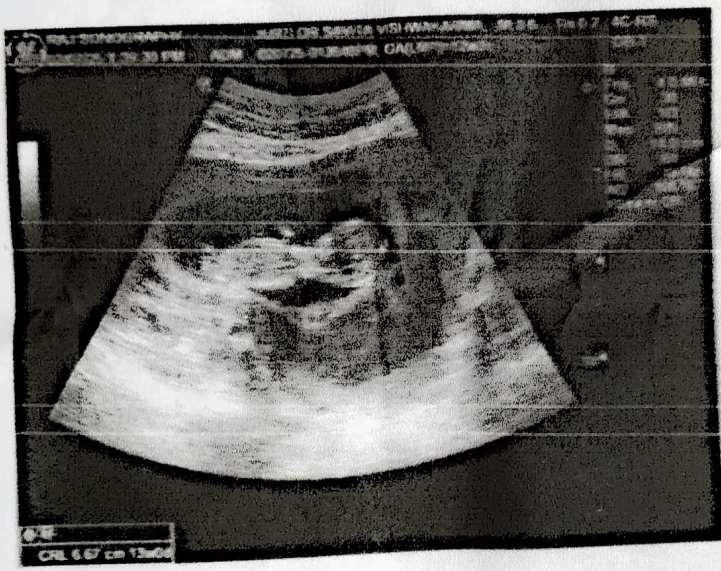

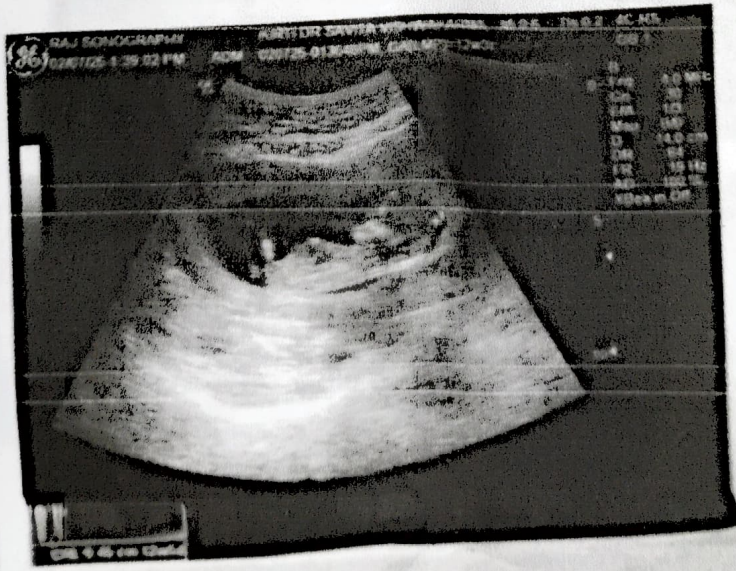

भारत सरकार
Government of India



Aadhaar no. issued: 24/10/2015



किरी
Kiri

Kiri

जन्म तिथि DOB: 15/09/1997

लिंग FEMALE

आधार पहचान का प्रमाण है, नागरिकता या जन्मतिथि का नहीं।
इसका उपयोग साक्षात्पत्र (ऑनलाइन प्रमाणीकरण, या क्यूआर कोड/
ऑनलाइन प्रमाणीकरण की सहायता के साथ किया जाना चाहिए।
Aadhaar is proof of identity, not of citizenship
or date of birth. It should be used with verification (online
authentication, or scanning of QR code / offline XML).

3916 9760 1165

मेरा आधार, मेरी पहचान



भारतीय विशिष्ट पहचान प्राधिकरण
Unique Identification Authority of India



Details as on: 17/02/2024

पता: राजकुमार लोधी, वार्ड नं 02 विवेकानंद वार्ड, देगमगंज,
रायसेन, मध्य प्रदेश - 464881

Address:
C/O: Rajkumar Lodhi, ward no 02 vivekanand ward,
Begumganj, PO: Begumganj, DIST: Raipur,
Madhya Pradesh - 464881



3916 9760 1165

VID: 9120 7544 7456 1339



1947



help@uidai.gov.in



www.uidai.gov.in