



TEST REQUISITION FORM (TRF)



Patient Details (PLEASE FILL IN CAPITAL LETTERS ONLY):

Name: SMT. Ritu Thakur

Age: 32 Yrs Months Days

Sex: Male Female Date of Birth: 08/08/1986

Ph: _____

Specimen Details:

Sample Collection date:	<u>3/7/25</u>	Specimen Temperature:	Sent	Frozen (<-20°C) <input type="checkbox"/>	Refrigerator (2-8°C) <input type="checkbox"/>	Ambient (18-22°C) <input type="checkbox"/>
Sample Collection Time:	<u>8</u>	AM / PM	Received	Frozen (<-20°C) <input type="checkbox"/>	Refrigerator (2-8°C) <input type="checkbox"/>	Ambient (18-22°C) <input type="checkbox"/>

Test Name / Test Code

Ullart sample marker

Sample Type

Serum

SPL Barcode No

B3149019

Clinical History:

Note: Attach duly filled respective forms viz. Maternal Screening form (for Dual, Triple & Quad markers), HIV consent form, Karyotyping history form, IHC form, HIV Testing form along with TRF.

No. of Samples Received:
Received by:





धनु श्री क्लीनिक

डॉ. सविता विश्वकर्मा
मो. 9171852870

Date : 14/6/25

Pt. Name : Mrs. Ritu Thakur

R_X

MP: 8/21/25

Age / Sex: 22 yrs. F. Weight: 71 kg

40 weeks ANC H/o BOH

Wants checkup

G₅P₂ U D, A₂

Backache

11y, per f/H

MCH f/H died after day

BP: 120/80 mmHg

P/D/L

18-17 weeks

ABG +ve
(154 mmHg)

P₁

- O.D.

- Bilaprot powder

00p x 1 month

- Syp. felise

00p 00 x 1 month

- O.D. Manical active

1 ODX 1 month

Adv

target seaq
(3) - 8/25

- cap. Almyogol DNA

00p x 1 month

Dr. Savita Vishwakarma
BANS CGO CCH
Reg. No. 53901

- O.D. Oledo - P

1/4 SOS x 5 tab.

14/6/25

Adv

Quadruple
Naftex test

दवाईयाँ डॉक्टर को दिखाकर प्रयोग करें।



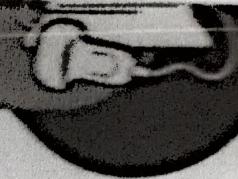

Spine showing normal spinal trace in sagittal and transverse scanning.

Neck showing no any cystic lesion is seen around neck.

Face showing normal appearing orbits, nose and mouth with no evidence of any cleft lip.

Thorax showing centered heart with normal four chamber view and outflow tracts. Cardiac apex is pointing towards left of fetus. Cardiac size is normal. No evidence of any pleural or pericardial effusion seen. *(Note: Exclusive fetal 2Decho at 22-24 wks is necessary to diagnose major cardiac anomalies. All cardiac anomalies can not be diagnosed on B-mode ultrasound, ASD and PDA can not be diagnosed antenatally as they are physiological)*

Abdomen showing normal situs with normal appearing stomach and bowel pattern. No evidence of ascitis and abdominal wall defect noted. No diaphragmatic Hernia. No omphalocele.

Both kidneys and urinary bladder appeared normal. No significant pyelectasis.

All foetal long bones were visualized and appeared normal.. No evidence of overlapping. digits can not be commented

Three vessel cord (Two umbilical arteries) is noted.

Bilateral uterine arteries, Umbilical artery, MCA & ductus venosus reveal normal resistance to flow.

CONCLUSION :

1. Average USG gestational age is 20 weeks 03 days \pm 02 weeks which is consistent with the period of amenorrhoea with EDD (USG) 15.11.2025 with placenta previa grade II.
2. Detailed fetal anatomical survey was done, which revealed normal sonoanatomy of the fetus for the gestational age as described above.
3. Amniotic fluid is adequate (Single pocket AFI measuring 4.22 cm).

PLEASE CORRELATE CLINICALLY, QUADRUPLE MARKER, NIPT & FOETAL 2D ECHO FOR FURTHER EVALUATION.

I Dr. Amit Kumar Jain declare that while conducting sonography / image scanning on Mrs. Ritu. I have neither detected nor disclosed the sex of the foetus to any body in any manner.

P.T.O.

Dr. Amit Kumar Jain
Radiologist
Reg. No.: 12804



First Floor Aasha Medical,
In front of Medical College, Sagar



07582-351049
7999989643



Name : Mrs. Ritu

Refd. By: Dr. Savita Vishwakarma

Age/sex: 32 yrs/F

Date: 01.07.2025

ULTRASONOGRAPHY REPORT OF GRAVID UTERUS (ANOMALY SCAN)

LMP : 08.02.2025 GA by LMP : 20 Weeks 03 Days EDD by LMP : 15.11.2025

There is single live intrauterine fetus in unstable lie.

Cardiac activity is regular, about 158 per min.

Amniotic fluid is adequate.

Placenta : Fundo-left lateral, covering the Os Grade : I Cervical length : 3.7 cm.

Measured fetal parameters are:

BPD	=	46.3 mm corresponding to	20	Weeks 00	day
HC	=	183.7 mm corresponding to	20	Weeks 06	day
AC	=	155.7 mm corresponding to	20	Weeks 06	day
FL	=	31.5 mm corresponding to	19	Weeks 06	day
Cerebellum	=	20.4 mm corresponding to	20	Weeks 05	day
Humerus	=	30.1 mm corresponding to	20	Weeks 00	day
Ulna	=	27.3 mm corresponding to	20	Weeks 00	day
Tibia	=	27.8 mm corresponding to	20	Weeks 01	day
OOD	=	32.6 mm corresponding to	21	Weeks 00	day
Nuchal	=	3.0 mm			
Nasal	=	7.6 mm			
Radius	=	26.7 mm			
Fibula	=	27.9 mm			
Lateral Vent.	=	3.9 mm			
Cisterna Magna	=	3.9 mm			
IOD	=	11.8 mm			

Estimated fetal weight is 345.0 grams \pm 51.0 grams.

Estimated gestational age by USG = 20 weeks 03 days.

Detailed foetal anatomical survey was done to detect congenital anomalies.
Following finding are noted

Head showing mid line falx with no identifiable intra cranial lesion. Lateral ventricle, appeared normal in size measuring 3.9 mm. Transverse cerebellar diameter 20.4 mm and cisterna magna measuring 3.9 mm was noted. Cavum septum pellucidum is seen.

P.T.O.


Dr. Amit Kumar Jain
Radiologist
Reg. No. : 12804

This report is not valid for medical practice.



First Floor Aasha Medical
In front of Medical College, Sagar



07582 351049
7999989643





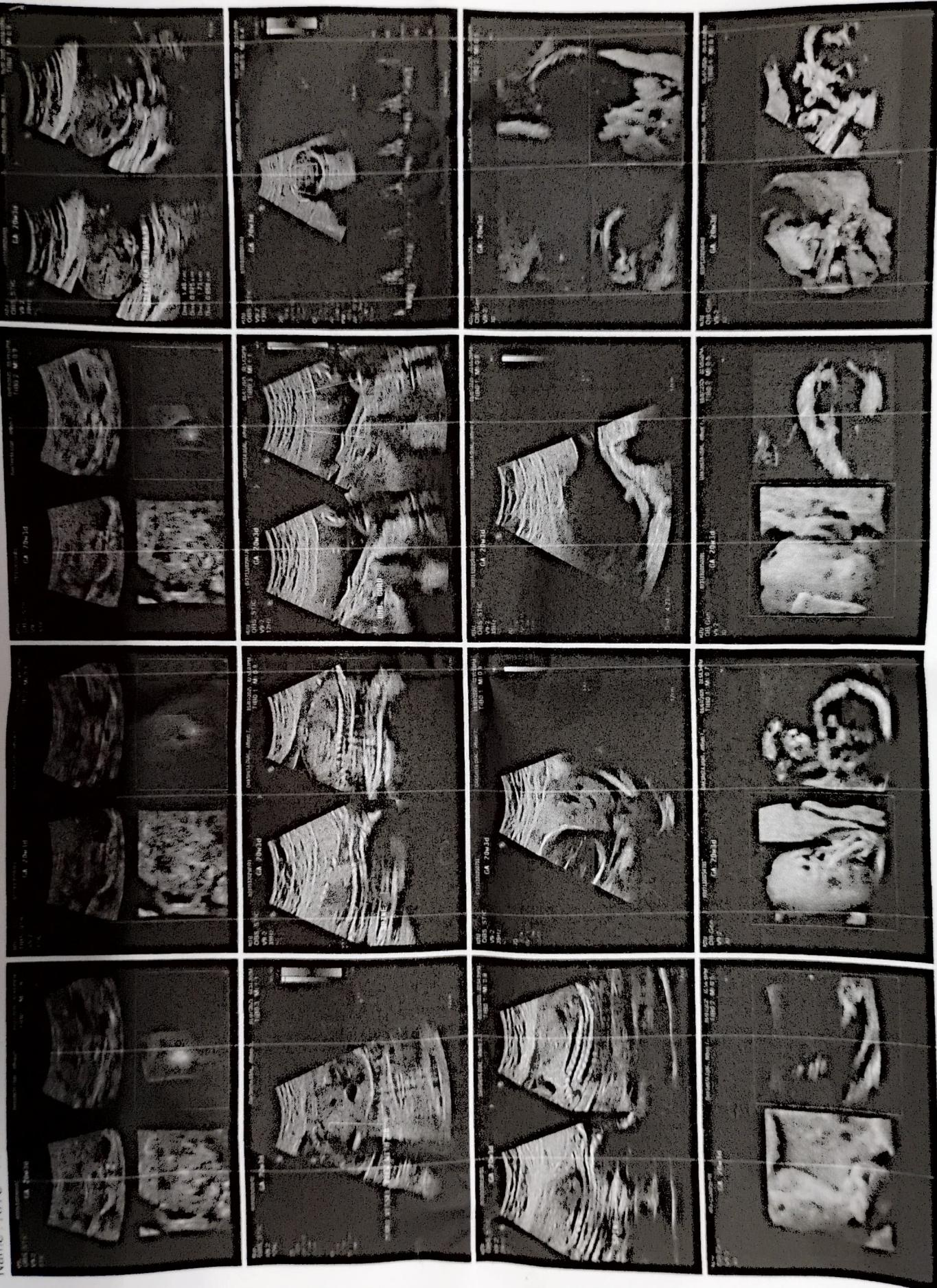

भारत सरकार
Government of India



Issue Date: 03/05/2013



रितु दंगी
Ritu Dangi
जन्म तिथि/DOB: 08/05/1992
महिला/ FEMALE

8362 3351 4772

VID: 9177 5667 7977 3237

मेरा आधार, मेरी पहचान



भारतीय विशिष्ट पहचान आधिकारण
Unique Identification Authority of India

पता:

नाम: सतेन्द्र सिंह थाकुर, वार्ड न 16, हादापुर, बेगमगंज,
बेगमगंज, रायसेन,
मध्य प्रदेश - 464881

Address:

C/O: Satendra Singh Thakur, Ward No 16,
Hadaipur, Begumganj, Begamganj, Raisen,
Madhya Pradesh - 464881



8362 3351 4772

VID: 9177 5667 7977 3237

