

# BLISS MULTI SPECIALITY CENTRE

A-23, Phase-2, Rajkishore Nagar, Bilaspur (C.G.)

TIES

Mrs. ROOPA SAHU / B3111 / 02/07/2025 / Visit No 1

Date : \_\_\_\_\_

**Impression**

Single live Intrauterine gestation corresponding to a gestational age of 13 Weeks 2 Days

Gestational age assigned as per LMP

Placenta - Anterior

Liquor - Normal

**Suggested:**

1. Combined first trimester screening
2. Detailed target scan at 20-22 weeks.

  
**DR. RASHMI SHARMA**  
MD, DMRD, MRCOG, FRCOG  
Sr. Consultant O&G  
Reg. No. - 1916

**DR. RASHMI SHARMA**  
MBBS, MD (O&G), DMRD, MRCOG, FRCOG

## DECLARATION

I Dr. \_\_\_\_\_ declare that while conducting USG Scan, I have neither detected nor disclosed the sex of her fetus to anybody in any manner.

**Signature**

All Congenital anomalies cannot be ruled out by USG, Some foetal congenital malformations can be masked due to position of fetus and oligohydramnios. Not for medico legal purpose. Subject to Bilaspur Jurisdiction only

# BLISS MULTI SPECIALITY CENTRE

A-23, Phase-2, Rajkishore Nagar, Bilaspur (C.G.)

Patient name	Mrs. ROOPA SAHU	Age/Sex	31 Years / Female
Patient ID	B3111	Visit no	1
Referred by	Dr. RASHMI SHARMA	Visit date	02/07/2025
LMP date	31/03/2025, LMP EDD: 05/01/2026 [13W 2D]		

Date : \_\_\_\_\_

## OB - First Trimester Scan Report

### Indication(s)

10

Real time B-mode ultrasonography of gravid uterus done.

Route: Transabdominal

Single intrauterine gestation

### Maternal

Internal os is closed.

Right Uterine	1.5	—●—(45%)
Left Uterine	1.3	—●—(28%)
Mean PI	1.4	—●—(37%)

### Fetus

#### Survey

Placenta - Anterior

Reaching till internal os.

Liquor - Normal

Umbilical cord - Two arteries and one vein

Fetal activity present

Cardiac activity present

Fetal heart rate - 165 bpm

#### Biometry(Hadlock, Unit: mm)

CRL	60, 12W 3D	—●—(10%)
-----	------------	----------

### Aneuploidy Markers

Nasal Bone : Nasal bone seen

Nuchal translucency : 1.5 mm Normal.

Ductus venosus : Normal flow.

Tricuspid regurgitation : Absent.

### DECLARATION

I Dr. \_\_\_\_\_ declare that while conducting USG Scan, I have neither detected nor disclosed the sex of her fetus to anybody in any manner.

Signature

All Congenital anomalies cannot be ruled out by USG, Some foetal congenital malformations can be masked due to position of fetus and oligohydramnios. Not for medico legal purpose. Subject to Bilaspur Jurisdiction only



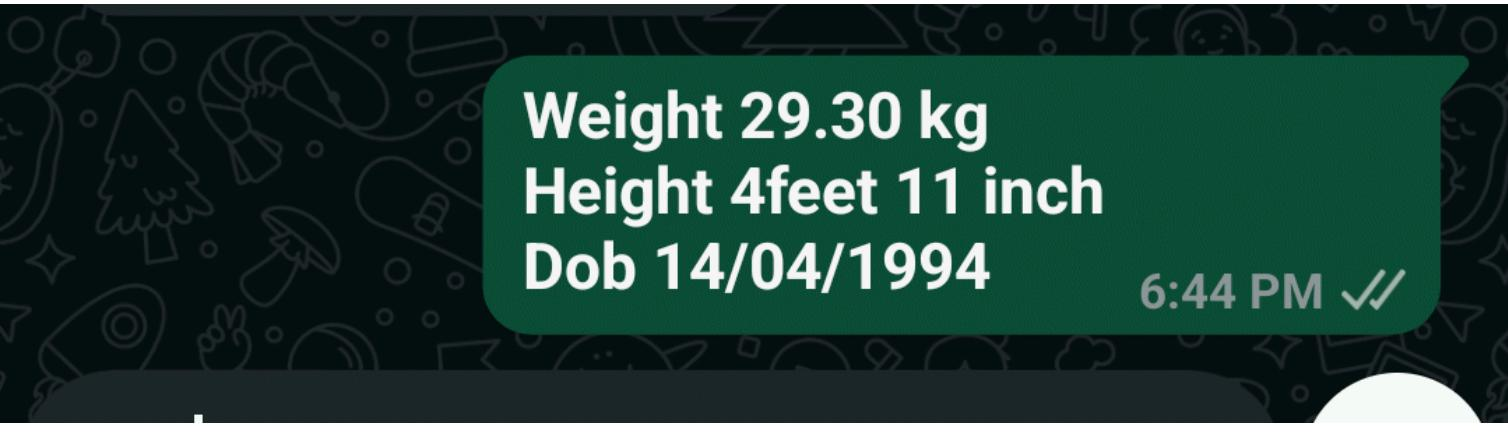

**Weight 29.30 kg  
Height 4feet 11 inch  
Dob 14/04/1994**

6:44 PM ✓✓