



हाय-टेक यश डायग्नोस्टिक सेंटर

डॉ. मिलिंद सावळे

एम.बी.बी.एस., डी.ओ., डी.एच.टी., एम.डी. (गर्भकालीन चिकित्सा)
कमलधाम मेडिकल कॉलेज, मुंबई
संस्थापक अध्यक्ष, यश डायग्नोस्टिक सेंटर (पंजीकृत)

Mrs. KOMAL SHRIKRUSHNA BAJAD / E69853-25-07-09-2 / 09/07/2025 / Visit No 1

Bowel loops appear normal.
Normal cord insertion .

KUB.
Both kidneys and bladder appeared normal.

Extremities.
Upper limbs seen.
Lower limbs seen.
Four limbs each with three segments.
Hands and feet with normal orientation.
Both adnexa appear normal .

Impression
Intrauterine gestation corresponding to a gestational age of 13 Weeks 6 Days
Gestational age assigned as per biometry (CRL)
Menstrual age 14 Weeks 4 Days
Corrected EDD 08-01-2026
Placenta - Fundal
Liquor - Normal
Normal P.I. of both uterine arteries .
First trimester screening for Downs
Maternal age risk 1 in 1455

Fetus	Risk estimate - NT	Risk estimate - NT + NB
A	1 in 2469	

Disclaimer
Advice : **DOUBLE MARKER TEST** , FOLLOW UP USG AT 16 WEEKS for structural details and clinical corelation.
TO NOTE: The scan was performed under significant limitations in viewing anatomy due to very poor sonographic penetration (Multiple attempts done). The limitation need to be considered.
The limitations of the scan due to very poor sonographic penetration has been explained to the patient.

(I.DR. MILIND SAWLE DECLAIR THAT I HAVE NEITHER DETECTED NOR DISCLOSED THE SEX OF THE FETUS TO ANYBODY IN ANY MANNER.)

Photos with declaration form enclosed.


Dr. Milind Sawale
M.B.B.S., D.O.



हाय-टेक यश डायग्नोस्टिक सेंटर

डॉ. मिलिंद सावळे

एम.बी.बी.एस., डी.एम.डी., एम.एस. (गर्भकालीन चिकित्सा)

प्रीति - २ - २२५६५६

कमलदीप सोनी (गर्भकालीन चिकित्सा) & प्रो. वि. लोखंडेकर

संयुक्त चिकित्सा केंद्र - मेहकर, जिल्हा - बुलढाणा (जिल्हा)

Patient name	Mrs. KOMAL SHRIKRUSHNA BAJAD	Age/Sex	22 Years / Female
Patient ID	E69853-25-07-09-2	Visit no	1
Referred by	Dr. V.S. LAKHOTIYA MADAM MBBS DGO	Visit date	09/07/2025
LMP date	29/03/2025, LMP EDD: 03/01/2026[14W 4D] | C-EDD: 08/01/2026[13W 6D]		

OB - 2/3 Trimester Scan Report

Indication(s)

PRIMI, NT SCAN

Real time B-mode ultrasonography of gravid uterus done by GE VOLUSON E10 BT21 Machine

Route: Transabdominal and Transvaginal

Single intrauterine gestation

Severely hampered visualization due to thick abdominal wall.**Maternal**

Cervix measured 3.60 cm in length.

Right Uterine	1.16	● + (19%)
Left Uterine	0.97	● + (5%)
Mean PI	1.065	● + (11%)

Fetus**Survey**

Placenta

: Fundal

No evidence of sub-chorionic hematoma.

: Normal

Liquor

Umbilical cord

Fetal activity

Cardiac activity

: Two arterise and one vein.

: Fetal activity present

: Cardiac activity present

Fetal heart rate - 167 bpm

Biometry(Mediscan, Unit: mm)

CRL	74.25, 13W 6D	● (50%)
-----	---------------	---------

Aneuploidy Markers (mm)

Nasal Bone	Nasal bone appear normal for gestational age.
NT	2.4 ● (98%)
Ductus Venosus	Ductus venosus flow is normal.

Dr. Milind
M.B.B.S., D.M.R.D.
R

शिवाजी नगर, मेहकर. जिल्हा - बुलढाणा. फोन : (02026C) 224644 / 909926644



हाय-टेक यश डायग्नोस्टिक सेंटर

डॉ. मिलिंद सावळे

एम.बी.बी.एस., डी.एच., एम.डी., स्त्रीरोग एम.डी.
नॉ. १२१८८१
कमप्युटर साॅसोमॅटिक्स व रेडिओलॉजिस्ट
महाराष्ट्र मेडिकल कॉलेज - लखनऊ व रा. लखनौकर (ओरिसा)

Patient name	Mrs. KOMAL SHRIKRUSHNA BAJAD	Age/Sex	22 Years / Female
Patient ID	E69853-25-07-09-2	Visit no	1
Referred by	Dr. V.S. LAKHOTIYA MADAM MBBS DGO	Visit date	09/07/2025

Fetal Doppler Scan Report

Indication(s)

PRIMI, NT SCAN

Real time B-mode ultrasonography of gravid uterus done by GE VOLUSON E10 BT21 Machine

Maternal Arteries	PSV (cm/sec)	EDV (cm/sec)	RI	S/D ratio	PI	Remarks
Right Uterine	62.9	22.9	0.64	2.74	1.16	Normal
Left Uterine	54.4	23.0	0.58	2.36	0.97	Normal
Mean PI : 1.065						

Impression

Normal P.I. of both uterine arteries .

Disclaimer

Photos with declaration form enclosed.

Dr. Milind S.
M.B.B.S., D.M.R.D., S
Reg.



हाय-टेक यश डायग्नोस्टिक सेंटर

डॉ. मिलिंद भावळे

एम.बी.बी.एस., डी.एन.एम.डी., एम.एड.एम.डी.
सी.टी.टी. २२५२५९
कामगिरीन संवत्सारीकरण व पेशेवरताधिकार
नॉइस एडमिशन नॉटिस - एडमिशन व डी.एम.डी. (२०१०-२०११)

Mrs. KOMAL SHRIKRUSHNA BAJAD / E69853-25-07-09-2 / 09/07/2025 / Visit No 1

Aneuploidy Markers (mm)

Tricuspid Regurgitation n	No e/o Tricuspid regurgitation.
---------------------------------	------------------------------------

Fetal Anatomy

Head

Skull : Seen normal and smooth.
Cranial bones : Appear normal.
Midline falx : Seen normal.
Choroid plexus : Seen normal. Fill ventricles
No identifiable intracranial lesion.

Neck .

Normal apperance .
No cystic lesion noted around neck.
Nuchal translucency thickness normal.

Spine .

Developing spine seen well.
Vrtebrae normal.
Intact overlying skin.

Face .

Orbit seen.
Eyes with lens seen .
Facial triangle seen.
Intact lips.

Thorax.

Both lungs appeared normal.
Symmetrical lung fields.
No effusion or masses.

Heart.

Rate and rhythm is normal
Cardiac situs normal.
4- chamber view is seen and appears normal.

Abdomen.

Stomach present in the left upper quadrant.
Urinary bladder seen.
Abdominal situs is normal.

YASH DIAGNOSTIC CENTRE, MEHKAR

Patient name	Mrs. KOMAL SHRIKRUSHNA BAJAD	Age/Sex	22 Years / Female
Patient ID	E69853-25-07-09-2	Visit no	1
Referred by	Dr. V.S. LAKHOTIYA MADAM MBBS DGO	Visit date	09/07/2025

Visit(s) used : 09/07/2025



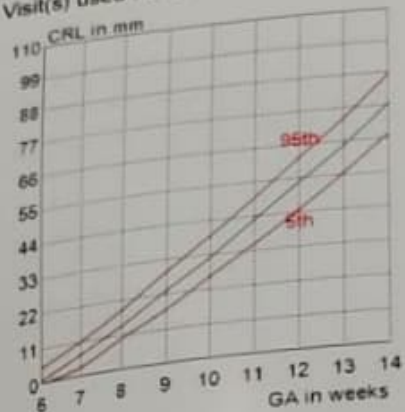

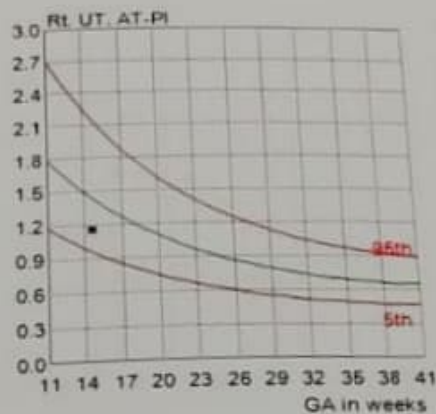

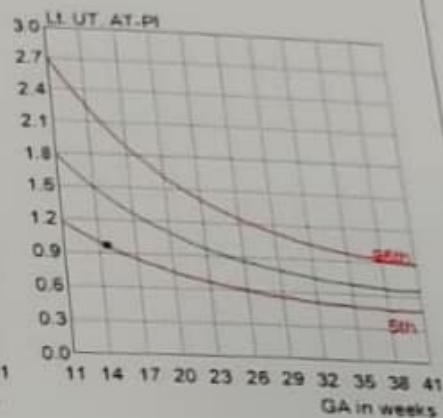

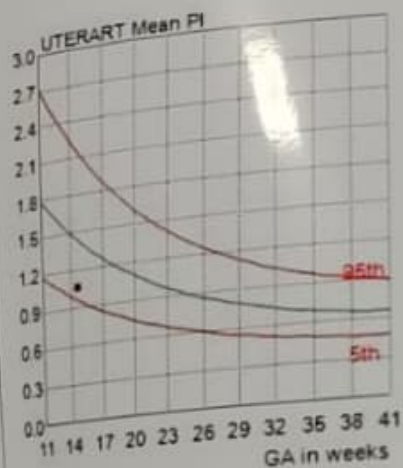

10/11/20

Name :

MENS

MT Scan

S USOP 13.6wca
for EDD: 08/11/20

plans fine
Macy

Relly

Double

AMC

OBST

1st FTND

2nd FTN

3rd FTN

PAST

General

IVES

te

YASH DIAGNOSTIC CENTRE, MEHKAR

MR. KOMAL SHRIKRUSHNA BAJAD / E69853-25-07-09-2 / 09/07/2025 / Visit No 1



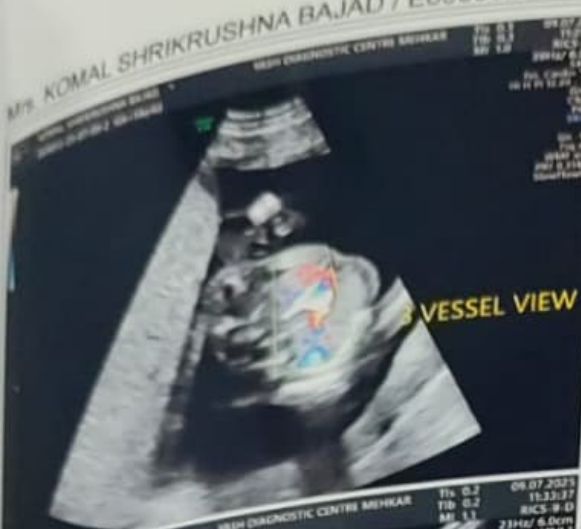

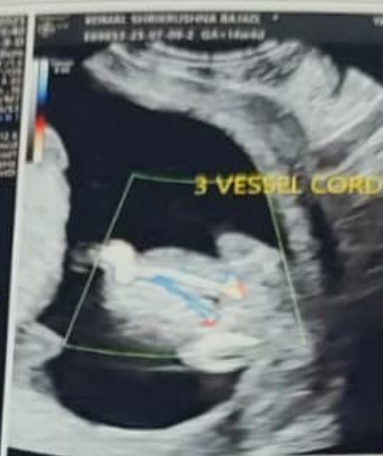

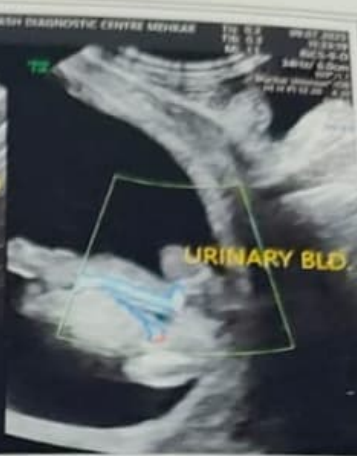

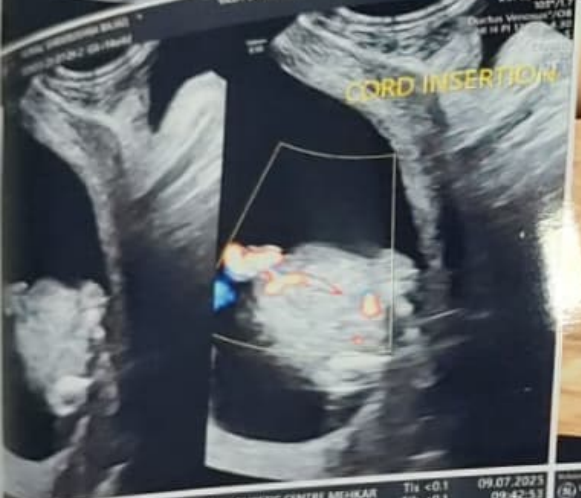

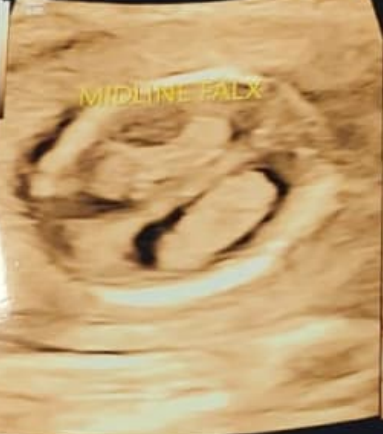

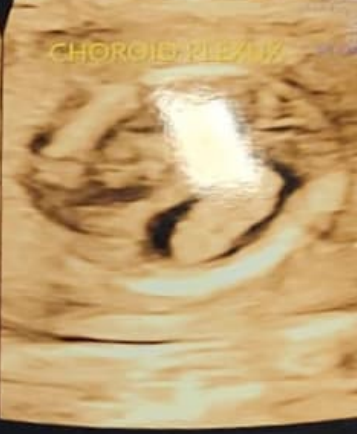

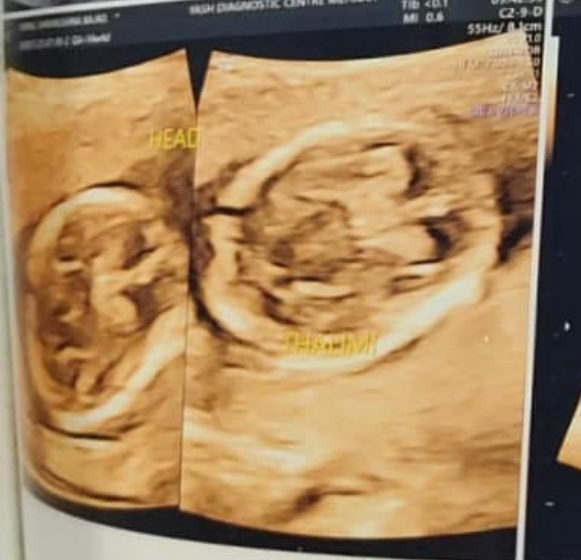

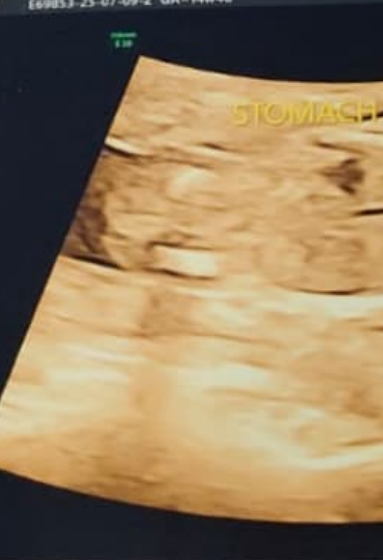

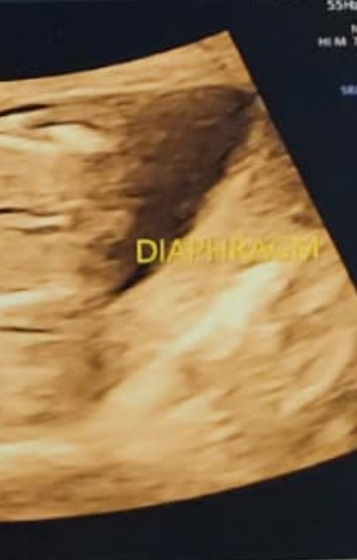

YASH DIAGNOSTIC CENTRE, MEHKAR

Mrs. KOMAL SHRIKRUSHNA BAJAD / E69853-25-07-09-2 / 09/07/2025 / Visit No 1



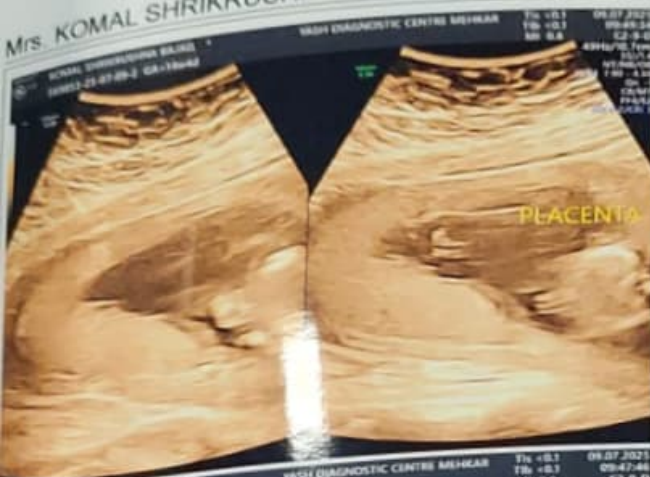

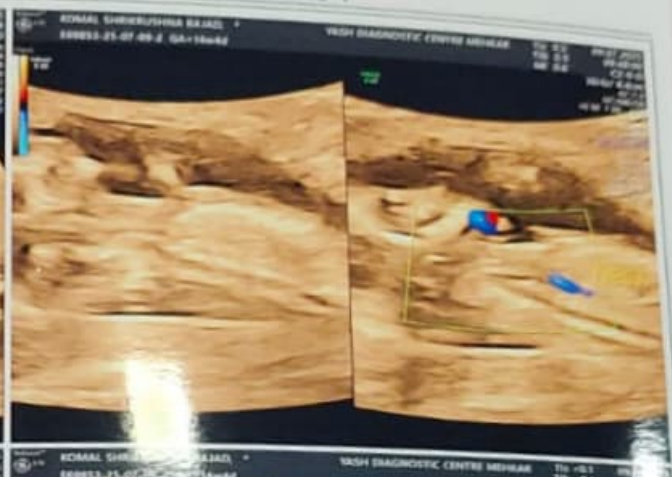

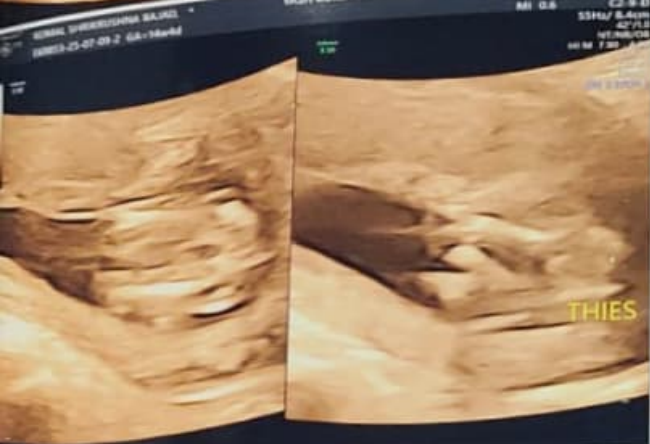

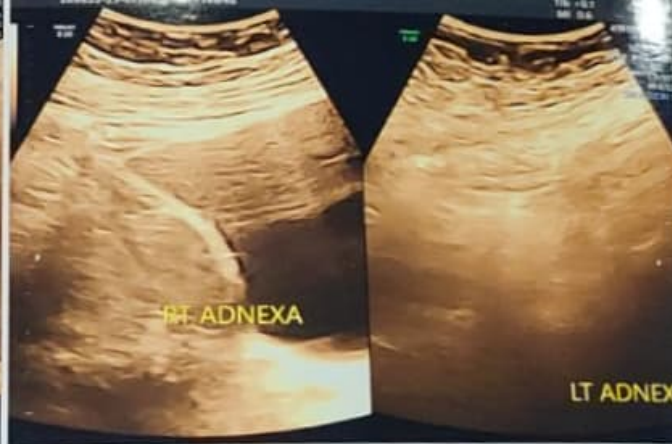

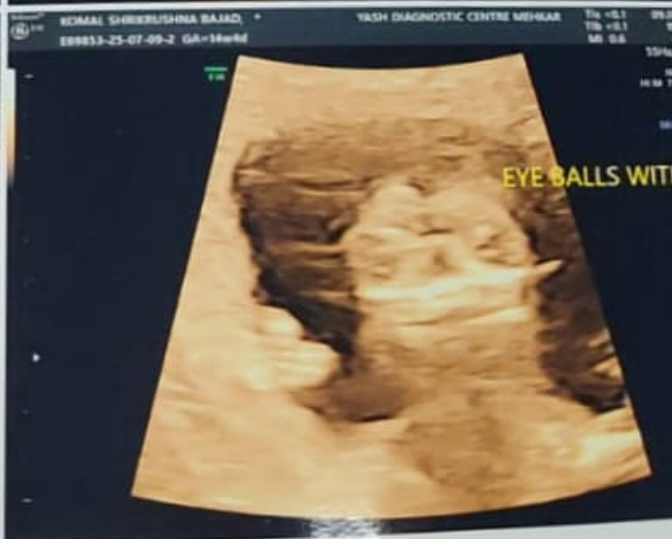

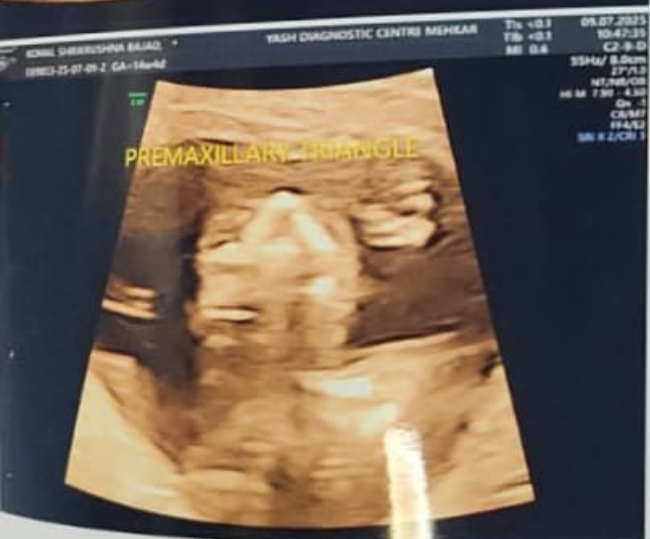

YASH DIAGNOSTIC CENTRE, MEHKAR

Patient name	Mrs. KOMAL SHRIKRUSHNA BAJAD	Age/Sex	22 Years / Female
Patient ID	E69853-25-07-09-2	Visit no	1
Referred by	Dr. V.S. LAKHOTIYA MADAM MBBS DGO	Visit date	09/07/2025

[illegible]

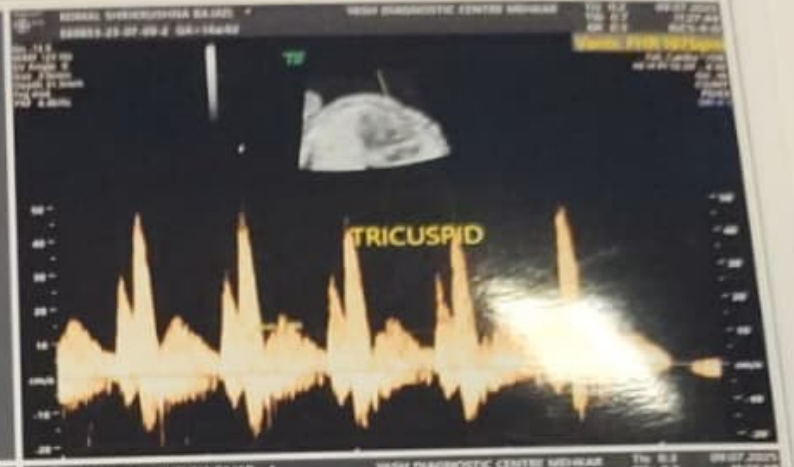

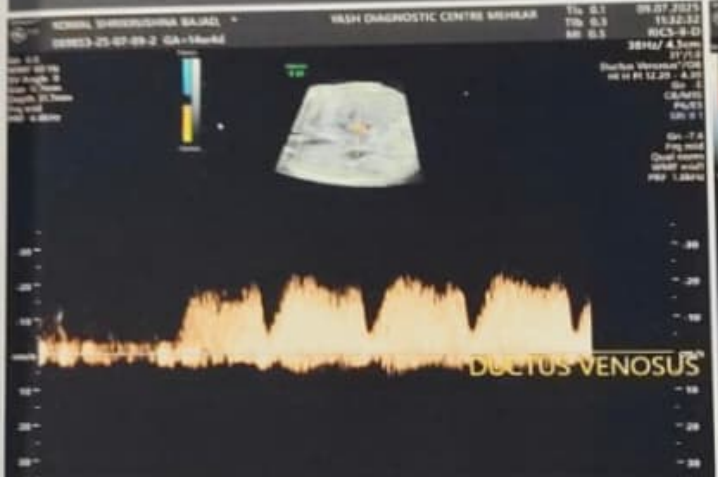

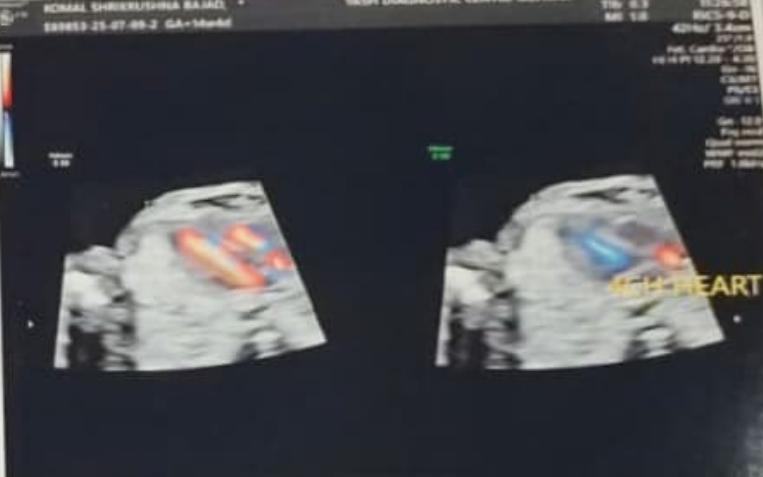

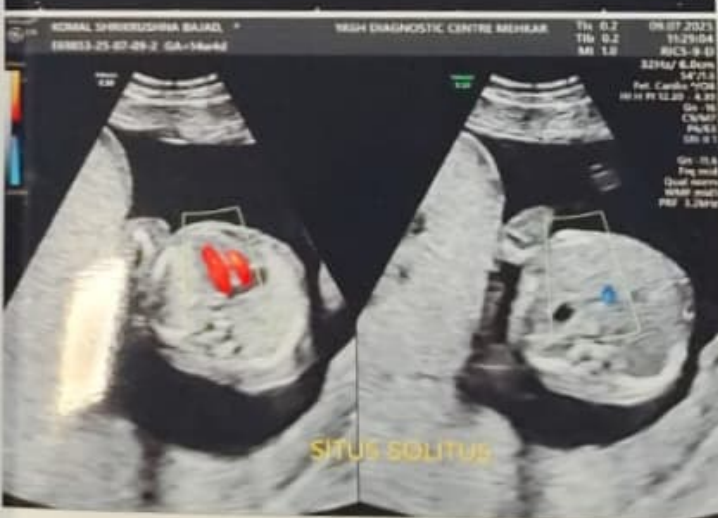

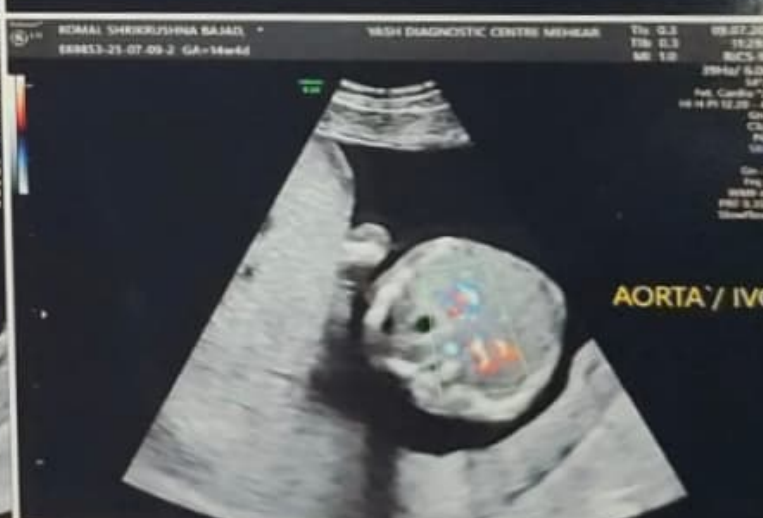

YASH DIAGNOSTIC CENTRE, MEHKAR

Mrs. KOMAL SHRIKRUSHNA BAJAD / E69853-25-07-09-2 / 09/07/2025 / Visit No 1



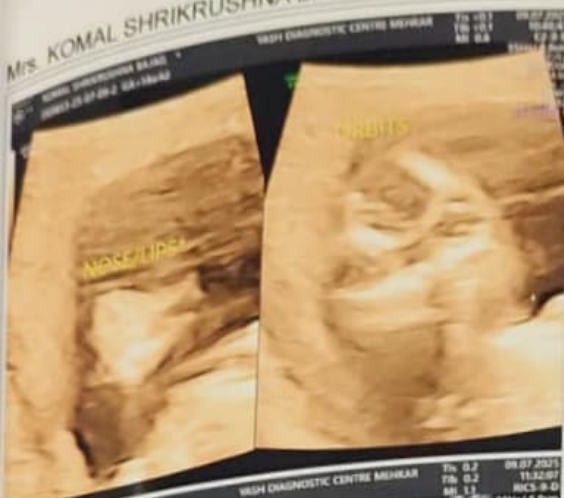

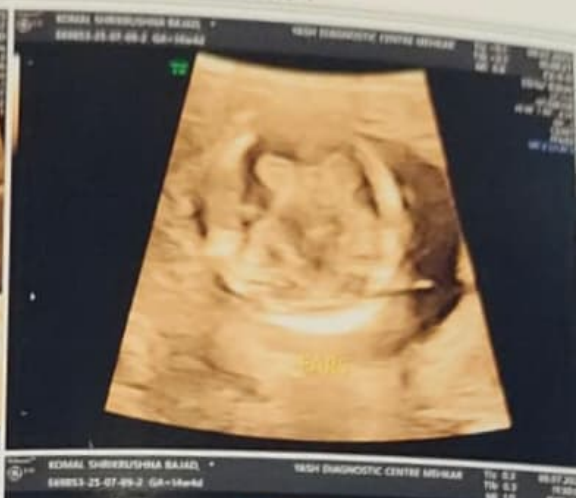

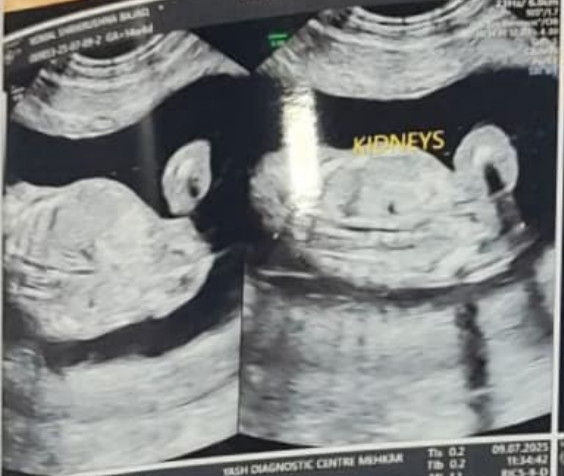

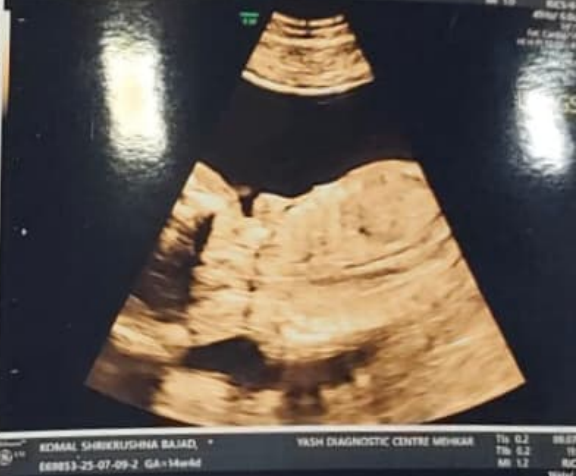

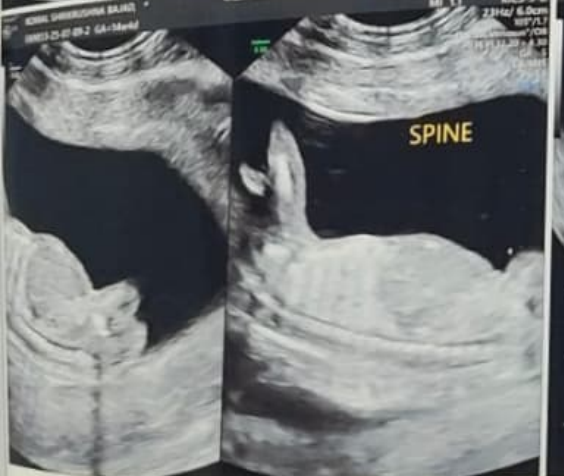

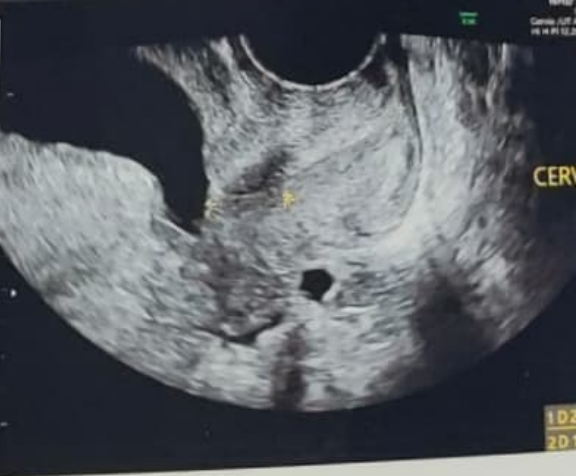

YASH DIAGNOSTIC CENTRE, MEHKAR

Mrs. KOMAL SHRIKRUSHNA BAJAD / E69853-25-07-09-2 / 09/07/2025 / Visit No 1



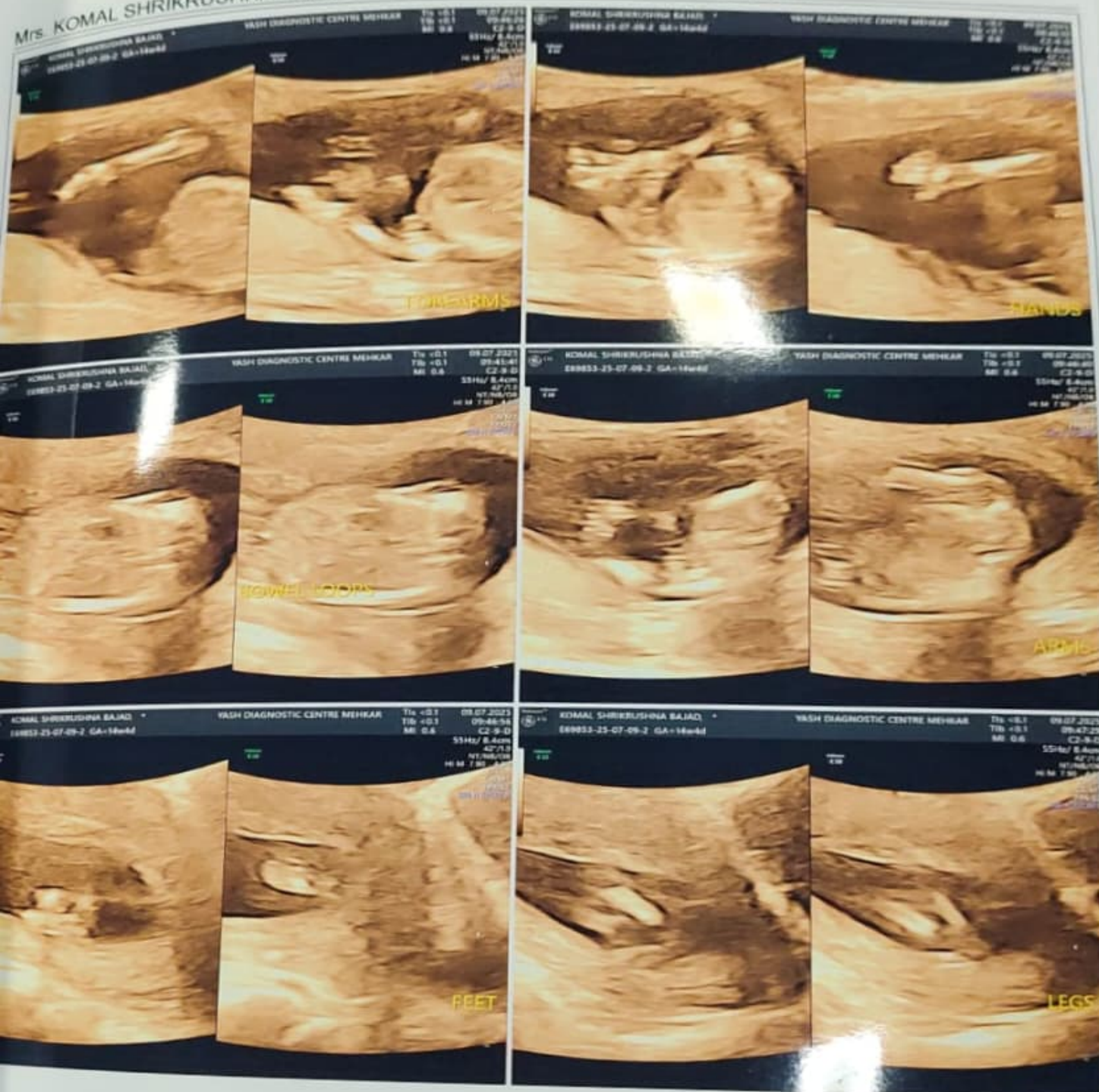

YASH DIAGNOSTIC CENTRE, MEHKAR

Patient name	Mrs. KOMAL SHRIKRUSHNA BAJAD	Age/Sex	22 Years / Female
Patient ID	E69853-25-07-09-2	Visit no	1
Referred by	Dr. V.S. LAKHOTIYA MADAM MBBS DGO	Visit date	09/07/2025

