



धनु श्री क्लीनिक

डॉ. सविता विश्वकर्मा
मो. 9171852870

Date : 8/7/25

Pt. Name : Mr. Raju

Age / Sex : 35 yrs / F Weight : 76 kg

R_x

UMP - 29/1/25
delayed
conception
DOB - 28/1/25

Go
Swollen
tingling sensation
in left hand

BP - 120/80 mm Hg

Plat -
19-20 weeks
Pw-me
156/110

cap. Crampole 100x5

nb. Glaxo 100x10

Wrist belt

nb. Acedo P 100x10

Syp. Paracetamol 100x10

29/4/25
Glaxo 40
21.11.25
DOB - 28/1/25

Adv
use - 0.1%
target scan

Savita

दवाईयाँ डॉक्टर को दिखाकर प्रयोग करें ।



DAKSHITA

Diagnostic Centre

3D, 4D, SONOGRAPHY, ELASTOGRAPHY & COLOUR DOPPLER



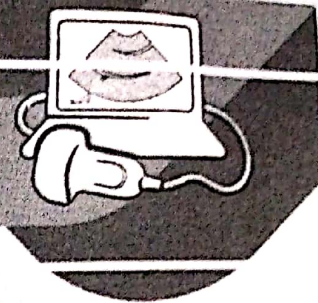

Name : Mrs. Jyoti Thakur

Refd. By: Dr. Savita Vishwakarma

Age/sex: 35 yrs/F

Date: 12.07.2025

ULTRASONOGRAPHY REPORT OF GRAVID UTERUS (ANOMALY SCAN)

LMP: 29.01.2025 GA by LMP: 23 Weeks 03 Days EDD by LMP: 05.11.2025

There is single live intrauterine fetus in unstable lie.

Cardiac activity is regular, about 140 per min.

Amniotic fluid is adequate.

Placenta : Anterior . Grade : I

Cervical length : 4.0 cm.

Measured fetal parameters are:

BPD	=	46.2 mm corresponding to	20 Weeks 00	day
HC	=	171.6 mm corresponding to	19 Weeks 06	day
AC	=	156.6 mm corresponding to	20 Weeks 06	day
FL	=	30.3 mm corresponding to	19 Weeks 03	day
Cerebellum	=	19.4 mm corresponding to	20 Weeks 00	day
Humerus	=	31.0 mm corresponding to	20 Weeks 02	day
Ulna	=	30.5 mm corresponding to	21 weeks 03	day
Tibia	=	29.2 mm corresponding to	20 Weeks 05	day
OOD	=	31.0 mm corresponding to	20 Weeks 00	day
Nuchal	=	3.4 mm		
Nasal	=	6.5 mm		
Radius	=	27.4 mm		
Fibula	=	29.4 mm		
Lateral Vent.	=	5.1 mm		
Cisterna Magna	=	3.8 mm		
IOD	=	11.4 mm		

Estimated fetal weight is 3370 grams $\pm$ 490 grams

Estimated gestational age by USG = 20 weeks 01 days.

Detailed foetal anatomical survey was done to detect congenital anomalies.

Following finding are noted :

Head showing mid line axis with no identifiable intra cranial lesion. Lateral ventricle, appeared normal in size measuring 5.1 mm. Transverse cerebellar diameter 19.4 mm and cisterna magna measuring 3.8 mm was noted. Cavum septum pellucidum is seen.

P.T.O.

Dr. Amit Kumar Jain
Radiologist
Reg. No. : 12804



First Floor Aasha Medical,
In front of Medical College, Sagar



07582 - 351049
7999989643



Scanned with OKEN Scanner





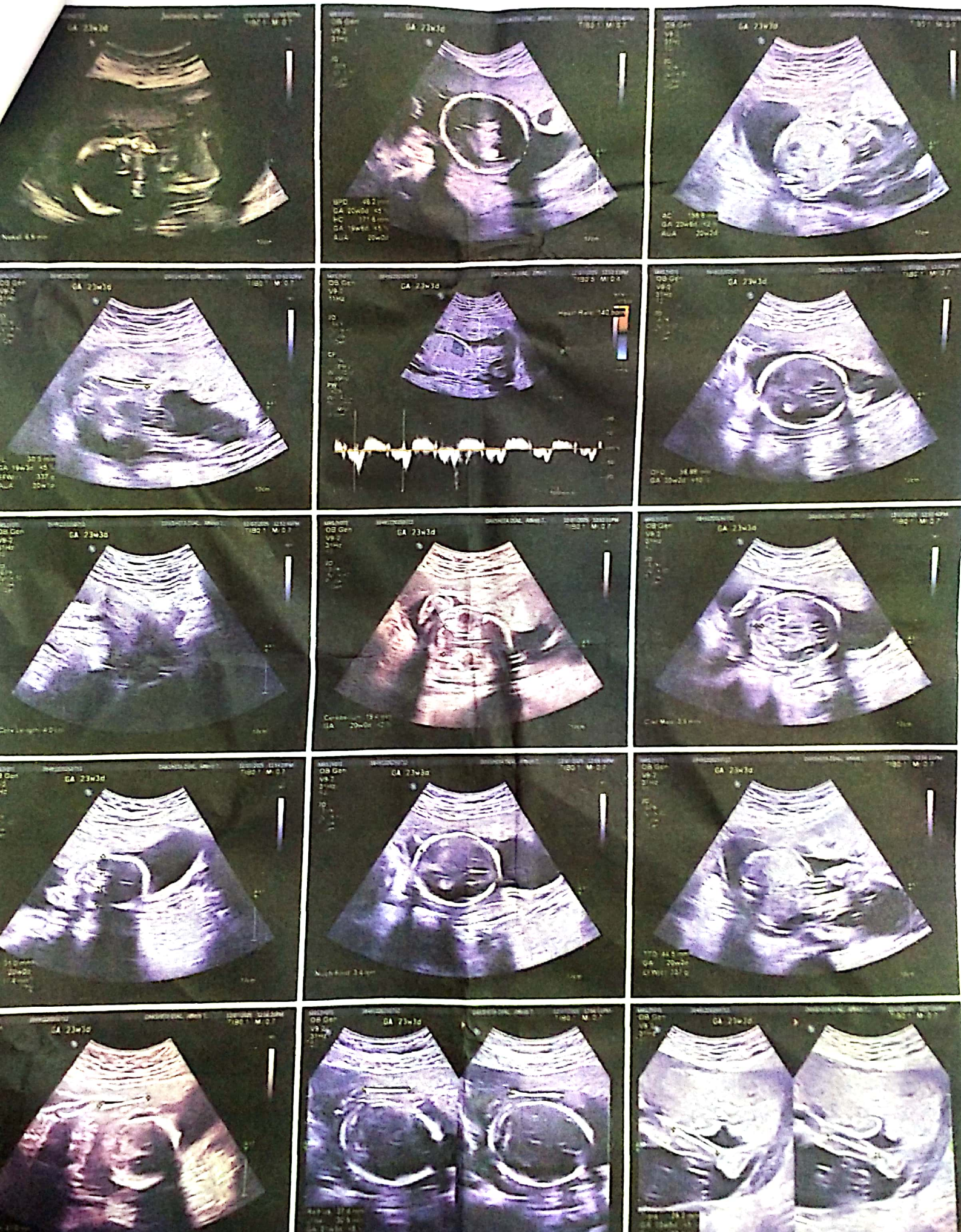

भारत सरकार



आधार

भारत सरकार
Government of India

भारतीय विशिष्ट पहचान प्राधिकरण
Unique Identification Authority of India

नामांकन क्रम / Enrollment No. : 0515/18035/14573

12/04/2012
08761178
To
Jyoti Thakur
ज्योती ठाकुर
C/O Varan Singh Thakur,
4,
virapur,
Begamganj,
VTC: Beerpur, PO: Beerpur,
Sub District: Begamganj, District: Raipur,
State: Madhya Pradesh, PIN Code: 464881,
Mobile: 9340994545



KF087611785F1



आपका आधार क्रमांक / Your Aadhaar No. :

5801 1871 4882

मेरा आधार, मेरी पहचान



भारत सरकार

Government of India



ज्योती ठाकुर
Jyoti Thakur
जन्म तिथि / DOB: 01/01/1991
महिला / Female

5801 1871 4882

मेरा आधार, मेरी पहचान

12/04/2012



Scanned with OKEN Scanner