



भारतीय विशिष्ट पहचान प्राधिकरण
Unique Identification Authority of India

पता:

D/O संजीव बजाज, फ्लैट नं.-बी16,
मानकमऊ, नियर - चोपड़ा फेक्टरी,
पूजा एन्क्लेव, सहारनपुर, सहारनपुर,
उत्तर प्रदेश - 247001

Address:

D/O Sanjeev Bajaj, Flat No -
B16, Manakmau, Near - Chopra
Factory, Pooja Enclave,
Saharanpur, Saharanpur,
Uttar Pradesh - 247001

7313 4931 5638



1947



help@uidai.gov.in



www.uidai.gov.in



भारत सरकार

Government of India

दीक्षा बजाज

Diksha Bajaj

जन्म तिथि/ DOB: 24/10/1996

महिला / FEMALE



7313 4931 5638

मेरा आधार, मेरी पहचान



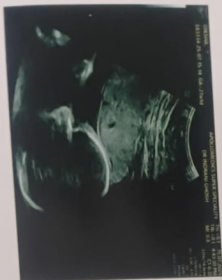

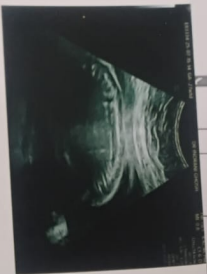

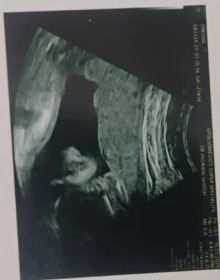

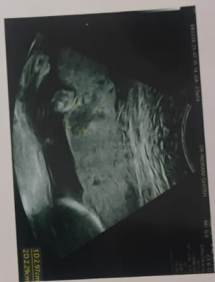

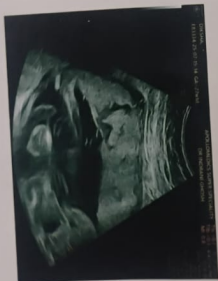

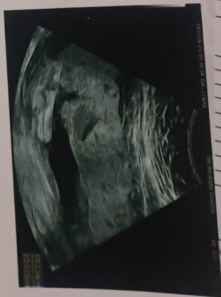

EMERGENCY
1066
all models

1066

1066

7805



P2497281



224

Time : 14:50:44



ount (INR)

1,000 00

1,000.00

100.00

100.00

1,100.00

1,100.00

1.100.00

EMERGENCY
1066
MILWAUKEE
MILWAUKEE

7805

P2497281

224

Time: 14:50:44

ount (INR)

1,000.00

1,000.00

100.00

100.00

1,100.00

1,100.00

1,100.00







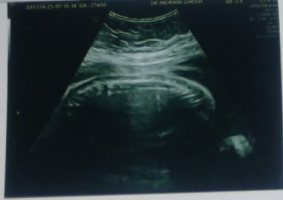

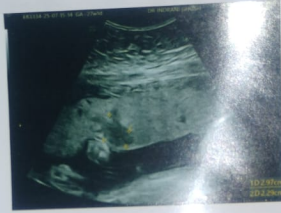

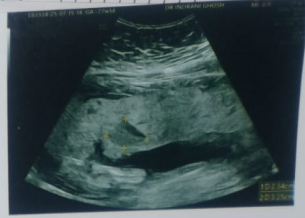

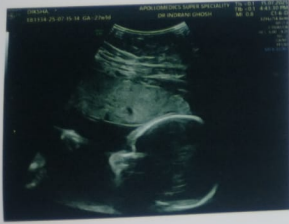

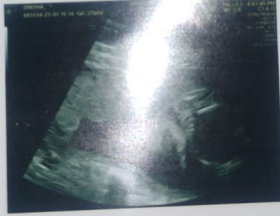

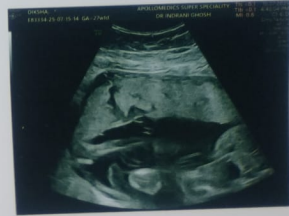

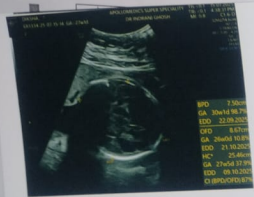

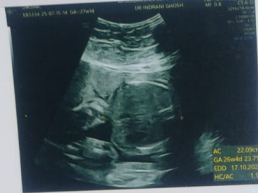

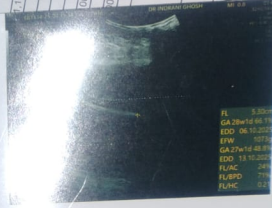

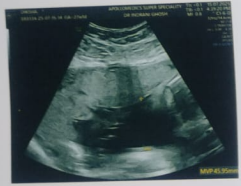

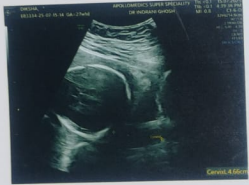

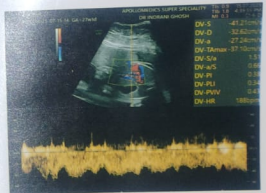

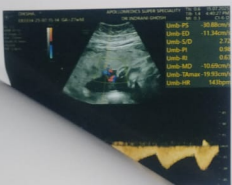

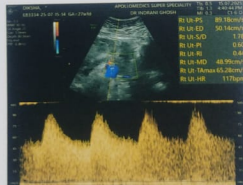

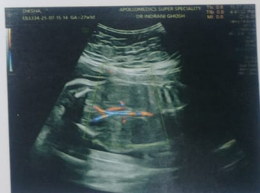

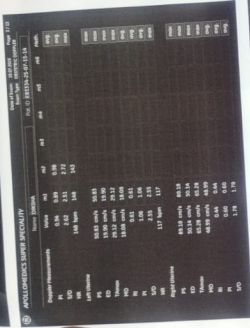

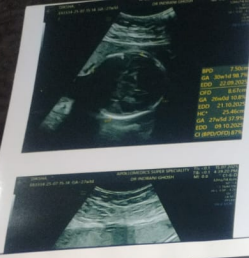

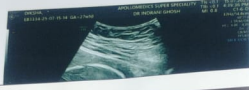

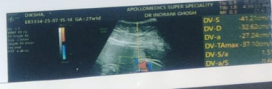

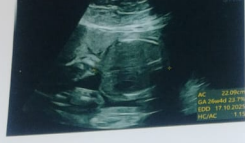

Authorized Signatory



Femur length



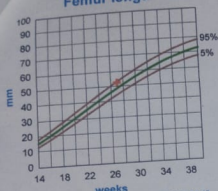

Snijders et al. Ultrasound Obstet Gynecol 1994; 4: 34-48

Estimated Fetal Weight



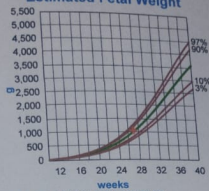

Hadcock et al. Radiology 1991; 181: 129-133



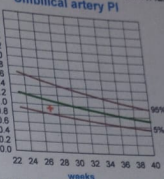

Parra-Cordero et al. Prenat Diagn 2007; 27: 1251-1257

Uterine artery mean PI



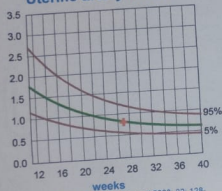

Gómez et al. Ultrasound Obstet Gynecol 2008; 32: 128-132

Ductus Venosus PI



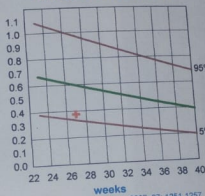

Parra-Cordero et al. Prenat Diagn 2007; 27: 1251-1257

Deepest pool



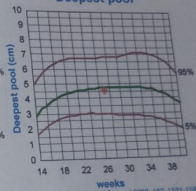

Magann et al. Am J Obstet Gynecol 2000; 182: 1581-1586

GA/CUA 27 weeks 1 day

The fetus is in cephalic presentation.

Fetal growth and amniotic fluid are normal.

The umbilical artery Doppler 0.94 is normal.

The uterine artery mean PI is 0.83

Good fetal movements were seen on scan today.

The placenta is anterior body wall of the uterus, the lower edge of the placenta is well away from the internal os.

Multiple areas of subchorionic haemorrhage largest measuring 2.97 x 2.23cm.

This is not an anomaly scan.

Advice : NIPT (no prior screening available for chromosomal abnormalities)

DECLARATION OF DOCTOR CONDUCTING ULTRASOUND / IMAGE SCANNING

I, Dr. Indrani Ghosh the undersigned declare that while conducting ultrasonography / image scanning on Diksha Bajaj have neither detected nor disclosed the sex of her fetus to any body in any manner.

Dr Indrani Ghosh

DOB, 21/06/1985 (Age, DOB, Current Address)

Regd. at 10/10/2017 (Registration No. & Date)

Dr. Indrani Ghosh of Fetal and Reproductive Medicine

and Perinatal Medicine at Apollo Hospitals

(a branch of Apollo Hospitals International / Apollo Hospitals Ltd)

Biparietal diameter



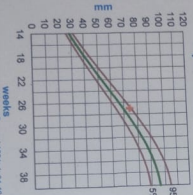

Singh et al. Ultrasound Obstet Gynecol 1994; 4: 34-48

Head circumference



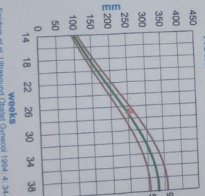

Singh et al. Ultrasound Obstet Gynecol 1994; 4: 34-48

Abdominal circumference



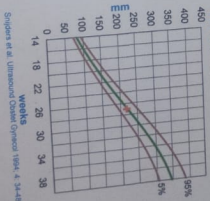

Singh et al. Ultrasound Obstet Gynecol 1994; 4: 34-48

Biometry / Anatomy

BPD	75.0 mm	

HC	254.6 mm	

AC	220.9 mm	

FL	53.0 mm	

HC/AC	1.15	

BPD / FL	1.42	

Estimated fetal weight	Hadlock (BPD-HC-AC-FL)	
	 1,073 g	

Centile 81.0

Fetal heart activity visualised
Fetal movements normal
Fetal heart rate 148 bpm
Presentation cephalic
Placenta site anterior body, Placenta grade Grannum II
Amniotic fluid normal



Amniotic Fluid Index

Deepest pool 4.6 cm

Doppler ultrasound

Uterine artery		
PI left	1.060	

PI right	0.800	

Mean PI	0.830	

Notch no notch		
Umbilical artery		
PI	0.94	

RI	0.62	

EDF positive		
Ductus Venosus		
A-wave	positive	
PIV	0.38	

Cervical assessment

Cervix length 46.6 mm
Funnelling no

Conclusions

Diagnosis Normal fetal growth and amniotic fluid
Normal Fetal Doppler

Comments

BPD	75.0mm	30 weeks	1 day
HC	254.6mm	27 weeks	5 days
AC	220.9mm	26 weeks	4 days
FL	53.0mm	28 weeks	1 day
EFW	1073gms ± 157gms		



NAME Mrs. Diksha Kapoor AGE 29y11f DATE 15/7/25
WEIGHT 106.9kg BP 135/84 PULSE 104b/min TEMP 97.30F
LMP UHID 597505 & PO2 - 100% (25mg).

Primigravida 27+1 weeks = Hypertension Mr. Nys

No significant complaints. Gravidy: AS
Past.

12/6/25

S. TSH - 4.3

6/6/25

Hb - 12.5

Blood Sugar - 112.8

LFT - (N)

S. TSH - 6.05

7/3/25

Uteral markers - NR

Blood gp - BRh(+)

PT/INR - 14/1

APTT - 38 sec.

Urine -

3-4 pus cells

Urobilinogen (+)

S. TSH - 12.3

6.6.25 (Caucas)

TIFFA (21+3 days) (N)

FHR - 163

FW - 408 gm

AFI - adequate

BPD - 51

NT - 2.1 mm

NT Scan (7.4.25)

RL - 48 mm

FHR - 148 bpm

OE - Cary.

vitals stable

Ph - 7.26

Obesity +

FHR - 146b/min

Rest / Abolomine

BP Charting (Trend)

Adv. - Protein Rich Diet

Rest in lateral position

Drink plenty of fluids

2b Feronia x7 OD.

2b Calbana x7 OD.

2b Thyrox 37.5 mg OD.

Cap. Upisid 3 once weekly

2b A-2 OD.

Prokars Mem.

Cap System Long OD.

EDD - 13/10/25

27T ✓

Em st

Bravelle 10000 IU

Husband has 40. Pains

Utero (Anterior)

Amn 23 (Talan)

Apelom

Dr Vinita Das

Chairperson

MD (Obstetrics & Gynaecology)

Regd. No. 22042

Department of Obstetrics & Gynaecology

Apollomedics Super Speciality, Lucknow

A Venture of Apollomedics International Lifesciences

Chairperson - Obstetrics & Gynaecology

Hewett Gold Medalist & Recipient of Bharat Gaurav Samman

Former Dean & HOD, Obs & Gynae KGMU Lucknow

IMSP Fellow High Risk Pregnancy, University of Texas, USA

From The Desk of

Prof (Dr) Vinita Das

MD, FICOG



हमारे देश के लोग अग्रणी उपलब्धि में होने की स्थिति में किसी अन्य कंपनी की दवा ली जा सकती है

203

→ NIFT



Bajaj
birth:
g doctor

Pregnancy

Inform "y BP > 140/90 mmHg -

Dr. Nandgar Singh
MBBS, MD, DGO, A & G Hospitals
Regd. in Obstetrics & Gynaecology
19055, Calcutta, India

- Rest in lateral position.
 - Drink plenty of fluids.
 - Ibuprofen x7 OD.
 - Ibuprofen x7 OD.
 - Ibuprofen 37.5 mg OD. x3 days
 Cap. Upride 3, one weekly
 Ibuprofen A-2 OD.
 Protans Mem. 24 SF BD Co.

ten 20mg OD.

Dr Vinita Das
 Chairperson
 MD(Obstetrics & Gynaecology)
 Regd. No. 22042
 Department of Obstetrics & Gynaecology
 Apollomedics Super Speciality Hospital
 (A Venture of Apollomedics International Lifesciences)

st & Recipient of Bharat Gaurav Samman
 , Obs & Gynae KGMU Lucknow
 sk Pregnancy, University of Texas, USA



कोई दवा/बांड उपलब्ध न होने की स्थिति में किसी अन्य कंपनी से दवा/बांड खरीद सकते हैं



GROWTH SCAN

Dikaha Bajaj

Date of birth:

Referring doctor:

24 October 1996

Dr. Vinita Das

Examination date:

5819

Patient id:

15 July 2025

597805

Hospital id:

	Gestational age	EDD
last period	26 weeks + 6 day(s)	15 October 2025
US	28 weeks + 6 day(s) by dates	15 October 2025

Present Pregnancy

Dates last period: 08/01/2025

Cycle Regular

Conception spontaneous

EDD by dates 15/10/2025

EDD by scan 15/10/2025

Maternal blood group B, Rhesus positive

Weight 105.0 kg

Height 165.1 cm

Body mass index 38.9

Cigarettes no

Alcohol no

Problems in current pregnancy yes

Comments Hypothyroid

Obstetric History

Gravida 1 Para 0

Chronic Disease

Chronic hypertension no

Family History

on patient's side

Diabetes Mellitus no

Hypertension no

Routine, Growth Scan

Indication

MEASUREMENTS

transabdominal scan, Examination conditions: good.

CLINICAL FINDINGS

Number of fetuses: 1

Presentation:

cephalic

EFW:

1073 g

Placenta: anterior body

Amniotic fluid: normal