

① Yashmin Aary

Age 35 y/f
test -

Tripal marker

wt - 47.7 kg.

Height - 5

LMP - 23/4/25

Dot - 2/07/1990



साधा कृष्ण डायग्नोस्टिक सेन्टर



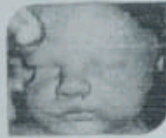

डॉ. विनय अग्रवाल

डी.एन.बी. (रेडियोलॉजिस्ट) (अनार)
पूर्व सहायक रेडियोलॉजिस्ट, AIIMS, रायपुर
पूर्व सीनियर रेडियोलॉजिस्ट, RIMS, रायपुर
रजि.नं. : CGMC 4728/2013

कुण्डला नर्सिंग होम के पास, दर्दीपारा, अम्बिकापुर, सरगुजा (छ.ग.)

PT. NAME : MRS. YASHMIN AARA

AGE/SEX: 35Y/F

REF. BY : DR. A. S. GAHARWAR

DATE: 02.08.2025

FIRST TRIMESTER ULTRASOUND (NT NB SCAN)

L.M.P- 23/4/2025

GA BY L.M.P- 14week 3 day.

EDD BY L.M.P- 28/01/2026

FINDINGS.

- Single live intrauterine fetus.
- Cardiac Pulsations seen.
- HR - 147 b/min
- The CRL = 89.7 mm = 14 wks. 6 days
- Nuchal translucency (NT) : 1.4 mm.
- Nasal bone : 2.4 mm(seen)
- Ductus venous flow appears normal.
- Ductus venous PI : 0.7
- Presentation = variable
- Placenta - It is located anterior
& Shows grade 0 Maturity
- Amniotic fluid : Adequate.
- Cervical length : 3.4 cm.
- The EDD by USG is 25.01.2026
- Right uterine artery PI: 1.0
- Left uterine artery PI: 1.4
- Mean PI - 1.2
- All four limbs normal, 3vc seen
- Stomach bubble seen in normal position

IMPRESSION: - SINGLE, LIVE, INTRAUTERINE PREGNANCY 14WKS 6 DAY.

(due to various reasons all fetal anomalies may not be diagnosed)

ADV-BLOOD MARKER CORR.

DR. VINAY AGRAWAL
Consultant radiologist & sonologist
EX. SENIOR RADIOLOGIST (AIIMS RAIPUR)