



Patient name	Mrs. AARTI NEGI	Age/Sex	30 Years / Female
Patient ID	25004709	Visit no	1
Referred by	Dr. PUJA SINGH	Visit date	02/08/2025
LMP date	20/03/2025	LMP EDD	25/12/2025

KUB

Right and Left kidneys appeared normal.

Bladder appeared normal

Extremities

All fetal long bones visualized and appear normal for the period of gestation.

Both feet appeared normal

Fetal doppler

Umbilical Artery PI 1.1   (25%) 

Impression

Single viable Intrauterine gestation corresponding to a gestational age of 19 Weeks 2 Days

Gestational age assigned as per LMP

Placenta - Anterior

Presentation - Cephalic at current scan

Liquor - Normal



DR. MONIKA SHUKLA

MBBS, M.D. RADIODIAGNOSIS

Fellow in Fetal Imaging

Reg No MP-18556

2nd trimester screening for Downs

Maternal age risk 1 in 889

Fetus 2nd Trimester Downs

Risk Estimate

A 1 in 2963

Disclaimer

I, DR. MONIKA SHUKLA, DECLARE THAT WHILE CONDUCTING USG ON MRS. AARTI NEGI, I HAVE NEITHER DETECTED NOR DISCLOSED THE SEX OF HER FETUS TO ANYONE IN ANY MANNER. This is not Fetal Echo and is only a professional opinion and not final diagnosis. Assessment of fetal anomalies depends on various factors and USG markers. All chromosomal anomalies may not be evident and absence of it may not totally rule out aneuploidies. Patient has been counselled about the

Patient name	Mrs. AARTI NEGI	Age/Sex	30 Years / Female
Patient ID	25004709	Visit no	1
Referred by	Dr. PUJA SINGH	Visit date	02/03/2025
IP date	20/03/2025	LMP EDD	25/12/2025

OB - 2/3 Trimester Scan Report

Indication(s)

OB TARGET SCAN

Real time B-mode ultrasonography of gravid uterus done.

Route: Transabdominal

Single intrauterine gestation

Internal

Cervix measured 3.20 cm in length.

Right Uterine 0.55 ●—+—+ (<1%)

Left Uterine 0.89 —●—+— (20%)

Mean PI 0.72 ●—+—+ (4%)

Fetus

Survey

Presentation - Cephalic at current scan

Placenta - Anterior

liquor - Normal

Amniotic deepest pocket = 5

Umbilical cord - Two arteries and one vein

Fetal activity present

Cardiac activity present

Fetal heart rate - 150 bpm ✓

Biometry (Hadlock, Mediscan)

BPD 45 mm 19W 5D (60%ile)	HC 167 mm 19W 2D (48%ile)	AC 151 mm 20W 1D (72%ile)	FL 32 mm 19W 5D (60%ile)	EFW 330 grams (75%ile)
5% 50% 95%	5% 50% 95%	5% 50% 95%	5% 50% 95%	5% 50% 95%

Long bones

Right (mm)	
Tibia 30, 20W 1D	—+—●— (90%)
Fibula 29, 19W 6D	—+—●— (75%)
Humerus 30, 19W 3D	—+—●— (62%)
Radius 27, 20W	—+—●— (75%)



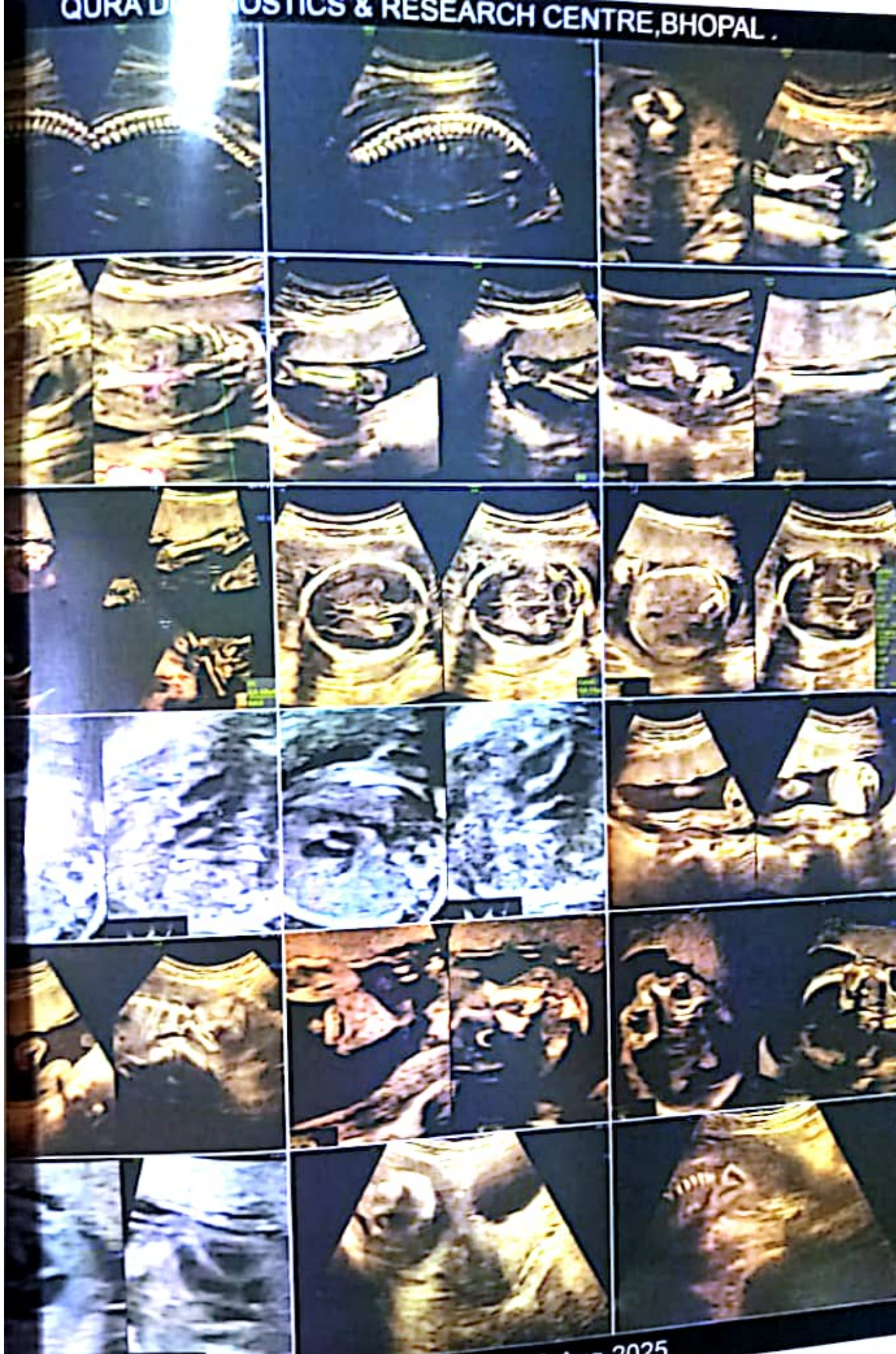

Client name	Mrs AARTI NEGI	Age/Sex	30 Years / Female
Client ID	25004709	Visit no	1
Referred by	Dr. PUJA SINGH	Visit date	02/03/2025
P date	20/03/2025	LMP EDD	25/12/2024

sa 29. 19W 3D →●→ (52%)

cephalic index - 74 Dolicocephaly

ot Length 32 mm

D 20 mm

Neuploidy Markers

asal Bone 6.6 mm - Ossified ✓

ichal Fold 2.2 mm - Normal

Cranial Anatomy

Head

ght lateral ventricle measured 6.6 mm

sterna magna measured 3.4 mm

idline falx seen.

oth lateral ventricles appeared normal.

osterior fossa appeared normal.

o identifiable intracranial lesion seen. ✓

Neck

etal neck appeared normal.

Spine

ntire spine visualised in longitudinal and transverse axis.

vertebrae and spinal canal appeared normal

Face

Fetal face seen in the coronal and profile views. ✓

Both orbits, nose and mouth appeared normal

Prefrontal space ratio is more than 1 and is within normal limits.(VALUE=1.2)

Thorax

Both lungs seen.

No evidence of pleural or pericardial effusion.

No evidence of SOL in the thorax. ✓

Heart

Heart appears in the mid position.

Normal cardiac situs Four chamber view normal.

Outflow tracts appeared normal.

Abdomen

Abdominal situs appeared normal

Stomach and bowel appeared normal.

Normal bowel pattern appropriate for the gestation seen

No evidence of ascites

Abdominal wall intact ✓