

Name: MRS. SHIVANI SAINI	Age/Sex: 32yrs./ FEMALE
Ref by: DR. SHRADDHA GALGALI	Date: 05/08/2025

**USG NT SCAN**

L.M.P: 13/05/2025

GA by LMP: 12 weeks 0 days

EDD by LMP: 17/02/2026

This examination shows a single viable foetus in variable position.

Fetal cardiac activity and movements are present. HR = 159 bpm.

Amount of liquor is normal.

The placenta- posterior and right lateral in position. Placenta is low lying approximately 2 cm away from internal os. The internal os is closed. Cervical length is - 2.8 cms. (mildly short cervix- \*Disclaimer- Placenta migrates cranially as age advances.)

NT measures - 2.1 mm (WNL) Nasal bone is well seen.

Fetal head and spine appears normal at this gestation.

Single stomach bubble seen. No evidence of echogenic bowel.

Tricuspid waveform appears normal.

Three vessel umbilical cord seen. Ductus venosus shows normal flow.

Bilateral uterine arteries Doppler shows PI value of 0.95 on right side and 0.92 on left side with average PI value of 0.93 (normal).

**Foetal parameters are as follows:**

CRL: 5.85 cms corresponding to 12 weeks 2 days

GA by USG: 12 weeks 2 days

EDD by USG: 15/02/2026


**IMPRESSION:**

- Single live intrauterine gestation of 12 weeks 2 days maturity in variable lie.
- Low lying placenta with mildly short cervix

Suggest - Follow-up for anomaly scan at 18-20 weeks. (approx date 15-20/09/2025)

(Note: All congenital anomalies cannot be detected on ultrasonography)

I, Mrs. SHIVANI SAINI, declare that by undergoing ultrasonography / image scanning etc. I do not want to know the sex of my foetus.



Signature/Thumb Impression of pregnant woman

I, Dr. SAHIL KATHURIA declare that during the examination, I have neither detected nor disclosed the sex of the foetus to anybody in any manner. All measurements are subject to statistical variations. Not all anomalies can be detected on sonography.)

**DR. SAHIL SANJEEV KATHURIA**  
MBBS, MD -RADIO-DIAGNOSIS  
MMC NO.: 2015/05/2536



**DR. SAHIL S. KATHURIA**  
MBBS, MD (RADIO-DIAGNOSIS)

Note: The findings should always be considered in correlation with clinical and other investigation findings where applicable. It is only a professional opinion. Not valid for medico-legal purposes.

❖ 3D & 4D Sonography ❖ 2D Echo  
❖ Colour Doppler ❖ Fetal Imaging  
❖ Digital X-Ray

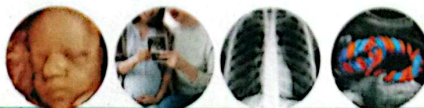

Timing : 10:00 am - 9:00 pm  
Sunday : 10:00 am - 3:00 pm

Contact No. : 98906 53224 | Email : diagnosticsinfinity@gmail.com

Shop No. 2, Swaraj Landmark Society, Beside HDFC ATM, Near Balaji Temple, Koyatewasti, Punawale, Pune - 411033.