

डॉ. नीलम पटेल

एम.बी.बी.एस., डी.एन.बी. (स्त्री रोग विशेषज्ञ)
 Reg. No. : MP - 24558
 पूर्व चिकित्सक इस्टर्न रेल्वे अस्पताल, कोलकाता
 पूर्व चिकित्सक डी.एच.ए.एस., नई दिल्ली
 पूर्व चिकित्सक आर.के.डी.एफ. मेडिकल कॉलेज, भोपाल
 स्त्री रोग विशेषज्ञ, जिला अस्पताल, पन्ना

डॉ. अमित कुमार सिंह

एम.बी.बी.एस., एम.डी. (शिशु रोग विशेषज्ञ)
 Reg. No. : MP - 13227
 पूर्व चिकित्सक एम्स, भोपाल
 पूर्व चिकित्सक सी.एन.बी.सी. नई दिल्ली
 पूर्व चिकित्सक फोर्टिस अस्पताल, नोयडा
 सहायक प्राध्यापक, शासकीय मेडिकल कॉलेज, सतना

Pl. Name: Pooja Thakur Age 30 Sex F Date 16/6/25

Wt: 55kg

MS = 2yrs

H/O - OF

Ht: _____

BP: 110/72

P-98

LMP = 9/5/2024

LAB. INVESTIGATION =

- ◆ CBC, Peripheral Smear,
- ◆ CRP, HB, Blood Group,
- ◆ Hb Electrophoresis (HPLC),
- ◆ G6PD.
- ◆ BT/CT, PT/INR
- ◆ HIV, VDRL, HBsAg
- ◆ Anti HCV
- ◆ MP by Kit, Widal Test
- ◆ LFT, KFT, Sr. Bilirubin
- ◆ Sr. Calcium, Sr. Electrolyte
- ◆ Uric Acid
- ◆ Urine Pregnancy Test
- ◆ TSH, FT4, FT3
- ◆ Sr. Prolactin, Sr. LH,
- ◆ Sr. PSH, AMH
- ◆ RBS, FBS, PPBS,
- ◆ OGTT, Hba1C
- ◆ Semen Analysis
- ◆ Urine C_M , Urine C_S

IRON 16/02/2024

PO4 - 500 300

Adv

Tab. Folic Acid 1000 X (15)

Tab. Ecosprin 75 X (95)

Tab. Primidol 50 X (15)

USG =

Whole Abdomen, Pelvis,
 NTNB Scan
 Target Scan, Colour Doppler

equal mass

Tab. Panbion X (20)

Tab. Domion X (10)

USG Obv - Sub Fatty Body
 Fnt - 1538mm
 CDD - 10/02

ID: VSX001600-25-08-05-21

POOJA THAKUR

Exam Date: 05.08.2025 1:12:39 PM



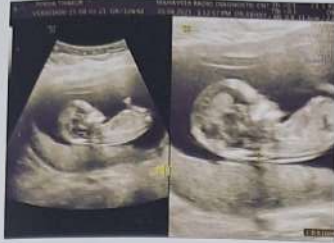

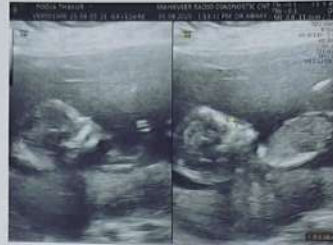

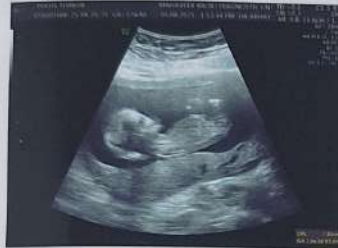

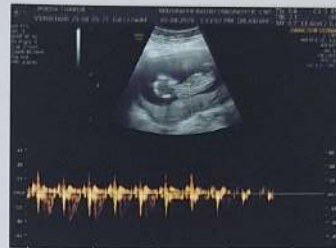

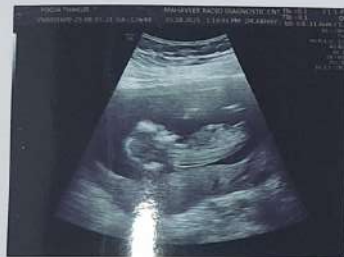

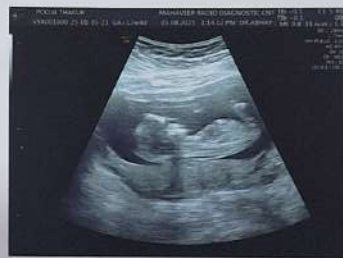

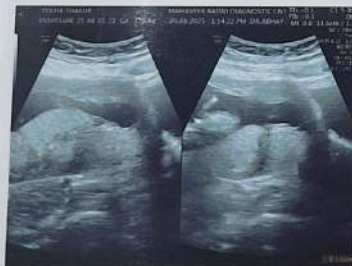

PARAMETER RADIO DIAGNOSTIC UNIT									
PREGNANT WOMAN: POOJA THAKUR									
EXAMINATION: 05.08.2025 1:12:39 PM									
FETUS: 1									
GROWTH CURVE: 10th									
BPD: 8.5 cm									
FL: 6.5 cm									
AC: 28.5 cm									
HC: 31.5 cm									
FHR: 140 bpm									
FETAL MOVEMENT: 10/10									
AMNIOTIC FLUID: 1000 ml									
PLACENTA: 1000 g									
CERVIX: 4 cm									
TOTAL SCORE: 10									

Name: Mrs. Pooja Thakur
Ref. By: Dr. Neelam Patel

Age: 30 Y
Date: 05/08/2025

ANTENATAL SCAN

LMP: 09/05/2025
LMP-GA: 12 weeks 2 days

USG GA: 13 weeks 3 days,
USG EDD: 07/02/2026

Real time 2 d Ultrasonography of Pelvis was done.

- Urinary bladder is distended, normal.
- Uterus - Anteverted, gravid and shows a regular gestational sac
- Fetal Pole, Amniotic membrane Yolk sac visualized
- CRL: 7.30 cm corresponding to 13 weeks 3 days
- Fetal cardiac activity appreciated (FHR = 152 bpm)
- Cervical length is normal and Internal OS closed.
- No evidence of any decidual haemorrhage
- Placenta Posterior Grade-I, No evidence of retro placental bleed
- NT - 1.1 mm (within normal limit)
- NB - visualized.

IMPRESSION:

- Single live intra uterine gestation corresponding to 13 weeks 3 days.
- CGA correlates with the LMP GA.

The Mahaveer Radio Diagnostic Center declare that while conducting ultrasonography on **Mrs. Pooja Thakur**, have neither detected or disclosed the sex of her fetus to anybody in any manner.

Dr. Abhay Jain
RADIOLOGIST

THIS REPORT IS FOR MEDICAL PURPOSE ONLY, NOT FOR MEDICO LEGAL PURPOSE.
STUDY OF DETAILED FETAL ANATOMY/ANOMALIES MAY NOT ALWAYS BE POSSIBLE DUE TO TECHNICAL DIFFICULTIES RELATED TO FETAL POSITION,
AMNIOTIC FLUID VOLUME, MOVEMENTS & MATERNAL ABDOMINAL WALL THICKNESS, THEREFORE ANOMALY MAY NOT NECESSARILY BE DETECTED
ON EVERY EXAMINATION. NAME OF THE PREGNANT WOMEN AND SEX OF THE FOETUS HAVE NEITHER DETECTED NOR DISCLOSED TO ANY BODY IN
ANY MANNER. RADIOLOGICAL INVESTIGATIONS HAVE THEIR OWN LIMITATION. THE ABOVE REPORTS IS AN OPINION AND NOT THE FINAL DIAGNOSIS.
THIS OPINION IS TO BE CO-RELATED WITH CLINICAL PROFILE INVESTIGATION. IN CASE OF ANY DISCREPANCY A REVIEW MAY BE ASKED. COLOURS IN
ULTRASON PICTURES ARE COMPUTERIZED GENERATED.

स्थान- मार्गज वाई नं.1, जैन स्कूल के पास, दमोह (म.प्र.)