

Patient name	Mrs. SAKSHI PANDEY NAVEEN	Age/Sex	31 Years / Female
Patient ID	5009-07-2025	Visit no	2
Referred by	Dr. GOURI A DESHKAR MD	Visit date	07/08/2025
LMP date	10/05/2025, LMP EDD: 14/02/2026	C-EDD	22/02/2026

OB - First Trimester Scan Report**Indication(s)**

x. Detection of chromosomal abnormalities, fetal structural defects and other abnormalities and their follow-up.

Route: Transabdominal

Single intrauterine gestation

Maternal

Cervix measured 3.30 cm in length.

Internal os is closed.

Right Uterine	1.3	—●— (17%)
Left Uterine	2.47	—●— (88%)
Mean PI	1.885	—●— (58%)

Fetus**Survey**

Placenta : Anterior
 Liquor : Adequate
 Umbilical cord : Three vessel cord.
 Fetal activity : Fetal activity present
 Cardiac activity : Cardiac activity present
 Fetal heart rate - 160 bpm

Biometry(Mediscan, Unit: mm)

CRL	50, 11W 5D	—●— (75%)
BPD	16, <12W	—●— (2%)
HC	61, <12W	—●— (5%)
AC	53, <12W	—●— (22%)
FL	8, 12W	—●— (54%)

Aneuploidy Markers (mm)

Nasal Bone	Present
NT	1.5 —●— (70%)
Ductus Venosus	Normal spectral waveform.
Tricuspid Regurgitation	Not present

The skull and spine appeared normal.

Stomach and urinary bladder are visualized.

Extrimities appeared grossly normal.

Left ovary show a cyst measuring 4.31 x 3.61 x 3.93 cm, with volume 32 cc.

The cyst walls are thin and no internal echoes / septations are noted.

Impression

Intrauterine gestation corresponding to a gestational age of 11 Weeks 4 Days

Gestational age assigned as per biometry (CRL) on 07/08/2025

Placenta - Anterior

Liquor - Adequate



Patient name	Mrs. SAKSHI PANDEY NAVEEN	Age/Sex	31 Years / Female
Patient ID	5009-07-2025	Visit no	2
Referred by	Dr. GOURI A DESHKAR MD	Visit date	07/08/2025
LMP date	10/05/2025, LMP EDD: 14/02/2026	C-EDD	22/02/2026

? Delayed conception.

Corrected EDD (by previous report) : 22-02-2026

Interval growth is satisfactory.

Left ovarian cyst.

Uterine arteries doppler screening is negative at present.

SUGGESTED : Follow-up US examination at 18 - 20 weeks maturity for anomaly scan.

First trimester screening for Downs

Maternal age risk 1 in 745

Fetus	Risk estimate - NT	Risk estimate - NT + NB
A	1 in 2483	1 in 8278

Dr NAND KUMAR MOTWANI Sonologist

Disclaimer

I Dr Nand Kumar Motwani declare that while conducting ultrasonography / image scanning on Sakshi Pandey, I have neither detected nor disclosed the sex of her foetus to any body in any manner.



Patient name	Mrs. SAKSHI PANDEY NAVEEN	Age/Sex	31 Years / Female
Patient ID	5009-07-2025	Visit no	2
Referred by	Dr. GOURI A DESHKAR MD	Visit date	07/08/2025



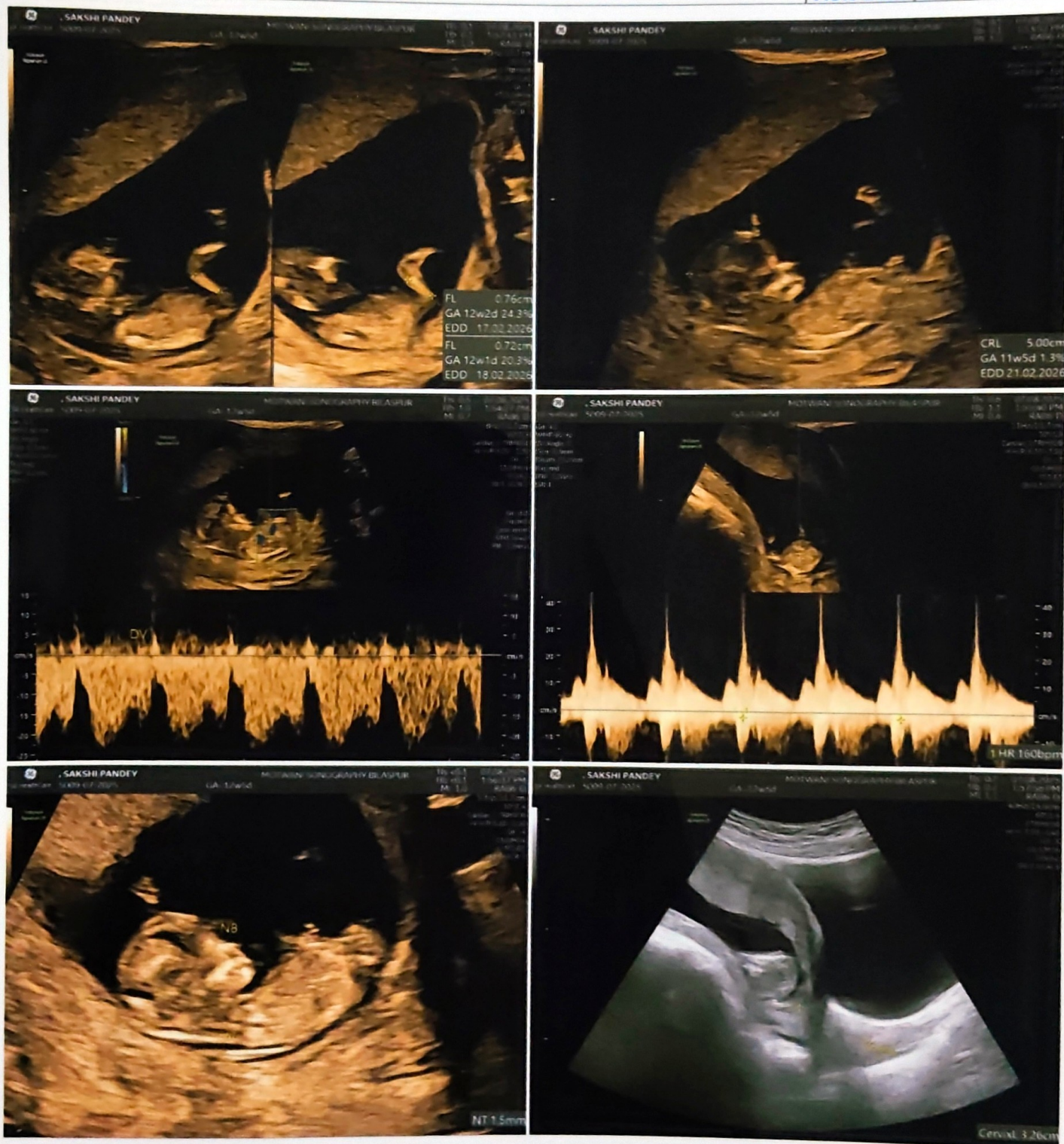

MOTWANI SONOGRAHPY
Mission Hospital Road
Bilaspur (CG) 495001



Receipt cum Bill

Receipt No. 2407-08-2025

07/08/2025

RECEIVED with thanks from Mrs. SAKSHI PANDEY NAVEEN (I.D. No. 5009-07-2025) Rs. 2300 (Two Thousand Three Hundred Only) Online No. date 07/08/2025 drawn on QR CODE towards Sonography / Procedure charges.

Scan Performed : NT SCAN

Due : Nil

Only local cheque-subject to realisation
Please bring this receipt without fail to
collect the report.

For MOTWANI SONOGRAHPY


Cashier

RECEPTION / HP-RECEPTION / Thursday, August 07, 2025 01:30:14 PM

MOTWANI SONOGRAHPY
Mission Hospital Road
Bilaspur (CG) 495001



Receipt cum Bill

Receipt No. 2407-08-2025

07/08/2025

RECEIVED with thanks from Mrs. SAKSHI PANDEY NAVEEN (I.D. No. 5009-07-2025) Rs. 2300 (Two Thousand Three Hundred Only) Online No. date 07/08/2025 drawn on QR CODE towards Sonography / Procedure charges.

Scan Performed : NT SCAN

Due : Nil

Only local cheque-subject to realisation
Please bring this receipt without fail to
collect the report.

For MOTWANI SONOGRAHPY


Cashier

RECEPTION / HP-RECEPTION / Thursday, August 07, 2025 01:30:14 PM

Patient name	Mrs. SAKSHI PANDEY NAVEEN	Age/Sex	31 Years / Female
Patient ID	5009-07-2025	Visit no	1
Referred by	Dr. GOURI A DESHKAR MD	Visit date	09/07/2025
LMP date	10/05/2025, LMP EDD: 14/02/2026	C-EDD	22/02/2026

OB - Early pregnancy Scan Report**Indication(s)**

i. To diagnose intra-uterine and /or ectopic pregnancy and confirm viability.

Route: Transabdominal

Intrauterine gestation

Maternal

Internal os is closed.

Fetus**Survey**

Gestational sac : Gestational Sac seen. Sac margins appeared regular

Yolk sac : Yolk sac present
Fetal pole is seen.Cardiac activity : Cardiac activity present
Fetal heart rate - 152 bpm**Biometry(Mediscan, Unit: mm)**

CRL 11.9, 7W 3D —●— (50%)

Left ovary show a cyst measuring 4.15 x 3.59 x 3.87 cm, with volume 30 cc.
The cyst walls are thin and no internal echoes / septations are noted.**Impression**

Intrauterine gestation corresponding to a gestational age of 7 Weeks 3 Days

Gestational age assigned as per biometry (CRL)

Menstrual age 8 Weeks 4 Days

? Delayed conception.

Corrected EDD 22-02-2026

Left ovarian cyst.

SUGGESTED : Follow-up US examination at 11 - 13 weeks 6 days maturity for NT Scan.

Dr NAND KUMAR MOTWANI Sonologist

Disclaimer

I Dr Nand Kumar Motwani declare that while conducting ultrasonography / image scanning on Sakshi pandey, I have neither detected nor disclosed the sex of her foetus to any body in any manner.

Patient name	Mrs. SAKSHI PANDEY NAVEEN	Age/Sex	31 Years / Female
Patient ID	5009-07-2025	Visit no	1
Referred by	Dr. GOURI A DESHKAR MD	Visit date	09/07/2025

