



NABL
ACCREDITED

TEST REQUISITION FORM (TRF)



SPL CODE : SPLCUT030 Alaska patho lab

Date : 15/08/2025

S.No.	Patient Name in Capital	Age/Sex	Test Code & Test Name	Sample Type	Barcode No.	Sample Collection Date & Time	Ref. Customer	Referral Doctor
1.	<u>MR. ROBIN SATYAPAL</u>	<u>A/36</u>	<u>Double marker</u>	<u>Serum</u>	<u>B2605844</u>			
2.								
3.								
4.								
5.								

* Note Attached Clinical Report If Required

DR. ROBIN SATYAPAL 2/30

B. DUBEY MS

14/08/25

wt - 70 kg.

Ht - 5' 3"

Date of birth 04/01/1995

Mo No 7020459013-9952402555

Adm No. 4396-3388-6846

Surc Hospital No. 07752 223211



DUBAY MULTISPECIALITY HOSPITAL

MATERNITY | ORTHOPEDICS | SKIN

Clinic & Residence: Telipara, New Bus Stand Road, BILASPUR, JHARKHAND

Dr. Pooja Dubey
M.B.B.S., M.D.
Gynaecologist
CGMC 10940/2021



Bone & Joint Care Center

Dr. Pooja Dubey
M.B.B.S., M.S. (Ortho)
Resident, PTJNMC, Raipur
Asst Professor, CIIMS, Bilaspur
Agaram Hospital, New Delhi
No. CGMC 8007/2018



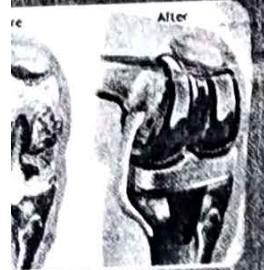

Skin, Hair & Laser Center

Dr. Pooja Dubey
D.D.V.L. (Gold Medalist)
Dermatology & Leprology
Dermatologist & Cosmetologist
No. CGMC 10940/2021



**SUNDAY
CLOSED**

Dr. Pooja Dubey

30/4

Dr. Pooja Dubey (M.D.)

Dr. Pooja Dubey (M.D.)

Dr. Pooja Dubey (M.D.)

Dr. Pooja Dubey (M.D.)

Dr. Pooja Dubey (M.D.)

Dr. Pooja Dubey

Dr. Pooja Dubey

Dr. Pooja Dubey

Dr. Pooja Dubey

Dr. Pooja Dubey

अगर किसी को COVID-19 हो तो उसके लिये संस्था एवं चिकित्सक जिम्मेदार नहीं रहता

TIMING : 11.00 A.M. TO 02.00 P.M. | 05.30 PM TO 07.30 PM



4D SONOGRAPHY, COLOUR DOPPLER ULTRASOUND AND INTERVENTIONAL GENETIC CLINIC

Near Agrasen Chowk, Magarpara Road, Bilaspur - 495 001 (C.G.) Ph : 07752 - 400616, Mobile : 74403 33999, 88221 18855

NAME : MRS. ROSHANI SATYAPAL, 30 Yrs./F
REF. BY : Dr. (MRS) B. DUBEY M.D. (O&G)

DATE : 28 Jul 2025

SONOGRAPHY OF PELVIS (TAS)

INDICATION NO - 1, 17

LMP : 06.06.2025.

EDD : 13.03.2026

Ges Age: 7 weeks 3 days.

Uterus is anteverted .

Single well defined gestational sac seen in uterus.
Its size and shape is regular. E/o good vascularity seen around the gestational sac.

Secondary yolk sac and Embryo seen.

CRL : 1.27 cm = 7 weeks 4 days.

Embryonic cardiac activity seen. FHR : 155 bpm.

Cervix appears normal. Internal os is closed.

No mass lesion seen in either adenexa.

**OPINION : EARLY SINGLE ALIVE INTRAUTERINE PREGNANCY OF
7 WEEKS 3 DAYS MATURITY (ASSIGNED AS PER LMP).**

**SUGGESTED: DOUBLE MARKER TEST AND
FOLLOW UP USG AT 11 - 13.6 WKS FOR NT SCAN.**

Thanks for reference.

All measurements including estimated fetal weight, are subject to statistical variations.
Not all anomalies can be detected on sonography.

Dr. Mrs. Riya Lalit Makhija, declare that while conducting USG of Mrs. ROSHANI, W/o Mr. MOHIT,
have neither detected nor disclosed the sex of her fetus to any body in any manner.

Dr. Mrs. Riya Lalit Makhija.



PRE-NATAL SEX
DETERMINATION
IS NOT DONE HERE

ULTRASOUND DIAGNOSIS IS BASED ON APPEARANCE OF GRAY SCALE SHADES, AND IT IS ALSO
AFFECTED BY TECHNICAL PITFALLS, HENCE-IT IS SUGGESTED TO CO-RELATE ULTRASOUND
OBSERVATION WITH CLINICAL AND OTHER INVESTIGATIVE FINDING TO REACH THE FINAL

